Breast magnetic resonance imaging: kinetic curve assessment

Liuquan Cheng¹, Xiru Li²

¹Department of Radiology, ²Department of Surgery, Chinese PLA General Hospital, Beijing 100853, China *Corresponding to:* Liuquan Cheng, MD. Department of Radiology, Chinese PLA General Hospital, No. 28 Fuxing Road, Beijing 100853, China. Email: lvquan_cheng@yahoo.com.



Submitted Jan 15, 2013. Accepted for publication Feb 18, 2013. doi: 10.3978/j.issn.2227-684X.2013.02.04 Scan to your mobile device or view this article at: http://www.glandsurgery.org/article/view/1600/2224

The time-signal intensity curve (TIC) from dynamic contrast-enhanced magnetic resonance imaging (DCE-MRI) reflects the hemodynamic features of a specific lesion. The TIC is obtained by repeated MRI scans after the injection of contrast agent; a qualified TIC usually takes 12 minutes to complete the scans. Temporal resolution is the main determinant; a higher temporal resolution means a smoother TIC. When a TIC is measured under DCE-MRI, the patient should not move, with a region of interest (ROI) of at least 3 pixels putting on the part of lesion that has fastest enhancement with fastest washout, or, the most worrisome part. No uniform criteria for the interpretation of the kinetic curve have been available. Some authors emphasize the shape of TIC under DCE-MRI, while others are more interested in the enhancement threshold values of malignancy.

The enhancement rate was calculated according to the following enhancement formula:

enhancement rate = [(SI post - SI pre)/SI pre] × 100(%)

Since the signal intensities differ among different scan series, the calculation of enhancement rate should ensure that the pre-scan and dynamic contrast-enhanced scan are conducted within the same series; otherwise, the signal intensities need to be adjusted.

The kinetic curve can be classified into three categories. Early enhancement (2 minutes after agent injection), during which the initial rise of the enhanced curve can be divided into "slow", "medium", and "rapid". An initial peak signal intensity within 90 seconds >90% is defined as rapid enhancement, which is highly suggestive of malignancy. The signal intensity 2 minutes after contrast injection is defined as "delayed phase" (Figure 1), which is divided into "persistent" (type I), "plateau" (type II), and "washout" (type III). Persistent (type 1) - a pattern of progressive enhancement, with continuous increase in signal intensity; plateau (type 2) - the signal intensity reached a peak 2 minutes after contrast medium injection, followed by a flattening during the delayed phase; washout (type 3) - an initial increase and subsequent decrease in signal intensity 2 minutes after contrast medium injection (Figures 2-11). The initial rise usually reflects the scope of tumor angiogenesis, whereas the delayed phase reflects the formation of stromal tumor cells. Generally, a persistent curve is suggestive of benign changes; washout, malignancy; and palteau, either benign change or malignancy. The kinetic curve is especially helpful for the diagnosis and treatment of morphologically benign lesions; for lesions that are morphologically suspected to be malignant, biopsy should be performed regardless of its kinetic curve.

Acknowledgements

Disclosure: The authors declare no conflict of interest.

Gland Surgery, Vol 2, No 1, February 2013

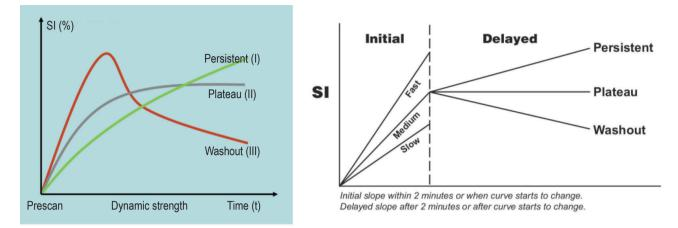

Figure 1 Another way to describe kinetic curve is to divide it into initial slope and delayed phase. The so-called initial slope refers to 2 minutes after contrast medium injection or when curve starts to change. In other word, the time point can be flexible

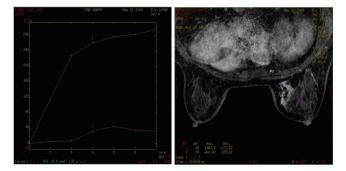

Figure 2 Persistent (type 1) curve: non-mass lesion in the medial quadrant of the right breast. ROI 1 shows an inflow curve. The lesion is pathologically confirmed to be breast adenosis. ROI 2 is the enhanced curve of normal breast glands

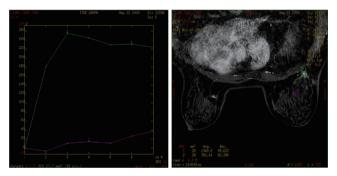

Figure 3 Washout; invasive breast carcinoma. washout (type 3) curve: ROI 1 shows a washout curve, which reaches a peak 91 to 180 seconds after contrast medium injection, and then begins to wash out. ROI 2 is the enhanced curve of normal tissue. Pathology, Invasive ductal carcinoma in the upper outer quadrant of right breast

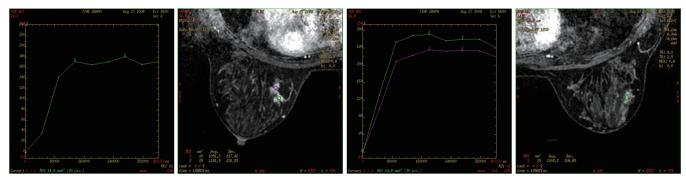

Figure 4 Plateau (type 2) curve: the curve reaches a peak during the arterial phase 91-180 seconds after contrast medium injection, followed by a flattening during the delayed phase. Pathology, Invasive ductal carcinoma, mostly intraductal carcinoma

Cheng and Li. Breast magnetic resonance imaging

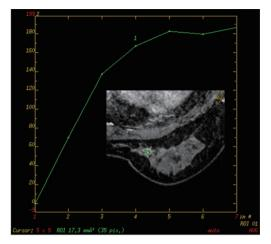

Figure 5 Persistent (type 1) curve: breast adenosis A suspected lesion is found in right breast after surgery for cancer in left breast. BI-RADS-MRI category 3 is considered. Pathology, Breast adenosis, with papillary hyperplasia in the epithelia of individual ducts

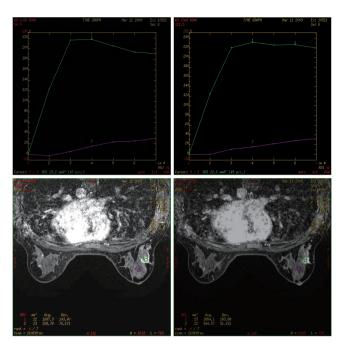

Figure 7 Washout (type 3) curve: the curve reaches a peak 91 to 180 seconds after contrast medium injection, and then begins to wash out slowly. Pathology, Breast sclerosing adenosis; florid ductal epithelial hyperplasia in some ducts; remarked stromal hyperplasia, with "pseudo-infiltration"

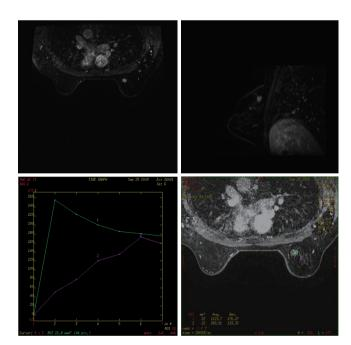

Figure 8 Washout (type 3) curve: the curve reaches its peak within 90 seconds during the arterial phase, and then begins to wash out. Pathology: Invasive ductal carcinoma

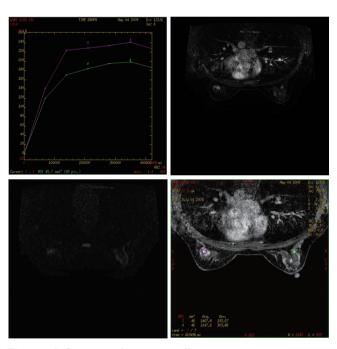

Figure 6 Inflow curve that rises rapidly



Figure 9 Multifocal measurements show that the curves of different foci have varied and multiple features

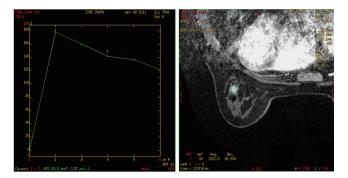

Figure 10 Classic washout curve, IDC

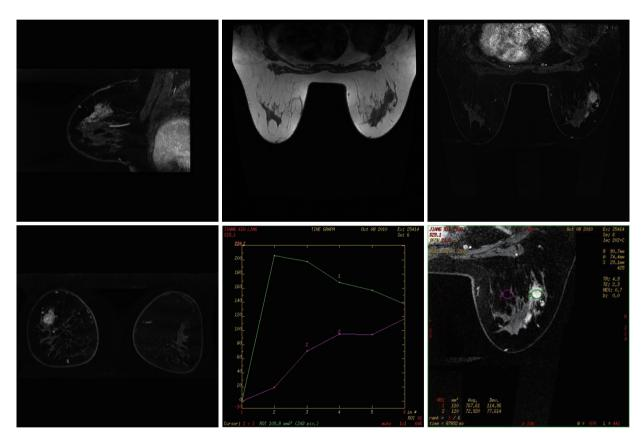

Figure 11 Segmental distribution is observed on sagittal view. If the features of a mass are identified, the lesion can be treated as a mass firstly, so that both ADC value and TIC have their references and the measurements can yield more stable results

Cite this article as: Cheng L, Li X. Breast magnetic resonance imaging: kinetic curve assessment. Gland Surg 2013;2(1):50-53. doi: 10.3978/j.issn.2227-684X.2013.02.04