

Lymph node transfer combined with deep inferior epigastric perforators and transverse rectus abdominis myocutaneous procedures: a systematic review

Antonio J. Forte¹, Gabriela Cinotto¹, Daniel Boczar¹, Maria T. Huayllani¹, Xiaona Lu², Oscar J. Manrique³, Sarah A. McLaughlin⁴

¹Division of Plastic Surgery and Robert D. and Patricia E. Kern Center for the Science of Health Care Delivery, Mayo Clinic, Jacksonville, FL, USA; ²Division of Plastic and Reconstructive Surgery, Yale School of Medicine, New Haven, CT, USA; ³Division of Plastic Surgery, Mayo Clinic, Rochester, MN, USA; ⁴Department of Surgery, Mayo Clinic, Jacksonville, FL, USA

Contributions: (I) Conception and design: AJ Forte, G Cinotto; (II) Administrative support: AJ Forte; (III) Provision of study materials or patients: None; (IV) Collection and assembly of data: G Cinotto, D Boczar, MT Huayllani; (V) Data analysis and interpretation: G Cinotto, D Boczar, OJ Manrique, X Lu, SA McLaughlin; (VI) Manuscript writing: All authors; (VII) Final approval of manuscript: All authors.

Correspondence to: Antonio J. Forte, MD, PhD, MS. Division of Plastic Surgery and Robert D. and Patricia E. Kern Center for the Science of Health Care Delivery, Mayo Clinic, 4500 San Pablo Road, Jacksonville, FL 32224, USA. Email: ajvforte@yahoo.com.br.

Abstract: The surgical treatment of lymphedema can be conducted alone or in combination with microsurgical autologous breast reconstruction. We performed a systematic review of the literature at PubMed database regarding autologous breast reconstruction for deep inferior epigastric perforators (DIEP) or muscle-sparing transverse rectus abdominis myocutaneous (ms-TRAM) and vascularized lymph node transfer (VLNT) in patients with lymphedema following breast cancer surgery. We hypothesized that autologous breast reconstruction combined with VLNT has positive outcomes. Eligibility criteria included investigations reporting data studies evaluating female patients with lymphedema in an upper extremity after breast cancer who underwent autologous breast reconstruction combined with VLNT. The search resulted in 93 potential papers, but only 6 studies fulfilled the study eligibility criteria. The total number of patients was 103. Most of the studies evaluated the outcomes in patients treated with DIEP or ms-TRAM combined with VLNT. The studies described groin lymph node transfer as treatment for lymphedema. In most of the studies, all patients reported a reduction of arm circumference, volume, and symptoms of the upper extremity with lymphedema comparing the preoperative to the postoperative period. Overall, patients experienced successful breast reconstruction. All authors reported reduction of the circumferential size of the affected upper limb, as well as a decrease in cellulitis, in addition to favorable breast reconstruction results.

Keywords: Breast cancer; breast reconstruction; lymphedema; lymph node transfer; lymph node flap; lymph node graft; deep inferior epigastric perforators (DIEP); muscle-sparing transverse rectus abdominis myocutaneous (ms-TRAM)

Submitted Nov 18, 2019. Accepted for publication Feb 05, 2020. doi: 10.21037/gs.2020.02.11 View this article at: http://dx.doi.org/10.21037/gs.2020.02.11

Introduction

The number of breast cancer cases exceeded 231,000 in 2015 alone (1). Approximately 30% of breast cancer survivors have lymphedema, which is a severe and disabling sequela secondary to breast cancer. Lymphedema affects

140 to 200 million people worldwide and can manifest as severe arm edema, skin ulceration, pain, dysfunction, lipodermatosclerosis, and occasionally lymphangiosarcoma (2,3). According to the International Society of Lymphology (ISL), lymphedema receives a classification of I to V,

Forte et al. Lymph node transfer combined with DIEP and TRAM

in ascending order of severity (4). The development of lymphedema is associated with number of lymph node resections, seroma, obesity, radiotherapy, and wound infection (5,6). Lymphedema is found in approximately 6% to 49% of patients who undergo axillary lymph node dissection and 2% to 7% of patients who undergo sentinel lymph node biopsy (3,7).

Surgical treatment options can be divided into two groups. One group includes nonphysiologic procedures which aim to reduce volume (liposuction or Charles operation). These procedures are reserved for patients who have a nonfunctioning lymphatic system. The other group consists of physiologic procedures that aim to restore the lymphatic circulation (8).

The surgical treatment of lymphedema can be conducted alone or in combination with microsurgical autologous breast reconstruction. We performed a systematic review of the literature regarding autologous breast reconstruction for deep inferior epigastric perforators (DIEP), musclesparing transverse rectus abdominis myocutaneous (ms-TRAM), and vascularized lymph node transfer (VLNT) in patients with lymphedema following breast cancer surgery. We hypothesized that autologous breast reconstruction combined with VLNT has positive outcomes.

Methods

Search strategy

Two reviewers (Gabriela Cinotto, Daniel Boczar) performed independent searches using the PubMed database without timeframe limitations, initially through title and abstract descriptions and then by full-text review. Disagreements regarding article identification and final selection for inclusion of the literature were resolved by another reviewer (Antonio J. Forte). The search was done using the following keywords: "breast cancer lymphedema" AND "lymph node transfer" OR "lymph node graft" OR "lymph node flap". The bibliographic reference list of the studies that fulfilled the study eligibility criteria were also examined in order to include articles not present in our initial search. This study followed the guidelines outlined in the Preferred Reporting Items for Systematic reviews and Meta-Analyses (PRISMA flowchart).

Selection criteria

Eligibility criteria included investigations reporting data

studies evaluating female patients with lymphedema in upper extremity after breast cancer, who underwent autologous breast reconstruction combined with VLNT. Therefore, we excluded papers that did not report autologous breast reconstruction combined with VLNT. Abstracts, presentations, reviews, meta-analyses, case reports, nonclinical studies, and studies with less than 5 patients were also excluded.

Data extraction and processing

Extracted data included the year of study, country, population, surgical technique, average operation time, circumference/volume-reduction/symptoms, lymphoscintigraphy, complications, and additional interventions. Data extraction from articles, tables, and figures was performed by 2 reviewers (Gabriela Cinotto, Daniel Boczar), with the accuracy of data entry confirmed by an additional reviewer (Antonio J. Forte).

Results

Our search yielded 93 potential studies in the literature, but only 6 studies fulfilled eligibility criteria (Figure 1, Table 1) (8-13). All included studies were published between March 2012 and May 2019. The autologous breast reconstruction combined with VLNT was described by authors from different countries: 3 studies were from Europe, 1 study from China, 1 from Brazil, and 1 from the United States. Four studies evaluated the outcomes in patients treated with DIEP or ms-TRAM combined with VLNT, with exception of 2 studies which analyzed 2 cohorts of patients, 1 of which underwent isolated VLNT without breast reconstruction (8,13). These patients were excluded from our systematic review. The total number of patients was 103. The patients' ages ranged from 31 to 70 years old and the followup period ranged from 3 to 64 months. The population included patients with initial lymphedema symptoms, for which the duration varied from 6 to 182 months before the surgical treatment.

All 6 studies described groin VLNT as treatment for lymphedema. Two different breast reconstructions were described: DIEP and ms-TRAM. Patients who underwent DIEP were reported in all of the studies, while ms-TRAM patients were reported by only 3 authors. Two authors reported the average time of the procedure (range, 255 to 555 minutes) (9,13). In most of the studies, all patients reported a reduction of arm circumference, volume, and

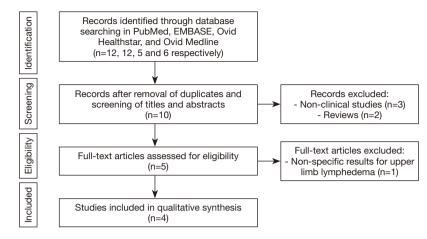

Figure 1 Preferred reporting items for systematic reviews and meta-analyses (PRISMA) diagram.

symptoms of the upper extremity with the lymphedema comparing the preoperative to the postoperative period. Nonetheless, in 3 studies, 6 patients did not notice any arm circumference reduction during the follow-up period (9,11,13). De Brucker *et al.* reported a single patient with worsening symptoms during the follow-up period (13). Complications were reported by different authors, with major complications being venous thrombosis of abdominal flap, partial flap necrosis, and complete flap failure in 2 patients who presented with flap infection (10,13). Studies also reported minor complications such as seroma and delayed abdominal wound closure at the donor site. Lymphoscintigraphy was described as a diagnostic method used during the follow-up period to evaluate the patients by Saaristo *et al.* (9) and Chen *et al.* (11).

Discussion

This systematic review found that lymphedema improved significantly after VLNT combined with DIEP or ms-TRAM. Although breast reconstruction combined with VLNT it is a promising treatment but requires more extensive studies to validate its utility. The analyzed studies recommended this reconstructive method for all mastectomy patients with lymphedema and for patients who will undergo late breast reconstruction following radiotherapy (12). These procedures can also be performed as a preventive method for lymphedema, considering that the symptoms may occur years after mastectomy. Furthermore, performing both procedures at once allows each patient to avoid undergoing more than one procedure. According to Siotos *et al.*, patients affected with breastcancer related lymphedema were more likely to experience improvement after autologous breast reconstruction, regardless of whether VLNT was performed simultaneously. That being said, if VLNT was included in the procedure, it was noted a 4-fold increase in the chance of patients reporting a positive outcome (14).

Although the exact mechanism of lymphedema improvement after simultaneous breast reconstruction is still unclear, some theories have been suggested. It is believed that lymphatic vessels release growth factors after the VLNT, inducing regrowth of the lymphatic network. Moreover, there is a suction mechanism combined with an internal pump which is driven by hydrostatic force that arises in the flap after arterial anastomosis into the recipient's wound site, and the suction occurs by the low-pressure of the venous drainage at the recipient vein (10,13,15,16).

Our findings indicated that after 2015, several authors have elected to conduct anastomosis with the mammary vessels rather than thoracodorsal vessels, because of factors such as the pedicle orientation, central placement, shape of the vessel, and the possibility to perform a latissimus dorsi flap in case of free flap failure. One important issue to consider when performing LNT is that the careful isolation of the groin lymph nodes should be done. The number of lymph nodes found in the groin area is quantitatively large, and selective lymph node removal from the lower abdomen reduces the risk of developing lymphedema in the lower limbs secondary to VLNT. The preferred practice involves sites that present more substantial numbers of lymph nodes and with multiple drainage sources, or when the lymph nodes that will be removed do not represent a major drainage function of the donor region.

Author	Demographic data	Follow up period	Population	Intervention	Average operation time	Circumference/ symptomatic/volume reduction	Lymphoscintigraphy	Complications	Additional interventions
Saaristo (9), 2012 Finland	9 patients; LNT/DIEP =4; LNT/ms-TRAM flap =5; mean age: 50 (range, 31–65) years	S S	Breast cancer with axillary lymphadenectomy and RT; symptoms 1 year before the reconstruction: 7 patients; few months before surgery: 2 patients	Microvascular free lower abdominal flap breast (DIEP or ms-TRAM) reconstruction + lymph node fransfer (groin flap-LN flap)- LN-BR flap	426 (range, 385–495) minutes	Reduction: 7 patients; no change: 2 patients; 0% of erysipelas infections	3 and 6 months; improved flow: 5 patients (1 improve only distal flow); no effect: 1 patient	Seroma drainage of the axillary wound patients: 2; seroma drainage of the abdominal wound patient: 1; displayed delayed abdominal wound closure: 2 patients	Preoperative physiotherapy and compression garments b patients; physiotherapy and compression garments
Dancey (10), 2013 UK	18 patients	Ranged from 4 to 22 months (mean of 14)	Lymphedema after breast cancer; NS the population characteristics	Chimeric vascularized groin lymph node flap + DIEP flap	S	Quality of life measure for lymphedema (LYMQOL) besides the circumference: significant reduction in all domains, increase in quality of life score	SZ	DIEP flap failure: 1 patient, after infection, causes by flap thrombosis; seromas at the groin area: 2 patients	SZ
Chen (11), 2014 China	10 patients; TRAM flap: 7 patients; DIEP flap: 3 patients; age: 36 to 50 years		6 patients accept radiotherapy; severe lymphedema: 4 patients; moderate lymphedema: 2 patients	Modified DIEP or TRAM + lymph node transfer (groin flap)	S	No changes: 1 patient; reduction: 7 patients; 100% reduction: 1 patient; mean reduction was 2.122 to 2.331 cm	Before and 12 months after the operation; decreased stasis and improved lymphatic return	Breast reconstruction have delayed wound healing: 1 patient	Elastic bandages: for 1 year as an adjuvant therapy
Nguyen (12), USA USA	29 patients; Mean DIEP flap: 12 follow- patients; TRAM up of 1 flap: 17 patients; (range, mean age of the 3–33) patients was 52 months (range, 31–69) years	Mean follow- up of 11 s; (range, a 3–33) ? months	Axillary lymph node dissections: 93% patients; radiotherapy: 27 patients; average duration of lymphedema: 3.3 (range, 1–14) years	VLNT + (MBR)	S	Symptomatic improvement: 23 patients (79%); mean differential volumes: 21% to 10% with 12 months	S	Recipient (24%): delayed wound healing: 3 patients: partial mastectomy flap necrosis: 1 patient; venous thrombosis: 1 abdominal flap with successfully salvaged; donor (20%): groin seroma, garment- controlled,	S

524

Forte et al. Lymph node transfer combined with DIEP and TRAM

TATAT	TADIC I (COMMINGU)								
Author	Demographic data	Follow up period	Population	Intervention	Average operation time	Circumference/ symptomatic/volume reduction	Lymphoscintigraphy Complications	Complications	Additional interventions
De Brucker (13), 2016 Belgium	Total: 25; DIEP/LNT: 22 patients; average age was 49 (range, 33 to 70) years	Average time: 29 (range, 8 to 64) months	Average Axillary time: 29 lymphadenectomy (range, 8 to 100% patients; 64) months ISL: stage 1 or stage 2 BCR	Simultaneous vascularized lymph node; transfer and DIEP filap breast reconstruction	Unilateral: 365 (range, 255 to 540) minutes; bilateral: 515 (range, 475 to 555) minutes	Lymphedema-27 questionnaire score: mean of 44±18 to 26±16 (P<0.001); improved upper limb lymphedema-27 questionnaire scores: 21 patients (84%); no changes: 3 (12%); reported worsening: 1 patient (4%)	හ ප	Donor site: patients had a seroma: 3; patients had donor-site wound breakdowns: 4; Recipient site: lose the flap after infection: 1 patient	Preoperative compression therapy; postoperative physiotherapy and compression therapy
Montag (8), 2019 Brazil	Total: 24 patients; DIEP/LNT: 15 patients; mean age was 52.8 (38–68; SD =8.89) years	24 months	24 months Lymphedema: grade 1: 6 patients; grade 2:15 patients; grade 3: 5 patients; mean time between diagnosis and surgical treatment: 43.6 (range, 5-170; SD =47.61) months	DIEP-flap associated with the groin lymph node flap	S N	Mean volume loss: 20.1% (range: -66% to 90%; volume reduction: 20.6%; SD =44.89%); no cellulites episodes was reported at postoperative period	S	S	Complex decongestive therapy preoperative and postoperative

VLNT, vascularized lymph node transfer; LN, lymph node; ms-TRAM, muscle-sparing transverse rectus abdominis musculocutaneous; DIEP, deep inferior epigastric perforators; MBR, microvascular breast reconstruction; BCR, breast cancer related; ISL, International Society of Lymphology.

Gland Surgery, Vol 9, No 2 April 2020

The included articles described different surgical techniques for DIEP or ms-TRAM combined with VLNT. Saaristo et al. (9) described a modified DIEP or ms-TRAM flap containing the lymphatic tissue with the pedicle from a contralateral inguinal area (the defect) and the lymphatic tissue accompanying the lymphatic vessels, lymph nodes, adipose tissue from the groin (surrounding the superficial circumflex iliac artery or its perforators), and dual vascular pedicles including inferior epigastric artery/vein and the superficial circumflex iliac artery/vein. Dancey et al. (10) described a chimeric technique, which is similar to the Saaristo et al. (9), in which both authors described an end-toend anastomosis to the deep inferior epigastric vessels to the thoracodorsal vessels. However, they preserved the superficial inferior epigastric vessels rather than the superficial circumflex iliac vessels, which to maintain the vascularization of the lymph nodes. Chen et al. (11) implemented ipsilateral or contralateral lymphatic tissue flap from the DIEP or ms-TRAM, depending on the lymph nodes' location to the inferior epigastric vessel. If the lymph node was ipsilateral to the DIEP or ms-TRAM flap, it was preferred to take 1 pedicle. On the contrary, is when the lymphatic tissue is contralateral, a bilateral vascular pedicle to warrant the flap nutrition was preferred. The anastomosis occurring at the recipient site utilizes the thoracodorsal vessels, which did not undergo anastomoses of the superficial circumflex iliac vessels because the perfusion of the DIEP or ms-TRAM observed during the procedure was sufficient.

Nguyen et al. (12) described a different technique for LNT and DIEP. In a bilateral reconstruction, each DIEP flap and VLNT should be anastomosed to its respective thoracodorsal vessel. On the other hand, for a unilateral reconstruction without flap violation of the midline, the ipsilateral DIEP flap (to the breast defect) and contralateral lymph node flap is recommended. To anastomose the abdominal flap pedicle to the internal mammary vessels a 180° rotation will need to be performed. To prevent venous congestion after implantation of the DIEP flap, Nguyen et al. state that a venous anastomosis of the lymph node flap at the axial should be performed along with an arterial anastomosis, if possible. If an ipsilateral DIEP (from the breast defect) and contralateral VLNT is not feasible, for instance, a C-section or any surgery that affected the midline vascularization of the abdomen, an ipsilateral LNT flap and a contralateral DIEP flap to the mastectomy. In this case, the DIEP flap should be rotated an extra 90° using the internal mammary vessels for the DIEP flap, requiring a longer pedicle for the rotation and making this flap design

Forte et al. Lymph node transfer combined with DIEP and TRAM

harder to execute. The lymph node flap can be anastomosed to recipient vessels, similar to the procedure described previously for the contralateral vascularized LNT.

De Brucker *et al.* (13) performed an anastomosis of the DIEP flap with the mammary vessels and the VLNT flap with the branch of the thoracodorsal vessels or with the thoracodorsal vessels itself. Montag *et al.* (8), compared to De Brucker *et al.* (13), suggested a second venous anastomosis at the axial to improve the flap's venous drainage. Montag *et al.* performed the VLNT flap at the same side of the DIEP flap and the recipient vessels were the internal thoracic artery and vein. Usually, the VLNT is perfused via the abdominal flap pedicle since they are on the same side, and an arterial anastomosis for the lymph node flap is unnecessary (12).

Our systematic review reports all the English-language manuscripts found to date in PubMed that evaluated autologous breast reconstruction combined with LNT procedures. We recognize the limitations to our study. The number of patients evaluated was small after applying the inclusion and exclusion criteria and the lack of prospective, randomized studies and the non-standardization of the obtained results make it difficult to create protocols. Also, we could not quantitatively evaluate the circumference or volume reduction, as well as cellulitis rate reduction, since several authors did not quantify it in detail.

Despite these limitations, we believe that autologous breast reconstruction combined with VLNT is a promising technique which portrayed good results. We also suggest future retrospective and prospective studies in order to enrich the evidence to support this practice.

Conclusions

In summary, patients experienced successful breast reconstruction, and the majority demonstrated subjective improvements in their lymphedema after reconstruction. The authors presented good results with reduction of the circumferential size of the affected upper limb, in addition to reduction of the infectious intercurrences such as cellulitis.

Acknowledgments

Funding: This study was supported by the Plastic Surgery Foundation, the Mayo Clinic Center of Individualized Medicine and Mayo Clinic Robert D. and Patricia E. Kern Center for the Science of Health Care Delivery.

Footnote

Provenance and Peer Review: This article was commissioned by the Guest Editors (Xiaona Lu, Antonio Jorge Forte) for the series "Lymphedema" published in *Gland Surgery*. The article was sent for external peer review organized by the Guest Editors and the editorial office.

Conflicts of Interest: All authors have completed the ICMJE uniform disclosure form (available at http://dx.doi. org/10.21037/gs.2020.02.11). The series "Lymphedema" was commissioned by the editorial office without any funding or sponsorship. XL serves as the unpaid editorial board member of *Gland Surgery* from Aug 2019 to Jul 2021 and served as the unpaid Guest Editor of the series. AJF served as the unpaid Guest Editor of the series. The other authors have no other conflicts of interest to declare.

Ethical Statement: The authors are accountable for all aspects of the work in ensuring that questions related to the accuracy or integrity of any part of the work are appropriately investigated and resolved.

Open Access Statement: This is an Open Access article distributed in accordance with the Creative Commons Attribution-NonCommercial-NoDerivs 4.0 International License (CC BY-NC-ND 4.0), which permits the non-commercial replication and distribution of the article with the strict proviso that no changes or edits are made and the original work is properly cited (including links to both the formal publication through the relevant DOI and the license). See: https://creativecommons.org/licenses/by-nc-nd/4.0/.

References

- Chen L, Zhang J, Chen J, et al. Post-operative radiotherapy is beneficial for T1/T2 triple negative breast cancer patients with four or more positive lymph nodes. Oncotarget 2017;8:42917-25.
- Newman B, Lose F, Kedda MA, et al. Possible genetic predisposition to lymphedema after breast cancer. Lymphat Res Biol 2012;10:2-13.
- Gallagher K, Marulanda K, Gray S. Surgical intervention for lymphedema. Surg Oncol Clin N Am 2018;27:195-215.
- International Society of Lymphology. The diagnosis and treatment of peripheral lymphedema: 2013 Consensus Document of the International Society of Lymphology. Lymphology 2013;46:1-11.
- 5. Kuehn T, Klauss W, Darsow M, et al. Long-term morbidity following axillary dissection in breast cancer

patients--clinical assessment, significance for life quality and the impact of demographic, oncologic and therapeutic factors. Breast Cancer Res Treat 2000;64:275-86.

- 6. Vignes S, Blanchard M, Yannoutsos A, et al. Complications of autologous lymph-node transplantation for limb lymphoedema. Eur J Vasc Endovasc Surg 2013;45:516-20.
- 7. Patel KM, Manrique O, Sosin M, et al. Lymphatic mapping and lymphedema surgery in the breast cancer patient. Gland Surg 2015;4:244-56.
- Montag E, Okada AY, Arruda EGP, et al. Influence of vascularized lymph node transfer (VLNT) flap positioning on the response to breast cancer-related lymphedema treatment. Rev Col Bras Cir 2019;46:e2156.
- Saaristo AM, Niemi TS, Viitanen TP, et al. Microvascular breast reconstruction and lymph node transfer for postmastectomy lymphedema patients. Ann Surg 2012;255:468-73.
- Dancey A, Nassimizadeh A, Nassimizadeh M, et al. A chimeric vascularised groin lymph node flap and DIEP flap for the management of lymphoedema secondary to breast cancer. J Plast Reconstr Aesthet Surg 2013;66:735-7.
- Chen R, Mu L, Zhang H, et al. Simultaneous breast reconstruction and treatment of breast cancer-related upper arm lymphedema with lymphatic lower abdominal flap. Ann Plast Surg 2014;73 Suppl 1:S12-7.
- 12. Nguyen AT, Chang EI, Suami H, et al. An algorithmic approach to simultaneous vascularized lymph node transfer with microvascular breast reconstruction. Ann Surg Oncol 2015;22:2919-24.
- De Brucker B, Zeltzer A, Seidenstuecker K, et al. Breast cancer-related lymphedema: quality of life after lymph node transfer. Plast Reconstr Surg 2016;137:1673-80.
- Siotos C, Hassanein AH, Bello RJ, et al. Delayed breast reconstruction on patients with upper extremity lymphedema: a systematic review of the literature and pooled analysis. Ann Plast Surg 2018;81:730-5.
- 15. Becker C, Assouad J, Riquet M, et al. Postmastectomy lymphedema: long-term results following microsurgical lymph node transplantation. Ann Surg 2006;243:313-5.
- Cheng MH, Huang JJ, Nguyen DH, et al. A novel approach to the treatment of lower extremity lymphedema by transferring a vascularized submental lymph node flap to the ankle. Gynecol Oncol 2012;126:93-8.

Cite this article as: Forte AJ, Cinotto G, Boczar D, Huayllani MT, Lu X, Manrique OJ, McLaughlin SA. Lymph node transfer combined with deep inferior epigastric perforators and transverse rectus abdominis myocutaneous procedures: a systematic review. Gland Surg 2020;9(2):521-527. doi: 10.21037/gs.2020.02.11