Multinodular liver involvement in Abernethy syndrome

Caterina Cusumano, Luciano De Carlis

Milan Surgery and Abdominal Transplantation Division, Niguarda Ca' Granda Hospital, Italy *Correspondence to:* Caterina Cusumano, MD. Niguarda Ca Granda Hospital, Surgery and Abdominal Transplantation Division, Piazza Maggiore 3, 20162 Milano, Italy. Email: caterinacusumano.e@gmail.com.

Submitted Feb 21, 2017. Accepted for publication Mar 06, 2017. doi: 10.21037/hbsn.2017.03.08 View this article at: http://dx.doi.org/10.21037/hbsn.2017.03.08

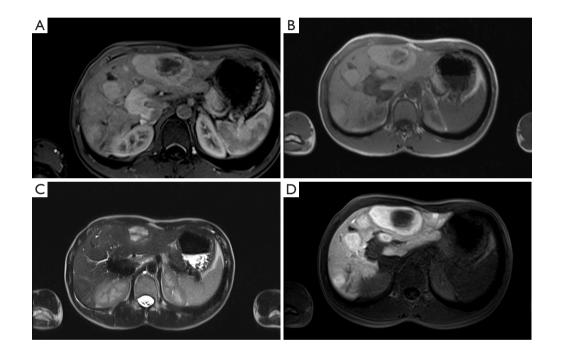

A 15-year-old male child with the radiological finding of multiple hepatic nodules associated to a slight elevation of AST, ALT and GGT was referred to our institution. Tumor serum markers were normal.

A MRI revealed multiple bilobar liver nodules, ranging from 1.5 to 8 cm. The dynamic study showed a gross vascular structure (the fistula, asterix) at the hylum in relation with ICV and the common portal trunk. Intra-hepatic portal branches were not recognisable (Panel A). All the findings were suggestive of Regenerative Nodular Hyperplasia in a Porto-Cava shunt setting, but the radiological behaviour of the biggest nodule [wide necrotic-looking fluid content in T1 and haemorrhagic signal in T2 (Panels B,C) and hypointensity in the hepatospecific phase (Panel D)] was suggestive for degeneration, so we performed a left lobectomy.

At the microscopic examination, a complex Regenerative Multinodular Hyperplasia was found without any dysplasia, compatible with those associated with vascular malformations.

HepatoBiliary Surgery and Nutrition, Vol 6, No 3 June 2017

Acknowledgements

None.

Footnote

Conflicts of Interest: The authors have no conflicts of interest to declare.

Informed Consent: Written informed consent was obtained from the patient for publication of this article and any accompanying images. A copy of the written consent is available for review by the editor-in-chief of this journal.

Cite this article as: Cusumano C, De Carlis L. Multinodular liver involvement in Abernethy syndrome. HepatoBiliary Surg Nutr 2017;6(3):210-211. doi: 10.21037/hbsn.2017.03.08