How to deal with complicate hilar or interlobar lymphadenopathy during video-assisted thoracoscopic surgery lobectomy

Zhenrong Zhang, Deruo Liu, Yongqing Guo, Tong Bao, Fei Xiao, Qianli Ma, Chaoyang Liang

Department of Thoracic Surgery, China Japan Friendship Hospital, Beijing 100029, China

Contributions: (I) Conception and design: C Liang, Z Zhang; (II) Administrative support: D Liu; (III) Provision of study materials or patients: D Liu, Y Guo; (IV) Collection and assembly of data: T Bao, F Xiao, Q Ma; (V) Data analysis and interpretation: Z Zhang; (VI) Manuscript writing: Z Zhang, C Liang; (VII) Final approval of manuscript: All authors.

Correspondence to: Dr. Chaoyang Liang. Department of Thoracic Surgery, China Japan Friendship Hospital, No. 2, Yinghua East Rd, Chaoyang District, Beijing 100029, China. Email: chaoyangliang8@yahoo.com.

Background: Lobectomy via video-assisted thoracoscopic surgery (VATS) is steadily becoming more commonplace. Concerns regarding oncologic effectiveness are focused on the ability to achieve complete lymphadenectomy using VATS technique. Effective VATS lymphadenectomy depends on a comprehensive understanding of the anatomy.

Methods: In this report, we would provide comprehensive surgical techniques on the management of complicate hilar or interlobar lymphadenectomy via VATS.

Results: Two cases of VATS lymphadenectomy were shown in this study. Various techniques have been adapted for lymphadenectomy with VATS. VATS lymphadenectomy is equivalent to dissection via thoracotomy when performed by experienced surgeons. Thoracic surgeons should keep in mind that to handle the sophisticated lymph node (LN) situation could be a tedious and rough job.

Conclusions: Lymphadenectomy is a crucial element of staging for early stage non-small cell lung cancer patients. During VATS lobectomy, lymphadenectomy must be performed safely and effectively, with oncologic results comparable with those of open procedures.

Keywords: Video assisted thoracoscopy; video-assisted thoracoscopic surgery (VATS); lymphadenectomy

Received: 14 December 2015; Accepted: 24 December 2015; Published 21 January 2016. doi: 10.3978/j.issn.2221-2965.2016.01.01 View this article at: http://dx.doi.org/10.3978/j.issn.2221-2965.2016.01.01

Introduction

Lobectomy via video-assisted thoracoscopic surgery (VATS) is steadily becoming more commonplace and has been shown to be associated with at least equivalent postoperative outcomes, as well as equivalent oncologic outcomes in early-stage lung cancer (1). Concerns regarding oncologic effectiveness are focused on the ability to achieve complete lymph node (LN) dissection using this minimally invasive technique (2). Effective VATS lymphadenectomy depends on a comprehensive understanding of the anatomy, including the correct nomenclature that was defined by staging (3) and treatment guidelines (4).

Difficulties in lymphadenectomy were the most popular reasons of conversions from VATS to thoracotomy (5).

In this report, we would provide comprehensive surgical techniques on the management of complicate hilar or interlobar lymphadenectomy via VATS.

Case report

A 65-year-old man with pulmonary adenocarcinoma (cT2aN1M0) underwent a left upper lobectomy with VATS. For VATS, 4th and 8th intercostal incisions were adopted. Enlarged hilar LN was met when left upper pulmonary vein (PV) was dissected (*Figure 1*). By retracting the surrounding fatty tissue of LN, space between hilar LN and PV was exposed with electric hook and suction. Delicate dissection technique was used to avoid injury to the upper PV before

Page 2 of 3

Video 1. Dissection of the formation of

Figure 1 Dissection of hilar lymph node that was near left superior pulmonary vein (6). To expose the superior vein of left lung, hilar lymph node (LN) on the left side was dissected with suction and electric hook. By retracting the surrounding fatty tissue of LN, space between hilar LN and pulmonary vein (PV) was exposed. Available online: http://www.asvide.com/articles/774

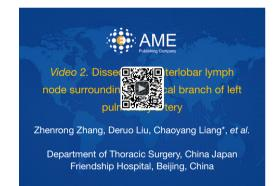

Figure 2 Dissection of interlobar lymph node surrounding the apical branch of left pulmonary artery (7). During left upper lobectomy, the apical artery of left lung was surrounded by lymph nodes (LN). To expose this branch of pulmonary artery (PA), the LN surrounded was pushed towards the distal end of apical artery with suction. After that, we dissected the apical artery with endostapler (Endoscopic Linear Cutters and Reloads, ATW45). Available online: http://www.asvide.com/articles/775

the enlarged hilar LN was enblock removed.

A 71-year-old woman with pulmonary adenocarcinoma (cT1bN0M0) also underwent a left upper lobectomy with VATS (*Figure 2*). 4th and 8th intercostal incisions were adopted same as before. Enlarged interlobar LN was met when apical pulmonary artery (PA) was dissected. With suction and electric hook, the enlarged LN was pushed towards to the distal terminal of artery. Endostapler

Zhang et al. Technique improvement under VATS

(Endoscopic Linear Cutters and Reloads, ATW45) was used after space between PA and apical branches were exposed.

Discussion

Various techniques have been adapted for lymphadenectomy with VATS, in addition to the improvements of VATS technique and instruments. VATS lymphadenectomy is equivalent to dissection via thoracotomy when performed by experienced surgeons. While LN interference is one of the most important factors affecting the conversion of VATS lobectomy to open thoracotomy (8,9). Enlarged LN that could obscure adjacent anatomic structures, and increase the difficulty in endoscopic maneuver might be met during dissection of vessels or bronchus. Usually the enlarged LN should be removed first to facilitate this procedure. Thoracic surgeons should keep in mind that to handle the sophisticated LN situation could be a tedious and rough job.

When the LN were closely adjacent to the vascular sheath and sufficient vascular dissection seemed not possible, even after incising the vascular sheath, sharp dissection might be performed with conventional thoracotomy instruments thoracoscopically. If necessary, the ipsilateral mainstream of PA should be dissected and clipped with an occlusion clamp and the blood vessel repaired after sharp dissection or ligated from the distal end.

Some LNs are quite hard, and closely adherent to the peripheral vessels and bronchus, easily met with patients had prior tuberculosis or others inflammation. In this circumstance, the surrounding tissue of LN could be clamped to help retracting interlobar LN away from PA. Sharp dissection technique was used to dissect the LN towards the distal end to expose the interspace. While if the endostapler could not get through the space, the hem-o-lok might be used as an alternate. After two hem-o-loks were placed on the proximal part of artery, and one on the distal part, the branches were dissected. Also breaking the hard core of LN with suitable forceps before the dissection could be helpful for separating the LN from peripheral tissue.

While sometimes it might be impossible to enblock dissect the hilar or interlobar LN to expose the space between PA and its branches, as the LN adhered to the artery tightly and no further space could be exposed. Then interoperative LN biopsy should be recommended before dissection. With negative ice pathological result, the LN could be dissected sharply with major part including hard core removed, and only the outer membrane of the LN that tightly adhered was

Journal of Visualized Surgery

retained. Then relative vessel branch or bronchus could be dissected either by endostapler or hum-o-lock.

Conclusions

Lymphadenectomy is a crucial element of staging for early stage non-small cell lung cancer patients. During VATS lobectomy, lymphadenectomy must be performed safely and effectively, with oncologic results comparable with those of open procedures.

Acknowledgements

We do not have any relevant financial interests, relationships, or financial conflicts in the past and for the future.

Footnote

Conflicts of Interest: The authors have no conflicts of interest to declare.

Informed Consent: Written informed consent was obtained from the patient. A copy of the written consent is available for review by the Editor-in-Chief of this journal.

References

1. Yan TD, Black D, Bannon PG, et al. Systematic review and meta-analysis of randomized and nonrandomized trials on safety and efficacy of video-assisted thoracic surgery lobectomy for early-stage non-small-cell lung cancer. J

doi: 10.3978/j.issn.2221-2965.2016.01.01

Cite this article as: Zhang Z, Liu D, Guo Y, Bao T, Xiao F, Ma Q, Liang C. How to deal with complicate hilar or interlobar lymphadenopathy during video-assisted thoracoscopic surgery lobectomy. J Vis Surg 2016;2:16. Clin Oncol 2009;27:2553-62.

- 2. Zhang Z, Zhang Y, Feng H, et al. Is video-assisted thoracic surgery lobectomy better than thoracotomy for early-stage non-small-cell lung cancer? A systematic review and meta-analysis. Eur J Cardiothorac Surg 2013;44:407-14.
- Mountain CF, Dresler CM. Regional lymph node classification for lung cancer staging. Chest 1997;111:1718-23.
- 4. Ettinger DS, Akerley W, Bepler G, et al. Non-small cell lung cancer. J Natl Compr Canc Netw 2008;6:228-69.
- Nakamura Y, Iwazaki M, Watanabe R, et al. Pulmonary inflammatory pseudotumor observed by bronchoscopy and resected using video-assisted thoracic surgery. Gen Thorac Cardiovasc Surg 2013;61:234-7.
- Zhang Z, Liu D, Liang C, et al. Dissection of hilar lymph node that was near left superior pulmonary vein. Asvide 2016;3:023. Available online: http://www.asvide.com/ articles/774
- Zhang Z, Liu D, Liang C, et al. Dissection of interlobar lymph node surrounding the apical branch of left pulmonary artery. Asvide 2016;3:024. Available online: http://www.asvide.com/articles/775
- Samson P, Guitron J, Reed MF, et al. Predictors of conversion to thoracotomy for video-assisted thoracoscopic lobectomy: a retrospective analysis and the influence of computed tomography-based calcification assessment. J Thorac Cardiovasc Surg 2013;145:1512-8.
- Sagawa M, Sato M, Sakurada A, et al. A prospective trial of systematic nodal dissection for lung cancer by videoassisted thoracic surgery: can it be perfect? Ann Thorac Surg 2002;73:900-4.