

Long-term sequelae of inflatable penile prosthesis: clinical characteristics of patients who develop distal cylinder tip extrusion

Jorge L. Fuentes, Yooni A. Yi, Michael T. Davenport, Rachel L. Bergeson, Ellen E. Ward, Allen F. Morey

Department of Urology, University of Texas Southwestern Medical Center, Dallas, TX, USA

Contributions: (I) Conception and design: YA Yi, AF Morey, MT Davenport, JL Fuentes; (II) Administrative support: None; (III) Provision of study materials or patients: AF Morey; (IV) Collection and assembly of data: JL Fuentes, YA Yi, RL Bergeson; (V) Data analysis and interpretation: JL Fuentes, YA Yi; (VI) Manuscript writing: All authors; (VII) Final approval of manuscript: All authors

Correspondence to: Allen F. Morey, MD. Department of Urology, UT Southwestern Medical Center, 5323 Harry Hines Blvd., Dallas, TX 75390-9110, USA. Email: allen.morey@utsouthwestern.edu.

Background: Impending distal cylinder tip extrusions (DCTE) make up approximately 5-33% of all inflatable penile prosthesis (IPP) reoperations. While there have been a few case reports of DCTE in patients with diabetes and trauma, the current literature regarding risk factors for DCTE is limited. In this study, we examined the long-term sequelae among a large cohort of IPP patients to identify clinical risk factors for impending DCTE.

Methods: A retrospective review was completed of our single surgeon IPP database of 797 IPP placement cases from the years 2007 to 2018. We identified those who had a surgical intervention for a confirmed DCTE. Infected prostheses were excluded. The primary clinical end point of this study was to identify the time to extrusion repair from original penile prosthesis placement. Secondary clinical end points included location of extrusion and presence of corporal fibrosis.

Results: Between the years 2007 to 2018, 26 cases (3%) of impending or complete cylinder extrusions were identified in our IPP database (n=797). The mean age at initial IPP placement was 58 years, compared to a mean of 66 years at the time of extrusion. The mean time from initial placement to extrusion repair surgery was 8.4 years (median 5.5 years). Most patients (15/26, 57.7%) had a history of prior IPP placement, five of whom had two or more prior prostheses. Location among the 26 extrusions varied—12 (46.2%) lateral, 9 (34.6%) distal urethra, 2 (7.7%) glanular, 2 (7.7%) mid-shaft, and 1 (3.8%) coronal sulcus. Concomitant pathologies identified include Peyronie's disease (7, 26.9%), idiopathic corporal fibrosis (7, 26.9%) and sickle cell disease with priapism induced erectile dysfunction (3, 11.5%).

Conclusions: The risk of IPP extrusion appears to be associated with increased time from initial prosthesis placement, prior history of IPP placement, and the presence of corporal fibrosis or deformity. Patients should be counseled to recognize this important long-term sequela of IPP surgery.

Keywords: Penile prosthesis; reoperation; risk factors

Submitted Jun 20, 2019. Accepted for publication Aug 14, 2019. doi: 10.21037/tau.2019.08.30 View this article at: http://dx.doi.org/10.21037/tau.2019.08.30

Introduction

Inflatable penile prosthesis (IPP) is widely accepted as the treatment for medical refractory ED which is a psychologically burdensome condition for aging men (1,2). Although IPP patient satisfaction rates are over 90% (3), 7.5% of these devices are subject to reoperation—often mechanical failures (4-8). Other common indications for reoperation include patient dissatisfaction, chronic IPP pain, and impending distal cylinder tip extrusion (DCTE).

Impending DCTE comprise approximately 5-33% of reoperations (9,10). It is currently unclear what risk factors predispose patients to DCTE (11,12). In this study, we sought to identify possible risk factors for impending DCTE, and more specifically, time to extrusion repair from original penile prosthesis placement. We hypothesize that the risk for extrusion is a manifestation of tissue fatigue which directly increases with time from original penile prosthesis.

Methods

We completed a retrospective review of our single surgeon IPP database (n=797) from the years 2007 to 2018. We identified those who had surgical revision, replacement, or removal of the prosthesis for a confirmed DCTE. We excluded any DCTEs that occurred in the setting of infection. Distal corporoplasty was performed on patients requiring surgical revision as described previously by Mulcahy (13). Deep glansplasty was performed on patients presenting with impending medial extrusions as described previously at our institution (14). The primary clinical end point of this study was to identify the time from original penile prosthesis placement to extrusion repair. Secondary clinical end points included location of extrusion and identification of mitigating factors such as presence of corporal fibrosis and/or deformity, along with other comorbid medical conditions.

Results

Between July 2007 and July 2018, 26 cases (3.4%) were identified to have impending cylinder extrusion or complete extrusion—2 of which were from the same patient. One patient was excluded for concomitant infection. The mean age of our cohort at initial IPP placement and extrusion were 58 (range, 36–92) years and 66 (range, 36–97) years, respectively. The location of the 26 extrusions varied—12

39

Table 1 Inflatable penile prosthesis extrusion locations (n=26)

1 1	()
Extrusion locations	No. of patients (%)
Lateral	12 (46.2)
Distal urethra	9 (34.6)
Glanular erosion	2 (7.7)
Mid-shaft	2 (7.7)
Coronal sulcus	1 (3.8)

Table 2 Patient	comorbidities	and history
-----------------	---------------	-------------

Comorbidities	No. of patients (%)
Diabetes	9 (34.6)
Chronic kidney disease	3 (11.5)
Radiation exposure	3 (11.5)
Peyronie's disease	7 (26.9)
Sickle cell and priapism induced erectile dysfunction	3 (11.5)
Prior inflatable penile prosthesis (IPP)	15 (57.7)

(46.2%) lateral shaft, 9 (34.6%) distal urethra, 2 (7.7%) glanular, 2 (7.7%) mid-shaft, and 1 (3.8%) coronal sulcus (*Table 1*).

The prevalence of diabetes, chronic kidney disease, corporal fibrosis, and radiation exposure in our cohort was 9 (34.6%), 3 (11.5%), 7 (26.9%), and 3 (11.5%), respectively. The most prevalent characteristic of our cohort was a history of prior IPP (57.7%). Moreover, 6 out of 7 patients with corporal fibrosis did not have a history of prior IPP. Over a quarter of these patients had Peyronie's disease, and over 10% had both sickle cell and priapism induced erectile dysfunction (*Table 2*).

The mean time from initial placement to extrusion repair surgery was approximately 8.4 years (median 5.5 years) with a mean post-operative follow-up of 17.5 months. At the time of IPP repair, 10 (38.5%) patients underwent corporoplasty with repositioning of the same prosthesis, 7 (26.9%) patients had complete replacement of the prosthesis, and 9 (34.6%) patients had a prosthesis removal. Four of the prosthesis removals were left with the non-extruded cylinder in place (*Figure 1*). Two patients required an additional repair after their first extrusion. The time to these patients' first extrusions were 1.6 and 16 years, respectively. The time to second extrusion was less than 1 year.

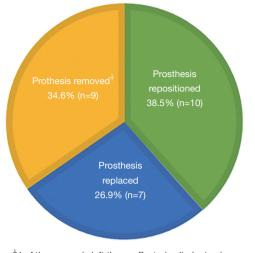

⁺4 of the removals left the unaffected cylinder in place

Figure 1 Status of penile prosthesis after repair.

Discussion

Because IPP extrusions make up only a minority of reoperation cases, the literature is scarce in identifying risk factors. Our experience reveals that patients with corporal fibrosis surrounding the implant appear to be at increased risk for extrusion. Our data further suggest that DCTE is often the result of the chronic microtrauma stemming from repeated or prolonged inflation of the robust pressurized device interfacing with delicate distal penile tissue over time. Over half of our DCTE patients had history of additional prior implant surgery before the extrusion presentation, contributing to even more long-term damage to the area. We suspect that many extrusion patients may have left their implants with some degree of constant partial erection, likely due to educational and/or other barriers. We now counsel all implant patients to maintain complete flaccidity when the device is at rest as a preventive measure

The mean time to extrusion repair in this cohort was approximately 8 years following initial IPP implantation. Virgin implants have been shown to have a survival rate of 78.5% at 5 years and 64.9% at 10 years (15). All devices in our DCTE cohort were mechanically functional at the time of presentation, so the time to extrusion in our cohort corroborates the decreased survival rates seen in virgin implants at 15 years.

Extrusion location

According to the literature, the most common site of

extrusion is the distal urethra (16). In our series, 46% of cases were lateral extrusions versus 34% being in the distal urethra. The predominance of lateral extrusions we observed coincides with the anatomical variation of tunica albuginea thickness at the 5 and 7 o'clock positions. Cadaver studies have shown that these areas lack outer longitudinal collagen layers, resulting in decreased breaking point pressures. The decreased thickness of the tunica albuginea at 5 and 7 o'clock increases the risk for implant extrusion from chronic microtrauma that occurs with repeated inflation. Similarly, the intravenous pillars, which course laterally, have an important role in maintaining the shape of the corpora towards the distal end of the penis. Tissue compromise in this region would likely increase the risk of DCTEs (16).

Risk factor: diabetes

Approximately 35% of our cases presented with a history a diabetes. Prior reports have shown that diabetes increases the risk for infection and trivial trauma induced extrusions, but our case series reveals that patients with DM might also be at an increased risk for DCTEs (17,18). This could possibly be due to compromised perfusion of the corpora cavernous or tissue fatigue within the tunica albuginea from the pressurized device over time, which weakens the tissue surrounding the implant. Diabetic mice have been found to have a significant decrease in caveolin-1 (cav-1) in their corporal tissue—which is related to a significant decrease in penile blood flow on penile Doppler (19). This decreased cav-1 expression could provide a possible explanation for the pathophysiology that results in compromised perfusion to the corpora of diabetic ED patients.

Risk factor: corporal fibrosis

Over a quarter of our cohort presented with corporal fibrosis at the time of repair. This was not previously noted during the initial placement. Corporal fibrosis at the time of initial placement has been noted to increase the risk of proximal perforation due to greater resistance on the dilators at the time of surgery (20). In this same regard, our series shows that patients who develop corporal fibrosis after placement of an IPP might be at increased risk for DCTEs. This post-implant fibrosis is possibly another consequence of repetitive microtrauma from inflating the device. Fibrotic tissue tends to be less compliant, and there is likely an interplay with local fibrosis and blood perfusion

Translational Andrology and Urology, Vol 9, No 1 February 2020

leading to weaker tissue surrounding the implant (21).

Limitations

While these findings represent a new understanding of the nature of IPP extrusion, our study is not without limitations. Our data was reviewed retrospectively and mainly focused on patients operated on by a single surgeon. In addition, the patient cohort was limited secondary to the rare incidence of penile prosthesis extrusion. This series of 26 IPP extrusions is one of the larger studies available in the current literature. Longer follow up and a more expansive cohort is needed to further evaluate possible risk factors DCTEs.

Conclusions

The risk of IPP extrusion appears to be associated with increased time from initial prosthesis placement, prior history of IPP placements, and the presence of corporal fibrosis. Patients, especially younger men, should be counseled to recognize this important long-term sequela of IPP surgery, especially beyond the first decade.

Acknowledgments

None.

Footnote

Conflicts of Interest: Dr. AF Morey receives honoraria for being a guest lecturer/meeting participant for Boston Scientific and Coloplast Corp. The other authors declare that they have no relevant financial interests.

Ethical Statement: the authors are accountable for all aspects of the work in ensuring that questions related to the accuracy or integrity of any part of the work are appropriately investigated and resolved This study was approved by the Institutional Review Board of The University of Texas Southwestern Medical Center at Dallas (ID: 102012-019).

References

 Feldman HA, Goldstein I, Hatzichristou DG, et al. Impotence and its medical and psychosocial correlates: results of the Massachusetts Male Aging Study. J Urol 1994;151:54-61.

- Levine LA, Becher EF, Bella AJ, et al. Penile Prosthesis Surgery: Current Recommendations From the International Consultation on Sexual Medicine. J Sex Med 2016;13:489-518.
- Trost LW, McCaslin R, Linder B, et al. Long-term outcomes of penile prostheses for the treatment of erectile dysfunction. Expert Rev Med Devices 2013;10:353-66.
- Montorsi F, Rigatti P, Carmignani G, et al. AMS threepiece inflatable implants for erectile dysfunction: a longterm multi-institutional study in 200 consecutive patients. Eur Urol 2000;37:50-5.
- Tiefer L, Moss S, Melman A. Follow-up of patients and partners experiencing penile prosthesis malfunction and corrective surgery. J Sex Marital Ther 1991;17:113-28.
- Kava BR, Yang Y, Soloway CT. Efficacy and patient satisfaction associated with penile prosthesis revision surgery. J Sex Med 2007;4:509-18.
- Henry GD, Kansal NS, Callaway M, et al. Centers of excellence concept and penile prostheses: an outcome analysis. J Urol 2009;181:1264-8.
- Grewal S, Vetter J, Brandes SB, et al. A population-based analysis of contemporary rates of reoperation for penile prosthesis procedures. Urology 2014;84:112-6.
- Henry GD, Carson CC, Wilson SK, et al. Revision washout decreases implant capsule tissue culture positivity: a multicenter study. J Urol 2008;179:186-90; discussion 190.
- Natali A, Olianas R, Fisch M. Penile implantation in Europe: successes and complications with 253 implants in Italy and Germany. J Sex Med 2008;5:1503-12.
- 11. Sawczuk I, Wechsler M. Erosion of the pump mechanism of an inflatable penile prosthesis through the scrotum in a diabetic patient. J Natl Med Assoc 1985;77:577-8.
- Talib RA, Shamsodini A, Salem EA, et al. Isolated pump erosion of an inflatable penile prosthesis through the scrotum in a diabetic patient. Arch Ital Urol Androl 2013;85:53-5.
- Mulcahy JJ. Distal corporoplasty for lateral extrusion of penile prosthesis cylinders. J Urol 1999;161:193-5.
- 14. Tausch TJ, Flemons JR, Morey AF. Deep glansplasty procedure. J Sex Med 2015;12:285-8.
- Carson CC, Mulcahy JJ, Govier FE. Efficacy, safety and patient satisfaction outcomes of the AMS 700CX inflatable penile prosthesis: results of a long-term multicenter study. AMS 700CX Study Group. J Urol 2000;164:376-80.
- Hsu GL, Brock G, Martinez-Pineiro L, et al. Anatomy and strength of the tunica albuginea: its relevance to penile prosthesis extrusion. J Urol 1994;151:1205-8.

- Salama N, Kishimoto T, Kanayama HO, et al. Unusual trivial trauma may end with extrusion of a well-functioning penile prosthesis: a case report. J Med Case Rep 2007;1:34.
- Salama N. Satisfaction with the malleable penile prosthesis among couples from the Middle East--is it different from that reported elsewhere? Int J Impot Res 2004;16:175-80.
- Parikh J, Zemljic-Harpf A, Fu J, et al. Altered Penile Caveolin Expression in Diabetes: Potential Role in Erectile

Cite this article as: Fuentes JL, Yi YA, Davenport MT, Bergeson RL, Ward EE, Morey AF. Long-term sequelae of inflatable penile prosthesis: clinical characteristics of patients who develop distal cylinder tip extrusion. Transl Androl Urol 2020;9(1):38-42. doi: 10.21037/tau.2019.08.30 Dysfunction. J Sex Med 2017;14:1177-86.

- Pearlman AM, Terlecki RP. Proximal Corporal Perforation During Penile Prosthesis Surgery: Prevention, Recognition, and Review of Historical and Novel Management Strategies. J Sex Med 2018;15:1055-60.
- 21. Gonzalez-Cadavid NF. Mechanisms of penile fibrosis. J Sex Med 2009;6 Suppl 3:353-62.