IMAGES OF THE ISSUE

A hole in the skull: CT manifestations of a solitary plasmacytoma in skull

Jing-Shan Gong, Wen-Yan Kang, Jin Zhu, Jian-Min Xu

Department of Radiology, Shenzhen People's Hospital, Jinan University Second Clinical Medical College, Shenzhen, 518020, Guangdong Province, China

ABSTRACT

Plasmacytoma can present as multiple myeloma, solitary plasmacytoma of the bone (SPB), or extramedullary plasmacytoma. SPB is a rare entity that composes of malignant plasma cells and involves the bone to form only one or two lesions without evidence of disease dissemination. It accounts for only 4% of malignant plasma cell tumors. We report a case of SPB in the skull in a 59-year-old male. CT scan revealed an 8 cm ×9 cm osteolytic lesion on the scalp of skull with a well demarcated margin. A cake-like mass was revealed at CT soft tissue window. The mass was completely excised and histological examination revealed plasmacytoma. The diagnosis of SPB was established after ruling out multiple myeloma. Plasmacytoma; multiple myeloma; solitary plasmacytoma of the bone; extramedullary plasmacytoma; skull

KFY WORDS

Quant Imaging Med Surg 2012;2:61-62. DOI: 10.3978/j.issn.2223-4292.2012.01.02

A 59-year-old man presented a painless palpable soft hollow on the scalp of skull. The medical history was unremarkable. Palpation showed a sunken area at the frontal bone. CT scanning and three-dimension reformation were performed. A large size osteolytic lesion measured 8 cm ×9 cm was demonstrated (Figure 1,2). It was well demarcated with small remaining bone fragments. CT Soft tissue window revealed a cake-like mass (Figure 3). Three-dimension reformation showed a big hole at the frontal bone (Figure 4). The mass was completely removed. Histological examination showed the tumor was composed of plasma cells and a diagnosis of plasmacytoma was suggested (Figure 5). No monoclonal proteins were found in the serum or urine, and bone marrow biopsy was normal. Skeletal scintigraphy did not detect any other lesions. Therefore, multiple myeloma

was ruled out and the diagnosis of SPB was established.

No potential conflict of interest.

Corresponding to: Jing-Shan Gong, MD. Department of Radiology, Shenzhen People's Hospital, Jinan University Second Clinical Medical College, Shenzhen 518020, Guangdong Province, P. R. China. Tel/Fax: +86-755-25533018 ext 2598(O). Email: jshgong@sina.com.

Submitted Jan 04, 2012. Accepted for publication Jan 11, 2012. Available at http://www.amepc.org/qims

ISSN: 2223-4292 © AME Publishing Company. All rights reserved.

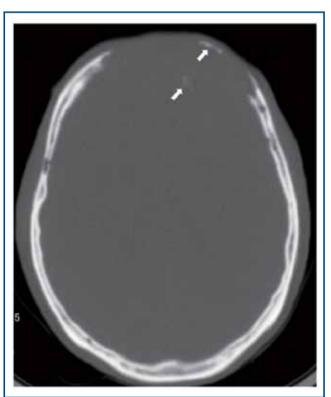

Figure 1. Transversal CT scan shows a large osteolytic lesion with small remaining bone fragments (arrows) in it.



62 Gong et al. A hole in the skull

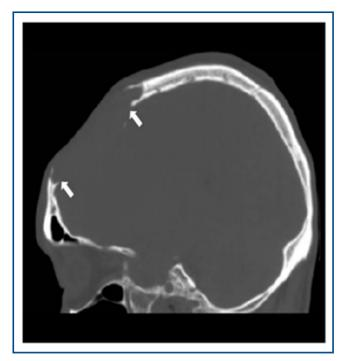

Figure 2. CT Sagittal multiplanar reformation shows a well demarcated osteolytic lesion (arrows).

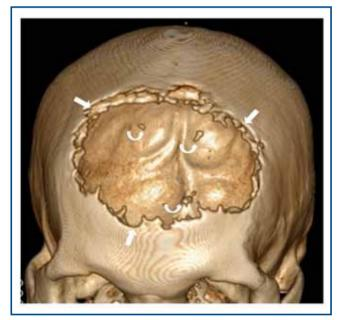

Figure 4. CT three-dimension reformation shows a big bone-lytic hole (arrows) in the frontal bone with well-defined but irregular margin, and several small bone fragments (curve arrows).

Cite this article as: Gong JS, Kang WY, Zhu J, Xu JM. A hole in the skull: CT manifestations of a solitary plasmacytoma in skull. Quant Imaging Med Surg 2012;2:61-62. DOI: 10.3978/j.issn.2223-4292.2012.01.02

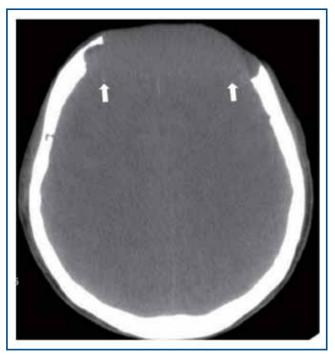

Figure 3. Transversal CT at soft tissue window depicts a cake-like mass (arrows).

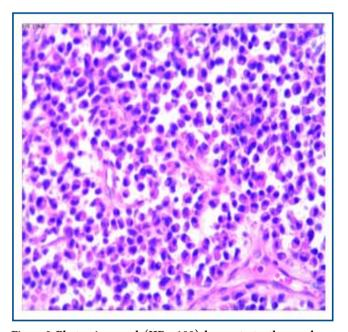

Figure 5. Photomicrograph (HE, $\times 100$) demonstrates the neoplasm composed of layers of plasma cells.

