Rapid response in a critical lung adenocarcinoma presenting as large airway stenoses after receiving stent implantation and sequential rebiopsy guided *ALK* inhibitor therapy: a case report

Ling Ding*, Cheng Chen*, Yuan-Yuan Zeng, Jian-Jie Zhu, Jian-An Huang, Ye-Han Zhu

Department of Respiratory Medicine, the First Affiliated Hospital of Soochow University, Suzhou 215006, China

*These authors contributed equally to this work.

Correspondence to: Ye-Han Zhu, PhD. No 188, Shizi Road, Gusu District, Suzhou City, the First Affiliated Hospital of Soochow University, Suzhou 215006, China. Email: zhuyehansz@sina.com.

Abstract: Airway stent implantation can improve the symptoms of airway stenosis caused by a malignant tumor immediately. However, stent implantation is only a palliative therapy and disease will quickly progress without subsequent treatment. Targeted therapy can provide accurate etiological treatment for patients with critical lung cancer who cannot receive chemotherapies. In our clinic, we encountered a 50-year-old male presenting with stage IV lung adenocarcinoma. He failed both the first-line and second-line chemotherapies and suffered severe complex left and right main bronchial stenoses caused by tumor invasion. An emergency stent was implanted to relieve dyspnea symptoms. At nearly the same time, he was detected to have an *ALK* gene fusion mutation upon rebiopsy and subsequently began crizotinib therapy. A short time later his obstructed airway returned to normal and lesions in the lung were miraculously reduced. This case indicates that the combination of stent implantation and real-time rebiopsy guided targeted therapy brings a new hope for patients with critical lung cancer.

Keywords: Lung cancer; airway stenosis; stent; rebiopsy; ALK gene fusion

Submitted Oct 15, 2016. Accepted for publication Jan 21, 2017. doi: 10.21037/jtd.2017.02.64 **View this article at:** http://dx.doi.org/10.21037/jtd.2017.02.64

Introduction

Airway stenoses arise as complications of many benign or malignant diseases and require emergent treatment (1). Thirty percentage of lung cancer patients present central airway obstruction; 35% of which die of asphyxia, hemoptysis and obstructive pneumonia (2). Stent implantation can relieve dyspnea symptoms immediately, improving the quality of a patient's life. However, stents can only temporarily expand the airway. They cannot fundamentally inhibit tumor growth.

In recent years, targeted therapy has provided new hope for lung cancer patients with driver gene mutations, offering a more rapid response and less risk of toxicity compared with chemotherapy. Samples that are rebiopsied have the possibility to be more suitable for molecular detection than the initial diagnostic specimens and rebiopsy can exclude the possibility of a false-negative initial molecular testing result (3).

Herein, we present a case report of a critical lung adenocarcinoma patient with severe airway stenoses who experienced a rapid response after stent implantation and sequential re-biopsy guided *ALK* inhibitor therapy.

Case presentation

A 50-year-old male never-smoker was admitted to our respiratory intensive care unit (RICU) due to a weeklong history of severe cough and progressive dyspnea on Dec 25th, 2015 (time course of the disease, Day 0, D0). He was diagnosed with stage IV adenocarcinoma of the right lower lobe with a negative *EGFR* gene mutation and a weakly positive *ALK* gene fusion before chemotherapies

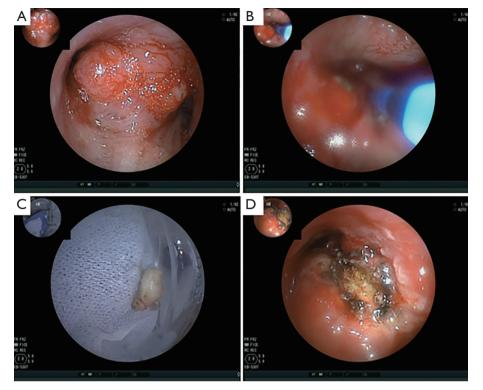

Figure 1 Interventional therapy through FB on D6. (A) A huge new lesion in the carina; (B) APC was used to treat the bleeding in the right main bronchus; (C) the neoplasm was cut down from the left main bronchus by APC; (D) the opening of the left main bronchus after APC treatment. FB, flexible bronchoscope; APC, argon plasma coagulation.

in another hospital. His biopsy specimen was acquired by TBNA and *ALK* status was detected by means of Ventana immunohistochemistry (IHC). He had received five cycles of combination chemotherapies containing carboplatin and pemetrexed and three cycles of combination chemotherapies containing gemcitabine and nedaplatin in that hospital. On arrival (D0), he was in respiratory distress with a respiratory rate of 28 bpm and oxygen saturation of 88–89% without oxygen inhalation. Physical examination was remarkable for scattered rhonchi and decreased breath sounds over both the lung fields. His performance status (PS) was grade 4 (Zubrod-ECOG-WHO score). A chest CT scan at the local hospital showed that the primary lesion had become lager, exacerbating both left and right main bronchial stenoses.

Six days later, on D6, he underwent interventional therapy through flexible bronchoscope (FB) (*Figure 1*). We observed a large new lesion in the carina which was a typical aspect of the invasion of the two main stems bronchi from the mediastinum by the invasion of International Association for the Study of Lung Cancer (IASLC) lymph node station 7. The right main bronchus was completely occluded. We used argon plasma coagulation (APC) to treat the bleeding in the right main bronchus and rebiopsied the neoplasm in the left main bronchus. The neoplasm was then taken for pathologic examination and mutational analyses were completed for EGFR, ALK and ROS1 genes. On D10, under local anaesthesia, he was examined by FB again. We could see the left main bronchial stenosis was slightly relieved while right main bronchus was still obstructed by tumor tissue. We inserted a stent in the left main bronchus through the work way of FB and under its direct vision. When the airway stent was released, we adjusted its position with biopsy forceps and then dilated the airway with a balloon catheter. At last, the stent opened completely (Figure 2A-C). The stent was individually designed according to the patient's chest CT and bronchoscope measurement to have a length of 30 mm and a diameter of 12 mm. After stent implantation, his dyspnea was relieved immediately, his dyspnea index dropped from level IV to level I (4) and his pulse oxygen saturation (S_PO₂) rose from 88% under 7 L/min flow oxygen inhalation to 95% without oxygen inhalation after examination.

E232

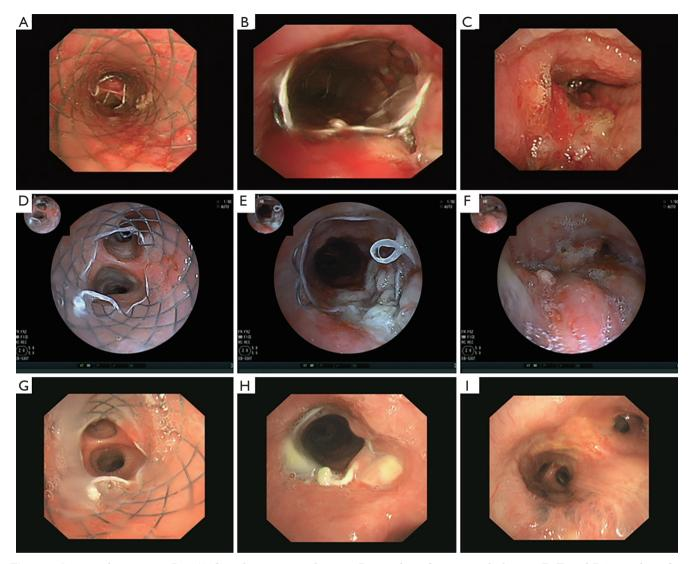

Figure 2 Stent implantation on D10 (A-C) and comparisons between D20, 3 days after crizotinib therapy (D-F) and D59, 42 days after crizotinib therapy (G-I). (A) Distal end of the stent; (B) the left main bronchus opened absolutely; (C) the right main bronchus was still occluded; (D) distal end of the stent; (E) necroses on the stent; (F) the opening of the right main bronchus began to appear; (G) white thick sputum under the stent; (H) a little granulation tissue grew on the opening of left main bronchus; (I) the right main bronchial mucosa was integrated and lumen completely recovered to normal.

On D17, he was found to have an ALK fusion gene at site v3a/v3b by means of real-time quantitative polymerase chain reaction (qPCR) using the sample acquired from rebiopsy. He began to receive crizotinib therapy at a dose of 250 mg two times a day administered orally. On D20, 3 days after targeted therapy, he was examined by FB (*Figure 2D-F*) which showed the stent was opened well in its position and an opening began to appear in the right main bronchus. We cleaned away the granulation tissue at the opening of the stent and used APC to cauterize it. On D59,

42 days after targeted therapy, the FB showed the stent was well in its position and a small amount of granulation tissue had grown on it. The right main bronchial mucosa was integrated and the lumen completely recovered to normal (*Figure 2G-I*). He underwent a chest CT scan (*Figure 3A-C*) on the first day of crizotinib therapy which showed a mass in the right lower lobe with metastasis to the right lung and left lower lobe of the lung. On D52, 35 days after targeted therapy, this patient had another chest CT scan (*Figure 3D-F*) which showed normalization of both the left and right main

Journal of Thoracic Disease, Vol 9, No 3 March 2017

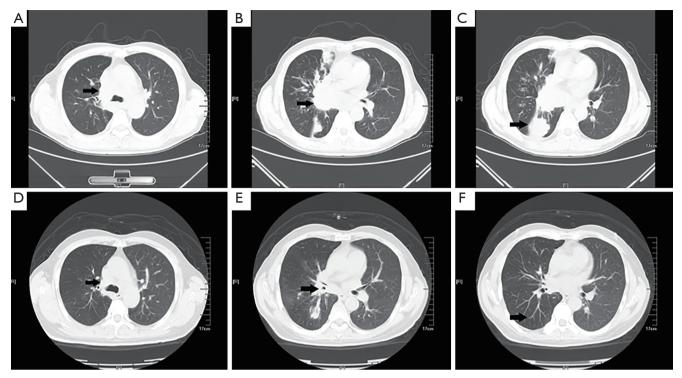

Figure 3 Chest CT scan comparison between D17, the first day of crizotinib therapy (A-C) and D52, 35 days after crizotinib therapy (D-F). (A) The carina was invaded by tumor tissue; (B) the right main bronchus was occluded; (C) the primary lesion in the right lower lobe; (D) tumor tissue in the carina became smaller; (E) the right main bronchus appeared; (F) the primary lesion in the right lower lobe disappeared.

bronchi lumen and significant reduction of the lesions in the right lung.

Discussion

Airway stenosis is a serious complication of various kinds of advanced neck and thoracic tumors invading the central airway (5). It presents as progressive dyspnea, severe cough, recurrent pulmonary infection combined with hypoxia and so on. Usually, resection and reconstruction of the trachea is the main choice of treatment. However, this procedure can be impossible when the stenosis caused by a mass is long and complex. Besides, many patients with malignant central airway stenosis are poor surgical candidates as they can't meet the basic physiologic or oncologic criteria. Optimal methods for patients with unresectable malignant airway disease may include the use of radiation therapy, laser therapy, APC, electrocautery, tracheostomy, bronchoscopic resection, T-tubes, cryotherapy, and airway stents. Airway stents offer minimally invasive palliative therapy for patients with unresectable malignant central airway stenosis (6). Additionally, airway stenting can relieve central airway

stenosis acutely and form a bridge until other therapy is effective. In this case we presented, the left and right main bronchi were almost completely blocked. The patient's obstructive symptoms were immediately relieved after a stent was implanted.

In Europe and in many others countries, a rigid bronchoscope is mandatory to core out bulky tumors in central airways to assure a quick resection under safe conditions and to insert stents. Rigid bronchoscopes have not been widely used in our country; our FB treatment and stent implantation system can treat complex airway diseases effectively. We used FB during the procedure as it was less expensive and used under local anesthesia, decreasing procedure time and general anaesthesia-related complications. We inserted a stent through the work way of FB. The direct vision provided by FB allows for adequate sight of the path and decreases the incidence rate of airway trauma. To ensure safety, the entire procedure was completed in the operating room in order to establish an artificial airway and mechanical ventilation in case of complications such as bleeding. APC was used to rebiopsy the neoplasm in the left main bronchus and APC can also treat bleeding.

E234

However, tracheal stent implantation is only a palliative treatment. Although a stent can relieve symptoms temporarily, the rapid in-growth of cancer leads to reconstruction (7). We suggest that patients should be actively treated with antitumor therapy to improve quality of life and prolong survival time after receiving stent implantation. Allison (8) reported that high-dose-rate brachytherapy in combination with stenting was successful in lung cancer patients with endobronchial recurrence. However, there were few successful cases reporting stenting in combination with targeted therapy for stenoses caused by lung cancer.

The patient in the case we presented was confirmed to have an ALK fusion gene guided by rebiopsy and experienced a rapid response after crizotinib therapy. Crizotinib is a first generation ALK tyrosine kinase inhibitor. Niu (9) reported that Asian lung cancer patients treated with crizotinib may have lower toxicity and higher efficacy compared with other ethnicities. Recently, the need for driver gene detection in non-small-cell lung cancer (NSCLC) patients is increasing because the therapeutic response of conventional chemotherapy for NSCLC is unevenly limited, with 17-22% response rates and with 7-8 months median survival (10). Tissue rebiopsy provides further therapeutic options for advanced lung cancer patients. Our patient's first remaining TBNA specimen had insufficient residual tumor to permit molecular testing. The lack of DNA abundance would affect the results. In addition, the patient had received eight cycles of combination chemotherapies which might result in driving gene changes. Thus, we rebiopsied the bulky tumor in the left main bronchus to analyze the driver gene mutations in real time.

Our patient's condition was extremely critical. Death caused by serious airway stenosis could occur at any time if the airway stent was not implanted urgently. Airway stenting results in rapid relief of symptoms and improves quality of life. What's more, airway stenting gives time for adjuvant chemoradiotherapy to take effect, possibly leading to prolonged survival. The patient's PS improved significantly after stenting and a good PS score was an independent predictor of prolonged overall survival prior to chemotherapy (11). Although combination chemotherapy is associated with clinical improvement in patients with advanced non-small cell lung cancer of poor PS (12), PS is less important to targeted therapy. Chemotherapy requires patient's PS \geq 2 while ESMO guidelines state that NSCLC patients with EGFR mutation and PS 3-4 may also be treated with an EGFR TKI (13). Bosch-Barrera (14) and Adam (15) reported that critical lung cancer patients in

ICU treated with targeted agents can also get astonishing clinical benefits. Targeted therapy has higher efficacy compared with chemotherapy for patients who have driver gene mutations in key positions (9,16). Furthermore, targeted therapy can also have efficacy to patients who have failed the second-line chemotherapy. Airway stenting alone only played a role in relieving symptoms while stenting in combination with targeted therapy not only improved the patient's status but also his prognosis. As mentioned above, it was amazing that almost all original lesions from this patient we reported became partial response and the invaded main bronchi recovered to normal after 35 days of crizotinib therapy.

Conclusions

Acute interventional stent therapy in combination with targeted therapy based on rebiopsy is a rational option for severe lung cancer patients who harbor driver gene mutations, severe airway stenoses who are unresponsive to chemotherapies.

Acknowledgements

The authors would like to thank Dr. Tuener Abbey (University of Pittsburg) for reviewing the manuscript and thank the Suzhou MicroDiag Biomedicine Co., Ltd. for molecular testing.

Funding: This work was supported by Jiangsu Provincial Special Program of Medical Science (BL2012023), and Clinical Medical Center of Suzhou.

Footnote

Conflicts of Interest: The authors have no conflicts of interest to declare.

Informed Consent: Written informed consent was obtained from the patient for publication of this manuscript and any accompanying images.

References

- Ernst A, Feller-Kopman D, Becker HD, et al. Central airway obstruction. Am J Respir Crit Care Med 2004;169:1278-97.
- Lee P, Kupeli E, Mehta AC. Airway stents. Clin Chest Med 2010;31:141-50.

Journal of Thoracic Disease, Vol 9, No 3 March 2017

- Sauter JL, Butnor KJ. Clinical and Cost Implications of Universal Versus Locally Advanced-Stage and Advanced-Stage-Only Molecular Testing for Epidermal Growth Factor Receptor Mutations and Anaplastic Lymphoma Kinase Rearrangements in Non-Small Cell Lung Carcinoma: A Tertiary Academic Institution Experience. Arch Pathol Lab Med 2016;140:358-61.
- Lo CP, Soo TB, Hsu AA, et al. Treatment of severe carinal stenosis with overlapping metallic endoprosthesis. Ann Thorac Surg 2001;71:1335-6.
- Gaissert HA, Burns J. The compromised airway: tumors, strictures, and tracheomalacia. Surg Clin North Am 2010;90:1065-89.
- Lemaire A, Burfeind WR, Toloza E, et al. Outcomes of tracheobronchial stents in patients with malignant airway disease. Ann Thorac Surg 2005;80:434-7; discussion 437-8.
- Stockton PA, Ledson MJ, Hind CR, et al. Bronchoscopic insertion of Gianturco stents for the palliation of malignant lung disease: 10 year experience. Lung Cancer 2003;42:113-7.
- Allison R, Sibata C, Sarma K, et al. High-dose-rate brachytherapy in combination with stenting offers a rapid and statistically significant improvement in quality of life for patients with endobronchial recurrence. Cancer J 2004;10:368-73.

Cite this article as: Ding L, Chen C, Zeng YY, Zhu JJ, Huang JA, Zhu YH. Rapid response in a critical lung adenocarcinoma presenting as large airway stenoses after receiving stent implantation and sequential rebiopsy guided *ALK* inhibitor therapy: a case report. J Thorac Dis 2017;9(3):E230-E235. doi: 10.21037/jtd.2017.02.64

- Niu FY, Wu YL. Personalized treatment strategies for non-small-cell lung cancer in Chinese patients: the role of crizotinib. Onco Targets Ther 2015;8:999-1007.
- 10. Schiller JH, Harrington D, Belani CP, et al. Comparison of four chemotherapy regimens for advanced non-smallcell lung cancer. N Engl J Med 2002;346:92-8.
- 11. Fujimoto D, Shimizu R, Morimoto T, et al. Analysis of advanced lung cancer patients diagnosed following emergency admission. Eur Respir J 2015;45:1098-107.
- 12. Sculier JP, Lafitte JJ, Paesmans M, et al. Chemotherapy improves low performance status lung cancer patients. Eur Respir J 2007;30:1186-92.
- Reck M, Popat S, Reinmuth N, et al. Metastatic nonsmall-cell lung cancer (NSCLC): ESMO Clinical Practice Guidelines for diagnosis, treatment and followup. Ann Oncol 2014;25 Suppl 3:iii27-39.
- Bosch-Barrera J, Sais E, Lorencio C, et al. Successful empirical erlotinib treatment of a mechanically ventilated patient newly diagnosed with metastatic lung adenocarcinoma. Lung Cancer 2014;86:102-4.
- Adam V, Dooms C, Vansteenkiste J. Lung cancer at the intensive care unit: The era of targeted therapy. Lung Cancer 2015;89:218-21.
- 16. Maemondo M, Inoue A, Kobayashi K, et al. Gefitinib or chemotherapy for non-small-cell lung cancer with mutated EGFR. N Engl J Med 2010;362:2380-8.