

# Interatrial block and ischemic stroke

## Thomas Lindow<sup>1,2</sup>, Adrian Baranchuk<sup>3</sup>

<sup>1</sup>Department of Clinical Physiology, Växjö Central Hospital, Växjö, Sweden; <sup>2</sup>Department of Clinical Sciences, Clinical Physiology, Lund University, Lund, Sweden; <sup>3</sup>Division of Cardiology, Queen's University, Kingston, Ontario, Canada

Correspondence to: Thomas Lindow, MD. Department of Clinical Physiology, Växjö Central Hospital, 351 88 Växjö, Sweden. Email: Thomas.a.lindow@gmail.com.

Submitted Aug 17, 2018. Accepted for publication Oct 30, 2018. doi:  $10.21037/\mathrm{jtd}.2018.11.23$ 

View this article at: http://dx.doi.org/10.21037/jtd.2018.11.23

## **Background**

Cardiac embolism is a common cause of ischemic stroke. Atrial fibrillation (AF) can be detected in nearly 25% of all patients with stroke by sequentially combining different electrocardiographic methods (1). Advanced IAB (aIAB) has been described to predict occurrence of new onset and recurrent AF (2). We describe a case of a patient in whom detection of atypical aIAB motivated extended cardiac monitoring resulting in the diagnosis of paroxysmal AF and a subsequent decision on full oral anticoagulation strategy.

## **Clinical vignette**

During a vacation abroad, a 79-year-old woman experienced sudden right-sided hemiplegia. She was admitted to the nearest hospital and thrombolysis was started. A magnetic resonance angiography showed signs of ischemic stroke within the perfusion territory of the right middle meningeal artery. An echocardiogram was performed, which showed no obvious cardiac embolic source. Subsequently, a duplex carotid scan and a 48-hour Holter monitoring were performed. The carotid scan showed only mild abnormalities. The 48-hour Holter monitoring showed several runs of short ectopic atrial tachycardia, but no AF or atrial flutter.

### **ECG** description and discussion

Resting ECG (*Figure 1*) showed sinus arrythmia at 63 beats per minute. QRS, ST and T waves were unremarkable. P waves showed increased duration (>120 ms). The polarity of the P wave in lead III and aVF was biphasic (positive-

negative) consistent with aIAB (3,4). In lead II, the P wave showed a triphasic pattern (positive-negative-positive), which just recently was defined as atypical aIAB (3). Based on this finding, extended ambulatory ECG monitoring using an "R test" was performed. On the third day of recording, several episodes of AF were recorded, the longest episode lasting 7 minutes (*Figure 2*). Full anticoagulation with apixaban was commenced.

Advanced IAB in combination with supraventricular arrythmias is known as Bayes' syndrome (5). IAB has been described to predict occurrence of new onset and recurrent AF. A disturbed interatrial conduction, as in IAB, results in varying/shorter refractory periods and slower conduction velocities within the atrial myocardium—a potential substrate for the development of atrial arrythmias (5-7).

In a recent meta-analysis (>18,000 patients) aIAB, but not partial IAB, was shown to be a significant predictor of both new onset and recurrent AF (2). Anti-arrhythmic treatment of patients with aIAB has shown to reduce AF occurrence, however; no randomized data are available at the present time (6). Furthermore, IAB is highly prevalent in patients with embolic stroke (5,6,8,9). In patients with aIAB, due to a block of impulse propagation between the atria, depolarization follows a caudo-cranial route, first towards the AV node and then in a retrograde direction through the left atrium (3) (Figure 3), resulting in poor left atrial electromechanical function (6). A poorly functioning left atrium predisposes to clot formation (6). It has been suggested that aIAB should be included in the risk assessment of patients with cryptogenic stroke even if no AF has been recorded (5). In this case, presence of aIAB warranted extended ambulatory ECG recording, which showed AF and anticoagulation treatment could be commenced.

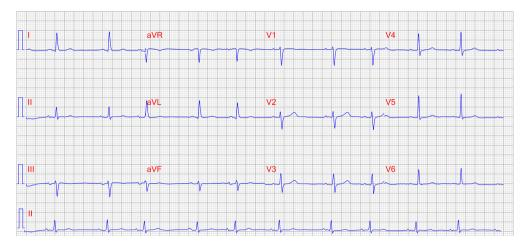

Figure 1 12-lead ECG (10 mm/mV, 25 mm/s) at follow-up. ECG shows sinus rhythm with alternating supraventricular ectopic beats. In the sinus-elicited beats, P wave duration is increased (130 ms), P waves have a biphasic morphology in leads III and aVF, and a triphasic morphology in lead II, consistent with atypical advanced interatrial block (see text) (3).

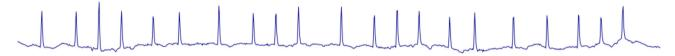

Figure 2 10-second strip of atrial fibrillation recorded during prolonged ambulatory ECG monitoring (R test).

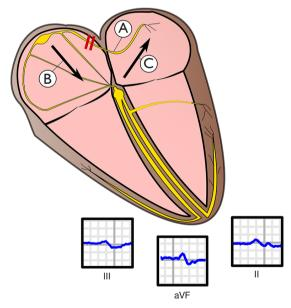

Figure 3 A schematic description of atrial depolarization in advanced interatrial block. Under normal circumstances, depolarization of the atria starts at the sinus node and travels through the right and left atrium through internodal tracts. Bachmann's region (A) connects the right and left atrium. Often, interatrial block is caused by a block in the Bachmann's region (4). Since impulse propagation from the right atrium to the left atrium is blocked, the right atrium will be depolarized first (B), followed by a retrograde depolarization of the left atrium (C), resulting in biphasic P waves in inferior leads or as in this case a triphasic P wave in lead II (atypical advanced interatrial block) (3).

### 7054

## **Points to ponder**

Advanced IAB is a strong predictor of paroxysmal AF and can be used to guide management of patients with stroke in search of AF, when selecting patients for anticoagulation therapy.

## **Acknowledgements**

None.

#### **Footnote**

*Conflicts of Interest*: The authors have no conflicts of interest to declare.

#### **References**

- Sposato LA, Cipriano LE, Saposnik G, et al. Diagnosis of atrial fibrillation after stroke and transient ischaemic attack: a systematic review and meta-analysis. Lancet Neurol 2015;14:377-87.
- 2. Tse G, Wong CW, Gong M, et al. Predictive value of inter-atrial block for new onset or recurrent atrial fibrillation: A systematic review and meta-analysis. Int J

Cite this article as: Lindow T, Baranchuk A. Interatrial block and ischemic stroke. J Thorac Dis 2018;10(12):7052-7054. doi: 10.21037/jtd.2018.11.23

### Lindow and Baranchuk, Interatrial block and ischemic stroke

- Cardiol 2018;250:152-6.
- Bayés de Luna A, Escobar-Robledo LA, Aristizabal D, et al. Atypical advanced interatrial blocks: Definition and electrocardiographic recognition. J Electrocardiol 2018;51:1091-3.
- 4. Bayés de Luna A, Platonov P, Cosio FG, et al. Interatrial blocks. A separate entity from left atrial enlargement: a consensus report. J Electrocardiol 2012;45:445-51.
- Bayés de Luna A, Martínez-Sellés M, Bayés-Genís A, et al. Surface ECG interatrial block-guided treatment for stroke prevention: rationale for an attractive hypothesis. BMC Cardiovasc Disord 2017;17:211.
- 6. Chhabra L, Devadoss R, Chaubey VK, et al. Interatrial block in the modern era. Curr Cardiol Rev 2014;10:181-9.
- Johner N, Namdar M, Shah DC. Intra- and interatrial conduction abnormalities: hemodynamic and arrhythmic significance. J Interv Card Electrophysiol 2018;52:293-302.
- Baranchuk A. Interatrial block and supraventricular arrhythmias. Clinical implications of Bayés' Syndrome. Minneapolis, Minnesota, USA: Cardiotext Publishing, 2017.
- 9. Escobar-Robledo LA, Bayés-de-Luna A, Lupón J, et al. Advanced interatrial block predicts new-onset atrial fibrillation and ischemic stroke in patients with heart failure: The "Bayes' Syndrome-HF" study. Int J Cardiol 2018;271:174-80.