

# Chest wall stabilization (CWS) in China: current situation and prospect

## Weiwei He, Yi Yang, Weiming Wu, Tiancheng Zhao, Xiang Guo, Yang Li, Erji Gao

Department of Thoracic Surgery, Shanghai Jiao Tong University Affiliated Sixth People's Hospital, Shanghai 200233, China *Contributions:* (I) Conception and design: Y Yang; (II) Administrative support: W He; (III) Provision of study materials or patients: W Wu, Y Li; (IV) Collection and assembly of data: W He, T Zhao, X Guo, Y Li; (V) Data analysis and interpretation: W He, W Wu, E Gao; (VI) Manuscript writing: All authors; (VII) Final approval of manuscript: All authors.

*Correspondence to:* Yi Yang. Department of Thoracic Surgery, Shanghai Jiao Tong University Affiliated Sixth People's Hospital, 600 Yishanlu Road, Shanghai 200233, China. Email: dryangyi@aliyun.com.

Abstract: Rib fracture is the most common injury in chest trauma. Chest wall stabilization (CWS) has been employed in China for 10 years and has been recognized as a safe and practical technique for rib fracture therapy. A survey entitled "Surgical Treatment for Rib Fractures" was launched at the beginning of 2018 showing that 95.6% of the hospitals surveyed performed CWS in over 30,000 cases in the past 2 years. Despite the large volume of CWS performed in China, we discovered the following characteristics: lack of large-scale clinical research, and standardized recognition of surgical indications, high costs incurred for surgical consumables, and undefined professional standard. We revealed that most of the researches on CWS in China have room for improvement. The Shanghai Sixth People's Hospital has conducted a series of CWS researches in patients with multi-rib fractures whose results showed shorter therapeutic time, pain reduction, lower morbidity, and improvement in lung function. Consequently, we formulated our own surgical indications for CWS. Thoracoscopic-assisted minimally invasive CWS surgery had been conducted in several hospitals in China. Undoubtedly, the continuous improvement of equipment and surgical techniques will inevitably lead to its further development. Researches on materials with superior absorbability or tissue compatibility have been successfully conducted in China. However, the lack of multi-center and large-sample randomized controlled trials has been one of the key factors that hampered the accurate evaluation of CWS. Accordingly, a nationwide study entitled "Evaluation of the effectiveness of surgical fixation of multiple rib fractures-a multi-center and ambispective cohort study" was initiated in June 2018. It is believed that the result of this research would considerably improve and enrich the clinical evidence on CWS in rib fracture patients.

Keywords: Rib fracture; chest trauma; surgery; chest wall stabilization (CWS)

Submitted Nov 28, 2018. Accepted for publication Mar 11, 2019. doi: 10.21037/jtd.2019.03.31 View this article at: http://dx.doi.org/10.21037/jtd.2019.03.31

## The current situation

Chest wall trauma is common around the world. According to recently reported data, chest trauma accounted for over 25% of all trauma cases, and rib fracture was the most frequent chest trauma. In the United States (US), approximately 500,000 patients annually suffer from chest wall trauma, approximately 60% of whom have rib fractures (1,2). Since the population of China is much bigger, and the traffic system is still not completely developed in certain parts of the country, conservative estimates indicate that the number of rib fracture patients can reach the range of 1,500,000–2,000,000. Some surgical treatment options of severe rib fracture, especially for flail chest, have been implemented for more than 50 years. Over the past 10 years, with the advent of special commercially available rib fracture fixation systems, chest wall stabilization (CWS) appears

#### Journal of Thoracic Disease, Vol 11, Suppl 8 May 2019

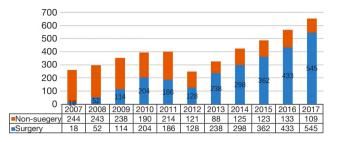

**Figure 1** Number of patients with rib fractures in department of thoracic surgery of Shanghai Jiao Tong University Affiliated Sixth People's Hospital (cases).

to be a safe and practical technique. In the beginning of 2018, the Sixth People's Hospital of Shanghai Jiao Tong University (Shanghai, China), Beijing Jishuitan Hospital (Beijing, China), and the Third Affiliated Hospital of Hebei Medical University jointly launched a study entitled "Survey of surgical treatment for rib fractures" in China. A total number of 414 questionnaires were sent out electronically, or in paper form, of which 371 valid questionnaires were returned, covering all provinces, autonomous regions, and municipalities. Among them, 86.7% were from teaching hospitals, 69.2% from grade III-A hospitals, 15.3% from grade III-B hospitals, 14.8% from grade II-A hospitals, and 0.7% from grade II-B hospitals (of note, grade III-A hospitals are of the highest standard in China). The questionnaire data showed that 95.6% of the hospitals surveyed performed rib fracture fixation surgery, of which 93.2% were performed by thoracic surgeons, whereas the remaining were conducted by surgeons from the departments of orthopedics, trauma, emergency and others. Moreover, 17.3% of the surgeries were jointly carried out by two departments. In 2016, the surveyed hospitals performed approximately 14,500 surgeries for rib fractures, and that volume increased to 17,600 in 2017. In the years 2016 and 2017, eight hospitals implemented such surgeries in more than 500 cases, 39 hospitals in more than 200 cases, and 93 hospitals in over 100 cases. The Shanghai Sixth People's Hospital had the highest volume, with more than 900 cases. More than 85% of the physicians surveyed considered that CWS could improve respiratory function, reduce pain, decrease pulmonary complications, facilitate early recovery, shorten the duration of treatment (e.g., hospitalization, intensive care unit stay, time on mechanical ventilation, etc.), and restore the shape of the thorax. Meanwhile, we found that 123 hospitals conducted CWS for one fractured rib, whereas 144 hospitals performed

the surgery for two fractured ribs. The respondents generally believed that CWS in China was characterized by the following deficiencies: lack of large-scale clinical investigations, and standardization of surgical indications, high expenses for surgical consumable, and wide variations in the quality of care provided among medical centers. Accordingly, we revealed that CWS has been widely performed. Additionally, the absence of standard surgical indications, and the presence of other serious concomitant medical conditions, hinder the achievement of a consensus among surgeons in different fields.

We searched for articles published in Chinese journals by mainland Chinese scholars in the WANFANG database during the past ten years, and found approximately 1,500 articles on CWS, demonstrating the enthusiasm associated with CWS in China. These articles were mainly single-center retrospective studies, with no randomized controlled study. Approximately 70% of the articles were focused on the surgical technique, 20% compared the use of different fixation materials, and less than 10% evaluated the efficacy of surgery. When a similar search was performed for articles published by mainland Chinese scholars in international journals indexed in PubMed, only five articles were identified, of which one was a case report, one introduced a surgical method, and three were retrospective analyses of surgery efficacy. We consider there is room for improvement in the academic research on CWS.

The Department of Thoracic Surgery of the Shanghai Jiao Tong University Affiliated Sixth People's Hospital annually treated a great number of patients with chest trauma, of which the number of patients with emergency situation is around 5,000 cases/year. In 2007, CWS was initiated, and we simultaneously started relevant clinical research at the same time. Notably, we established a yearly increase in the number of surgeries realized (*Figure 1*).

A non-randomized study (3) was conducted with 60 patients in a CWS treatment group and 60 patients in a control group (conservative treatment). An average number of eight rib fractures were established in the two groups, approximately 40% of which were flail chest. The authors found more favorable outcomes in the treatment group than in the control group: a shorter mechanical ventilation time, diminished duration of ICU stay and hospitalization, reduction of pain, improvement of dyspnea, and overall lower morbidity. Moreover, another investigation reached a similar conclusion (4). It is noteworthy that most researches with CWS focused on the effects of CWS on flail chest, and whereas the efficacy of CWS on non-flail chest is still

Table 1 Impairment on pulmonary function of rib fracture patients

Characteristics	Rib fracture patients	Healthy volunteers	P value
Gender			
Male	56	23	0.1177
Female	16	16	
Age/year			
Median	52.37	55.38	0.4853
Range	22–74	31–76	
<60	43	26	
≥60	29	13	
BMI			
Median	23.87	23.71	0.8102
Range	18.08–30.86	18.03–29.76	
VC			
Median	1.70	2.50	<0.001
Range	1.15–2.74	1.39–4.60	
FEV1			
Median	1.26	1.84	<0.001
Range	0.79–2.57	1.03–3.17	
PEF			
Median	1.30	2.34	<0.001
Range	0.23-7.67	0.68–7.90	

BMI, body mass index; VC, vital capacity; FEV1, forced expiratory volume in the first second; PEF, peek expiratory flow.

controversial. To overcome the aforementioned issues, we initially examined the lung function of 72 patients with isolated rib fractures (non-flail chest; >2 ribs) and compared the results with the lung function of 39 healthy volunteers. We discovered that the patients with multiple rib fractures had significantly reduced lung function (*Table 1*).

As can be seen in *Table 1*, no significant differences in gender, age, and BMI between the two groups were observed, whereas the values of vital capacity (VC), FEV1, and peek expiratory flow (PEF) were significantly lower in the rib fracture group.

Subsequently, we selected 109 non-flail chest patients who had undergone CWS and assessed the results of the operation. The main evaluated parameters were postoperative pain and lung function. We found significant improvements in both parameters on the second day as well as and 1 week post-operatively (Figure 2).

To explore the effects of surgical treatment on various cases of rib fractures (more than three rib fractures with dislocations), we grouped the patients based on the number of fractures. We found minor improvements of the lung function and pain in the cases with three rib fractures, whereas considerably more pronounced improvements were observed in the patients with four rib fractures. Furthermore, and the therapeutic effects were most obvious when the number of fractures was more than four.

Consequently, we formulated the Sixth Hospital Standard for surgical indications as follows:

- (I) Flail chest. Dyspnea or ventilatory dependency due to chest wall instability;
- (II) Multiple rib fractures leading to chest wall deformity with compromised lung function or disfiguration;
- (III) Multiple rib fractures with significant displacement, ≥3 broken ends;
- (IV) Rib fractures, combined with hemopneumothorax or other conditions requiring thoracotomy;
- (V) Simple rib fractures with more than 5 ribs (inclusive), in which only 1-2 broken ends are displaced, but associated with severe pain;
- (VI) Special type of rib fractures, in which only 1 to 2 rib fractures are identified, while the displacement is severe, with risks for injuries of important blood vessels and/or organs risk by the broken end(s) risk injuring important blood vessels and/or organs.

Although several comprehensively studies were conducted in Shanghai Sixth People's Hospital, all data were not collected from randomized controlled clinical studies, and the level of evidence was low. Conducting rigorous randomized controlled trials for severe multiple rib fractures is difficult due to ethical issues, which has been a major limitation to CWS.

## Prospect

In spite of the existing problems in CWS in China, along with the ongoing research and standardization initiated in high-level hospitals, the current situation can be significantly improved.

In terms of surgical methods, thoracoscopic-assisted minimally invasive surgery in CWS has been conducted in several hospitals over recent years, and the emergence of new instruments has further advanced the surgery. In 2016, the Shanghai Jiao Tong University Affiliated Sixth People's

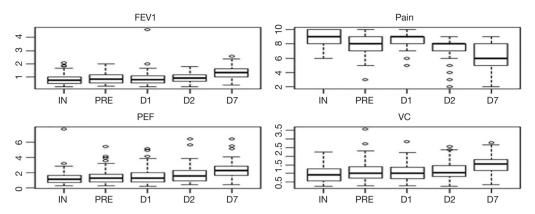

**Figure 2** Postoperative pain and pulmonary function of CWS patients. The box-plot showed that the pain and lung function of patients were significantly improved on D2 and D7. IN: time of inpatient; PRE: pre-surgery; D1: first day after surgery; D2: second day after surgery; D7: seventh day after surgery. FEV1, forced expiratory volume in the first second; VC, vital capacity (the box plot shows that the pain and lung function of patients after CWS were significantly improved on D2 and D7); PEF, peek expiratory flow.

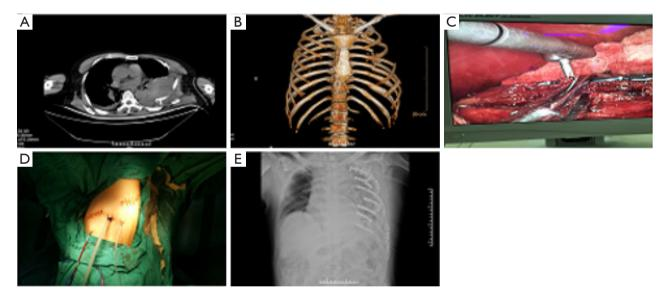

Figure 3 Our thoracoscopically assisted minimally invasive procedure in surgery of rib fracture fixation. (A,B) Preoperative CT examinations; (C) intraoperative thoracoscopy; (D) surgical incision; (E) postoperative chest radiography showing that the fractures were well restored.

Hospital initiated the use of this technique in CWS. Multiple severely displaced rib fractures were successfully treated through a small, 5–7 cm incision with little or even no muscle cutting (*Figure 3*).

Conventional CWS often uses traditional large incisions through which several chest wall muscles are disconnected, and nerves and vessels are seriously injured. The intraoperative damage often leads to functional limitation of the upper limb, shoulder and back, resulting in longterm pain or paresthesia, etc. These possible unfavorable outcomes are important factors dissuading doctors and patients to accept surgical treatment. In the future, with the continuous improvement of minimally invasive surgical equipment and techniques, physicians and patients will accept CWS more willingly.

CWS fixation materials will also be rapidly developed.

## S1048

At present, pure titanium or nickel-titanium memory alloy embracing device and DePuy Synthes MatrixRIB precontoured plates are fabricated from three main types of materials. All the current devices encounter the problem that some patients would like to remove them, resulting in another surgery and additional traumas. Researches on materials with superior absorbability or tissue compatibility have successfully been conducted in China. The Southern Theater General Hospital has concentrated its studies on the clinical application of absorbable fixation materials. The Second Affiliated Hospital of Xiangya School of Medicine (Changsha, China) has launched investigations on carbon fiber fixation materials. More research focusing on the novel and reliable fixation materials is beneficial to advance the surgical methods of CWS.

In June 2013, an international workshop was organized (5), where some new ideas and techniques were proposed. However, no reliable evidence originating from multi-center randomized controlled trials was presented. Importantly, it is ethically difficult to conduct randomized studies in this field. On July 27, 2016, the US Food and Drug Administration (FDA) published "Use of Real-World Evidence to Support Regulatory Decision-Making for Medical Devices". Multicenter large-sample prospective cohort studies are secondary to randomized controlled trials in their relevance for evaluating the effects of CWS. In 2016, the Shanghai Jiao Tong University Affiliated Sixth People's Hospital conducted a prospective cohort study on minimally invasive small incision for the treatment of non-flail chest rib fractures. In the study, we used rigorous inclusion criteria: the number of rib fractures was relatively consistent, and the confounding factors that might have influenced the outcome were excluded. Moreover, the surgeries were conducted by the same group of thoracic surgeons, and the duration of the follow-up period was 1 year. The study revealed that the results of the surgical group were significantly superior to those in the conservative treatment group in terms of early improvement in pain, improvement in lung function, reducing duration of long-term pain, decreased time for recovery of daily selfcare and time returning to work. We also found that the application of minimally invasive surgery is associated with better results in the treatment of multiple rib fractures. Accordingly, the Shanghai Jiao Tong University Affiliated Sixth People's Hospital proposed the idea for a new study entitled "Evaluation of the effectiveness of surgical fixation of multiple rib fractures—a multicenter and ambispective cohort study". Since June 2018, data from 15 collaborative hospitals nationwide have been collected. It is believed that the data obtained and analyzed in this multi-center, large sample, prospective cohort studies would lead to improved and enriched clinical evidence of CWS implementation. More extensive clinical research, will enable the development of a domestic consensus on the surgical treatment of rib fractures.

## Acknowledgements

Special thanks to professor Hon Chi Suen for his help and constructive advice.

## Footnote

*Conflicts of Interest*: The authors have no conflicts of interest to declare.

#### References

- de Campos JRM, White TW. Chest wall stabilization in trauma patients: why, when, and how? J Thorac Dis 2018;10:S951-62.
- Davis S, Affatato A. Blunt chest trauma: utility of radiological evaluation and effect on treatment patterns. Am J Emerg Med 2006;24:482-6.
- Yang Y, He WW, Gao ZL, et al. Absorbable ribconnecting-pins in the treatment of multiple fractured ribs. Chin J Thorac Cardiovasc Surg 2011;27:439-40.
- 4. Wu WM, Yang Y, Gao ZL, et al. Which is better to multiple rib fractures, surgical treatment or conservative treatment? Int J Clin Exp Med 2015;8:7930-6.
- Diaz JJ, Kim BD, White TW, et al. Integrating Surgical rib fixation into clinical practice: A Report from the Rib Fracture Consensus Meeting. General Surgery News 2013 Sept 17; Special Report.

**Cite this article as:** He W, Yang Y, Wu W, Zhao T, Guo X, Li Y, Gao E. Chest wall stabilization (CWS) in China: current situation and prospect. J Thorac Dis 2019;11(Suppl 8):S1044-S1048. doi: 10.21037/jtd.2019.03.31