

# A novel fully covered self-expandable segmental metallic stents for the treatment of refractory esophageal stenosis

# Yonghua Bi<sup>1#</sup>, Jianzhuang Ren<sup>1#</sup>, Jindong Li<sup>2</sup>, Zepeng Yu<sup>1</sup>, Xinwei Han<sup>1</sup>, Gang Wu<sup>1</sup>

<sup>1</sup>Department of Interventional Radiology, <sup>2</sup>Department of Thoracic Surgery, the First Affiliated Hospital of Zhengzhou University, Zhengzhou 450052, China

*Contributions:* (I) Conception and design: X Han, G Wu; (II) Administrative support: X Han, Y Bi; (III) Provision of study materials or patients: Y Bi, J Ren; (IV) Collection and assembly of data: J Li, Z Yu; (V) Data analysis and interpretation: Y Bi, J Ren, X Han, G Wu; (VI) Manuscript writing: All authors; (VII) Final approval of manuscript: All authors.

"These authors contributed equally to this work.

*Correspondence to:* Xinwei Han, MD, PhD; Gang Wu, MD, PhD. Professor of Department of Interventional Radiology, the First Affiliated Hospital of Zhengzhou University, No. 1, East Jian She Road, Zhengzhou 450052, China. Email: dreamweaver08@126.com; wuganghenan2004@126.com.

**Background:** The conventional esophageal stent is not flexible enough for refractory or circuitous esophageal stenosis. After stent placement, the bending stress may stimulate tissue proliferation in both ends of the stent, causing restenosis, severe bleeding or fistula. A fully covered self-expandable segmental stent was designed and used to overcome such shortcoming. This study aims to study the safety and effectiveness of the fully covered self-expandable segmental metallic stents placement in palliation of dysphasia in patients with refractory esophageal stenosis.

**Methods:** Retrospective study of hospital records of a consecutive series of 24 patients who underwent placement of fully covered segmental stent from March 2015 to April 2018 was conducted. All procedure was performed under local anesthesia and fluoroscopic guidance. Esophagography was performed by orally take of iodine contrast agent. A 5F catheter and a stiff guide wire were introduced in the esophagus. A fully covered segmental stent was delivered and implanted along the stiff guide wire. The upper endoscopy and chest computed tomography scan were used for the assessment of the location and length of stenosis on admission and during follow-up. The technical success and complications were collected and analyzed.

**Results:** Stent placement was successful in all patients without procedure-related deaths. Twenty-four covered segmental stents were implanted. A total of eight major complications (33.3%) were found, and stent migration was the most common complication (16.7%). The median follow-up time was 4.5 months (interquartile range: 0.8–14.0 months). Adjustment was required in 3 patients (12.5%) due to stent migration. The mean dysphagia score before stenting and end of follow-up was  $3.3\pm0.5$  and  $1.0\pm1.6$  (P<0.0001). Four covered segmental stents were removed due to stent migration or intolerance.

**Conclusions:** Stenting using novel fully covered self-expandable segmental metallic stent is safe and effective in dysphagia palliation of refractory esophageal stenosis.

Keywords: Dysphagia; esophageal neoplasm; palliative care; self-expanding metal stents

Submitted Sep 29, 2018. Accepted for publication Dec 20, 2018. doi: 10.21037/jtd.2019.04.02 **View this article at:** http://dx.doi.org/10.21037/jtd.2019.04.02

# Introduction

Almost half of patients with esophageal cancer are unresectable at the time of diagnosis due to advancement or distant metastases or significant comorbidities. Those patients have a poor prognosis, with a 5-year overall survival rate of less than 15% (1,2). Complete resection and lymphadenectomy combined with preoperative

chemoradiation therapy is a standard management, however, curative-intent treatment is possible in less than 40% of patients. The palliative treatment is the only option in a majority of these patients under this circumstance. The covered self-expanding metal stents (SEMS) is an effective procedure in restoring patency and relieving dysphagia (3), which has been widely used for patients with unresectable refractory esophageal fistula or esophageal stenosis (4-7). The large number of different covered metal stents available currently (8,9); however, SEMS including Choostent show "hard" connection by steel wire. The disadvantage of this stent is that it cannot bend and is not suitable for circuitous esophageal lesions. In order to overcome this shortcoming, a fully covered segmental stent by "soft" connection with nylon wire was used in this study. We aimed to study the covered self-expandable segmental metallic stents in terms of efficacy, complications, and long-term outcomes.

# Methods

This study was approved by the Ethics Committee Board of our Hospital (Keyan-2015-113). All informed consents were obtained from the patients.

# Study design

From March 2015 to April 2018, all patients with refractory esophageal stenosis who underwent placement of fully covered segmental stents were included and retrospectively analyzed, regardless of their histological types. The fully covered segmental stents were used in patients with refractory or circuitous esophageal stenosis confirmed by esophagography and chest computed tomography (CT) scan. Exclusion criteria included patients with mediastinal infiltration causing esophageal fistula and dysphagia due to lung cancer or lymphomas. The upper endoscopy and chest CT scan were used for the assessment of the location and length of stenosis.

# Covered segmental stents

The fully covered self-expandable segmental metallic stents with double-layered polytetrafluoroethylene membrane were used in this study (ST71-224; Micro-Tech Co. Ltd, Nanjing, China). The stent was made of nitinol alloy and each stent segment was (2 cm in length) was connected with nylon wire. Both sides of stent were fully covered and both ends of the stent exceed about 5 mm. The stent had a diameter of 16, 18, or 20 mm and a length of 80, 100, 120, or 140 mm. The recovery lines were used for adjustment or removal of stent (*Figure 1*). The stent delivery system was 8 mm in diameter and 650 mm in length.

# Technical details of stenting

All procedure was performed under local anesthesia and fluoroscopic guidance, without the need of esophageal endoscopy. Esophagography was performed by orally take of iodine contrast agent to show the location and length of stenosis. A 5F catheter (Cook Corporation, Bloomington, USA) was introduced, and a stiff guide wire was then introduced. The covered segmental stent was implanted along the stiff guide wire. After stent placement, esophagography was performed again to confirm the patency of stent (*Figure 1*). A 10–14F long sheath was inserted via recovery line for stent adjustment or removal if necessary. The upper endoscopy and chest CT scan were used for the assessment of the location and length of stenosis during follow-up (*Figure 2*).

# Definition

Minor complications were defined as chest discomfort or pain, insufficient stent expansion required balloon dilation, and mild gastroesophageal reflux. Major complications were defined as massive hemorrhage, stent migration or restenosis, esophageal perforation, and esophageal fistula (5). The dysphagia grade was calculated by using following scale classification: grade 0 = swallowing without dysphagia, grade 1 = dysphagia to solid food, grade 2 = dysphagia to soft solid food, grade 3 = dysphagia to liquids, and grade 4 = inability to swallow saliva or due to esophageal fistula.

# Statistical analysis

Continuous variables were reported as means  $\pm$  standard deviation (SD) or median with interquartile ranges (IQR) when data were not normally distributed. Categorical variables were shown as proportions. The student's *t*-test and one-way ANOVA were used for comparing continuous variables by using Prism 5.0 software (GraphPad Software Inc, San Diego, USA). Significance was taken at P<0.05.

#### Results

Baseline demographics and indications for stenting are

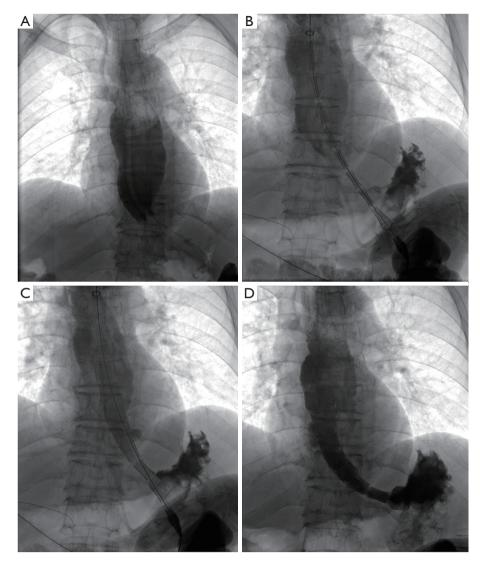

**Figure 1** Fully covered segmental stent placement for a 70-year-old man with severe stenosis due to adenocarcinoma of esophagus. (A) Esophagography showed a severe stenosis in the lower esophagus; (B,C) the delivery system of covered segmental stent was inserted, and the stent was released successfully; (D) after stent placement, esophagography was performed again to confirm the patency of stent.

shown in *Table 1*. Twenty-four patients were enrolled in this study, 13 male and 11 female, with a median age of 74.5 years. Fifteen patients showed esophageal carcinoma, 5 patients showed carcinoma of gastric cardia and 4 patients showed compression stenosis. Thirteen patients (54.2%) showed stenosis in the lower esophagus. Three patients underwent surgical resection and 8 patients received chemotherapy or radiotherapy before stenting. A total of 24 segmental esophageal stents were used. Stent placement was technically successful in all patients. Stent removal was performed in 4 patients due to stent migration (n=3)

or intolerance of stent (n=1). The median diameter and length are 18 and 110 mm, respectively. Airway stents were inserted in six patients with comorbidity of airway stenosis. Five patients underwent transarterial infusion of chemotherapy for esophageal cancer (*Table 2*).

There were no perioperative deaths related to the stenting procedure. Two patients complained of mild chest pain or discomfort immediately after segmental stent placement. The pain disappeared within 3 days without any treatment. A total of 8 major complications (33.3%) were found after segmental stent placement. Stent

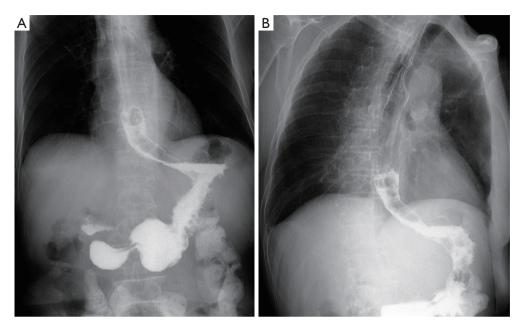

Figure 2 Follow-up of esophagus by esophagography. Anteroposterior (A) and oblique (B) esophagography showed that the stent was in good position and the contrast agent passed smoothly.

stent placement	
Variables	Median (IQR) or number (%) (N=24)
Demographic factors	
Age (years)	74.5 (60.8–80.0)
Gender, man	13 (54.2)
Comorbidities	
Hypertension + diabetes mellitus	1 (4.2)
Hypertension+ diabetes mellitus+ coronary disease	2 (8.3)
Airway stenosis	6 (25.0)
Indications for stent placement	
Esophageal carcinoma	15 (62.5)
Carcinoma of gastric cardia	5 (20.8)
Compression stenosis	4 (16.7)
Location of stenosis	
Middle esophagus	6 (25.0)
Middle and upper esophagus	2 (8.3)
Middle and lower esophagus	3 (12.5)
Lower esophagus	13 (54.2)
Table 1 (continued)	

 Table 1 Baseline demographics in patients undergoing segmental stent placement

Table 1 (continued)

Table 1	(continued)
LADIC L	(communu)

Variables	Median (IQR) or number (%) (N=24)
Previous treatments before stenting	
Surgical resection	3 (12.5)
Chemotherapy or radiotherapy	8 (33.3)
None of above	13 (54.2)
IOP intorquartilo rango	

IQR, interquartile range.

migration was the most common complication (*Figure 3*), with a migration rate of 16.7% (4/24). Bleeding caused by tumor breakage was found in 1 patient about 3 hours after stenting. Complete migration was found in 3 patients, and stent removal was performed for them. Stent restenosis was found in 2 patients, with no need of treatment (*Table 3*).

Dysphagia score decreased significantly after placement of covered segmental stent placement (P<0.0001). During a median period follow-up of 4.5 months, loss of follow-up was found in 1 patient. By the end of follow-up, 6 patients survived without obvious symptom and 17 patients were dead. The survival rates were 54.9%, 36.6%, 18.3% for 6, 12 and 24 months, respectively. The mean survival was 10.8 months (*Figure 4*).

#### Journal of Thoracic Disease, Vol 11, No 4 April 2019

Table 2 General characteristics of analyzed subjects

· · · · ·	
Variables	Median [IQR] or number (%)
Dysphagia score	
Score on admission before stenting	3 [3–4]
Score at the last follow-up after stenting	0 [0–3]
Diameter/length of esophageal stents	N=24
Stent length, mm	110 [100–120]
Stent diameter, mm	18 [18–19.5]
Simultaneous balloon dilatation	N=9
Balloon length, mm	40
Balloon diameter, mm	16 [14–20]
Airway stenting placement	6 (25.0)
Transarterial infusion of chemotherapy for esophageal cancer	5 (20.8)
Radioactive particle placement	2 (8.3)
IOR interquartile range	

IQR, interquartile range.

# Discussion

Owing to the simplicity of placement and wide spectrum of size available, SEMS have been most widely used in patients with malignant dysphagia (5,10). SEMS has proven to be technical advancement, requiring minimal dilatation, and resulting in lower morbidity and better quality of life (11,12). The large number of different covered metal stents available on the market (8,9), however, use of SEMS is not free from drawbacks or even life-threatening complications, such as the risk of migration, restenosis caused by malignant or granulomatous ingrowths, and difficulties or failure in stent removal (13,14). Besides, SEMS is often easier accepted by patients, however, no conclusive scientific evidence exists on this issue (15,16).

Commonly used SEMS show "hard" connection by steel wire, making the steel wire to form a continuous whole. Choostent is also connected by steel wire. The disadvantage of this kind of stent is that the flexibility is inadequate and it may not suitable for circuitous esophageal lesions. In

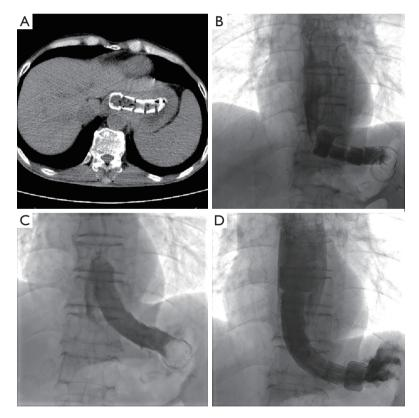

**Figure 3** Stent migration and stent adjustment. (A) Chest CT showed that the stent was migrated into the gastric cavity 1.2 months after stenting; (B) esophagography also showed the migration of stent; (C) the stent was adjusted upward through the recovery line; (D) esophagography was performed again to confirm the location and patency of stent. CT, computed tomography.

Table 3 Complications after stenting

1 0	
Complications	Number (%)
Stent migration	4 (16.7)
Partial-adjustment	1 (4.2)
Complete-removal	3 (12.5)
Stent restenosis	2 (8.3)
Stent intolerance	1 (4.2)
Bleeding caused by tumor breakage	1 (4.2)

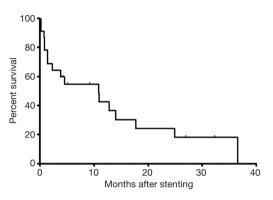

**Figure 4** Follow-up result of percent survival. The survival rates were 54.9%, 36.6%, 18.3% for 6, 12 and 24 months, respectively. The mean survival was 10.8 months.

order to overcome this shortcoming, a covered segmental stent by "soft" connection with nylon wire was used in the current study, which showed the advantages of flexibility in adapting to angulated stenosis. The segmental stent conforms to the esophageal curvature to the minimize the bending stress, and thus reduces the stimulation of the stent to the esophageal wall. The stent can be tightly attached to the esophageal wall in order to reduce the complication of stent migration. The stents were fully covered and both ends of the stent exceed about 5 mm, which greatly reduced the stent stimulation and minimized the incidence of restenosis. In this study, stent placement was successful in all patients with no procedure-related deaths. Stent removal was performed in 4 patients due to complications of stent migration or intolerance.

Major complications were observed in 48% and 33% of the Polyflex stent and Ultraflex stent, respectively (5). This study showed a similar rate of complication, 33.3% of major complications were found after segmental stent placement. It is reported that the migration rate ranged

#### Bi et al. Segmental stent for refractory esophageal stenosis

between 0% to 19% for Ultraflex, 6% to 17% for Polyflex stents and 4% to 9% for Flamingo stents (5,17,18). Stent migration was the most common complication in this study, with a migration rate of 16.7% (4/24), which was similar to previous reports (5,17,18). Complications requiring additional intervention are frequent (19,20). Despite the reported complications (21), we believe the covered segmental stent is still the best available palliative option in our patients.

The choice of stent diameter may represent an important factor for the successful insertion of stent. Compared to other SEMS, the use of stent with a large diameter significantly reduced the formation of granulation tissue, the chances of recurrent dysphagia, and the risk of food obstruction (22). Although Choostent placement in the oropharynx showed less traumatic and postprocedural pain, no significant differences in outcomes or complication rates have been reported with the available covered SEMS, such as Ultraflex, the Choostent or stent with anti-reflux valve (5,20,23). It is necessary to compare the covered segmental stent with other SEMS in the future.

In conclusion, stenting using the novel fully covered selfexpandable segmental metallic stent is safe and effective in dysphagia palliation of refractory esophageal stenosis.

#### Acknowledgements

*Funding*: This work was supported by National Natural Science Foundation of China (grant No. 81501569).

## Footnote

*Conflicts of Interest*: The authors have no conflicts of interest to declare.

*Ethical Statement*: This study was approved by the Ethics Committee Board of our Hospital (Keyan-2015-113). All informed consents were obtained from the patients.

# References

- Sundelöf M, Ye W, Dickman PW, et al. Improved survival in both histologic types of oesophageal cancer in Sweden. Int J Cancer 2002;99:751-4.
- Kubba AK, Krasner N. An update in the palliative management of malignant dysphagia. Eur J Surg Oncol 2000;26:116-29.

## Journal of Thoracic Disease, Vol 11, No 4 April 2019

- Bethge N, Sommer A, von Kleist D, et al. A prospective trial of self-expanding metal stents in the palliation of malignant esophageal obstruction after failure of primary curative therapy. Gastrointest Endosc 1996;44:283-6.
- Baron TH. Expandable metal stents for the treatment of cancerous obstruction of the gastrointestinal tract. N Engl J Med 2001;344:1681-7.
- Conio M, Repici A, Battaglia G, et al. A randomized prospective comparison of self-expandable plastic stents and partially covered self-expandable metal stents in the palliation of malignant esophageal dysphagia. Am J Gastroenterol 2007;102:2667-77.
- Bona D, Sarli D, Saino G, et al. Successful conservative management of benign gastro-bronchial fistula after intrathoracic esophagogastrostomy. Ann Thorac Surg 2007;84:1036-8.
- Włodarczyk JR, Kużdżał J. Stenting in Palliation of Unresectable Esophageal Cancer. World J Surg 2018;42:3988-96.
- Riccioni ME, Shah SK, Tringali A, et al. Endoscopic palliation of unresectable malignant oesophageal strictures with self-expanding metal stents: comparing Ultraflex and Esophacoil stents. Dig Liver Dis 2002;34:356-63.
- Nathwani RA, Kowalski T. Endoscopic stenting of esophageal cancer: the clinical impact. Curr Opin Gastroenterol 2007;23:535-8.
- Roy-Choudhury SH, Nicholson AA, Wedgwood KR, et al. Symptomatic malignant gastroesophageal anastomotic leak: management with covered metallic esophageal stents. AJR Am J Roentgenol 2001;176:161-5.
- Madhusudhan C, Saluja SS, Pal S, et al. Palliative stenting for relief of dysphagia in patients with inoperable esophageal cancer: impact on quality of life. Dis Esophagus 2009;22:331-6.
- Yajima K, Kanda T, Nakagawa S, et al. Self-expandable metallic stents for palliation of malignant esophageal obstruction: special reference to quality of life and survival of patients. Dis Esophagus 2004;17:71-5.

**Cite this article as:** Bi Y, Ren J, Li J, Yu Z, Han X, Wu G. A novel fully covered self-expandable segmental metallic stents for the treatment of refractory esophageal stenosis. J Thorac Dis 2019;11(4):1363-1369. doi: 10.21037/jtd.2019.04.02

- 13. Baron TH. A practical guide for choosing an expandable metal stent for GI malignancies: is a stent by any other name still a stent? Gastrointest Endosc 2001;54:269-72.
- Mayoral W, Fleischer D, Salcedo J, et al. Nonmalignant obstruction is a common problem with metal stents in the treatment of esophageal cancer. Gastrointest Endosc 2000;51:556-9.
- 15. Vleggaar FP. Stent placement in esophageal cancer as a bridge to surgery. Gastrointest Endosc 2009;70:620-2.
- Lopes TL, Eloubeidi MA. A pilot study of fully covered self-expandable metal stents prior to neoadjuvant therapy for locally advanced esophageal cancer. Dis Esophagus 2010;23:309-15.
- 17. Bethge N, Vakil N. A prospective trial of a new selfexpanding plastic stent for malignant esophageal obstruction. Am J Gastroenterol 2001;96:1350-4.
- Dormann AJ, Eisendrath P, Wigginghaus B, et al. Palliation of esophageal carcinoma with a new selfexpanding plastic stent. Endoscopy 2003;35:207-11.
- Ross WA, Alkassab F, Lynch PM, et al. Evolving role of self-expanding metal stents in the treatment of malignant dysphagia and fistulas. Gastrointest Endosc 2007;65:70-6.
- 20. Bona D, Laface L, Siboni S, et al. Self-expanding oesophageal stents: comparison of Ultraflex and Choostent. Chir Ital 2009;61:641-6.
- Christie NA, Buenaventura PO, Fernando HC, et al. Results of expandable metal stents for malignant esophageal obstruction in 100 patients: short-term and long-term follow-up. Ann Thorac Surg 2001;71:1797-801; discussion 1801-2.
- 22. Verschuur EM, Steyerberg EW, Kuipers EJ, et al. Effect of stent size on complications and recurrent dysphagia in patients with esophageal or gastric cardia cancer. Gastrointest Endosc 2007;65:592-601.
- Elphick DA, Smith BA, Bagshaw J, et al. Self-expanding metal stents in the palliation of malignant dysphagia: outcome analysis in 100 consecutive patients. Dis Esophagus 2005;18:93-5.