Pulmonary arteriovenous malformations presenting as refractory heart failure

Ying Liao, Kai-Hong Chen, Guo-Yong Huang, Wei Song

Department of Cardiology, Longyan First Hospital, Fujian Medical University, Longyan 364000, China Correspondence to: Ying Liao. Department of Cardiology, Longyan First Hospital, Fujian Medical University, Longyan 364000, China. Email: wingjays@163.com.

Abstract: A 22-year-old young man with a history of idiopathic dilated cardiomyopathy (IDC) was admitted to our hospital due to difficult-to-control heart failure. A thoracic X-ray showed multiple nodules at the both pulmonary hilus and upper lobe of the right lung. Computed tomography (CT) angiography of the thorax confirmed arteriovenous malformation (AVM). However, effective treatment was impossible due to the poor physical condition; he died a few days later. Here we reported on the case of pulmonary arteriovenous malformations (PAVMs) being misdiagnosed as refractory heart failure.

Keywords: Pulmonary arteriovenous malformations (PAVMs); heart failure; idiopathic dilated cardiomyopathy (IDC)

Submitted Feb 17, 2014. Accepted for publication Jul 21, 2014. doi: 10.3978/j.issn.2072-1439.2014.07.39 View this article at: http://dx.doi.org/10.3978/j.issn.2072-1439.2014.07.39

Introduction

Pulmonary arteriovenous malformations (PAVMs) are abnormal direct communications between the pulmonary arteries and veins without interposition of a capillary bed (1,2). PAVMs are lack of specificity and relatively rare, which are sometimes misdiagnosed as other common cardiopulmonary problems (3,4).

Case presentation

A 22-year-old young man with a history of idiopathic dilated cardiomyopathy (IDC) was admitted to our hospital during the past 7 months. He presented with progressive dyspnea on exertion, palpitation, cough and cyanosis. He had a history of viral encephalitis, which presented with epilepsy 7 years ago. There was no personal of family history of hereditary haemorrhagic telangiectasia (HHT). At first admission, he was admitted to Department of Neurology due to epilepsy and syncope. While in hospital, he developed third-degree atrioventricular (AV) block and sudden cardiac arrest. Receiving cardiopulmonary resuscitation (CPR) and endotracheal intubation, he was transferred to the intensive care unit (ICU) for further treatment. Subsequently, he experienced cerebral infarction. After neurological recovery, he was transferred to the Department of Cardiology owing to intermittent third-degree AV block. Hemoglobin (HGB), pro-B-type natriuretic peptide (pro-BNP), and arterial blood gas analysis were almost normal. Echocardiography (UCG) revealed that moderate dilation of the left ventricle (LV) and severely decreased LV function with ejection fraction (EF) of 31% (Table 1). Thoracic X-ray did not show nodules (Figure 1A). Computed tomography (CT) of the thorax revealed right upper lobe pneumonia (Figure 1B). CT of the head revealed a right cerebral infarction. Coronary angiography showed normal coronary arteries. Excluding other common reasons resulting in heart failure, the patient was diagnosed with IDC, congestive heart failure, NYHA Class III-IV, intermittent third-degree AV block and acute cerebral infarction. He received permanent pacemaker implantation and his medications included aspirin, simvastatin, metoprolol, losartan, digoxin, and diuretic. Then, he was hospitalized due to recurrent dyspnea for four times which can be relieved by anti-heart failure therapy temporarily. With implanted pacemaker, his symptoms of

Table 1 The parameters of echocardiography							
Time of	Date of	Left ventricle	Left atrium	Right ventricle	Right atrium	Ejection fraction	Predicted pulmonary
admission	admission	(mm)	(mm)	(mm)	(mm²)	(EF) (%)	arterial pressure (mmHg)
1	08 Aug 2012	55	46	19	Normal	45	Normal
1	22 Aug 2012	57.2	28	12	Normal	45	Normal
1	05 Sep 2012	68	40	12	Normal	31	47
2	02 Nov 2012	64	39	12	Normal	48	38
3	05 Jan 2013	64	41	13	35×48	31	56
4	07 Feb 2013	68	42	20	63×55	23	45
5	19 Feb 2013	65	55	20	57×55	38	58

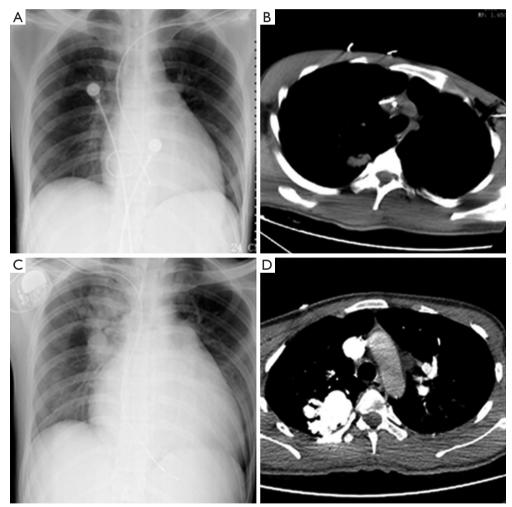

Figure 1 Imaging findings of a 22-year-old young man with pulmonary arteriovenous malformations. (A) Thoracic X-ray revealing no nodule for the first admission; (B) thoracic CT revealing right upper lobe pneumonia; (C) thoracic X-ray revealing nodules at the both pulmonary hilus and upper lobe of the right lung for the last admission; (D) contrast-enhanced CT revealing a large nodular lesion suggestive of pulmonary arteriovenous malformations at right upper lobe. CT, computed tomography.

Journal of Thoracic Disease, Vol 6, No 9 September 2014

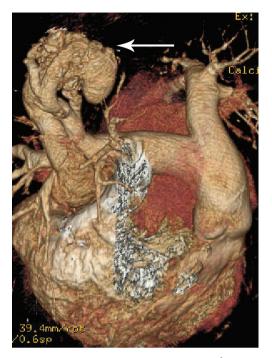

Figure 2 CT angiography showed a 33×35 mm² arteriovenous malformation at right upper lobe. CT, computed tomography.

epilepsy did not happen again.

At the last admission, he had cyanosis and dyspnea at rest without improvement to oxygen supplemental and anti-heart failure therapy. The patient's HGB was 170 g/L, pro-BNP was 7,851 pg/mL. Arterial blood gas analysis revealed pO₂ 30.9 mmHg, pCO₂ 28.9 mmHg, SaO₂ 62.8%. Electrocardiogram (ECG) and Holter ECG screenings revealed sinus tachycardia, abnormal Q waves in lead V1-V4. UCG revealed a severely dilated, poor functioning heart (LV 65 mm, EF 38%); predicted pulmonary arterial pressure was 58 mmHg (Table 1). Thoracic X-ray showed multiple nodules at the both pulmonary hilus and upper lobe of the right lung (Figure 1C). We believed that "IDC, congestive heart failure" cannot explain the patient's cyanosis, so CT angiography was obtained to detect other pulmonary diseases. CT angiography showed a 33×35 mm² arteriovenous malformation (AVM) at right upper lobe (Figures 1D,2). However, effective treatment was impossible due to the poor physical condition; he died a few days later.

Discussion

PAVMs are usually congenital in origin, but may be acquired in various conditions, such as hepatic cirrhosis,

mitral stenosis, trauma, actinomycosis, schistosomiasis and other cancers (1,5,6). In congenital PAVMs, 70% of patients have a history of HHT. PAVMs are usually asymptomatic, but can cause dyspnea, chest pain, cough, and haemoptysis. Various neurological complications such as stroke, brain abscess and paradoxical embolism may occur. It is a remarkable fact that HHT is characterized by the development of multiple AVMS in the skin, mucous membranes, and/or visceral organs, e.g., epitaxis, telangiectasia, PAVMs, and liver AVMs. Sometimes, the two diseases may coexist (5). Contrast-enhanced UCG is useful in the assessment of PAVMs since it helps to distinguish between intracardiac and extracardiac shunts. Intracardiac shunts are characterized by the visualization of bubbles in the left heart chambers within 1-2 cardiac cycles after appearing in the right atrium. In patients with intrapulmonary shunts, this event occurs after a delay of 3-8 cardiac cycles (3). Indeed, CT angiography is a valuable tool in diagnosing and defining the vascular anatomy of PAVMs (5). Symptomatic PAVMs were treated surgically before, such as surgical ligation, segmentectomy, lobectomy and pneumonectomy (7-9). Nowadays transcatheter embolization is recognized to be more efficacious and safe, such as embolic agents, stainless steel embolization coils, mini-balloons, or Amplatzer vascular Plug II (10,11).

There are some points to be considered. Firstly, this patient with a history of IDC was admitted to hospital with recurrent dyspnea. UCG showed dilated LV with decreased function. He can be temporarily relieved by antiheart failure therapy, but was repeatedly hospitalized due to recurrent attacks of dyspnea. The diagnosis of IDC must be reviewed once symptoms cannot be improved. Secondly, at first hospitalization, HGB, BNP and arterial blood gas analysis did not reveal any abnormality. X-ray did not show nodules. CT revealed right upper lobe pneumonia, which should relate to endotracheal intubation at that time. During treatment, HGB and BNP gradually increased with blood oxygen declining. At the fourth time, X-ray revealed nodules, but we did not pay attention yet. Seven months later, the pneumonia was confirmed as PAVMs by CT angiography. We believed that clinical symptoms and signs of PAVMs were absent initial. The PAVMs have a natural tendency to increase in size over time owing intrinsic and extrinsic factor, which caused recurrent dyspnea ultimately. Various factors including stress, hypoxemia, and also pulmonary arterial hypertension (PAH) may explain this phenomenon (5,6). Thirdly, the patient suffered from cerebral infarction, which was believed to

relate to thromboembolia after CPR initial. Combining with the history, stroke may be responsible for a right-toleft shunt leading to paradoxical embolism. Fourthly, it is difficult to explain why the patient presented with thirddegree AV block. We speculated that the patient might present with myocarditis, AV block and Adams attack 7 years ago. Unfortunately, he was misdiagnosed as epilepsy and viral encephalitis, because the symptoms of "epilepsy" disappeared after the pacemaker implantation.

The last, heart failure secondary to the hyperdynamic circulatory situation caused by AVMs is a well-known clinical entity. Cho *et al.* (12) described unusual cases in which HHT patients presented with high-output heart failure, which usually caused by shunting of blood through AVMs in the liver. In order to supply blood to vital organs, cardiac output is increased with elevated stroke volume and heart rate, leading to high out-put heart failure (12,13). Besides the influence of PAVM, We supposed high-output failure may be another explanation for dyspnea. But it was a pity that the CT angiography of the liver did not obtain.

Even though PAVMs are rare anomalies, they should be considered in the differential diagnosis of cardiopulmonary disorders. The diagnosis of IDC requires excluding other diseases carefully, especially in cases not responding to antiheart failure therapy.

Acknowledgements

This study was approved by the Ethics Committee of the Longyan First Hospital, Fujian Medical University. *Disclosure:* The authors declare no conflict of interest.

References

- Faughnan ME, Palda VA, Garcia-Tsao G, et al. International guidelines for the diagnosis and management of hereditary haemorrhagic telangiectasia. J Med Genet 2011;48:73-87.
- 2. Papla B, Białas M, Urbańczyk K, et al. Pulmonary arteriovenous malformations in children and young adults.

Cite this article as: Liao Y, Chen KH, Huang GY, Song W. Pulmonary arteriovenous malformations presenting as refractory heart failure. J Thorac Dis 2014;6(9):E169-E172. doi: 10.3978/j.issn.2072-1439.2014.07.39

Pol J Pathol 2012;63:184-8.

- Wang LW, Kotlyar E, Bester L, et al. Pulmonary arteriovenous malformation: an unusual cause of exertional dyspnoea. Lancet 2013;381:1430.
- 4. Navratil M, Vidjak V, Rubić F, et al. Pulmonary arteriovenous malformations presenting as difficult-tocontrol asthma: a case report. J Med Case Rep 2013;7:32.
- Lacombe P, Lacout A, Marcy PY, et al. Diagnosis and treatment of pulmonary arteriovenous malformations in hereditary hemorrhagic telangiectasia: An overview. Diagn Interv Imaging 2013;94:835-48.
- 6. Khurshid I, Downie GH. Pulmonary arteriovenous malformation. Postgrad Med J 2002;78:191-7.
- Hirata T, Akagi K, Baba S, et al. Left pulmonary artery banding to repair ipsilateral diffuse pulmonary arteriovenous fistula. J Cardiothorac Surg 2012;7:77.
- Akiyama S, Hanada S, Uruga H, et al, Hereditary hemorrhagic telangiectasia with pulmonary arteriovenous malformations and embolic strokes treated successfully with video-assisted thoracoscopic resection. Intern Med 2013;52:1091-4.
- 9. Franzen O, Lund C, Baldus S. Pulmonary arteriovenous fistula in hereditary hemorrhagic telangiectasis. Clin Res Cardiol 2009;98:749-50.
- Hinterseer M, Becker A, Barth AS, et al. Interventional embolization of a giant pulmonary arteriovenous malformation with right-left-shunt associated with hereditary hemorrhagic telangiectasia. Clin Res Cardiol 2006;95:174-8.
- Kong JH, Oh TY, Kim JT, et al. Transcatheter Embolization of Giant Pulmonary Arteriovenous Malformation with an Amplatzer Vascular Plug II. Korean J Thorac Cardiovasc Surg 2012;45:326-9.
- 12. Cho D, Kim S, Kim M, et al. Two cases of high output heart failure caused by hereditary hemorrhagic telangiectasia. Korean Circ J 2012;42:861-5.
- Faughnan ME, Granton JT, Young LH. The pulmonary vascular complications of hereditary haemorrhagic telangiectasia. Eur Respir J 2009;33:1186-94.