

Robotic-assisted thoracoscopic surgery: left upper lobectomy

Jie Xiang, Su Yang, Wei Guo, Runsen Jin, Yajie Zhang, Xingshi Chen, Han Wu, Hailei Du, Dingpei Han, Kai Chen, Hecheng Li

Department of Thoracic Surgery, Ruijin Hospital, Shanghai Jiao Tong University, School of Medicine, Shanghai 200025, China *Correspondence to:* Hecheng Li, MD, PhD. Department of Thoracic Surgery, Ruijin Hospital, Shanghai Jiao Tong University, School of Medicine, 197 Ruijin Er Road, Shanghai 200025, China. Email: lihecheng2000@hotmail.com.

Abstract: Robotic-assisted surgery is now widely used in the field of thoracic surgery. We are going to share the experience of robotic surgery for left upper lobectomy. A 63-year-old patient underwent robotic-assisted thoracic surgery for a primary non-small cell lung cancer. The patient was discharged on postoperative day 3 without any perioperative complications. The pathological stage was T1aN0M0 (stage IA).

Keywords: Robotic-assisted thoracoscopic surgery; left upper lobectomy

Received: 02 December 2016; Accepted: 27 December 2016; Published: 15 February 2017. doi: 10.21037/amj.2017.01.10 View this article at: http://dx.doi.org/10.21037/amj.2017.01.10

Clinical data

The patient was a 63-year-old man admitted because of cough and pulmonary nodule detected by computed tomography (CT). Chest CT (Figure 1) showed a mass located in the posterior segment of the left upper lobe (2.5 $cm \times 2 cm$) that was lobulated with burr-like edges. The mass did not change after anti-inflammation therapy. The positron emission tomography-CT SUV_{max} was 6.5 and malignancy was considered. The mediastinal lymph node was negative and there was no distant metastasis. The patient's complaints did not include chills, low fever, night sweats, hoarseness, or fatigue of upper limbs. The cardiopulmonary function, blood gas analysis, and laboratory tests were normal. There was no positive sign or supraclavicular lymph node enlargement on physical examination. He had no past medical history. Preoperative stage was cT1N0M0 (IA). Informed consent for robotic-assisted thoracic lobectomy was obtained from patient before operation.

Operation steps

Anesthesia and body position

After the induction of general anesthesia, the patient was placed in a right lateral decubitus position under doublelumen endotracheal intubation. With his hands placed in front of his head, the patient was fixed in a jackknife

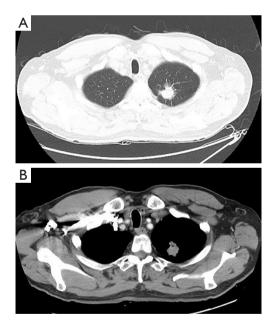

Figure 1 A mass located in the posterior segment of the left upper lobe (2.5 cm \times 2 cm) that was lobulated with burr-like edges.

position with single-lung (right) ventilation (Figure 2).

Ports

A 1.5-cm camera port (for a 12-mm trocar) was created in the 8th intercostal space (ICS) at the left mid axillary line,

AME Medical Journal, 2017

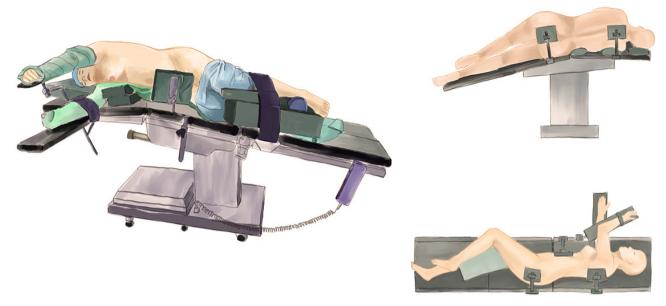

Figure 2 Jackknife position.

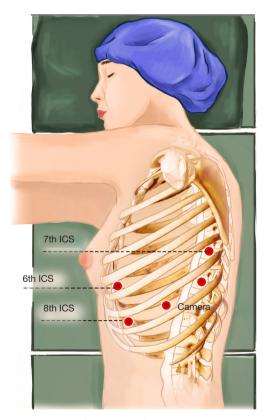

Figure 3 Ports in the $6^{\rm th},\,7^{\rm th}$, and $8^{\rm th}$ ICS. ICS, intercostal space.

and three separate 1.0-cm working ports (for 8-mm trocars) were made in the 6^{th} ICS (#1 arm) at the left anterior axillary line, the 8^{th} ICS (#2 arm) at the left posterior axillary line, and the left 7^{th} ICS (#3 arm), 2 cm from the spine. An auxiliary port (for a 12-mm trocar) was made in the 8^{th} ICS near the costal arch (*Figure 3*).

Installation of the surgical arms

The robot patient cart was positioned directly above the operating table and then connected. The #2 arm was connected to a bipolar cautery forces, and the #1 arm was connected to a unipolar cautery hook. An incision protector was used in the auxiliary port.

Surgical procedure

See Figures 4-18.

Postoperative condition

Postoperative treatments included anti-inflammatory and phlegm-resolving treatments. The thoracic drainage tube was withdrawn 1 day after surgery, and the patient was discharged 3 days after surgery. No complications were observed during hospitalization. Pathological diagnosis was left upper lobe invasive adenocarcinoma. All lymph nodes were negative. Postoperative pathological stage was

AME Medical Journal, 2017

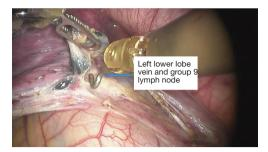

Figure 4 The inferior ligament of the left lung was cut, and group 9 lymph nodes were cleared.

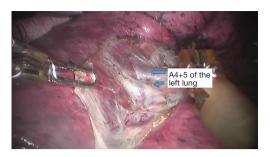

Figure 8 After dissecting from the interlobar fissure, and the branches of pulmonary artery were skeletonized.

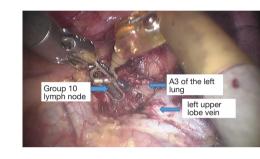

Figure 9 The anterior mediastinal pleura was opened, and the upper lobar veins were skeletonized to connect.

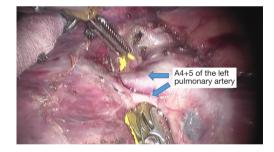

Figure 10 The lingular segmental artery was dissected and suspended with an elastic cuff.

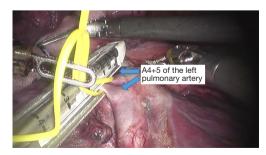

Figure 11 The lingular segmental artery was cut with Endo-GIA.

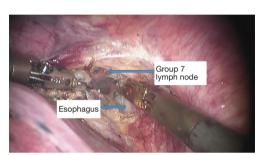

Figure 5 The posterior mediastinal pleura was opened, and the group 7 lymph nodes of the left carina of trachea were cleared.

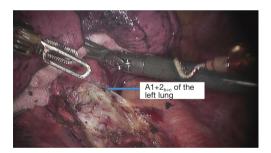

Figure 6 After dissecting from the posterior approach, the pulmonary artery and its branches were exposed.

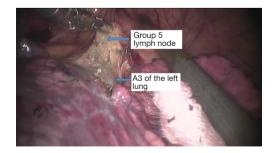

Figure 7 After dissecting along the arterial trunk, the superior mediastinal pleura was opened, and the group 5 and 6 lymph nodes were cleared.

Page 3 of 5

Page 4 of 5

AME Medical Journal, 2017

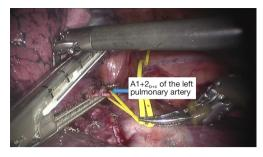

Figure 12 The apicoposterior segmental artery was cut with Endo-GIA.

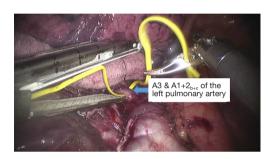

Figure 13 The left anterior segmental artery was cut with Endo-GIA.

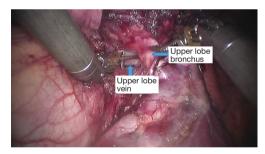

Figure 14 The fissure between the upper lobar veins and the bronchus was dissected.

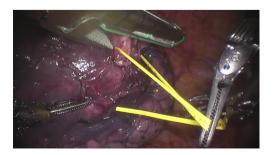

Figure 15 The upper lobar bronchus was cut with Endo-GIA.

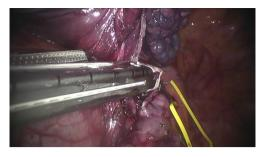

Figure 16 The upper lobar veins was cut with Endo-GIA.

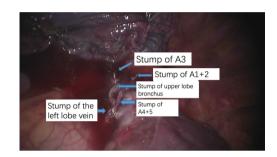

Figure 17 The lung was filled with water to check for air leaks.

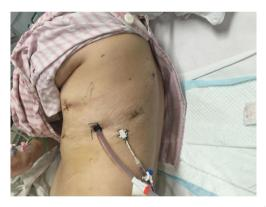

Figure 18 A chest cavity drainage tube was placed in the 8th ICS, and a pigtail tube was placed in the 10th ICS. ICS, intercostal space.

pT1aN0M0 (IA adenocarcinoma).

Discussion

Originally, the robotic system was developed for cardiac surgery. The first internal mammary artery graft were performed in 1999 and 2000 (1,2). After these experiences, robotic systems were used in other fields, such as thoracic surgery for a wide range of procedures, starting with simple ones such the resection of anterior or posterior mediastinal masses (3-5). Robotic technology has certain advantages, especially in minimally invasive anatomic lung resection. The advantages of the robot compared with video-assisted thoracoscopic surgery include improved visualization, improved instrumentation that provides the surgeon with more degrees of movement, better lymph node visualization and dissection, high magnification, the ability to teach using a dual console, and a simulator (6). The left upper lobectomy is the most challenging of all lobectomies because of the complex arterial branches in the left upper lobe. In particular, the short branch A³ hemorrhages easily when dissociating and pulling. The da Vinci Surgical System has four mechanical arms. The #3 arm can help the surgeon find the pulling location, which reduces the assistant's work. Hole of the #3 arm is relatively easy bleeding holes, beginners need to look at the punch. In all surgeries, we dissect the hilum using the posterior approach to expose the pulmonary artery which improves the safety. We inject CO₂ before withdrawing the specimen of lung lobe to form a closed space, which can keep the operation field clear. The assistant uses a forceps tong with a gauze roll to pull the lobe to provide room for the surgeon. Straight nails are used to cut the vessels to lower the cost for the patients.

Acknowledgements

Funding: None.

Footnote

Conflicts of Interest: The authors have completed the ICMJE uniform disclosure form (available at http://dx.doi. org/10.21037/amj.2017.01.10). The authors have no conflicts of interest to declare.

Ethical Statement: The authors are accountable for all aspects of the work in ensuring that questions related to the accuracy or integrity of any part of the work are appropriately investigated and resolved. All procedures

doi: 10.21037/amj.2017.01.10

Cite this article as: Xiang J, Yang S, Guo W, Jin R, Zhang Y, Chen X, Wu H, Du H, Han D, Chen K, Li H. Robotic-assisted thoracoscopic surgery: left upper lobectomy. AME Med J 2017;2:22.

performed in studies involving human participants were in accordance with the ethical standards of the institutional and/or national research committee(s) and with the Helsinki Declaration (as revised in 2013). Written informed consent was obtained from the patient for publication of this manuscript and any accompanying images.

Open Access Statement: This is an Open Access article distributed in accordance with the Creative Commons Attribution-NonCommercial-NoDerivs 4.0 International License (CC BY-NC-ND 4.0), which permits the non-commercial replication and distribution of the article with the strict proviso that no changes or edits are made and the original work is properly cited (including links to both the formal publication through the relevant DOI and the license). See: https://creativecommons.org/licenses/by-nc-nd/4.0/.

References

- 1. Carpentier A, Loulmet D, Aupecle B, et al. Computerassisted cardiac surgery. Lancet 1999;353:379-80.
- 2. Kappert U, Cichon R, Gulielmos V, et al. Roboticenhanced Dresden technique for minimally invasive bilateral internal mammary artery grafting. Heart Surg Forum 2000;3:319-21.
- Yoshino I, Hashizume M, Shimada M, et al. Thoracoscopic thymometromy with the da Vinci computer-enhanced surgical system. J Thorac Cardiovasc Surg 2001;122:783-5.
- 4. Bodner J, Wykypiel H, Greiner A, et al. Early experience with robot-assisted surgery for mediastinal masses. Ann Thorac Surg 2004;78:259-65; discussion 265-6.
- Rea F, Marulli G, Bortolotti L, et al. Experience with the "da Vinci" robotic system for thymectomy in patients with myasthenia gravis: report of 33 cases. Ann Thorac Surg 2006;81:455-9.
- Cerfolio RJ, Bryant AS. Perspectives on robotic pulmonary resection: It's current and future status. Ann Cardiothorac Surg 2012;1:59-60.