# Arrowhead approach for malignancies in the lower hemisphere of the breast

# Mona Poh-Choo Tan

MammoCare The Breast Clinic & Surgery, Singapore

Correspondence to: Mona Poh-Choo Tan, MBBS, FRCS (Ed). MammoCare The Breast Clinic & Surgery, 38 Irrawaddy Road, Singapore 329563, Singapore. Email: jabezhopems@gmail.com.

**Abstract:** Breast conservation treatment (BCT) is the preferred modality of treatment for early breast cancer. However, a moderate proportion of women will develop deformity and those with tumours in the lower hemisphere of the breast pose a particular challenge. Here, a technique is described which allows acceptable cosmetic outcome in women with small or medium-sized breasts without the use of therapeutic mammoplasty or volume replacement with flaps.

Keywords: Breast conservation treatment (BCT); oncoplastic surgery; breast cancer; small to medium-sized breasts

Submitted Nov 08, 2015. Accepted for publication Nov 11, 2015. doi: 10.3978/j.issn.2227-684X.2015.11.04 View this article at: http://dx.doi.org/10.3978/j.issn.2227-684X.2015.11.04

## Background

For decades, breast conservation treatment (BCT) was considered to provide similar survival outcomes compared to mastectomy. Recent data, however, appears to suggest differently. Although it is yet to be widely accepted and incorporated into guidelines for the contemporary treatment of breast cancer, there has been accumulating evidence over the last decade suggesting that BCT results in higher survival outcomes and better local control than mastectomy (1-3). In anticipation of the possible shift in treatment philosophy in line with these data and its potential impact, it would be logical to devise methods to optimise BCT rates.

Malignancies in the lower hemisphere of the breast pose a particular technical challenge for standard BCT. Resection of such tumours without due consideration for parenchymal repair often result in several forms of distortion. There may be unsightly depressions, irregular breast contours or 'birdbeak' deformities (4,5). Although therapeutic mammoplasty or volume replacement techniques with flaps are commonly advocated to avoid such poor aesthetics, it is possible to minimise distortion with less complex procedures. One such technique is described here which allows good cosmetic outcomes without the need for elaborate surgical procedures. This approach is particularly useful for women with small to medium sized breasts.

## **Technique**

Surgical planning involves the combination of skin incision design and tissue resection patterns. Unlike commonly advocated skin crease incisions in the lower inner quadrant (LIQ) of the breast, the 'arrowhead' is created by an intersection of radial and inframammary incisions, and is designed specifically for cancers close to the periphery of the gland (Figure 1). A section of skin is excised to enable apposition of the skin without a 'skin dune' effect once the parenchymal defect is closed. In the process, the excised skin forms the characteristic shape of an arrowhead. Either an elliptical or a triangular resection pattern may be used in conjunction with this incision to complete the surgical approach (Figure 2). Mobilisation of full thickness parenchymal pillars is required to allow advancement for tissue apposition and repair with sutures. It may be necessary to mobilise short skin flaps around the incision prior to skin closure. Where necessary, the resulting arrowhead incision may be incorporated into a mastectomy ellipse. The final cosmetic result 1 year after treatment is shown in Figure 3.

#### Tan. Arrowhead approach breast

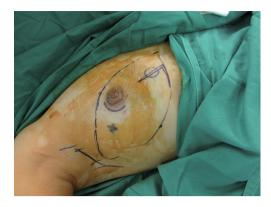

**Figure 1** The arrowhead incision is depicted for a patient with a 17 mm Grade 3 invasive ductal carcinoma of the right breast.

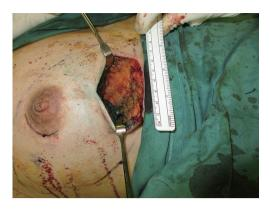

**Figure 2** The elliptical resection pattern is demonstrated in this intraoperative photograph.

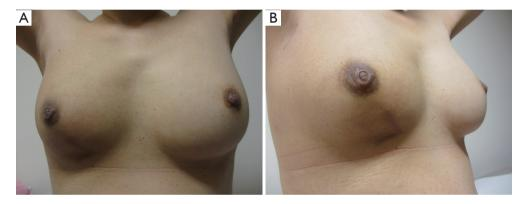

Figure 3 Cosmetic result 1 year after completion of treatment is shown.

## **Discussion**

Therapeutic mammoplasty or volume replacement techniques with flaps, which require special training, are often advocated for women who have small to mediumsized breasts with tumours in the lower hemisphere of the gland. There is a paucity in the literature describing techniques to prevent deformity in this position without the use of such procedures. The arrowhead approach is one that can be applied using general surgery techniques, rather than specifically adapted plastic techniques. This reductionist approach offers potential advantages of shorter operating time and improved scar perception by patients (6). Currently, the expected trend of surgical management in various disciplines for the future inclines towards minimising iatrogenic impact (7). Such a disposition has been demonstrated with axillary treatment in breast cancer, where less extensive surgery with the application of sentinel lymph node biopsy has not been shown to provide inferior

outcomes in terms of survival, regional control or quality of life when compared to axillary dissection. Likewise, less extensive surgery for the primary tumour which meets oncologic criteria of adequate margins and acceptable cosmesis (8) can be expected to offer similar outcomes in terms of local control. A recent study showed that more extensive surgery with complex oncoplastic breastconserving techniques resulted in slightly lower disease free survival when compared with the control group with standard BCT in the same time interval (9). These data in combination therefore warrants future research to evaluate the outcomes of the use of less complex techniques like the arrowhead approach for BCT in terms of operative time, complication risks, patient satisfaction, cosmesis, local control and survival.

#### Acknowledgements

The author wishes to acknowledge Ms Sitoh YingRui,

Davina for her assistance in photography.

## Footnote

*Conflicts of Interest:* The author has no conflicts of interest to declare.

# References

- Agarwal S, Pappas L, Neumayer L, et al. Effect of breast conservation therapy vs mastectomy on diseasespecific survival for early-stage breast cancer. JAMA Surg 2014;149:267-74.
- van Hezewijk M, Bastiaannet E, Putter H, et al. Effect of local therapy on locoregional recurrence in postmenopausal women with breast cancer in the Tamoxifen Exemestane Adjuvant Multinational (TEAM) trial. Radiother Oncol 2013;108:190-6.
- van der Heiden-van der Loo M, Siesling S, Wouters MW, et al. The Value of Ipsilateral Breast Tumor Recurrence as a Quality Indicator: Hospital Variation in the Netherlands. Ann Surg Oncol 2015. [Epub ahead of print].
- 4. Munhoz AM, Montag E, Arruda E, et al. Reliability of

**Cite this article as:** Tan MP. Arrowhead approach for malignancies in the lower hemisphere of the breast. Gland Surg 2016;5(1):83-85. doi: 10.3978/j.issn.2227-684X.2015.11.04

inferior dermoglandular pedicle reduction mammaplasty in reconstruction of partial mastectomy defects: surgical planning and outcome. Breast 2007;16:577-89.

- Holmes DR, Silverstein MJ. Triangle resection with crescent mastopexy: an oncoplastic breast surgical technique for managing inferior pole lesions. Ann Surg Oncol 2012;19:3289-91.
- Eichler C, Kolsch M, Sauerwald A, et al. Lumpectomy versus mastopexy--a post-surgery patient survey. Anticancer Res 2013;33:731-6.
- 7. Marescaux J, Diana M. Inventing the future of surgery. World J Surg 2015;39:615-22.
- Moran MS, Schnitt SJ, Giuliano AE, et al. Society of Surgical Oncology-American Society for Radiation Oncology consensus guideline on margins for breastconserving surgery with whole-breast irradiation in stages I and II invasive breast cancer. Ann Surg Oncol 2014;21:704-16.
- De Lorenzi F, Hubner G, Rotmensz N, et al. Oncological results of oncoplastic breast-conserving surgery: Long term follow-up of a large series at a single institution: A matched-cohort analysis. Eur J Surg Oncol 2015. [Epub ahead of print].