THE PROLIFERATIVE ACTIVITY OF MEDULLO-BLASTOMA AND ITS RELATIONSHIP WITH PROGNOSIS

Liang Sitai 梁思泰 Zhang Qinghui 张庆慧 Gu Yuejie*顾跃捷 Li Hong 李红 Tan Yanquan 谭燕泉 Su Xiaoping 苏晓萍

Department of Pathology, the Affiliated Hospital, Shandong Medical University, Jinan 250012 * Department of Neurosurgery, the Second affiliated Hospital, SMU

Proliferating cell nuclear antigen (PCNA) is a cellcycle-related nuclear protein, which is essential for DNA synthesis. It could reflect cell proliferating activity. And there're reports that it has got relationship with prognosis of many tumors. Immunohistochemistry was used to detect the expression of PCNA in medulloblastoma and to study its relationship with prognosis, differentiation, histological classification, size and mitotic index. The results showed that the expression of PCNA is related significantly only with the prognosis, i.e. the lower the expression, the better the prognosis. But no relationship of the expression of PCNA with differentiation, histological classification, size and mitotic index of the tumor could be found.

Key words: Proliferating cell nuclear antigen (PCNA), Prognosis, Medulloblastoma, Immunohistochemistry

Proliferating cell nuclear antigen (PCNA) is the polymerase & accessory protein in DNA synthesis. So the level of PCNA is directly correlated with DNA synthesis and the proliferative activity of cells, and PCNA plays an important role in it.¹ Hence PCNA expression demonstrates the proliferative activity of cells.² The level of PCNA expression has got some relationship with prognosis, differentiation, etc. of tumors.³⁻⁵ Medulloblastoma is a common malignant tumor in childhood. But there're only a few reports about PCNA expression on medulloblastoma until now. We observed PCNA expression in medulloblastoma and studied its relationship with histological classification, differentiation, size, mitotic index and prognosis of medulloblastoma.

MATERIALS AND METHODS

A total of 63 cases of resected medulloblastomafrom 1974-1995 were selected from the Dept. of Pathology, Affiliated Hospital, Shandong Medical University, which has got detailed data including follow-up. All the specimen were routinely formalinfixed, paraffin-embedded and HE stained.

Routine LSAB method was applied following microwave procession. The monoclonal antibody of PCNA (PC-10) is the product of Sigma Corp with working solution 1: 100. LSAB Kit was bought from Boster Corp.

RESULTS

General Analysis

According to WHO histological typing of tumors of central nervous system (1993),⁶ 63 cases of medulloblastoma include 46 classic, 7 desmoplastic and 10 classic with partial desmoplastic. Measuring the longest diameter of the tumors, the maximal is 7

Accepted May 10, 1997

This work was supported by the grant of the Chinese National Science Foundation (No. 39270302)

cm while the mean is 4.3 cm. Mitosis could be found in each of the cases more or less, ≤ 10 mitosis per 5 high fields was taken as weak(+), >10 as strong (++). Then 31 cases was measured as (+), 32 as (++). And differentiation could be observed in 44 cases, which is Homer-Wright rosette, pale island and glial differentiation. In some cases only one form of differentiation could be observed while in the others two or all the three ones.

Immunohistochemistry

The positive granules of PCNA are brownish vellow localized in the nuclei of the tumor cells. The intensity was scored according to the percentage of positive cells as the following: $\leq 25\%$ as very weak (+), 26% - 50% as weak (++), 51% - 75% as strong (+++) and >75% as very strong (++++). Thus 21 out of 63 is (+), 22 is (++), 15 is (+++) and 5 is (++++). The distribution and intensity of the positive cells are not even. They are diffusely scattered in one region while densely packed in the others, and strongly positive in one region while weakly positive in the other (Figure 1,2). In the regions showing differentiation only a few positive cells exist, esp. in pale island there've only a few positive cells at the peripheral region (Figure 3), which is in keeping with the observation of Schiffer and Katsetos^{4,7} and also shows that the differentiation of the tumor cells has got certain impact on the expression of PCNA. The relationship of PCNA expression with differentiation was listed in Table 1, with size in Table 2, with histological classification in Table 3, with mitotic index in Table 4. Statistical test shows no relationships of PCNA expression with these four indices could be found (all Ps >0.05).

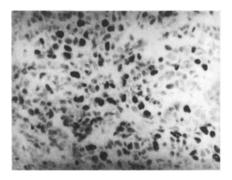

Fig 1. PCNA tumor cells are diffusely spreaded and weakly positive (LSAB × 40)

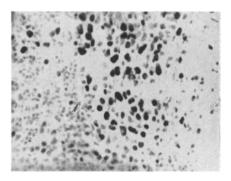

Fig 2. PCNA tumor cells are densely packed and strongly positive (LSAB \times 40)

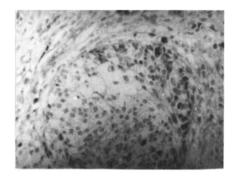

Fig 3. PCNA only a few positive cells existed in the peripheral region of pale island (LSAB \times 40)

Prognosis

The follow-up was completed in all the cases. 34 cases had got survival period of <12 months

while 29 had one of ≥ 12 months, among which 5 had got much longer survival period of >100 months and the longest is 190 months. The mean one is 24 months. Table 5 shows the relationship of PCNA expression with prognosis, from which we can see that the stronger the PCNA expression, the worse the prognosis. And statistics confirmed the significant relationship (P < 0.05).

Table 1. Relationship of PCNA expression with
differentiation

	PCNA Intensity					
	+	++	+++	++++	Total	
Differentiation+	15	16	12	1	44	
Differentiation -	6	6	3	4	19	
Total	21	22	15	5	63	

P>0.05

Table 2.	Relationship	of PCNA	expression	with size
----------	--------------	---------	------------	-----------

	PCNA Intensity					
	+	++	+++	****	Total	
≤ 4 cm	11	10	5	3	29	
> 4 cm	10	12	10	2	34	
Total	21	22	15	5	63	
P>0.05						

 Table 3. Relationship of PCNA expression with histological

 classification

	PCNA Intensity					
	+	++	+++	++++	Total	
Classic	13	18	12	3	46	
Desmoplastic	3	1	2	1	7	
Classic with partial	5	3	1	1	10	
Desmoplastic						
Total	21	22	15	5	63	
P> 0.05						

Table 4. Relationship of PCNA expression with mitotic index

	PCNA Intensity				
	+	++	+++	++++	Total
Mitotic index+	3	10	5	3	31
Mitotic index++	8	12	10	2	32
Total	21	22	15	5	63

P>0.05

Table 5. Relationship of PCNA expression with prognosis

	PCNA Intensity					
	+	++	+++	++++	Total	
<12 Months	8	10	12	4	34	
≥12 Months	13	12	3	1	29	
Total	21	22	15	5	63	

P< 0.05

DISCUSSION

PCNA is a 36kD acidic nucleoprotein only synthesized and expressed in the proliferating cells. Its synthesis and expression are closely related with cell cycle of proliferation. It begins to increase at G1 stage, and reach a peak at S stage so that it could effectively reflect the proliferative activity of cells.^{1.8,9} The amino acid sequence, gene localization, structural characteristics and growth regulatory mechanism of PCNA have been interpreted clearly.² There're reports PCNA expression is closely related with the prognosis of tumors such as leukemia, lymphoma and astrocytoma, etc.^{1.5}

Medulloblastoma is originated from primitive neuroectoderm,¹⁰ characterized by high malignancy and poor prognosis. Most of the tumor cells is highly undifferentiated, but some could show signs of differentiation in certain degree.^{10,11} Schiffer and Katsetos^{4,7} found that relatively less positive cells existed in the regions differentiation occurred, which is in accordance with our observation. But statistics couldn't found significant relation between them. At the same time statistics also found no significant relations between PCNA expression and histological classification or size or mitotic index of the tumor (all Ps>0.05). This is probably because most of tumor cells of medulloblastoma is very primitive and differentiation is only local or in small region, which could manifest differentiation not the of medulloblastoma as a whole.

Our study also showed that PCNA expression was related with the prognosis of medulloblastoma. In the 29 cases with longer survival period, only 4 (13.8%) is strongly positive and the 5 cases whose survival period is >100 months, 4 is + and only 1 is ++, which indicates that PCNA expression is closely related with the prognosis, i.e. the better the prognosis of medulloblastoma, the weaker the PCNA expression. Statistics also confirmed the significant relationship of PCNA expression with the prognosis. This demonstrates PCNA could be an independent parameter for the prognosis of medulloblastoma.

REFERENCES

- Takahara Oue, Masahiro Fukuzawa, Shinkichi Kamata, et al. Immunohistochemical analysis of proliferating cell nuclear antigen expression in human neuroblastoma. J Pediatr Surg 1995; 30: 528.
- 黄志勇、肖观清,孟凡青,等。前列腺癌 PCNA 检测及其意义的临床探讨。临床与实验病理学杂志。1991;11:301.
- Allegranza A, Girliando S, Arrigoni GL, et al. Proliferating cell nuclear antigen expression in central nervous neoplasms. Virchows Arch A Pathol Anat Histopathol 1991; 419: 417.
- 4. Schiffer D, Cavalla P, Chio A, et al. Tumor cell proliferation and apoptosis in medulloblastoma. Acta

Neuropathol Berl 1994; 87: 362.

- 卞修武,史景泉,柳凤轩,等。星形细胞肿瘤 p53 蛋白和 PCNA 免疫组化及其临床病理意义。临床 与实验病理学杂志 1996; 12:19.
- Kleihues P, Burger PC, Scheithauer BW. Histological typing of tumors of central nervous system. 2nd Ed. Springer verlog, Berlin, 1993.
- Katsetos-CD, Krishna L, Frankfurter A, et al. A cytomorphological scheme of differentiating neuronal phenotypes in cerebellar medulloblastoma based on immunolocalization of classIII beta-tubulin isotype (betaIII) and proliferating cell nuclear antigen (PCNA)/ cyclin. Clin Neuropathol 1995; 14:72.
- Yang WI, James TE, Leticia QM, et al. Cell kinetic study of thymic epithelial tumors using PCNA (PC10) and Ki-67 (MIB) antibodies. Human Pathol 1996; 27: 70.
- 李辉, 姚松朝, Stuart, 等. Barrett 食管腺癌及其 癌前病变中 AgNOR 和 PCNA 的表达及临床意 义.中华肿瘤杂志 1995; 17:286.
- Kar-Ming Fung, John Q Trojanowski. Animal models of medulloblastoma and related primitive neuroectodermal tumors: A review. J Neuropathol Exp Neurol 1995; 54:285.
- 11. 黄文清。神经肿瘤病理学。上海:上海科学技术 出版社, 1982; 109.