



# Variation of the ileocolic artery and superior mesenteric artery in a patient with right-sided colon cancer with Lynch syndrome: a case report

Kunli Du<sup>1^</sup>, Jiahui Ren<sup>2</sup>, Gaozan Zheng<sup>1</sup>, Shisen Li<sup>1</sup>, Ling Chen<sup>3</sup>, Wei Hou<sup>4</sup>, Weiming Duan<sup>5</sup>, Depei Huang<sup>5</sup>, Hushan Zhang<sup>5</sup>, Fan Feng<sup>1</sup>, Jianyong Zheng<sup>1</sup>

<sup>1</sup>Department of Gastrointestinal Surgery, The First Affiliated Hospital of Air Force Medical University, Xi'an, China; <sup>2</sup>Department of Anus and Intestine Surgery, Xi'an Mayinglong Anorectal Hospital, Xi'an, China; <sup>3</sup>Department of Pathology, The First Affiliated Hospital of Air Force Medical University, Xi'an, China; <sup>4</sup>Department of Radiology, The First Affiliated Hospital of Air Force Medical University, Xi'an, China; <sup>5</sup>3D Medicines Inc., Shanghai, China

*Correspondence to:* Jianyong Zheng. Department of Gastrointestinal Surgery, The First Affiliated Hospital of Air Force Medical University, Xi'an, China. Email: zhjy68@163.com.

**Background:** Complete mesangectomy and central vascular detachment are the core elements of laparoscopic right hemicolectomy. Failure to identify vascular variations in patients undergoing laparoscopic right hemicolectomy can result in unwanted bleeding, a prolonged surgical time, transfer to open surgery, and an elevated risk of postoperative complications. In this case report, we describe a new vascular variation that has not yet been reported in the literature. Parallely vascular variation and the management of vessels in key areas are essential for successful surgery.

**Case Description:** The patient was a 32-year-old female who was referred to the department of gastrointestinal surgery of our hospital due to intermittent abdominal pain accompanied by changes in stool habits for 3 months. She had not experienced other symptoms. Physical examination revealed mild tenderness in the right lower abdomen. Subsequently, she underwent laparoscopic radical right hemicolectomy for ascending colon cancer under general anesthesia in our hospital. Preoperative abdominal contrast-enhanced computed tomography (CT) and intraoperative photos confirmed that there were two ileocolic arteries derived from the superior mesenteric artery (SMA). On the other side, the SMA and superior mesenteric vein (SMV) were found to be accompanied like “X”-shaped variant. The final surgical pathological diagnosis was pT3N1aM0 adenocarcinoma of the ascending colon. Given the patient's family history of colon and uterine cancer combined with the results of immunohistochemical staining and next-generation sequencing, we concluded that she had Lynch syndrome (LS).

**Conclusions:** This report describes the first case of simultaneous variation of the ileocolic artery (ICA) and SMA in a female patient with colon cancer. This type of vascular variation should be fully recognized by surgeons in order to avoid unnecessary intraoperative bleeding.

**Keywords:** Right-sided colon cancer; ileocolic artery (ICA); superior mesenteric artery (SMA); vascular variation; case report

Submitted May 07, 2022. Accepted for publication Aug 30, 2022.

doi: 10.21037/atm-22-3012

**View this article at:** <https://dx.doi.org/10.21037/atm-22-3012>

<sup>^</sup> ORCID: 0000-0002-4733-6017.

## Introduction

Colon cancer is one of the most frequently occurring malignancies and has high morbidity. In 2020, there were approximately 1.1 million new diagnoses of colon cancer and 576,858 deaths due to the disease in the world (1). The promotion and application of total mesorectal excision (TME) has enormous benefit for patients with rectal cancer. In 2009, Hohenberger proposed the concept of complete mesorectal excision (CME) and central vessel ligation, which emphasizes the importance of vascular root ligation and complete lymph node dissection (2). For patients undergoing right-sided laparoscopic hemicolectomy, there is no standard operation and variation of superior mesenteric vessel branches can bring many difficulties for the surgeon. Variation of the primary superior mesenteric artery (SMA) is extremely rare, and simultaneous variation of the SMA and the ileocolic artery (ICA) has never been reported in the literature. Surgeons should correctly identify this vascular variation during operation to prevent unwilling bleeding and other complications caused by lacking of understanding of this variation. Herein, we report a case of simultaneous variation of the ICA and SMA in a patient who underwent laparoscopic radical right hemicolectomy for ascending colon cancer. We present the following case in accordance with the CARE reporting checklist (3) (available at <https://atm.amegroups.com/article/view/10.21037/atm-22-3012/rc>).

## Case presentation

A 32-year-old female patient was admitted to The First Affiliated Hospital of Air Force Medical University on August 27, 2021, after experiencing intermittent abdominal pain accompanied by changes in stool habits for 3 months. The patient reported no abdominal distention, nausea, vomiting, constipation, or diarrhea. In terms of family medical history, the patient's mother had undergone surgery for colon cancer in July 2015 and May 2021, and for cervical cancer in December 2020, and was living without disease recurrence at the time of the patient's visit to our hospital. All procedures performed in this study were in accordance with the ethical standards of the institutional and/or national research committee(s) and with the Declaration of Helsinki (as revised in 2013). Oral informed consent was obtained from the patient. On the patient's maternal side, there was a history of rectal cancer (the patient's grandmother, an uncle, and an aunt), uterine cancer (a 29-year-old female cousin),

rectal cancer with uterine cancer (two aunts), and colon polyposis (a 29-year-old male cousin) (*Figure 1A*). A physical examination showed mild tenderness only in the right lower abdomen. No significant abnormalities were found in serum tumor markers. A colonoscopy revealed a cauliflower-like mass at the beginning of the ascending colon (*Figure 1B*). Biopsy suggested moderately differentiated adenocarcinoma (*Figure 1C*). Abdominal contrast-enhanced computed tomography (CT) showed ascending colon cancer with intussusception (*Figure 1D*). The preoperative diagnosis was cT3N0M0 colon cancer, according to the TNM classification.

On August 27, 2021, the patient underwent laparoscopic radical right hemicolectomy under general anesthesia. During the operation, we found that there were two ICAs derived from the SMA, with the ileocolic vein (ICV) crossing anterior to the SMA (*Figure 2A*). The right colic vein was also absent (*Figure 2B*). The gastrocolic trunk of Henle was draining into the superior mesenteric vein (SMV), which was joined by the right gastroepiploic and colic veins, the anterior superior pancreaticoduodenal vein, and the superior right colic vein (*Figure 2C*). Furthermore, the SMA and SMV were found to be accompanied like "X"-shaped variant (*Figure 2D*). As we saw in the surgery, abdominal contrast-enhanced CT revealed two ICAs deriving from the SMA (*Figure 3A*). The right colic artery (RCA) originated from the front of the SMA (*Figure 3B*). The proximal end of the SMA was located on the left side of the SMV, but the distal end of the SMA was always located on the right side of the SMV (*Figure 3A,3C*). We summarized the schematic diagram of vascular variation of this patient (*Figure 3D*). The patient was discharged on the fourth day after surgery. Surgical pathology results suggested that the ascending colon mass was a moderately differentiated adenocarcinoma with locally advanced mucinous adenocarcinoma. The pathological staging was pT3N1aM0 according to the American Joint Committee on Cancer (AJCC) Cancer Staging Manual, Eighth Edition [2017] (*Figure 4*). Immunohistochemical results showed positive expression of MSH2 and MSH6 (*Figure 5A,5B*), but negative expression of MLH1 and PMS2 in the patient's tumor sample (*Figure 5C,5D*). Given the patient's family history of cancer, we highly suspected Lynch syndrome (LS). Next-generation sequencing (NGS), performed by 3D Medicines Inc. (Shanghai, China), was used to analyze tumor and blood samples from the patient. As shown in *Figure 6*, the results revealed MLH1 c.885-1\_893del, which



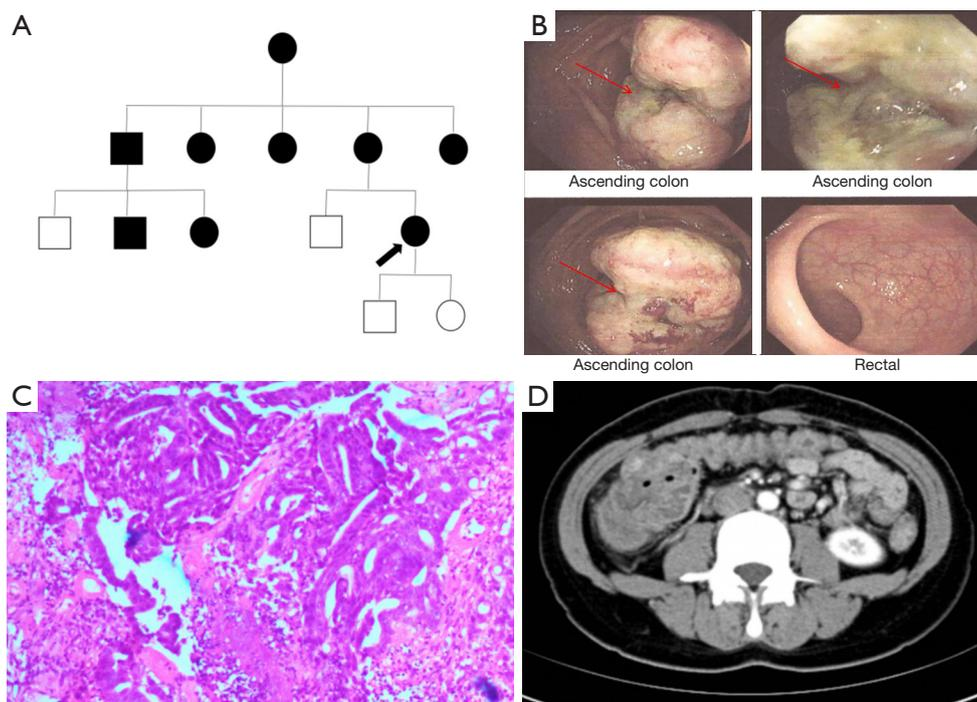

**Figure 1** The pedigree diagram and ascending colon cancer of the patient (marked with a black arrow). (A) The pedigree chart shows how multiple members of the patient's family across multiple generations have been affected by cancer. (B) The cauliflower-like mass (marked with red arrows) at the beginning of ascending colon. (C) A microscopic picture showing the haphazard arrangement of the tumor cells and the glandular cells (H&E staining,  $\times 100$ ). (D) An abdominal CT scan showing the ascending colon cancer with intussusception. H&E, hematoxylin and eosin; CT, computed tomography.



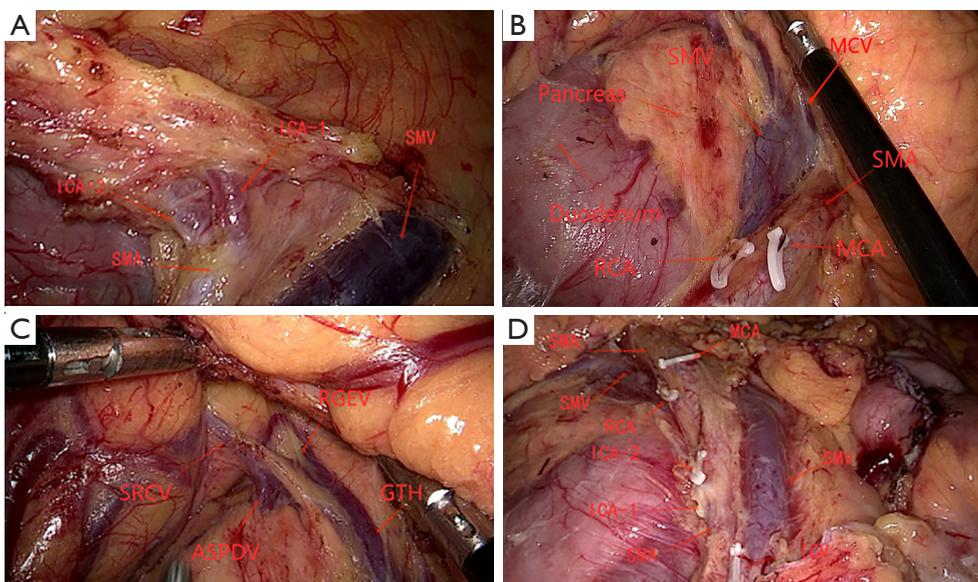

**Figure 2** Intraoperative image of the patient during laparoscopic radical resection showing vascular variation. (A) Variation of the ICA; (B) absence of the RCV; (C) the consist of GTH; (D) variation of the SMA. ICA, ileocolic artery; RCV, right colic vein; GTH, gastrocolic trunk of Henle; SMA, superior mesenteric artery; RCA, right colic artery; SMV, superior mesenteric vein; MCA, middle colic artery; MCV, middle colic vein; ASPDV, anterior superior pancreaticoduodenal vein; SRCV, superior right colic vein; RGEV, right gastroepiploic and colic veins.



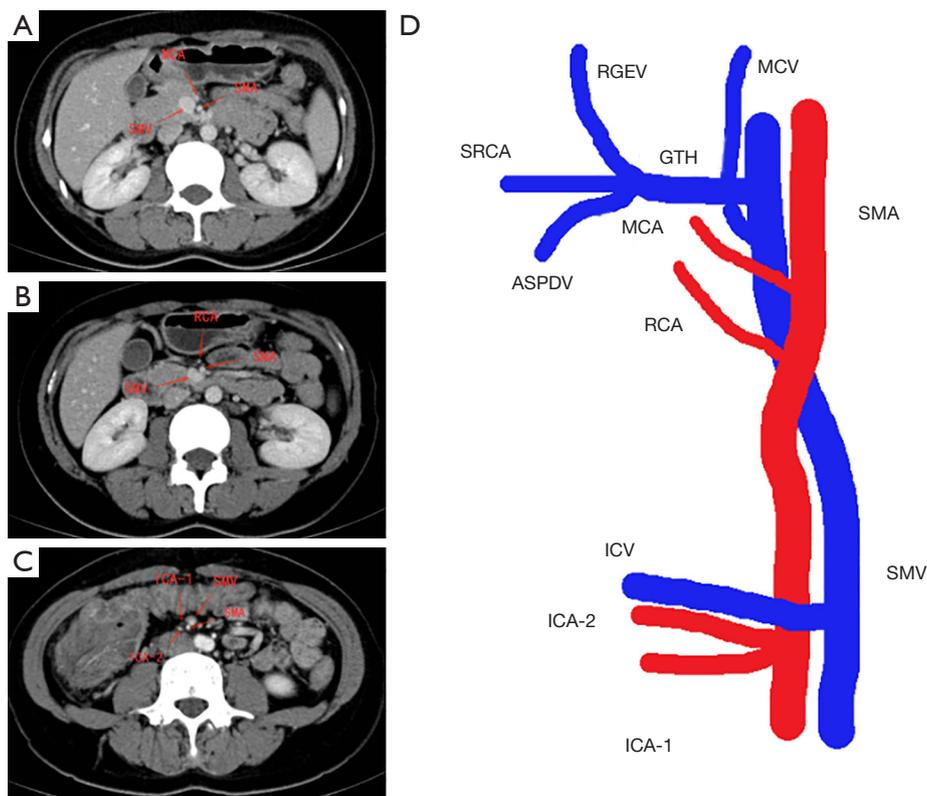

**Figure 3** CT scan of the vessels in the right-sided colon and the vascular diagram. Variation of the: (A) MCA; (B) RCA; and (C) ICA. (D) Schematic diagram of blood vessels in the right colon. ICA-1, ileocolic artery-1; ICA-2, ileocolic artery-2; ICV, ileocolic vein; RCA, right colic artery; MCA, middle colic artery; MCV, middle colic vein; SMA, superior mesenteric artery; SMV, superior mesenteric vein; RGEV, right gastroepiploic and colic veins; ASPDV, anterior superior pancreaticoduodenal vein, SRCV, superior right colic vein; GTH, gastrocolic trunk of Henle.



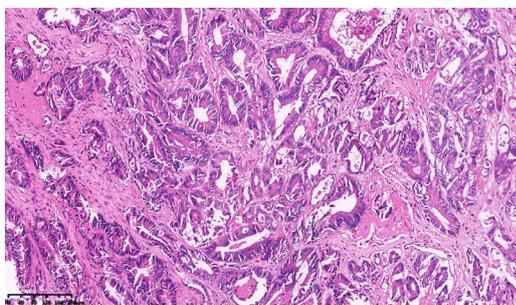

**Figure 4** Microscopic picture showing the arrangement of tumor cells in an irregular glandular tube of postoperative tissue sample (H&E staining,  $\times 100$ ). H&E, hematoxylin and eosin.

may represent a change in the conformation of the acceptor splicing site, which may have impeded mRNA formation, eventually leading to deficient mismatch repair. Seven weeks after surgery, the patient was administered a regimen

of adjuvant chemotherapy with CapeOX (day 1, oxaliplatin  $130 \text{ mg/m}^2$ , day 1 to 14 capecitabine  $1,000 \text{ mg/m}^2$ , po, twice a day, every 3 weeks) for four cycles. Four months after the end of chemotherapy, CT reexamination showed no tumor recurrence (Figure 7).

## Discussion

Laparoscopic CME for colon cancer has gradually become the standard surgical approach. Complete mesorectal excision has been shown to reduce the risk of local recurrence and improve long-term patient survival; however, the necessity of central vessel ligation introduces many difficulties for the surgeon. A previous study examined the occurrence of vascular variations in patients undergoing radical right hemicolectomy and noted that a failure to detect such variations may cause unexpected bleeding (4). Therefore, it is important to determine the



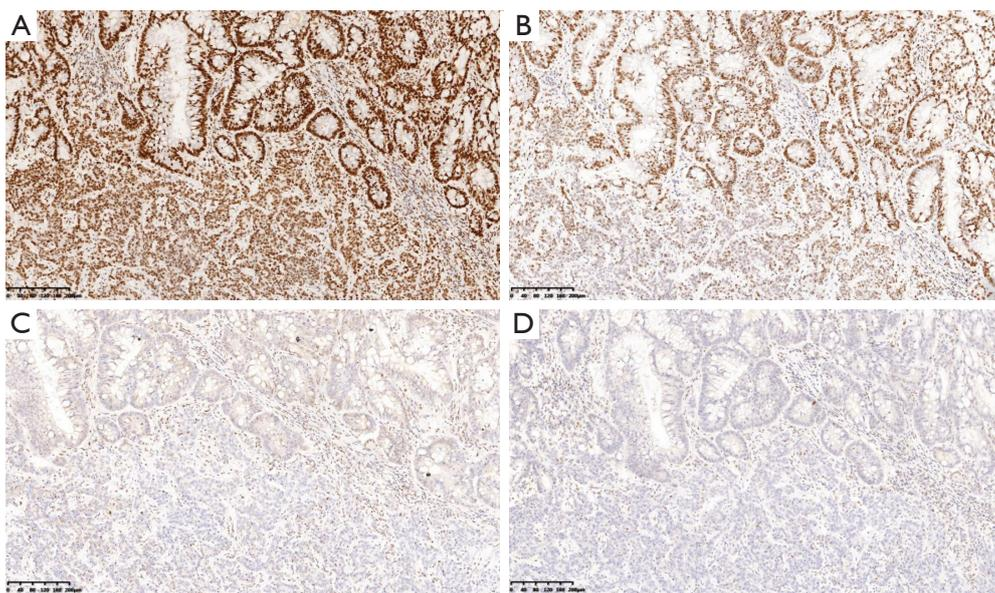

**Figure 5** Immunohistochemical pictures of the mismatch repair system proteins in colon cancer tissue. The tumor was: (A) positive for MSH2; (B) positive for MSH6; (C) negative for MLH1; and (D) negative for PMS2. (IHC,  $\times 100$ ). IHC, immunohistochemical.



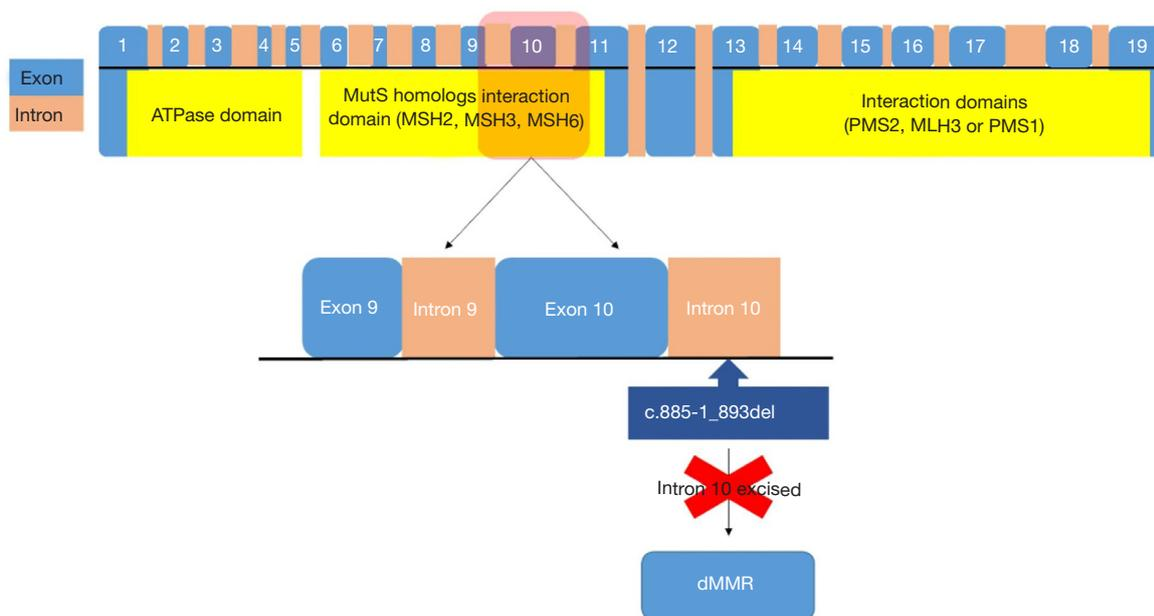

**Figure 6** Results of next-generation sequencing of tumor DNA from the postoperative specimens showing loss of the *MLH1* gene. A 9-base deletion occurred between the last base of intron 10 and the first 8 bases of exon 11 (c.885-1\_893del), which led to deficient mismatch repair. dMMR, mismatch repair-deficient.



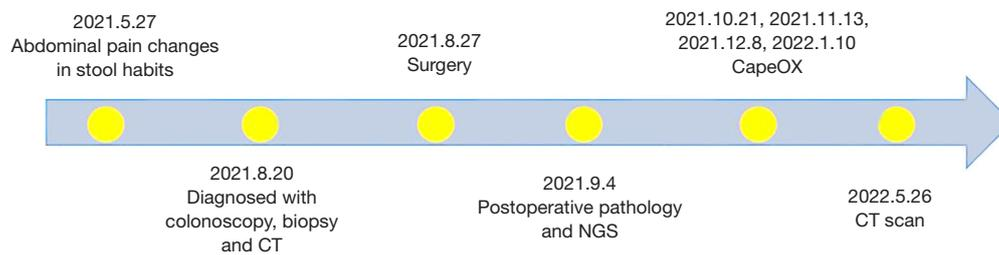

**Figure 7** Treatment summary of the patient from symptoms to last follow-up. CT, computed tomography; NGS, next-generation sequencing; CapeOX, capecitabine + oxaliplatin.

possible vascular variations of the right colon. Although vascular variations in right hemicolectomy have been described by some previous studies, this study has described a patient with two variations in the vasculature of the right colon that have never before been reported in the literature: namely, the SMA and SMV were found to be accompanied like “X”-shaped variant and the ICA had two branches. We hope that sharing our discovery will expand the knowledge of such variations and will aid surgeons conducting minimal right hemicolectomy.

The SMA is mostly located on the left side of the SMV, and few studies have reported the variations of the SMA in the right-sided colon. Wu *et al.* found that the SMA was to the right of the SMV in 3 out of 60 cases of laparoscopic right hemicolectomy (5). Ultrasound is a non-invasive technique for abdominal vascular examination that can be easily performed. In their study, Menten *et al.* used ultrasound to detect the SMV in 80 children with a normal duodenum position and found only a single case in which the SMA was to the right of the SMV (6). In our patient, the initial SMA segment was to the left of the SMV and the distal SMA was to the right of the SMV, forming an “X”-shaped variant; this variation has not been published in the literature before. Some thinner SMA may be mistaken for ICA, which, if removed, can lead to extensive ischemic necrosis of the small intestine. Some previous studies have reported that the ICA was consistently present in the right colon (7-9). However, Spasojevic *et al.* found that the ICA was absent in 2 out of 50 cases detected by multidetector CT angiography (10). Also, in Cirocchi *et al.*'s study, among 60 patients with malignant colonic cancer who underwent laparoscopic radical right colectomy and D3 lymph node dissection, there were 2 cases in which the ICA was absent, and the ICV was present in all 60 cases (11). Our paper is the first to report a case of two branches of the ICA originating from the SMA. This type of variation is

rarely encountered during surgery and should be carefully identified to avoid unnecessary hemorrhage.

LS, also called hereditary non-polyposis colorectal cancer, is the most common inherited colorectal cancer syndrome, accounting for 2% to 5% of colorectal cancers (12). Our patient was diagnosed with ascending colon cancer before the age of 50 and had multiple family members confirmed to have colorectal cancer; thus, she met the revised Amsterdam criteria for LS. The patient's postoperative immunohistochemistry results showed deletion of the *MLH1* and *PMS2* proteins. LS is mainly caused by missense, nonsense, insertion, or deletion mutations of the *MLH1* and *PMS2* genes, with *MLH1* gene mutations accounting for 42% of cases (13). Deletions of *MLH1* are mainly located in the first 10 exons (14). Complex mutations such as deletions and insertions of the *MLH1* gene have been found in patients with LS (15). In the present case, the *MLH1* deletion, as detected by next-generation sequencing, involved the last base of intron 10 to the first 8 bases of exon 11. In this case, we firstly report the colonic vascular variations in a patient with LS. To date, there is no report on the correlation between Lynch syndrome and vascular variations, which needs to be confirmed by large-scale clinical case studies.

In summary, we have described a case of novel vascular variations in a patient with ascending colon cancer who underwent laparoscopic radical right hemicolectomy: namely, the SMA and SMV were accompanied like “X”-shaped variant and there were two ICA branches. This report will contribute to the understanding of vascular variations in patients undergoing laparoscopic right hemicolectomy. Because our case involved a patient with ascending colon cancer with LS, we speculate whether the variations we have described are related to this syndrome. Further work and clinical trials need to be conducted on this matter in the future.

## Acknowledgments

We would like to thank the surgical team in the gastrointestinal department and our colleagues in the pathology and radiology center at the Department of Gastrointestinal Surgery, The First Affiliated Hospital of Air Force Medical University.

*Funding:* This study was supported by the National Natural Science Foundation of China (grant No. 8207101617).

## Footnote

*Reporting Checklist:* The authors have completed the CARE reporting checklist. Available at <https://atm.amegroups.com/article/view/10.21037/atm-22-3012/rc>

*Conflicts of Interest:* All authors have completed the ICMJE uniform disclosure form (available at <https://atm.amegroups.com/article/view/10.21037/atm-22-3012/coif>). WD, DH and HZ are from 3D Medicines Inc. The other authors have no conflicts of interest to declare.

*Ethical Statement:* The authors are accountable for all aspects of the work in ensuring that questions related to the accuracy or integrity of any part of the work are appropriately investigated and resolved. All procedures performed in this study were in accordance with the ethical standards of the institutional and/or national research committee(s) and with the Helsinki Declaration (as revised in 2013). Oral informed consent was obtained from patient.

*Open Access Statement:* This is an Open Access article distributed in accordance with the Creative Commons Attribution-NonCommercial-NoDerivs 4.0 International License (CC BY-NC-ND 4.0), which permits the non-commercial replication and distribution of the article with the strict proviso that no changes or edits are made and the original work is properly cited (including links to both the formal publication through the relevant DOI and the license). See: <https://creativecommons.org/licenses/by-nc-nd/4.0/>.

## References

1. Sung H, Ferlay J, Siegel RL, et al. Global Cancer Statistics 2020: GLOBOCAN Estimates of Incidence and Mortality Worldwide for 36 Cancers in 185 Countries. *CA Cancer J Clin* 2021;71:209-49.
2. Hohenberger W, Weber K, Matzel K, et al. Standardized surgery for colonic cancer: complete mesocolic excision and central ligation--technical notes and outcome. *Colorectal Dis* 2009;11:354-64; discussion 364-5.
3. Riley DS, Barber MS, Kienle GS, et al. CARE guidelines for case reports: explanation and elaboration document. *J Clin Epidemiol* 2017;89:218-35.
4. Alsabilah J, Kim WR, Kim NK. Vascular Structures of the Right Colon: Incidence and Variations with Their Clinical Implications. *Scand J Surg* 2017;106:107-15.
5. Wu C, Ye K, Wu Y, et al. Variations in right colic vascular anatomy observed during laparoscopic right colectomy. *World J Surg Oncol* 2019;17:16.
6. Menten R, Reding R, Godding V, et al. Sonographic assessment of the retroperitoneal position of the third portion of the duodenum: an indicator of normal intestinal rotation. *Pediatr Radiol* 2012;42:941-5.
7. Açar Hİ, Cömert A, Aşar A, et al. Dynamic article: surgical anatomical planes for complete mesocolic excision and applied vascular anatomy of the right colon. *Dis Colon Rectum* 2014;57:1169-75.
8. Hirai K, Yoshinari D, Ogawa H, et al. Three-dimensional computed tomography for analyzing the vascular anatomy in laparoscopic surgery for right-sided colon cancer. *Surg Laparosc Endosc Percutan Tech* 2013;23:536-9.
9. Nesgaard JM, Stimec BV, Bakka AO, et al. Navigating the mesentery: a comparative pre- and per-operative visualization of the vascular anatomy. *Colorectal Dis* 2015;17:810-8.
10. Spasojevic M, Stimec BV, Fasel JF, et al. 3D relations between right colon arteries and the superior mesenteric vein: a preliminary study with multidetector computed tomography. *Surg Endosc* 2011;25:1883-6.
11. Cirocchi R, Randolph J, Davies RJ, et al. A systematic review and meta-analysis of variants of the branches of the superior mesenteric artery: the Achilles heel of right hemicolectomy with complete mesocolic excision? *Colorectal Dis* 2021;23:2834-45.
12. Chen W, Swanson BJ, Frankel WL. Molecular genetics of microsatellite-unstable colorectal cancer for pathologists. *Diagn Pathol* 2017;12:24.
13. Plazzer JP, Sijmons RH, Woods MO, et al. The InSiGHT database: utilizing 100 years of insights into Lynch syndrome. *Fam Cancer* 2013;12:175-80.
14. Wang Y, Friedl W, Lamberti C, et al. Hereditary nonpolyposis colorectal cancer: frequent occurrence of

- large genomic deletions in MSH2 and MLH1 genes. *Int J Cancer* 2003;103:636-41.
15. Smith L, Tesoriero A, Mead L, et al. Large genomic

alterations in hMSH2 and hMLH1 in early-onset colorectal cancer: identification of a large complex de novo hMLH1 alteration. *Clin Genet* 2006;70:250-2.

**Cite this article as:** Du K, Ren J, Zheng G, Li S, Chen L, Hou W, Duan W, Huang D, Zhang H, Feng F, Zheng J. Variation of the ileocolic artery and superior mesenteric artery in a patient with right-sided colon cancer with Lynch syndrome: a case report. *Ann Transl Med* 2022;10(17):939. doi: 10.21037/atm-22-3012