

Giant retroperitoneal liposarcoma with a maximum diameter of 37 cm: a case report and review of literature

Chi Xu¹, Zhiqiang Ma², Hui Zhang³, Jianchun Yu², Shuguang Chen²

¹Department of Breast Surgery, Peking Union Medical College Hospital, Chinese Academy of Medical Sciences & Peking Union Medical College, Beijing, China; ²Department of General Surgery, Peking Union Medical College Hospital, Chinese Academy of Medical Sciences & Peking Union Medical College, Beijing, China; ³Department of Pathology, Peking Union Medical College Hospital, Chinese Academy of Medical Sciences & Peking Union Medical College, Beijing, China

Correspondence to: Dr. Shuguang Chen. Peking Union Medical College Hospital, Chinese Academy of Medical Sciences & Peking Union Medical College, No. 1 Shuaifuyuan, Dongcheng District, Beijing, China. Email: pumchsgc@163.com.

Abstract: Retroperitoneal liposarcoma is a rare malignancy derived from adipocytes. They can grow to large sizes before inducing clinical symptoms. Giant retroperitoneal liposarcoma with a diameter over 30 centimeters is extremely rare. So far, only 13 cases of giant retroperitoneal liposarcoma with a diameter greater than 30 cm have been reported. There is very little experience in the treatment of these bulky tumors. Herein, we report a 65-year-old male patient diagnosed with giant retroperitoneal liposarcoma. The patient underwent successful complete surgical resection. The tumor was found to occupy almost the entire abdominal cavity, measuring 37.0 cm × 32.0 cm × 26.5 cm in size and 21.0 kg in weight. Histopathological analysis indicated a grade I, well-differentiated liposarcoma. The patient was discharged uneventfully, and no sign of recurrence was observed at 12-month follow-up. Moreover, we reviewed 13 literatures in English published on PubMed database regarding retroperitoneal liposarcoma greater than 30 cm in diameter. The analysis suggests that size alone should not be considered as a contraindication to surgical resection. Combined resection of adjacent organs is necessary if local invasion is confirmed. The role of adjuvant radio or chemotherapy remains controversial. Thorough evaluation on the extent of resection should be made to minimize post-surgery decline in quality of life.

Keywords: Retroperitoneal liposarcoma; giant size; surgery; case report

Submitted Feb 19, 2020. Accepted for publication Sep 04, 2020. doi: 10.21037/atm-20-1714

View this article at: http://dx.doi.org/10.21037/atm-20-1714

Introduction

Liposarcoma is a rare malignant tumor originated from adipose tissue. It may occur wherever fat tissue is present. Retroperitoneal liposarcoma accounts for 12% to 40% of all liposarcoma (1), with an estimated incidence rate of 0.5 per 100,000 of the population (2). It commonly occurs in age groups of fifty and sixty without clear relation to sex or race (3-5).

Retroperitoneal liposarcoma can grow to enormous size due to the large potential space in retroperitoneum. This often leads the involvement of adjacent organs and large vessels before the tumor is detected (6). Nevertheless, those tumors weighing over 20 kg are defined as "giant

liposarcoma" by some literatures (7). Given the low incidence and the complexity caused by the huge mass, few have sufficient experience in the treatment of such bulky tumors. Herein, we present a case of giant retroperitoneal liposarcoma that was $37.0~\rm cm \times 32.0~\rm cm \times 26.5~\rm cm$ in size and weighing 21 kg. Furthermore, we also reviewed 13 cases of giant retroperitoneal liposarcoma, with a diameter over 30 cm, from literatures in English on PubMed database. To the best of our knowledge, this article is the first literature review focusing on the characteristics and treatment of liposarcoma with diameter over 30 cm and propose plans of management based on existing experience. We present the following case in accordance with the CARE reporting

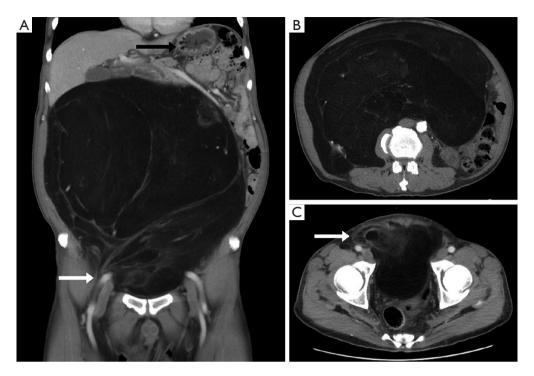

Figure 1 Coronal section (A) and cross section (B,C) of abdominal computed tomography. Black arrow: Stomach and part of intestine were pushed aside by the mass. White arrow: The mass herniated through the right inguinal canal.

checklist (available at http://dx.doi.org/10.21037/atm-20-1714).

Case presentation

A 65-year-old man reported that his abdominal girth was increasing in the past 2 years, without significant abdominal distention, constipation, nausea, vomiting or inappetence. He had a history of right inguinal hernia over 50 years without any therapeutic intervention. Physical examination upon admission showed abdominal obesity), and a diffuse tough mass with unclear margins was palpated in the abdominal area. Computed tomographic scans of abdomen and pelvis revealed a huge mass of low density occupying the majority of abdominal cavity (Figure 1A), characterized by the coexistence of areas with mixed density. The mass had led to a remarkable dislocation of intra- and retroperitoneal organs to the left side of the abdomen. The top of the mass pushed stomach and part of intestine up against the diagram (Figure 1B, black arrow), and the bottom reached the lowest level of the pelvis, herniating through the right inguinal canal into the right scrotum (Figure 1A,C, white arrow).

Successful en-block surgical resection of the giant mass

was performed (*Figure 2*). The mass was 37.0 cm × 32.0 cm × 26.5 cm in size and weighted 21.0 kg. Histopathological analysis indicated a well-differentiated liposarcoma (*Figure 3*). According to the grading system of soft tissue sarcoma established by the French National Federation of Cancer Centers (FNCLCC), the tumor was classified as grade 1. The patient was discharged from hospital on postoperative day 8 without any post-operative complications. No sign of recurrence was observed at twelve months follow-up. The patient was satisfied with the treatment and outcome. *Figure 4* shows the timeline of clinical management.

All procedures performed in studies involving human participants were in accordance with the ethical standards of our institutional ethics committee and with the Helsinki Declaration (as revised in 2013). Written informed consent was obtained from the patient.

Literature review

Among all the English literatures on PubMed database from 1980 to December 2019, only 13 cases of giant retroperitoneal liposarcoma with a diameter greater than 30 centimeter have been reported. Of the 14 patients

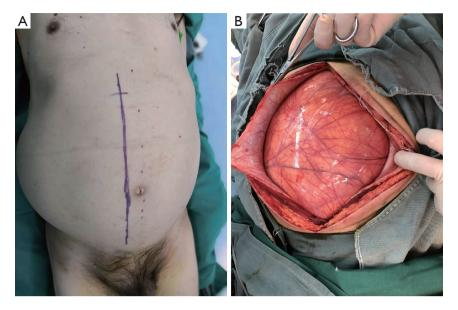

Figure 2 Picture of the patient and the tumor. (A) Appearance of the patient's abdomen in supine position. (B) During surgery, a midline incision was performed, and a giant well-encapsulated tumor was found.

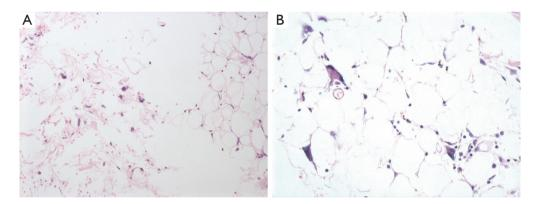

Figure 3 Histopathological examination of the excised tumor, hematoxylin and eosin staining, demonstrating a typical well-differentiated liposarcoma. (A) Original magnification ×40. (B) Original magnification ×100.

(including our case), 9 were male (64.3%) and 5 were female (35.7%). Median age was 57 years old [41–75]. All patients have noted abdominal distension or increasing in abdominal girth, with various complaints. Computed tomography was the main imaging examination used to make the diagnosis. Furthermore, 4 patients (28.6%) received fine needle aspiration cytology before surgical operations to make official diagnosis. All the patients underwent surgeries, among whom 8 out of 14 (57.1%) were combined excisions, including 7 nephrectomies (50%), 2 enterotomies (14.3%), 1 hystero-ovariectomy (7.1%) and 1 diaphragmatic resection (7.1%). Histopathological

examinations of subtypes showed 6 well differentiated (42.9%), 5 poorly differentiated (35.7%), 2 myxoid (14.3%) and 1 mixed (7.1%). Twelve patients (85.7%) had uneventful postoperative courses, whereas 2 patients (14.3%) developed postoperative complications, including 1 ileus (7.1%) and 1 chyloabdomen (7.1%). Both recovered without further surgery. Only 1 patient received radiotherapy after surgery, but the follow-up data was not mentioned in the article. The follow-up period ranged from 3 to 63 months, during which 3 patients had tumor recurrence at 3, 16, 63 months. The histopathological subtypes of these three cases were myxoid, well differentiated, mixed, respectively (*Table 1*).

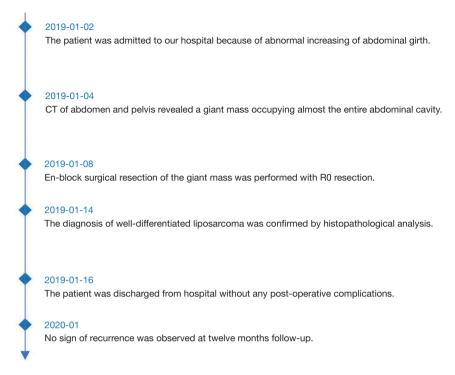

Figure 4 Timeline of clinical management and outcome of our case.

Discussion

Retroperitoneal liposarcoma is a rare mesenchymal tumor representing 0.07% to 0.2% of all neoplasia (21). They occur at all ages, with a peak incidence in midfifties (22,23). The gender distribution is approximately equal (24). As potentially the largest tumors found in the human body (25), retroperitoneal liposarcoma can grow to extremely large size before inducing clinical symptoms because the potential space of the retroperitoneum is loose and expandable without any bony boundaries. The largest series of prospective study in retroperitoneal liposarcoma by Lewis et al., reported that at the time of diagnosis, 94% of these tumors exceeded 5 cm in diameter, and 60% reached 10 cm (26). However, retroperitoneal liposarcoma with a diameter greater than 30 cm is still exceptionally rare. The majorities of these tumors are accidentally found due to abdominal distention, dyspepsia, dyspnea, or even on a regular abdominal examination. As a result of low incidence and special anatomical location, few surgeons are experienced in the management of such giant tumors. The number of randomized trials is also limited.

Preoperative diagnosis is of great importance in the optimal treatment of retroperitoneal liposarcoma. Computed tomography (CT) is the most common used imaging tool for the diagnosis and preoperative evaluation of retroperitoneal liposarcoma. CT of the chest is required before surgery to rule out any metastasis to the lung. Furthermore, CT also plays an important role in preoperative staging. Low grade liposarcomas tend to present with mostly fat and very little soft tissue signals on CT, whereas high grade liposarcoma appear with dense and heterogenous signals after enhancement with contrast injection. Magnetic resonance imaging and ultrasound are useful options when more precise anatomical information is needed in liver or muscular regions (27). Up to now, there is no clear evidence in literatures supporting the need for histological biopsy of a suspected retroperitoneal liposarcoma before treatment, as most tumors located in the retroperitoneum are much more likely to be liposarcoma requiring surgical interventions (28). Aspiration cytology is recommended for patients with distant metastases or unresectable neoplasms in order to inform plans for preoperative radiotherapy or chemotherapy.

Histopathology, which reflects the characteristics of the tumor and the extent in differentiation, remains one of the most important prognostic factors. Over the past

Table 1 Clinical characteristics, managements, follow up and outcomes of 14 patients with giant retroperitoneal liposarcoma greater than 30 cm in diameter

				Ī		1	- L						
No.	Author/ · year	Age/ sex	Clinical presentation	Pre-op imaging	Tumor size (cm)	Pre-op histology	Range of operation	Post-op complications	Histopathological type	Resections (R)	Adjuvant therapy	Follow-up (month)	Evolution
-	Yol 1998 (8)	63/M	Abdominal distension, constipation, and moderate dyspnea	US, CT	35 in diameter	Yes (FNAC)	Wide excision along with left hemicolectomy	o Z	Myxoid	RO	Yes (radiotherapy)	N/A	Z/A
N	McCallum 2006 (9)	47/F	Increasing abdominal girth, anemia	Ç	50×48×45	o Z	Local excision along with hysterectomy, bilateral salpingo- oophorectomy, and paraaortic lymph node sampling	leus	Poorly differentiated	<u>E</u>	9	35	No recurrence
ო	Clar 2009 (10)	W/99	Increasing abdominal girth, dyspepsia, asthenia and dyspnoea	CT, MRI	CT, MRI 47×25×42	Yes (FNAC)	Wide excision with left nephrectomy	Chyloabdomen	Chyloabdomen Well differentiated	RO	<u>0</u>	36	No recurrence
4	Hashimoto 41/M 2010 (11)	M/14	Abdominal swelling, leg edema, weight gain and cough	CT	45×40×30	Yes (FNAC)	Wide excision with right nephrectomy	o Z	Poorly differentiated	RO	O _Z	12	No recurrence
ω	Bansal 2012 (12)	52/M	Abdominal distension, early satiety, weight loss and dyspnoea	CT	40×35×35	o Z	Wide excision with 50cm of ileum, right middle ureter, and right kidney autotransplantation	o 2	Mixed	80	9	63	Local recurrence at 40 mo post- op, received excision and adjuvant chemo- radiotherapy
9	De Nardi 2012 (13)	40/M	Abdominal distension	CT	50×49×35	o Z	Wide excision	0 N	Well differentiated	RO	o N	12	No recurrence
_	Sharma 2013 (14)	60/F	Increasing in weight and abdominal girth	CI	47×40×25	Yes (FNAC)	Wide excision	o Z	Well differentiated, infiltration of inflammatory cells	RO	OZ.	9	No recurrence
∞	Zhang 2015 (15)	48/F	Abdominal pain in the left side, abdominal distention	CT, MRI	30×20×15	o Z	Wide excision along with partial resection of the left kidney	o Z	Myxoid	RO	O _Z	ю	Recurrence in the remainder of left kidney
o	Caizzone 2015 (16)	64/F	Abdominal distension	CJ	42×37×18	ON N	Wide excision with right nephrectomy	No	Pleomorphic liposarcoma with myxoid areas	В0	No	24	No recurrence

able 1 (continued)

	,												
No.	Author/ year	Age/ sex	Age/ Clinical sex presentation	Pre-op Tumc imaging (cm)	or size	Pre-op histology	Range of operation	Post-op complications	Histopathological Resections Adjuvant type (R) therapy	Resections / t	Adjuvant therapy	Follow-up (month)	Evolution
10	10 Hazen 2017 (17)	64/M	64/M Abdominal distension	CT	40 in diameter	o N	Wide excision with left nephrectomy and left colectomy	No	Poorly differentiated	RO	o N	N/A	N/A
Ξ	11 Oh 2016 (18)	71/F	71/F Abdominal distension	US, CT	US, CT 45×30×11	o Z	Wide excision	o N	Well differentiated	RO	<u>8</u>	16	Recurrence at 16 mo follow-up
12		45/M	Zeng 2017 45/M Increasing in (19) abdominal girth	CT	65×45×30	o Z	Wide excision	o N	Well differentiated	RO	O N	8	No recurrence
5	Herzberg 75/M Growing 2019 (20) abdomins circumfer rapid wei loss, redt appetite	75/M	Growing abdominal circumference, rapid weight loss, reduced appetite	c	35×29×20.5 No		Wide excision with left nephrectomy and partial diaphragmatic resection	0 Z	Poorly differentiated	В0	O _Z	<i>т</i>	No recurrence
4	Our case, 2020	65/M	14 Our case, 65/M Increasing in 2020 abdominal girth	C	37×32×26.5	o Z	Wide excision	o _N	Well differentiated	RO	ON.	12	No recurrence

decades, great progress has been made in understanding histopathological classification of liposarcoma. According to the 2013 World Health Organization (WHO) classification of soft tissue and bone tumors, liposarcoma can be classified into four major subtypes by distinctive morphologies: well-differentiated, dedifferentiated, myxoid, and pleomorphic (29). The subtype "mixed" in the 2002 WHO classification has been deleted from the latest 2013 classification, since the histological properties were similar to those of the dedifferentiated subgroup. The five-year survival rate of well-differentiated liposarcoma in the retroperitoneum is approximately 90%, whereas dedifferentiated, myxoid and pleomorphic variant is 75%, 60%, 30% to 50%, respectively (30). Well-differentiated liposarcoma accounts for about 45% of all subtypes. It always acts as a locally aggressive neoplasm with minimal potential of distant metastasis. However, the incidence of metastasis in dedifferentiated liposarcoma increases to 15%, with overall risk of death six times as many as compared to well-differentiated subtype (30,31). Tumors of higher grade are associated with higher risks of local recurrence and distant metastasis, leading to increased mortality (32).

Surgery remains the mainstay of treatment for nonmetastatic retroperitoneal liposarcoma. The definitive operative procedure requires complete surgical resection of the tumor with negative margins and removal of adjacent structures such as kidney, intestine if local invasion is confirmed. The largest single-center prospective study conducted by Lewis et al. suggested that the median survival for patients who underwent complete resection with grossly negative margins was 103 months, comparing to 18 months in those with incomplete resection (26). Besides, it has been demonstrated that patients who undergo complete or even compartmental resection (R0 or R1) of retroperitoneal liposarcoma have a five-year overall survival of 54% to 70%, significantly higher than 16.7% in those without complete resection (22,25,33). Since the space of the retroperitoneum is large and expandable, tumors are often very large when found with local invasion to adjacent fat tissues or organs, rendering resections with negative margins very challenging. It is necessary to carefully evaluate the extent of resection and subsequent impact in quality of life before initiating an extensive surgery.

While the best choice of treatment is complete surgical resection, some tumors are unresectable at diagnosis due to distant metastasis or invasion of vital structures. Adjuvant therapy followed by diagnostic biopsy could be an option to downstage the tumors before surgical intervention.

Patients with positive surgical margins or high grade liposarcoma also need the consolidation from adjuvant therapy. Studies have shown that radiotherapy reduces the risk of local recurrence and improves the recurrence-free interval (31,34). However, data supporting positive impact of radiotherapy on overall survival is limited (35,36). At present, the role of chemotherapy in the management of retroperitoneal liposarcoma remains controversial as no studies has demonstrated a clear improvement in survival outcome (37).

Similar to other types of soft tissue sarcoma, the prognosis of retroperitoneal liposarcoma depends on age, anatomical location, size, histological subtype, and distant metastasis of the tumor. According to the present literatures, large tumor size alone is not a contraindication to surgical resection. Although surgical operation frequently involves wide excision along with adjacent organs, such as kidney and colon, complete resection with negative margins can be achieved in most cases with minor post-operative complications and satisfactory recurrence-free interval.

In conclusion, retroperitoneal liposarcoma is an uncommon aggressive neoplasm with atypical clinical manifestations. CT can be reliably used as a diagnostic tool. Complete resection is the gold standard for treatment of this disease. Tumors with a diameter greater than 30 cm alone should not be considered as a contraindication to surgical resection. Wide excision along with adjacent organs in order to obtain negative surgical margins is justified in the case of local invasion. The role of adjuvant radio or chemo therapy remains controversial to date. Our study corroborates the conclusions above. The resection of the giant tumor was successful with no post-operative complications. However, since our follow-up period is only twelve months, the long-term outcome still needs further evaluation.

Acknowledgments

Funding: None.

Footnote

Reporting Checklist: The authors have completed the CARE reporting checklist. Available at http://dx.doi.org/10.21037/atm-20-1714

Conflicts of Interest: All authors have completed the ICMJE uniform disclosure form (available at http://dx.doi.

org/10.21037/atm-20-1714). The authors have no conflicts of interest to declare.

Ethical Statement: The authors are accountable for all aspects of the work in ensuring that questions related to the accuracy or integrity of any part of the work are appropriately investigated and resolved. All procedures performed in studies involving human participants were in accordance with the ethical standards of our institutional ethics committee and with the Helsinki Declaration (as revised in 2013). Written informed consent was obtained from the patient.

Open Access Statement: This is an Open Access article distributed in accordance with the Creative Commons Attribution-NonCommercial-NoDerivs 4.0 International License (CC BY-NC-ND 4.0), which permits the noncommercial replication and distribution of the article with the strict proviso that no changes or edits are made and the original work is properly cited (including links to both the formal publication through the relevant DOI and the license). See: https://creativecommons.org/licenses/by-nc-nd/4.0/.

References

- 1. Vijay A, Ram L. Retroperitoneal liposarcoma: a comprehensive review. Am J Clin Oncol 2015;38:213-9.
- Mansfield SA, Pollock RE, Grignol VP. Surgery for Abdominal Well-Differentiated Liposarcoma. Curr Treat Options Oncol 2018;19:1.
- Chouairy CJ, Abdul-Karim FW, MacLennan GT. Retroperitoneal liposarcoma. J Urol 2007;177:1145.
- 4. Raut CP, Miceli R, Strauss DC, et al. External validation of a multi-institutional retroperitoneal sarcoma nomogram. Cancer 2016;122:1417-24.
- 5. Smith CA, Martinez SR, Tseng WH, et al. Predicting survival for well-differentiated liposarcoma: the importance of tumor location. J Surg Res 2012;175:12-7.
- Pisapia A, Crolla E, Saglioccolo RA, et al. Preoperative diagnosis and surgical treatment for giant retroperitoneal liposarcoma: A case report. Int J Surg Case Rep 2019;57:179-82.
- Makni A, Triki A, Fetirich F, et al. Giant retroperitoneal liposarcoma: Report of 5 cases. Ann Ital Chir 2012;83:161-6.
- 8. Yol S, Tavli S, Tavli L, et al. Retroperitoneal and scrotal giant liposarcoma: report of a case. Surg Today 1998;28:339-42.

- McCallum OJ, Burke JJ, Childs AJ, et al. Retroperitoneal liposarcoma weighing over one hundred pounds with review of the literature. Gynecol Oncol 2006;103:1152-4.
- Clar H, Leithner A, Gruber G, et al. Interdisciplinary resection of a giant retroperitoneal liposarcoma of 25 kg. ANZ J Surg 2009;79:957.
- Hashimoto Y, Hatakeyama S, Tachiwada T, et al. Surgical treatment of a giant liposarcoma in a Japanese man. Adv Urol 2010;2010:943073.
- Bansal VK, Misra MC, Sharma A, et al. Giant retroperitoneal liposarcoma - renal salvage by autotransplantation. Indian J Surg 2013;75:159-61.
- 13. De Nardi P, Bissolati M, Cristallo M, et al. Recurrent giant liposarcoma of the spermatic cord. Urology 2012;79:113-4.
- Sharma M, Mannan R, Bhasin TS, et al. Giant inflammatory variant of well differentiated liposarcoma: a case report of a rare entity. J Clin Diagn Res 2013;7:1720-1.
- 15. Zhang WD, Liu DR, Que RS, et al. Management of retroperitoneal liposarcoma: A case report and review of the literature. Oncol Lett 2015;10:405-9.
- Caizzone A, Saladino E, Fleres F, et al. Giant retroperitoneal liposarcoma: Case report and review of the literature. Int J Surg Case Rep 2015;9:23-6.
- Hazen B, Cocieru A. Giant Retroperitoneal Sarcoma. J Gastrointest Surg 2017;21:602-3.
- Oh SD, Oh SJ, Suh BJ, et al. A Giant Retroperitoneal Liposarcoma Encasing the Entire Left Kidney and Adherent to Adjacent Structures: A Case Report. Case Rep Oncol 2016;9:368-72.
- 19. Zeng X, Liu W, Wu X, et al. Clinicopathological characteristics and experience in the treatment of giant retroperitoneal liposarcoma: A case report and review of the literature. Cancer Biol Ther 2017;18:660-5.
- 20. Herzberg J, Niehaus K, Holl-Ulrich K, et al. Giant retroperitoneal liposarcoma: A case report and literature review. J Taibah Univ Med Sci 2019;14:466-71.
- 21. Echenique-Elizondo M, Arratibel AJA. Giant retroperitoneal liposarcoma. Cir Esp 2005;77:293-5.
- Bonvalot S, Rivoire M, Castaing M, et al. Primary retroperitoneal sarcomas: a multivariate analysis of surgical factors associated with local control. J Clin Oncol 2009;27:31-7.
- 23. Dalal KMM, Kattan MW, Antonescu CR, et al. Subtype specific prognostic nomogram for patients with primary liposarcoma of the retroperitoneum, extremity, or trunk. Ann Surg 2006;244:381-91.
- 24. Thomas JM. Retroperitoneal sarcoma. Br J Surg 2007;94:1057-8.

- 25. Liles JS, Tzeng CWD, Short JJ, et al. Retroperitoneal and intra-abdominal sarcoma. Curr Probl Surg 2009;46:445-503.
- Lewis JJ, Leung D, Woodruff JM, et al. Retroperitoneal soft tissue sarcoma: analysis of 500 patients treated and followed at a single institution. Ann Surg 1998;228:355-65.
- Munk PL, Lee MJ, Janzen DL, et al. Lipoma and liposarcoma: evaluation using CT and MR imaging. AJR Am J Roentgenol 1997;169:589-94.
- 28. Das Gupta TK. Tumors and tumor-like conditions of the adipose tissue. Curr Probl Surg 1970;7:1-60.
- 29. Dei Tos AP. Liposarcomas: diagnostic pitfalls and new insights. Histopathology 2014;64:38-52.
- 30. Singer S, Antonescu CR, Riedel E, et al. Histologic subtype and margin of resection predict pattern of recurrence and survival for retroperitoneal liposarcoma. Ann Surg 2003;238:358-70.
- 31. Lahat G, Tuvin D, Wei C, et al. New perspectives for staging and prognosis in soft tissue sarcoma. Ann Surg Oncol 2008;15:2739-48.
- 32. Nijhuis PH, Sars PR, Plaat BE, et al. Clinico-pathological data and prognostic factors in completely resected AJCC stage I-III liposarcomas. Ann Surg Oncol 2000;7:535-43.
- 33. Lahat G, Anaya DA, Wang X, et al. Resectable well-differentiated versus dedifferentiated liposarcomas: two different diseases possibly requiring different treatment approaches. Ann Surg Oncol 2008;15:1585-93.
- 34. Le Péchoux C, Musat E, Baey C, et al. Should adjuvant radiotherapy be administered in addition to front-line aggressive surgery (FAS) in patients with primary retroperitoneal sarcoma? Ann Oncol 2013;24:832-7.
- Choi AH, Barnholtz-Sloan JS, Kim JA. Effect of radiation therapy on survival in surgically resected retroperitoneal sarcoma: a propensity score-adjusted SEER analysis. Ann Oncol 2012;23:2449-57.
- Tseng WH, Martinez S, Do L, et al. Lack of survival benefit following adjuvant radiation in patients with retroperitoneal sarcoma: a SEER analysis. J Surg Res 2011;168:e173-80.
- 37. Grosso F, Jones RL, Demetri GD, et al. Efficacy of trabectedin (ecteinascidin-743) in advanced pretreated myxoid liposarcomas: a retrospective study. Lancet Oncol 2007;8:595-602.

Cite this article as: Xu C, Ma Z, Zhang H, Yu J, Chen S. Giant retroperitoneal liposarcoma with a maximum diameter of 37 cm: a case report and review of literature. Ann Transl Med 2020;8(19):1248. doi: 10.21037/atm-20-1714