

Treatment outcomes of bladder neck contractures from surgical clip erosion: a matched cohort comparison

Vidit Sharma, R. Jeffrey Karnes, Boyd R. Viers

Department of Urology, Mayo Clinic, Rochester, Minnesota, USA

Correspondence to: Boyd R. Viers, MD. Department of Urology, Mayo Clinic, 200 First Street Southwest, Rochester, Minnesota 55905, USA. Email: viers.boyd@mayo.edu.

Abstract: Vesicourethral anastomotic stenosis (VUS) from surgical clip erosion after radical prostatectomy (RP) is a rare scenario with potentially significant quality of life implications. The literature is limited to case series, and the impact of clip erosion on VUS prognosis is not known. Years 2001 to 2012 of our institutional RP registry were queried for patients with symptomatic VUS without prior strictures or radiotherapy. Patients with clip-associated VUS (caVUS) were identified and compared to a 1:3 matched cohort (based on age, Gleason score, and year of surgery) of non-caVUS patients using descriptive statistics and time to event analyses. At a median follow-up of 54 months after RP, 243 men with symptomatic VUS were identified of which 21 (8.6%) were caVUS. Robotic RPs had a higher rate of caVUS (0.5%) *vs.* open RPs (0.06%), P<0.01. Patients with caVUS had longer time to diagnosis after RP compared to a matched cohort of 63 non-caVUS patients (median 9.2 *vs.* 3.7 months after RP, P<0.01). Although patients with caVUS had a higher VUS recurrence rate after endoscopic treatment compared to patients with non-caVUS, the difference was not statistically significant on log-rank comparison (3-year VUS recurrence rate 56.4% *vs.* 39.4%, P=0.23). Majority of VUS recurrences were within 18 months of initial treatment. Clip erosion is responsible for 8.6% of VUS after RP, takes longer to present than non-caVUS, and was seen more commonly after a robotic RP. VUS recurrence rates are similar for caVUS and non-caVUS.

Keywords: Clip erosion; vesicourethral stenosis; bladder neck contracture; radical prostatectomy (RP); prostate cancer

Submitted Sep 18, 2019. Accepted for publication Oct 30, 2019. doi: 10.21037/tau.2019.11.01 View this article at: http://dx.doi.org/10.21037/tau.2019.11.01

Background

Radical prostatectomy (RP) continues to be the most commonly performed robotic surgery in men in the United States, with in-hospital complication rates declining below 10% (1). However, vesicourethral anastomotic stenosis (VUS)—or the colloquially termed bladder neck contracture—is a likely under-characterized insidious complication that can take months to years to develop but have major quality of life implications for patients. Series in the literature are largely limited to cases series of less than 50 patients with descriptive outcomes (2-6), which has resulted in a lack of standardized treatment protocols (3).

Surgical clip migration into the vesicourethral anastomosis

and subsequently causing stenosis is a rare event. It is currently unknown if clip migration associated VUS has a better or worse prognosis than non-clip associated VUS, as the literature is largely limited to isolated case series ranging from one case to two cases (7-11). Our institution has previously presented a cohort of 5 cases of clip-associated VUS (caVUS), and 2 patients had recurrent VUS at a median follow-up of just 18 months (12). However, given the small series it is difficult to ascertain whether caVUS has a worse prognosis than non-caVUS.

Here, present the largest series of caVUS and perform a matched comparison to non-caVUS using a 12-year single institution multi-surgeon RP series. We hope that further studying this cohort in a comparative fashion can shed

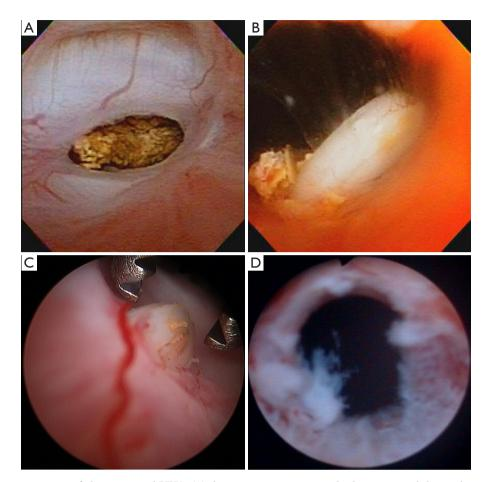

Figure 1 Representative images of clip-associated VUS. (A) demonstrates a vesicourethral stenosis with luminal stone that is discovered to be from clip erosion (B) once the stone is fragmented; (C) depicts a more subtle eroded clip at a vesical urethral anastomosis and (D) subsequent persistent vesicourethral anastomotic stenosis after clip extraction. VUS, vesicourethral anastomotic stenosis.

further light on the prognosis of this rare condition, identify preventable factors, and assist with patient counseling.

Methods

Study cobort

Following institutional review board approval, years 2001–2012 of a prospectively maintained single institution RP registry were searched for patients with symptomatic VUS, defined as cystoscopic evidence of luminal narrowing at the vesicourethral anastomosis proximal to the membranous urethra that likely explained concurrent symptoms. Transient post-operative urinary retention after catheter removal was not coded as VUS. *Figure 1* displays representative cystoscopic images of caVUS.

In addition to the RP registry query, an electronic

medical record text search of RP patients was performed using the following terms to further identify VUS cases: "vesicourethral stenosis", "vesicourethral anastomotic stenosis", "posterior urethral stricture", and "bladder neck contracture". All patients identified via the registry query and the text search were chart reviewed to confirm symptomatic VUS diagnosis.

Exclusion criteria were: prior urethral stricture, prior transurethral resection of prostate, prior pelvic radiation, metastatic disease at the time of RP, and lack of research consent. Patients with neobladder neck urethral anastomotic strictures were also excluded.

Study endpoints

The VUS cohort was stratified based on caVUS and non-

Translational Andrology and Urology, Vol 9, No 1 February 2020

Parameter	caVUS (N=21)	Non-caVUS (N=63)	P value
Age at RP, median [IQR]	64 [59–69]	65 [60–69]	0.72
Year of RP, median [IQR]	2011 [2007–2012]	2009 [2007–2011]	0.21
BMI, median (IQR)	31.1 (27.7–33.5)	28.4 (26.1–32.1)	0.02
Robotic, N [%]	17 [81]	17 [27]	<0.01
Prostate volume (cc), median [IQR]	38 [30–46]	41 [30–60]	0.34
Pathologic Gleason score, N [%]			0.99
6	7 [33]	21 [33]	
7	13 [62]	39 [62]	
8–10	1 [5]	3 [5]	
Pathologic stage			0.77
pT2	17 [81]	47 [75]	
pT3a/b	4 [19]	16 [25]	
Positive margin, N [%]	2 [10]	11 [17]	0.50
Biochemical recurrence	5 [24]	12 [19]	0.75

Table 1 Baseline cohort characteristics

RP, radical prostatectomy; IQR, interquartile range; BMI, body mass index; caVUS, clip-associated vesicourethral anastomotic stenosis.

caVUS. Baseline clinical characteristics, VUS treatment patterns, and VUS recurrence rates were compared for caVUS and non-caVUS patients.

Statistical analyses

A 1:3 matched cohort of caVUS to non-caVUS was created using hierarchical clustering analysis, in which patients were clustered based on age at the time of RP, pathologic Gleason score, and year of surgery. Three unique noncaVUS patients with the closest clustering distance were identified for each caVUS patient. Descriptive statistics were used to compare baseline characteristics between the two cohorts. Kaplan-Meier curves were created to compare VUS recurrence rates after treatment. Cox proportional hazard regression modeling was performed to identify if caVUS had a higher recurrence rate. Post-treatment urinary incontinence was compared. Subsequent VUS treatments were recorded. All statistical analyses were conducted using JMP v14.1.0 from © SAS institute.

Results

Baseline characteristics

From 2001 to 2012, a total of 9,945 RPs were performed

at our institution of whom 243 (2.4%) were diagnosed with symptomatic VUS at a median follow-up of 54 months after RP. Of these 243 patients, 21 (8.6%) had caVUS and 222 (91.4%) had non-caVUS. Thus, the overall incidence of caVUS after RP was 0.2%. Four out of 6,714 open RP patients had a caVUS (0.06%) compared to 17 out of 3,231 (0.5%) robotic RPs (P<0.01). Among robotic surgeons, there was no significant difference in caVUS incidence rates, ranging from 0.41% to 0.68% (P=0.87).

A 1:3 matched cohort was created of caVUS:non-caVUS, and *Table 1* depicts baseline characteristics across these groups. Patients with caVUS had longer time to diagnosis after RP compared to a matched cohort of 63 non-caVUS patients (median 9.2 vs. 3.7 months after RP, P<0.01). caVUS patients were more likely to have undergone a robotic-assisted RP compared to the non-caVUS group (81% vs. 27%, P<0.01). caVUS patients also had a higher body mass index (BMI) at the time of RP compared to noncaVUS patients (31.1 vs. 28.4, P=0.02). Other baseline characteristics were similar between the two groups, including prostate size.

VUS treatment information

Table 2 reports VUS treatment characteristics. Median

Parameter	caVUS (N=21)	Non-caVUS (N=63)	P value
Total number of treatments, median [IQR]	2 [1–3]	1 [1–2]	0.29
Treatment requiring general anesthesia, N [%]	17 [81]	30 [48]	0.01
Total dilations, median [IQR]	1 [1–2]	1 [1–2]	0.48
Any endoscopic incision, N [%]	4 [19]	8 [13]	0.27
Eventual self-catheterization, N [%]	10 [48]	23 [37]	0.49
>1 pad per day 1 year after RP, N [%]	2 [10]	25 [40]	0.11
Impotence refractory to oral medications, N [%]	4 [19]	21 [33]	0.75
Worse incontinence after VUS treatment, N [%]	0 [0]	2 [4]	0.39

Table 2 VUS treatment characteristics

caVUS, clip-associated vesicourethral anastomotic stenosis; IQR, interquartile range; RP, radical prostatectomy.

number of VUS treatments for caVUS vs. non-caVUS were 2 vs. 1 (P=0.29). caVUS was more likely to require general anesthesia for treatment compared to non-caVUS (81% vs. 48%, P=0.01). No caVUS patient had worse urinary continence after VUS treatment.

Recurrence rates

At a median follow-up of 35 months [interquartile range (IQR), 17–68 months] after VUS treatment, patients with caVUS and non-caVUS had the following 3-year VUS recurrence rates 56.4% vs. 39.4%, respectively (P=0.23) (*Figure 2*). On univariable cox regression analysis, this translated to a hazard ratio of 1.5 (95% CI: 0.7–3.2, P=0.25). Clip erosion did not emerge to be associated with VUS recurrence on serial bivariate cox regression models adjusting for age, BMI, robotic RP, surgery year, and prostate volume (P>0.05 for each bivariate model). Over 90% of VUS recurrences for both caVUS and non-caVUS were within 18 months of initial VUS treatment. The median time to VUS recurrence in the caVUS group was 3.2 months (IQR, 1.5–7.1 months) and 3.2 months in the non-caVUS group (IQR, 1.6–6.9 months).

Discussion

In our institutional experience, the VUS rate after RP was 2.4% and the caVUS rate was 0.2%. However, robotic RPs had a higher rate of caVUS (0.5%) vs. open RPs (0.06%). caVUS more frequently required intervention under general anesthesia compared to non-caVUS. caVUS also presented about 6 months later than non-caVUS, consistent

with the time it takes for foreign bodies to erode through native urethral and bladder tissue. The VUS recurrence rates between caVUS and non-caVUS were similar (between 40–55% at 3 years), and the vast majority of recurrences were within 18 months of initial treatment. No patient had worsened urinary continence after clip extraction. Overall, this data may shed light on possible etiologies of clip erosion and may also prove useful for counseling patients with caVUS.

The prior literature on clip-erosion associated VUS is limited primarily to case reports. There are many reports of clip-migration into the urethra (7) or bladder (13) but usually such reports do not have concomitant VUS, and are thus much easier to manage with endoscopic clip extraction alone. Non-uncommonly eroded clips can become calcified (8), requiring stone fragmented before removal. Blumenthal et al. (9) report on two cases of caVUS in which the stenoses were rapidly recurrent until the offending clip was eventually visualized and removed. Moser and Narepalem (11) report two cases of caVUS in which removal of the clips and dilation of the contracture were successful. Cormio et al. (10) report on a case of caVUS in which the clip was removed and the contracture was incised resulting in no recurrence at 1 year of follow-up but significant new onset irreversible stress incontinence. This is in stark contrast to our series in which patients did not report a significant worsening of continence, and this may be due to our practice relying primarily on clip extraction and dilation as opposed to deep incision. Given these sporadic reports of isolated cases, we sought to expand on these initial reports by providing a more rigorous comparison of caVUS to nonTranslational Andrology and Urology, Vol 9, No 1 February 2020

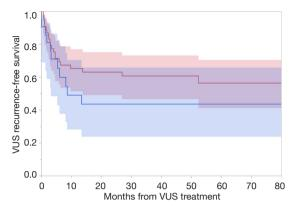

Figure 2 VUS recurrence-free survival for caVUS (blue) and non-caVUS (red). A high VUS recurrence rate for caVUS was demonstrated, but this difference was not statistically significant (P=0.23). caVUS, clip-associated vesicourethral anastomotic stenosis.

caVUS incidence and treatment outcomes.

A major finding was that robotic RP is associated with a higher incidence of clip erosion than open RP. Although there may be individual surgeon specific factors underlying this association with robotic RP, our analysis did not find a difference in caVUS rates by individual robotic surgeon. Instead, there may be several hypothesized reasons to explain this association. Anecdotally, robotic RP is associated with an increased reliance on clip use for hemostasis (particularly Hem-o-Lock at our institution) instead of suture ligation, resulting in more clips in the pelvis with the potential to migrate. There is also a difference in clips used between the open and robotic techniques, where open surgeons use small titanium clips whereas robotic surgeons use Hem-o-Lock clips. In addition, it may be harder to retrieve a loose clip robotically or the operator may be tempted to leave the clip in situ. Furthermore, the enhanced magnification of the robotic platform may also magnify the significance of any visible bleeding, leading to overzealous hemostasis with clip placement. Lastly, the enhanced apical visualization afforded with the robotic approach may facilitate clip placement more distally towards the eventual location of the vesicourethral anastomosis. While robotic surgery has afforded the quick dissemination of the RP, we suggest judicious clip placement and increased reliance on absorbable suture ligature for hemostasis near the vesicourethral anastomosis.

We also found that patients with a caVUS had a higher BMI than patients with a non-caVUS. While there could be some biologic plausibility to support this association, it is difficult to know whether this is a sporadic finding out of random chance. In practice, more adipose anatomy may be associated with higher blood loss and hemostatic challenges, which may predispose surgeons to use clips in locations where they usually do not. However, without further validation, justifying such an association is likely speculative.

It is also reassuring to find that the 3-year recurrence rate for caVUS is similar to that of non-caVUS, within the 40% to 55% range. This indicates, that once the inciting clip(s) is removed from the contracture, the pathophysiology is likely similar to that of non-caVUS. Success rates of one time VUS treatment are under-reported in the literature, and generally range from 40% to 70% mainly depending on the length of follow-up (14,15). Our results are comparable to those of LaBossiere *et al.* (16) who presented a series of 142 patients with non-caVUS and found a 44% success rate with one treatment at 9 months of median follow-up. Importantly, given the larger follow-up in our series, we find that a late recurrence is relatively rare after 18 months of recurrence free period. This can be used to guide followup for VUS patients.

Importantly there are several limitations to our study worth mentioning. First, we are subject to the limitations of a single institution retrospective chart review, with data collection error and selection bias. Furthermore, we have incomplete information and do not have data on VUS density and diameter. Pre-procedure evaluations and post-procedure follow-ups after VUS treatment were not standardized between surgeons, but in general our surgeons relied on cystoscopic evaluation over retrograde urethrograms. Even though this represents among the largest series of VUS, the sample size of caVUS is still too small for complex statistical dissection. Thus, this limits our power to exclude small differences between the caVUS and non-caVUS cohorts, including the assessment of recurrence rates.

Conclusions

In our institutional experience, the caVUS rate after RP was 0.2% and robotic RPs had a higher rate of caVUS (0.5%) vs. open RPs (0.06%). caVUS also presented about 6 months later than non-caVUS. The 3-year VUS recurrence rates between caVUS and non-caVUS were similar, and the vast majority of recurrences were within 18 months of initial treatment. To minimize caVUS rates during robotic RP, we suggest judicious clip placement and increased

Sharma et al. Clip erosion vesicourethral stenosis after RP

reliance on absorbable suture ligature for hemostasis near the vesicourethral anastomosis.

Acknowledgments

None.

Footnote

Conflicts of Interest: The authors have no conflicts of interest to declare.

Ethical Statement: The authors are accountable for all aspects of the work in ensuring that questions related to the accuracy or integrity of any part of the work are appropriately investigated and resolved. The study was approved by the institutional review board (No. 15-000291).

References

- Sharma V, Meeks JJ. Open conversion during minimally invasive radical prostatectomy: impact on perioperative complications and predictors from national data. J Urol 2014;192:1657-62.
- Bang SL, Yallappa S, Dalal F, et al. Post Prostatectomy Vesicourethral Stenosis or Bladder Neck Contracture with Concomitant Urinary Incontinence: Our Experience and Recommendations. Curr Urol 2017;10:32-9.
- Pfalzgraf D, Siegel FP, Kriegmair MC, et al. Bladder Neck Contracture After Radical Prostatectomy: What Is the Reality of Care? J Endourol 2017;31:50-6.
- Ramirez D, Zhao LC, Bagrodia A, et al. Deep lateral transurethral incisions for recurrent bladder neck contracture: promising 5-year experience using a standardized approach. Urology 2013;82:1430-5.
- Giannarini G, Manassero F, Mogorovich A, et al. Coldknife incision of anastomotic strictures after radical retropubic prostatectomy with bladder neck preservation: efficacy and impact on urinary continence status. Eur Urol 2008;54:647-56.
- 6. Breyer BN, Davis CB, Cowan JE, et al. Incidence of

Cite this article as: Sharma V, Karnes RJ, Viers BR. Treatment outcomes of bladder neck contractures from surgical clip erosion: a matched cohort comparison. Transl Androl Urol 2020;9(1):115-120. doi: 10.21037/tau.2019.11.01

bladder neck contracture after robot-assisted laparoscopic and open radical prostatectomy. BJU Int 2010;106:1734-8.

- Bientinesi R, Di Gianfrancesco L, Pugliese D, et al. Endourethral migration of a Hem-o-Lok Clip after robotassisted laparoscopic radical prostatectomy. Urologia 2015;82:242-4.
- Tugcu V, Polat H, Ozbay B, et al. Stone formation from intravesical Hem-o-lok clip migration after laparoscopic radical prostatectomy. J Endourol 2009;23:1111-3.
- Blumenthal KB, Sutherland DE, Wagner KR, et al. Bladder neck contractures related to the use of Hem-o-lok clips in robot-assisted laparoscopic radical prostatectomy. Urology 2008;72:158-61.
- Cormio L, Massenio P, Lucarelli G, et al. Hem-olok clip: a neglected cause of severe bladder neck contracture and consequent urinary incontinence after robot-assisted laparoscopic radical prostatectomy. BMC Urol 2014;14:21.
- Moser RL, Narepalem N. Erosion of Hem-o-Lok clips at the bladder neck after robot-assisted radical prostatectomy. J Endourol 2009;23:949-51.
- Jaeger CD, Cockerill PA, Gettman MT, et al. Presentation, Endoscopic Management, and Significance of Hemostatic Clip Migration into the Lower Urinary Tract Following Radical Prostatectomy. J Laparoendosc Adv Surg Tech A 2015;25:800-3.
- Banks EB, Ramani A, Monga M. Intravesical Weck clip migration after laparoscopic radical prostatectomy. Urology 2008;71:351.e3-4.
- Kahokehr AA, Peterson AC, Lentz AC. Posterior urethral stenosis after prostate cancer treatment: contemporary options for definitive management. Transl Androl Urol 2018;7:580-92.
- Browne BM, Vanni AJ. Management of Urethral Stricture and Bladder Neck Contracture Following Primary and Salvage Treatment of Prostate Cancer. Curr Urol Rep 2017;18:76.
- LaBossiere JR, Cheung D, Rourke K. Endoscopic Treatment of Vesicourethral Stenosis after Radical Prostatectomy: Outcomes and Predictors of Success. J Urol 2016;195:1495-500.

120