

Imaging options for defining anomalous origin of the coronary artery from the pulmonary artery

Hao Xin, Mei Zhu

Department of Ultrasound, Shandong Provincial Hospital Affiliated to Shandong First Medical University, Jinan, China

Contributions: (I) Conception and design: M Zhu; (II) Administrative support: M Zhu; (III) Provision of study materials or patients: H Xin; (IV) Collection and assembly of data: H Xin; (V) Data analysis and interpretation: Both authors; (VI) Manuscript writing: Both authors; (VII) Final approval of manuscript: Both authors.

Correspondence to: Mei Zhu, MD. Department of Ultrasound, Shandong Provincial Hospital Affiliated to Shandong First Medical University, No.324, Jingwu Weiqi Road, Huaiyin District, Jinan 250021, China. Email: zhumeisph67@21cn.com.

Abstract: Anomalous origin of the coronary artery from the pulmonary artery is a rare type of congenital heart disease (CHD). According to the establishment of collateral circulation and the abnormal anatomy of coronary arteries, there are several clinical types. In some clinical types, serious cardiac insufficiency can arise in the early stage of the condition, which, if not promptly treated, can endanger the patient's life. Up to 90% of infants with an anomaly involving the left coronary artery die within the first year of life. The treatment of the disease is to restore the double coronary circulation as soon as possible by surgery after early detection by diagnostic imaging. Presently, medical imaging is the most commonly used examination method for a diagnosis of the disease. The comprehensive application of various imaging modalities is the basis for the diagnosis and follow-up of coronary artery origin from the pulmonary artery. The current review mainly summarized the common signs and application advantages of different imaging techniques in the diagnosis of anomalous origin of the coronary artery from the pulmonary artery. It also highlights existing problems and provides an important theoretical basis and practical guidance for imaging techniques about the coronary artery originating from the pulmonary artery.

Keywords: Anomalous origin of coronary artery; pulmonary artery; transthoracic echocardiography (TTE); CT angiography; magnetic resonance imaging

Submitted May 18, 2022. Accepted for publication Oct 18, 2022. Published online Nov 11, 2022. doi: 10.21037/qims-22-502 View this article at: https://dx.doi.org/10.21037/qims-22-502

Introduction

Anomalous coronary artery from the pulmonary artery (ACAPA) is a rare form of congenital heart disease (CHD). Anatomically, it presents as the coronary artery originating abnormally from the lateral or posterior wall of the pulmonary artery. The condition accounts for approximately 0.25–0.50% of CHDs, and its incidence rate is approximately 1/300,000 in the normal population (1).

Early diagnosis and treatment of the disease can effectively preserve patients' cardiac function but will not necessarily improve their quality of life.

With the development of imaging technology, the ACAPA detection rate has been significantly improved. This review summarizes the current literature on common imaging types applied for ACAPA detection to help ensure early identification and diagnosis.

Classification and the hemodynamics of anomalous origin of the coronary artery from the pulmonary artery

Coronary artery development

In week nine of embryonic development, the angioblast buds pass through the endocardium to form the distal end of the coronary system. The proximal coronary arteries form a ring near the arterial trunk and connect with the coronary buds at the primitive aortic sinus to form the aorta. The arterial vascular plexus remodels under hypoxic control and the influence of growth factors and finally matches with the coronary sinus at the aortic root under the stimulation of vascular factors (e.g., vascular endothelial growth factor and platelet endothelial cell adhesion molecule 1) (2). The coronary artery can abnormally originate from the pulmonary artery if the proximal portion is displaced during the formation process.

Anatomical and epidemiological characteristics of abnormal coronary arteries

Generally, ACAPA can be classified based on its origination into three distinct types, i.e., anomalous left coronary artery arising from the pulmonary artery (ALCAPA), anomalous right coronary artery arising from the pulmonary artery (ARCAPA), and anomalous circumflex (LCX), or left anterior descending (LAD) artery arising from the pulmonary artery.

Among the above, ALCAPA is the most common type of ACAPA. The incidence of ALCAPA is approximately 0.008% (3), accounting for almost 90% of this serious condition (4). This type is one of the causes of neonatal myocardial infarction and adult sudden death (5). In contrast, ARCAPA is a rare condition with an incidence rate of approximately 0.002% and in contrast with ALCAPA, most patients have no obvious clinical symptoms at the early stage, and the condition is typically diagnosed in combination with other cardiovascular diseases (6). The coronary LAD or LCX originating from the pulmonary artery is very rare and its incidence remains unknown (3); at present, 97 such cases have been identified worldwide (7) and, compared with ALCAPA, the symptoms of this type are not typically obvious in infancy.

Pathophysiology

Anomalous origin of the coronary artery can be divided

into infant and adult types, based on hemodynamics. In the neonatal period, pressure in the pulmonary artery is high, and the coronary artery can rely on the forward blood perfusion of the pulmonary artery for blood supply; as such, no evident symptoms will be observable within one month after birth (8). At one month following birth, due to the closure of arterial ducts and other reasons, the pressure in small pulmonary vessels and pulmonary arteries decreases, resulting in the "pulmonary stealing" phenomenon. At this point, infant-type collateral circulation has not been fully established, resulting in a decrease in antegrade coronary blood flow and myocardial perfusion, thus enabling clinical symptoms to be observed at an early stage (9).

Based on international studies, the vast majority of ALCAPA patients present clinical symptoms that include weight loss two years after birth (10). In adults, collateral circulation is fully established, and the pathogenic coronary artery can rely on abundant collateral circulation for blood supply.

Clinical symptoms in cases of anomalous origin of the coronary artery from the pulmonary artery

The main clinical symptoms of ACAPA are cardiac murmur, dysfunction of the cardiac valves and accessory structures, and congestive heart failure. The time at which symptoms present rely mainly on the establishment of collateral circulation (11,12).

The anterolateral papillary muscle is the most ischemic region in patients with ALCAPA because it is the most distant area that is supplied by the left and right coronary systems. Therefore, a systolic murmur can be heard in the auscultation area of the mitral valve in most patients with this condition (10), while a diastolic murmur will manifest in the presence of papillary muscle insufficiency or mitral valve prolapse (13).

Electrocardiographic imaging has a high sensitivity for the diagnosis of ALCAPA. Pathological Q-waves were observed in leads I and the augmented unipolar limb leads, while a decrease in R-wave was present in precordial leads V3–6 with/without ST-T changes, which suggested myocardial ischemia (14).

Adult patients showed better collateral circulation; however, continuous myocardial ischemia may significantly reduce their mobility (11). Adult ALCAPA is an important cause of sudden cardiac death, which may be related to longterm chronic ischemia of the left ventricular subendocardial myocardium, leading to malignant arrhythmia events. Peña *et al.* (4) found that patients who were at risk of sudden death represented approximately 80% of adult ALCAPA cases.

Patients with ARCAPA are often diagnosed due to the presence of other cardiovascular diseases (6,15). There are typically no obvious symptoms in infant patients; the reason for this may be because the oxygen consumption of the right ventricle is lower compared with the left, rendering the requirements for a collateral circulation blood supply of the right ventricle relatively flexible (15).

Cases in which the LAD or LCX branches originate from the pulmonary artery are extremely rare; in these cases, the onset among patients is approximately 25 years of age (7), and the clinical symptoms are very similar to myocardial ischemia (angina pectoris, shortness of breath, and palpitation); a small number of patients may be asymptomatic. In more than half of patients with anomalous origin of the LAD branch from the pulmonary artery, murmurs could be heard in the mitral auscultation and systolic areas, and the patient's cardiac function was typically significantly improved after surgical intervention (7).

Diagnostic imaging

As a routine ACAPA detection method, imaging can be used for disease diagnosis and the evaluation of postoperative outcomes. The 2020 European Society of Cardiology guidelines for the management of adult CHD notes that non-pharmacological functional imaging techniques, such as echocardiography and cardiac magnetic resonance (CMR) are recommended for patients with coronary artery abnormalities to confirm or exclude myocardial ischemia (grade I recommendation) (16).

Chest radiographic findings

A chest X-ray film is used as a method for the preliminary evaluation of heart size and pulmonary blood flow. The choice of film position is different between children and adults. For children, supine anteroposterior and leftview positions are typically adopted, while for adults, a standing position is preferable. On a chest radiograph, the main manifestation of ACAPA is an enlarged heart shadow; enlargement of the heart mediastinum shadow can be observed on an anteroposterior view of the heart, which can also indicate an absence of the retrocardiac anterior esophageal space, while increased pulmonary blood flow can be observed on the lateral view (17), suggesting enlargement of the cardiac chamber and pulmonary congestion. However, a chest X-ray film provides no specificity in the diagnosis of ACAPA; accordingly, other imaging examinations are needed to establish a more definitive diagnostic foundation.

Echocardiography

Transthoracic echocardiography (TTE) is one of the most commonly used methods for diagnosing heart disease and evaluating cardiac function. This method can observe the cardiac cavity structure, valve motion, and myocardial motion. The diagnosis of ACAPA by TTE can be summarized according to direct and indirect signs.

Direct signs typically include no detection of a coronary ostium in the appropriate sinus, while the ectopic opening of the coronary artery and the blood-stealing phenomenon at the pulmonary artery can be observed by two-dimensional (2D) imaging and color Doppler flow imaging (CDFI) (Figure 1A,1B) (14). The left coronary artery in ALCAPA patients often originates from the left posterior sinus of the pulmonary artery; in a small number of patients, it may originate from the right posterior sinus of the pulmonary artery (18). When the coronary artery ectopically originates from the right posterior sinus of the pulmonary artery, a 2D TTE will reflect the illusion of the presence of the left coronary artery at the left coronary sinus; however, a reverse blood-flow signal to the pulmonary artery in the left coronary artery will be detected by CDFI in such a case (Figure 1B) (11,14,19).

Indirect abnormal signs of ACAPA by TTE can roughly be divided into abnormal cardiac cavity structure, abnormal myocardial motion, abnormal valve and accessory structures, abnormal vascular structure, and abnormal CDFI blood-flow direction. In terms of myocardial structure, the left ventricle is severely dilated, and the ventricular end-diastolic dimension and left ventricular end-diastolic volume are both increased (20-23).

The quality of coronary blood perfusion can also be observed by myocardial motion. In infant patients with ALCAPA, pulmonary blood-stealing and insufficient forward blood flow occurred in the left coronary artery. Left ventricular myocardial systolic function was observed to have been significantly weakened and mobility was reduced; additionally, if severe myocardial ischemia led to myocardial infarction, a ventricular aneurysm could form at the infarct location (11,14). Extensive left ventricular fibrosis was observed on 2D echocardiography in some Quantitative Imaging in Medicine and Surgery, Vol 13, No 2 February 2023

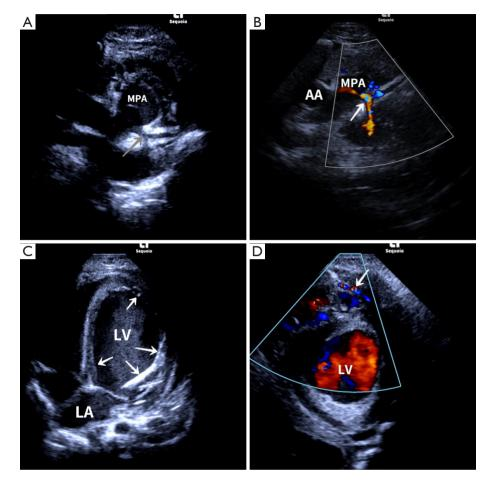

Figure 1 Echocardiographic imaging of infant type anomalous left coronary artery arising from the pulmonary artery. (A) A parasternal view shows the left coronary artery of abnormal origin (grey arrow). (B) A color Doppler echocardiographic image reveals reversed flow (red color) in the left coronary artery (white arrow) in a case of infant-type anomalous left coronary artery arising from the pulmonary artery. (C) An apical four-chamber echocardiogram shows the echogenic valve structure and endocardium with ischemic damage-induced fibrosis (white arrows). (D) An apical short-axis echocardiographic image demonstrates characteristic inter-coronary collateral arteries (arrow) in the apex. Notably, the left atrium and left ventricle are enlarged. MPA, main pulmonary artery; AA, ascending aorta; LA, left atrium; LV, left ventricle.

ALCAPA patients, particularly in the subendocardial region (8,24). Attention should be paid to distinguishing this from endocardial fibroelastosis (22,25,26), a CHD caused by an increase in collagen and elastic fibers and characterized by thickening of the endocardium, enlargement of the cardiac chambers, and decreased myocardial motor function.

In infant-type ALCAPA, the mitral valve and its accessory structures (the valve leaflet, chordae tendineae, and papillary muscle) are fibrotic and an echo will be enhanced (*Figure 1C*) (22). Furthermore, ACAPA is supported by the blood supply of coronary collateral with normal origin. Therefore, 2D echocardiography can observe the compensatory thickening and tortuosity of normal-origin coronary arteries.

CDFI can directly reflect the movement of blood flow in a 2D plane. When patients with ACAPA underwent CDFI, a full cardiac cycle reverse blood-flow signal was observed in an abnormal coronary artery, primarily from the diastole to the pulmonary heartbeats, and the blood flow signal in the pulmonary artery presented as a multicolored turbulence signal (*Figure 1B*) (27). Continuous diastolic blood flow signals were observed in the myocardium at the junction of the left and right coronary arteries in a short-axis isometric view of the left ventricle, particularly in the ventricular septum and the apical region (*Figure 1D*) (6,11,24).

Patients with ARCAPA had better collateral circulation

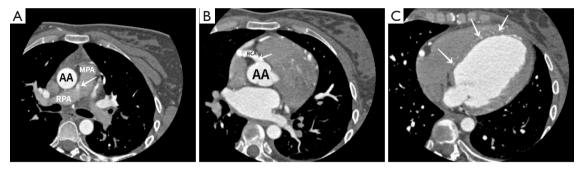

Figure 2 Computed tomography angiography of infant-type anomalous left coronary artery arising from the pulmonary artery. (A) A shortaxis image shows the left coronary artery (white arrow) originating from the right wall of the main pulmonary artery. (B) A short-axis image shows the right coronary artery originating from the aorta with an enlarged lumen (white arrow). (C) A short-axis image shows multiple collateral circulations (white arrows) in the interventricular septum. MPA, main pulmonary artery; RPA, right pulmonary artery; AA, ascending aorta; RCA, right coronary artery.

than those with ALCAPA. In the former, the left and right ventricles could not be significantly expanded, but cardiac function was good (28); other signs were similar to those that present for ALCAPA.

The 2008 American College of Cardiology and American Heart Association Guidelines for the Management of Adult Congenital Heart Disease propose that patients with ACAPA undergo TTE and non-invasive clinical examination every 3–5 years after surgery (29). The postoperative follow-up of ACAPA patients by TTE revealed that patients' left ventricles began to remodel approximately one year after surgery. At this time, mitral insufficiency and the ischemic enlargement of left ventricular volume will have recovered (11,30,31). Valvuloplasty may be considered if there is no significant improvement in valvular regurgitation after surgery (30,32-36).

Echocardiography has the advantages of safety, noninvasiveness, and convenience. It can display information, such as the origin and course of coronary arteries, cardiac chamber structure, and valve activity, which play important roles in the early diagnosis, surgical decisionmaking, prognosis evaluation, and follow-up observation of ALCAPA.

Coronary computed tomography angiography (CCTA)

CCTA utilizes post-processing technology to visually display the types and details related to coronary artery anatomical variation and is considered one of the preferred imaging methods for diagnosing a coronary artery of anomalous origin (37-39). This method can show the structural relationship between coronary and pulmonary arteries, the state of collateral circulation connection between coronary arteries, and other possible cardiac structural abnormalities.

CCTA can be divided into direct and indirect signs in the diagnosis of the disease (40). The direct sign is where the contrast medium flows from the normal coronary artery to the abnormal coronary artery through collateral circulation before finally flowing into the pulmonary artery, giving rise to the blood-stealing phenomenon (*Figure 2A*); notably, there is also no detection of a coronary ostium in the appropriate sinus. The indirect sign is where the coronary vessels of normal origin are thickened (*Figure 2B*) (17), and abundant collateral circulation can be observed in the apex of the heart (*Figure 2C*).

CCTA can utilize a multi-temporal reconstruction technique to evaluate left ventricular volume and cardiac function indexes within a complete cardiac cycle (41). Myocardial survival was evaluated according to late iodine enhancement CT, approximately 10 min after intravenous injection of an iodine contrasting agent (42). Different post-processing techniques present diverse abilities for displaying the lumen and its anatomical structure. During an inspection, appropriate reconstruction methods must be adopted according to the patient's needs. A volume-rendering image can completely display the overall anatomical structure of the heart and large blood vessels (*Figure 3A*), while the maximum intensity projection and multiplanar reconstruction images can show the origin and shape of coronary arteries (*Figure 3B,3C*) (17,40).

CCTA is essentially recommended, as it can not only

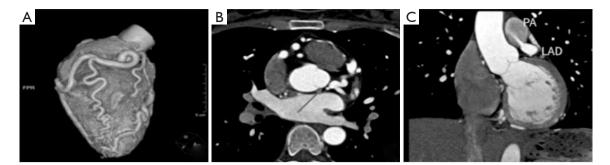

Figure 3 Computed tomography angiography of infant-type anomalous left coronary artery arising from the pulmonary artery. (A) A volume reproduction view shows thickening and tortuosity of the coronary vessels and large anastomotic vessels at the apex. (B) A maximum intensity projection view shows that the left main trunk does not communicate with the left coronary sinus (grey arrow). (C) A multiplanar reconstruction view shows the contrast escaping from the left anterior descending artery to the pulmonary artery through the window. PA, pulmonary artery; LAD, left anterior descending artery.

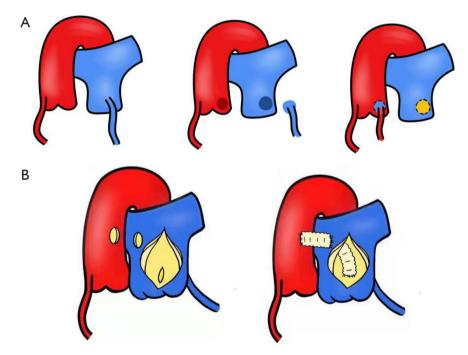

Figure 4 The difference between direct coronary implantation and Takeuchi implantation. (A) Direct coronary implantation. (B) Coronary implantation using the Takeuchi method.

provide imaging evidence but also a basis for subsequent surgical selection because the spatial relationship between the anomalous coronary artery and the aortic sinus is critical for planning an appropriate surgical procedure. In the case of a small number of patients, for whom the anomalous coronary artery opens on the left side of the pulmonary trunk and presents abundant collateral branches, it may be difficult to perform coronary artery transplantation. In these cases, the Takeuchi procedure will be performed (43) (*Figure 4*). Following surgery, CCTA can be used to assess the patient's surgical outcome and the occurrence of postoperative complications (44-48).

CMR imaging

CMR imaging can comprehensively evaluate cardiac

structure and myocardial and valve motion through rapid imaging, myocardial perfusion imaging, strain imaging, and late gadolinium-enhanced imaging (49,50). Compared with conventional CT, CMR does not produce ionizing radiation and can more clearly show myocardial perfusion and myocardial viability. Cardiovascular magnetic resonance based tissue tracking (CMR-TT) can use algorithms to analyze the myocardial coordination, especially at the global level of the left ventricle (51). However, it is challenging to provide an accurate anatomical diagnosis for surgery in infants (the most common population with this disease) with ACAPA using CMR because of its limitations related to spatial and time resolutions (52). In this regard, gadolinium-enhancement CMR is useful for evaluating the myocardial scar and coronary flow pattern in this population (53) and can also be used to monitor the recovery of cardiac function following ACAPA surgical repair (17,50). Four-dimensional Flow MRI is a novel magnetic resonance angiography technique that can visualize the morphology and hemodynamics of blood vessels. Compared with conventional three-dimensional angiography, the time dimension is added to demonstrate the changes in hemodynamics in different cardiac cycles (54). Recently, four-dimensional flow MRI has been used to detect the retrograde flow from the LAD artery into the main pulmonary artery in a patient with Bland-White-Garland syndrome (55).

Single-photon emission computerized tomography

Single-photon emission computerized tomography and other radionuclide myocardial imaging techniques can be used to evaluate blood perfusion and whether a myocardial injury is reversible; however, the sensitivity and specificity of these methods are low (52).

Considerations and future prospects

Clinically, the incidence rate of ACAPA is very low. However, in cases of anomalous origin of the left coronary artery from the pulmonary artery, patients may be at risk of left ventricular myocardial infarction and valve insufficiency caused by the blood-stealing behavior of the pulmonary artery. Currently, there remain several issues in ACAPA research as follows. (I) The statistical time of the true prevalence of ACAPA in the general population is too early to reflect the prevalence of the condition in the population at this stage. (II) The large error range involved in using imaging to evaluate the abnormal anatomical position of ACAPA (e.g., the origin and shape of the coronary artery, and the relative distance between an abnormal coronary artery and aortic sinus) compared with direct observation under surgery. (III) Echocardiography is the most commonly used imaging method for the clinical diagnosis of structural heart disease; however, the accuracy of the technique's results is limited by the experience of sonographers and the physical condition of patients. The key points for distinguishing ACAPA from other structural heart diseases are as follows: patients with severe heart failure or myocardial ischemia in early childhood should be routinely examined in terms of coronary structure and blood flow signals in the coronary artery. In children with severe pneumonia, the blood-stealing phenomenon, effected by the pulmonary artery, may be weakened due to high pressure in this artery (56); when this is the case, other imaging examinations should be performed to help make a definitive diagnosis. (IV) The related imaging indexes that affect the survival rate of patients after ACAPA requires further study. (V) Patients with severe preoperative mitral regurgitation should be followed-up over an extended time to observe imaging signs related to whether their valves will subsequently require surgical repair (57).

In summary, an accurate imaging diagnosis and timely restoration of intracoronary hemodynamics are key in the diagnosis and treatment of ACAPA. Accordingly, radiologists should be familiar with the common imaging manifestations of the disease and provide clinicians with relevant diagnoses and treatment strategies.

Acknowledgments

This article was edited by a native English speaker Amanda Merritt.

Funding: This work was supported by Provincial Key Research and Development Program of Shandong, China (No. 2018GSF118112).

Footnote

Conflicts of Interest: Both authors have completed the ICMJE uniform disclosure form (available at https://qims. amegroups.com/article/view/10.21037/qims-22-502/coif). The authors have no conflicts of interest to declare.

Ethical Statement: The authors are accountable for all aspects of the work in ensuring that questions related

Quantitative Imaging in Medicine and Surgery, Vol 13, No 2 February 2023

to the accuracy or integrity of any part of the work are appropriately investigated and resolved.

Open Access Statement: This is an Open Access article distributed in accordance with the Creative Commons Attribution-NonCommercial-NoDerivs 4.0 International License (CC BY-NC-ND 4.0), which permits the non-commercial replication and distribution of the article with the strict proviso that no changes or edits are made and the original work is properly cited (including links to both the formal publication through the relevant DOI and the license). See: https://creativecommons.org/licenses/by-nc-nd/4.0/.

References

- 1. Leong SW, Borges AJ, Henry J, Butany J. Anomalous left coronary artery from the pulmonary artery: case report and review of the literature. Int J Cardiol 2009;133:132-4.
- Williams IA, Gersony WM, Hellenbrand WE. Anomalous right coronary artery arising from the pulmonary artery: a report of 7 cases and a review of the literature. Am Heart J 2006;152:1004.e9-17.
- Guenther TM, Sherazee EA, Wisneski AD, Gustafson JD, Wozniak CJ, Raff GW. Anomalous Origin of the Right Coronary Artery From the Pulmonary Artery: A Systematic Review. Ann Thorac Surg 2020;110:1063-71.
- Peña E, Nguyen ET, Merchant N, Dennie C. ALCAPA syndrome: not just a pediatric disease. Radiographics 2009;29:553-65.
- 5. Tomanek RJ. Formation of the coronary vasculature during development. Angiogenesis 2005;8:273-84.
- Qu S, Zhang Y, Zhang Z, Chen L, Liu Y. Echocardiographic diagnosis of abnormal right coronary artery derived from pulmonary artery. J Med Imaging 2019;29:41-4.
- Guenther TM, Sherazee EA, Gustafson JD, Wozniak CJ, Brothers J, Raff G. Anomalous Origin of the Circumflex or Left Anterior Descending Artery From the Pulmonary Artery. World J Pediatr Congenit Heart Surg 2020;11:765-75.
- Jiang XK, Xiao YY, Li WX, Wang XF, Jin M. Clinical diagnosis and treatment of 81 cases of left coronary artery abnormalities arising from pulmonary artery. J Cardiopulm Vasc Dis 2020;39:549-53.
- SABISTON DC Jr, NEILL CA, TAUSSIG HB. The direction of blood flow in anomalous left coronary artery arising from the pulmonary artery. Circulation 1960;22:591-7.

- Wesselhoeft H, Fawcett JS, Johnson AL. Anomalous origin of the left coronary artery from the pulmonary trunk. Its clinical spectrum, pathology, and pathophysiology, based on a review of 140 cases with seven further cases. Circulation 1968;38:403-25.
- Guo Z, Bai S, Zheng J, Tong F, Li X, Li Q, Li P. Clinical analysis of congenital coronary artery abnormalities due to pulmonary artery malformation in 37 children. Chin J Pediatr Surg 2020;41:1113-7.
- Askenazi J, Nadas AS. Anomalous left coronary artery originating from the pulmonary artery. Report on 15 cases. Circulation 1975;51:976-87.
- Chen XX, Lu C, Zhuang J, Wu RB, Chen J, Ceng JZ, Zhu P. Diagnosis and surgical treatment of abnormal left coronary artery originating from pulmonary artery. Chin J Thorac Cardiovas Surg 2006;(01):18-20.
- Wang S, Qian M, Li J, Pan W, Xu Y, Li H, Zhang Z. Diagnosis of left coronary artery originating from pulmonary artery by transthoracic echocardiography in children. Chin J Ultrosound Imaging 2009;18:665-8.
- 15. Al-Dairy A, Rezaei Y, Pouraliakbar H, Mahdavi M, Bayati P, Gholampour-Dehaki M. Surgical Repair for Anomalous Origin of the Right Coronary Artery from the Pulmonary Artery. Korean Circ J 2017;47:144-7.
- Baumgartner H, De Backer J, Babu-Narayan SV, Budts W, Chessa M, Diller GP, Lung B, Kluin J, Lang IM, Meijboom F, Moons P, Mulder BJM, Oechslin E, Roos-Hesselink JW, Schwerzmann M, Sondergaard L, Zeppenfeld K; ESC Scientific Document Group. 2020 ESC Guidelines for the management of adult congenital heart disease. Eur Heart J 2021;42:563-645.
- Yang C, Liu T, Li X, Guan J, Peng M, Pu W, Li J, Xi J, Huang L. Imaging evaluation of coronary artery derived from pulmonary artery. J Cardiopulm Vasc Dis 2019;38:522-8.
- Angelini P. Anomalous origin of the left coronary artery from the pulmonary artery: the location of the ectopic ostium and the course of the proximal left coronary artery make a difference. Tex Heart Inst J 2008;35:36-7.
- Wang L, He Y, Ma X, Xu Z. Coronary artery abnormality originating from pulmonary artery: a case report. Chin J Med Ultrosound 2019;16:317-9.
- Li Y, Zhang Y, Huang L, Pang L, Zheng M. Analysis of ultrasonic imaging characteristics and cardiac function of abnormal origin of coronary artery. J Pract Med 2021;37:2540-3.
- 21. Jiang S, Wang L. Echocardiographic diagnosis of abnormal left coronary artery originating from pulmonary artery: a

Xin and Zhu. Anomalous origin of the coronary artery

case report. Clin Ultrasound Med 2021;23:805-5.

- 22. Yuan XC, Hu J, Zeng X, Zhou AY, Chen L. Echocardiographic diagnosis of anomalous origin of the left coronary artery from the pulmonary artery. Medicine (Baltimore) 2019;98:e18046.
- 23. Zhang H, Liu G, Sun Y, Yang J, Li J, Ma G, Zhang X, Xue L, Wang J, Ma N. Echocardiography and clinical characteristics of abnormal left coronary artery from pulmonary artery in children. J Cardiiopulm Vasc Dis 2021;40:78-82.
- 24. Li H, Meng H, Zhang C, Wang H, Wang J, Feng K. Echocardiographic diagnosis and follow-up of left coronary artery abnormality arising from pulmonary artery. Chin J Ultrosound Imaging 2016;25:840-3.
- 25. Lin S, Xie M, Lv Q, Wang J, He L, Wang B, Li Y, Xu L, Yang Y. Misdiagnosis of anomalous origin of the left coronary artery from the pulmonary artery by echocardiography: Single-center experience from China. Echocardiography 2020;37:104-13.
- 26. Alva C, Gómez FD, Jiménez-Arteaga S, Martínez-Sánchez A, Ortegón-Cardeña J, Yánez L, Riera-Kinkel C. Anomalous origin of the left coronary artery from the pulmonary artery. Echocardiographic diagnosis. Arch Cardiol Mex 2009;79:274-8.
- Wu LP, Zhang YQ, Chen LJ, Liu YQ. Diagnosis of anomalous origin of the right coronary artery from the pulmonary artery by echocardiography. J Med Ultrason (2001) 2019;46:335-41.
- Pandey NN, Sinha M, Sharma A, Rajagopal R, Bhambri K, Kumar S. Anomalies of coronary artery origin: Evaluation on multidetector CT angiography. Clin Imaging 2019;57:87-98.
- 29. Warnes CA, Williams RG, Bashore TM, Child JS, Connolly HM, Dearani JA, del Nido P, Fasules JW, Graham TP Jr, Hijazi ZM, Hunt SA, King ME, Landzberg MJ, Miner PD, Radford MJ, Walsh EP, Webb GD. ACC/ AHA 2008 Guidelines for the Management of Adults with Congenital Heart Disease: a report of the American College of Cardiology/American Heart Association Task Force on Practice Guidelines (writing committee to develop guidelines on the management of adults with congenital heart disease). Circulation 2008;118:e714-833.
- Kuroczynski W, Kampmann C, Kayhan N, Heinemann M, Pruefer D, Vahl CF. Anomalous origin of the left coronary artery from the pulmonary artery: mid-term results after surgical correction. Clin Res Cardiol 2008;97:266-71.
- 31. Zhu P, Dai Y, Qiu J, Xu H, Liu J, Zhao Q. Prognostic implications of left ventricular geometry in coronary

artery bypass grafting patients. Quant Imaging Med Surg 2020;10:2274-84.

- 32. Backer CL, Hillman N, Dodge-Khatami A, Mavroudis C. Anomalous origin of the left coronary artery from the pulmonary artery: Successful surgical strategy without assist devices. Semin Thorac Cardiovasc Surg Pediatr Card Surg Annu 2000;3:165-72.
- Lange R, Cleuziou J, Krane M, Ewert P, Pabst von Ohain J, Beran E, Vitanova K. Long-term outcome after anomalous left coronary artery from the pulmonary artery repair: a 40-year single-centre experience. Eur J Cardiothorac Surg 2018;53:732-9.
- 34. Wang C, Zhang H, Jia B, Ye M, Chen G, Tao QL, Shen H, Yan X, Tan W. Postoperative follow-up and prognosis of abnormal left coronary artery originating from pulmonary artery. Chin J Thorac Cardiovas Surg 2018;34:88-91.
- 35. Alexi-Meskishvili V, Nasseri BA, Nordmeyer S, Schmitt B, Weng YG, Böttcher W, Hübler M, Berger F, Hetzer R. Repair of anomalous origin of the left coronary artery from the pulmonary artery in infants and children. J Thorac Cardiovasc Surg 2011;142:868-74.
- 36. Naimo PS, Fricke TA, d'Udekem Y, Cochrane AD, Bullock A, Robertson T, Brizard CP, Konstantinov IE. Surgical Intervention for Anomalous Origin of Left Coronary Artery From the Pulmonary Artery in Children: A Long-Term Follow-Up. Ann Thorac Surg 2016;101:1842-8.
- 37. Kim JY, Hong YJ, Han K, Lee S, Kim YJ, Choi BW, Lee HJ. Evaluation of the Ostium in Anomalous Origin of the Right Coronary Artery with an Interarterial Course Using Dynamic Cardiac CT and Implications of Ostial Findings. Korean J Radiol 2022;23:172-9.
- Pignatelli G, Lefèvre T, Belli E, Hovasse T. Double Anomalous Aortic Origin of a Coronary Artery With Intramural Course. JACC Cardiovasc Interv 2018;11:e153-5.
- 39. Stout KK, Daniels CJ, Aboulhosn JA, Bozkurt B, Broberg CS, Colman JM, Crumb SR, Dearani JA, Fuller S, Gurvitz M, Khairy P, Landzberg MJ, Saidi A, Valente AM, Van Hare GF. 2018 AHA/ACC Guideline for the Management of Adults With Congenital Heart Disease: Executive Summary: A Report of the American College of Cardiology/American Heart Association Task Force on Clinical Practice Guidelines. Circulation 2019;139:e637-97.
- 40. Ou JH. Coronary CT angiography in the diagnosis of adult Bland-White-Garland syndrome. J Prac Med Imaging 2021;22:431-2.

1172

Quantitative Imaging in Medicine and Surgery, Vol 13, No 2 February 2023

- 41. Ma H, Dai X, Yang X, Zhao X, Wang R, Zhang J. Clinical and imaging predictors of impaired myocardial perfusion in symptomatic patients after percutaneous coronary intervention: insights from dynamic CT myocardial perfusion imaging. Quant Imaging Med Surg 2021;11:3327-37.
- 42. Tanabe Y, Kido T, Kurata A, Kouchi T, Fukuyama N, Yokoi T, Uetani T, Yamashita N, Miyagawa M, Mochizuki T. Late iodine enhancement computed tomography with image subtraction for assessment of myocardial infarction. Eur Radiol 2018;28:1285-92.
- An Q, Li SJ. Surgical treatment of congenital heart disease by Chinese experts consensus (12): congenital coronary artery abnormalities. Chin J Thorac Cardiovas Surg 2020;27:1375-81.
- 44. Dunlay SM, Bonnichsen CR, Dearani JA, Warnes CA. Giant coronary artery aneurysm after Takeuchi repair for anomalous left coronary artery from the pulmonary artery. Am J Cardiol 2014;113:193-5.
- 45. Le S, Xiao J, Xi W, Li W, Xu J. The mechanism of venous bridge restenosis after coronary artery bypass graft. J Second Military Med Univ 2017;38:639-45.
- Dodge-Khatami A, Mavroudis C, Backer CL. Anomalous origin of the left coronary artery from the pulmonary artery: collective review of surgical therapy. Ann Thorac Surg 2002;74:946-55.
- 47. Ginde S, Earing MG, Bartz PJ, Cava JR, Tweddell JS. Late complications after Takeuchi repair of anomalous left coronary artery from the pulmonary artery: case series and review of literature. Pediatr Cardiol 2012;33:1115-23.
- Backer CL, Stout MJ, Zales VR, Muster AJ, Weigel TJ, Idriss FS, Mavroudis C. Anomalous origin of the left coronary artery. A twenty-year review of surgical management. J Thorac Cardiovasc Surg 1992;103:1049-57; discussion 1057-8.
- 49. Schmitt B, Bauer S, Kutty S, Nordmeyer S, Nasseri B, Berger F, Alexi-Meskishvili V. Myocardial perfusion, scarring, and function in anomalous left coronary artery

Cite this article as: Xin H, Zhu M. Imaging options for defining anomalous origin of the coronary artery from the pulmonary artery. Quant Imaging Med Surg 2023;13(2):1164-1173. doi: 10.21037/qims-22-502

from the pulmonary artery syndrome: a long-term analysis using magnetic resonance imaging. Ann Thorac Surg 2014;98:1425-36.

- Seetharam K, Lerakis S. Cardiac magnetic resonance imaging: the future is bright. F1000Res 2019;8:eF1000 Faculty Rev-1636.
- 51. Huo H, Dai X, Li S, Zheng Y, Zhou J, Song Y, Liu S, Hou Y, Liu T. Diagnostic accuracy of cardiac magnetic resonance tissue tracking technology for differentiating between acute and chronic myocardial infarction. Quant Imaging Med Surg 2021;11:3070-81.
- Ma YN, Lv B. Advances in imaging research of abnormal coronary artery originating from contralateral aortic sinus. Chin J Med Imaging 2021;29:399-403.
- 53. Bhalgat P, Naik A, Salvi P, Bhadane N, Shah K, Paunipagar B, Joshi S. Cardiac magnetic resonance imaging, myocardial scar and coronary flow pattern in anomalous origin of left coronary artery from the pulmonary artery. Indian Heart J 2018;70:303-7.
- 54. Zhuang B, Sirajuddin A, Zhao S, Lu M. The role of 4D flow MRI for clinical applications in cardiovascular disease: current status and future perspectives. Quant Imaging Med Surg 2021;11:4193-210.
- 55. Tsuneta S, Oyama-Manabe N, Takeda A, Taniguchi K, Manabe O. The detection of retrograde flow from the left anterior descending artery into the main pulmonary artery by 4D-flow cardiac magnetic resonance in a patient with Bland-White-Garland syndrome. Eur Heart J Cardiovasc Imaging 2019;20:488.
- 56. Wan H, Zheng C, Zhou C, Liu L, Wang X, Xing Q. Diagnostic value of echocardiography for coronary artery abnormalities arising from pulmonary artery. Chin Ultorsounbd Med 2017;33:743-6.
- 57. Ben Ali W, Metton O, Roubertie F, Pouard P, Sidi D, Raisky O, Vouhé PR. Anomalous origin of the left coronary artery from the pulmonary artery: late results with special attention to the mitral valve. Eur J Cardiothorac Surg 2009;36:244-8; discussion 248-9.