



Development of a magnetic resonance imaging-derived radiomics model to predict microvascular invasion in patients with hepatocellular carcinoma

Jianping Liu^{1,2}, Dongliang Cheng², Yuting Liao³, Chun Luo², Qiucheng Lei⁴, Xin Zhang⁵, Luyi Wang⁵, Zhibo Wen^{1#}, Mingyong Gao^{2#}

¹Department of Radiology, Zhujiang Hospital, Southern Medical University, Guangzhou, China; ²Department of Radiology, the First People's Hospital of Foshan, Foshan, China; ³GE Healthcare, Guangzhou, China; ⁴Department of Pathology, The First People's Hospital of Foshan, Foshan, China; ⁵Department of Hepatic Surgery, the First People's Hospital of Foshan, Foshan, China

Contributions: (I) Conception and design: Z Wen, J Liu; (II) Administrative support: M Gao; (III) Provision of study materials or patients: Q Lei, X Zhang, L Wang; (IV) Collection and assembly of data: J Liu, D Cheng, C Luo; (V) Data analysis and interpretation: J Liu, Y Liao; (VI) Manuscript writing: All authors; (VII) Final approval of manuscript: All authors.

#These authors contributed equally to this work as co-corresponding authors.

Correspondence to: Zhibo Wen, MD. Department of Radiology, Zhujiang Hospital, Southern Medical University, 253 Middle Gongye Road Guangzhou, Guangzhou 510282, China. Email: zhibowen@163.com; Mingyong Gao, MD. Department of Radiology, The First People's Hospital of Foshan, No. 81 Lingnan Avenue, Chancheng District, Foshan 528000, China. Email: gmyong163@163.com.

Background: Hepatocellular carcinoma (HCC) with microvascular invasion (MVI) has a poor prognosis, is prone to recurrence and metastasis, and requires more complex surgical techniques. Radiomics is expected to enhance the discriminative performance for identifying HCC, but the current radiomics models are becoming increasingly complex, tedious, and difficult to integrate into clinical practice. The purpose of this study was to investigate whether a simple prediction model using noncontrast-enhanced T2-weighted magnetic resonance imaging (MRI) could preoperatively predict MVI in HCC.

Methods: A total of 104 patients with pathologically confirmed HCC (training cohort, n=72; test cohort, n=32; ratio, about 7:3) who underwent liver MRI within 2 months prior to surgery were retrospectively included. A total of 851 tumor-specific radiomic features were extracted on T2-weighted imaging (T2WI) for each patient using AK software (Artificial Intelligence Kit Version; V. 3.2.0R, GE Healthcare). Univariate logistic regression and least absolute shrinkage and selection operator (LASSO) regression were used in the training cohort for feature selection. The selected features were incorporated into a multivariate logistic regression model to predict MVI, which was validated in the test cohort. The model's effectiveness was evaluated using the receiver operating characteristic and calibration curves in the test cohort.

Results: Eight radiomic features were identified to establish a prediction model. In the training cohort, the area under the curve, accuracy, specificity, sensitivity, and positive and negative predictive values of the model for predicting MVI were 0.867, 72.7%, 84.2%, 64.7%, 72.7%, and 78.6%, respectively; while in the test cohort, they were 0.820, 75%, 70.6%, 73.3%, 75%, and 68.8%, respectively. The calibration curves displayed good consistency between the prediction of MVI by the model and actual pathological results in both the training and validation cohorts.

Conclusions: A prediction model using radiomic features from single T2WI can predict MVI in HCC. This model has the potential to be a simple and fast method to provide objective information for decision-making during clinical treatment.

Keywords: Hepatocellular carcinoma (HCC); microvascular invasion (MVI); magnetic resonance imaging (MRI); radiomics

Submitted Sep 22, 2022. Accepted for publication Mar 17, 2023. Published online May 15, 2023.

doi: 10.21037/qims-22-1011

View this article at: <https://dx.doi.org/10.21037/qims-22-1011>

Introduction

Hepatocellular carcinoma (HCC) is the most common malignant tumor of the liver. In past decades, the incidence of HCC has increased (1,2). The incidences of HCC over the 3 decades spanning from 1983 to 2012 extracted from the Surveillance, Epidemiology, and End Results (SEER) database were 1.9, 3.1, and 4.9 per 100,000, respectively (2). The 6-month relative survival rate of HCC increased from 31.0% in the 1980s to 42.9% in the 1990s to 57.2% in the 2000s (2). The increase in the incidence and survival rate is largely due to the rapid development of imaging techniques and treatment strategies.

Microvascular invasion (MVI), also known as microvascular tumor embolism, refers to cancer cell nests in the vascular cavity lined by endothelial cells. Patients with HCC and MVI have a poor prognosis and are more likely to develop HCC recurrence and metastasis (3,4). Accurate prediction of MVI in HCC can facilitate the accurate estimation of patient prognosis, inform the appropriate selection of effective treatment methods (5-7), including anti-recurrence and anti-metastasis therapies (systemic therapy or immunotherapy); guide posttreatment follow-up; and predict the need for additional treatment. Radiomics aims to objectively and quantitatively characterize the structure of tumors and peritumoral tissue (8,9). Doing so can describe tumor heterogeneity and reflect the histopathologic grading and prognosis (10,11). Therefore, radiomics can potentially be effective in the preoperative prediction of MVI (12,13). Some studies suggest that liver radiomics is insufficiently mature to routinely integrate into clinical practice (14,15). In addition, previous radiomic studies have involved multi-sequence and multiphase imaging, resulting in a large amount of data, requiring extensive computational analysis and a challenging and complex operation process. Consequently, the wider application of radiomics has been limited. The purpose of this study was thus to develop and validate a simple, stable, and repeatable radiomics model for MVI in HCC based on T2-weighted imaging (T2WI) radiomic features.

We present the following article in accordance with the TRIPOD reporting checklist (available at <https://qims.amegroups.com/article/view/10.21037/qims-22-1011/rc>).

Methods

Study population

This study was conducted in accordance with the Declaration of Helsinki (as revised in 2013). The study was reviewed and approved by the ethics committee of West China Hospital. Written informed consent was waived owing to the retrospective nature of this study. Data were obtained from patients with HCC who underwent routine preoperative liver magnetic resonance imaging (MRI) examinations within 2 months prior to surgery between January 2012 and January 2021. The inclusion criteria were as follows: (I) a diagnosis of primary HCC according to the *Guidelines for Diagnosis and Treatment of Primary Liver Cancer* (2017 China Edition) (16); (II) an MRI examination performed within 2 months before the operation; (III) a complete surgical resection and MVI evaluation; and (IV) no previous treatment. The exclusion criteria were as follows: (I) incomplete clinical or pathological information; (II) previous medical history of other malignant tumors; (III) hematologic disease with obvious hepatic iron deposition or other related diseases leading to long-term abnormal liver function, (i.e., the history of repeated blood transfusions leading to liver iron overload and abnormal liver function caused by systemic diseases such as leukemia or lymphoma); and (IV) obvious image artifacts (i.e., poor respiratory coordination of patients leading to obvious image artifacts or uneven magnetic field signals leading to image deformation or signal abnormalities). A total of 104 patients were enrolled in this study.

Pathological criteria for MVI

Surgical treatment was performed within 2 months after the completion of the MRI examination. The histologic

Table 1 MRI scan sequence and parameters

Name	Orientation	Category	TR (ms)	TE (ms)	FOV (cm)	Matrix	NEX	Seam thickness (mm)	Fat saturation	Breath hold
T1WI in/out phase	TRA	FSPGR	7.1	4.7/2.1 (in/out phase)	40×36	288×224	2	5	Yes/no	No
T2WI-FS	TRA/COR	FRFSE	6,500–7,000	90	42×42	288×224	2	5	Yes	No
DWI	TRA	SS SE-EPI	7,500	70	42×42	288×224	2	5	Yes	Yes
T1WI + C	TRA/COR	LAVA	7.1	3.5	40×36	256×192	–	5	Yes	Yes

MRI, magnetic resonance imaging; T1WI in/out phase, T1-weighted images in phase/out phase; T2WI, T2-weighted images; FS, fat suppression; DWI, diffusion-weighted imaging; C, contrasted; TRA, transverse axial; COR, coronal axial; FSPGR, fast-spoiled gradient echo; FRFSE, fast relaxation fast spin echo; SS SE-EPI, single shot spin-echo echo-planar imaging; LAVA, liver acquisition with volume acceleration; TR, repetition time; TE, echo time; FOV, field of view; NEX, number of excitations.

presence of cancer cell nests within the lumen of blood vessels lined by endothelial cells was considered diagnostic of MVI. MVI is most commonly detected in the small branching vessels of the portal vein in paracancerous liver tissue and the vessels within the tumor capsules. In this study, the patients were divided into the MVI (MVI-positive) and non-MVI (MVI-negative) groups based on the presence or absence of MVI. Without consulting the patient's pathological reports and clinical data, 2 pathologists who had specialized in abdominal pathology for more than 5 years reviewed all the pathological sections together.

MRI examination

Liver MRI examinations were performed on a 1.5T MRI scanner (GE Healthcare) using a body phased-array coil. All patients underwent pre-enhanced axial and coronal T2WI fat suppression (FS), axial T1-weighted in/out-of-phase imaging, diffusion-weighted imaging (DWI), and post-enhanced axial and coronal multiphase scanning. After bolus injection of gadoteric acid meglumine salt (0.2 mL/kg body weight) at a 1-mL/s flow rate, hepatic arterial, portal, and delayed phase images were obtained using the liver acquisition with volume acceleration (LAVA) sequence, with suspended respiration at 25–30, 50–60, and 110–120 s, respectively. *Table 1* lists the parameters of each scan sequence.

Volume of interest (VOI) determination and segmentation

The 3-dimensional (3D) volume area of the lesion was identified and manually delineated using the VOI on T2WI after the consensus of 2 radiologists with more than 3 years

of experience in MRI diagnosis of abdominal diseases (*Figure 1*). This process was completed without consulting the patient's radiological and pathological reports. T2W images of all patients were preprocessed before delineating the VOI to make the images of each patient more homogeneous. The VOI avoided areas with necrosis, cystic degeneration, and hemorrhage. The lesions showed high signal intensity on T2WI and DWI and low signal intensity on T1WI compared with the normal background liver parenchyma. Enhanced lesions showed enhancement on dynamic contrast-enhanced (DCE)-MRI with various enhancement patterns, including fast wash-in and wash-out, fast wash-in and slow wash-out, or continuous enhancement. The VOI was manually delineated for each layer in all tumor regions.

Radiomics feature extraction

Feature extraction was performed using AK software (Artificial Intelligence Kit Version; V. 3.2.0R, GE Healthcare). All radiomic features, including first order, shape, gray-level co-occurrence matrix (GLCM), gray-level size zone matrix (GLSZM), gray-level run length matrix, neighboring gray-tone difference matrix, and gray-level dependence matrix were extracted. Wavelet transform was selected, and a bin width of 25 mm with a distance of 1 mm was set. A total of 851 feature parameters were extracted (for an operational example, see *Figure 2*).

Model configurations

Patients were randomly assigned to the training and verification cohorts using a ratio of about 7:3. We established

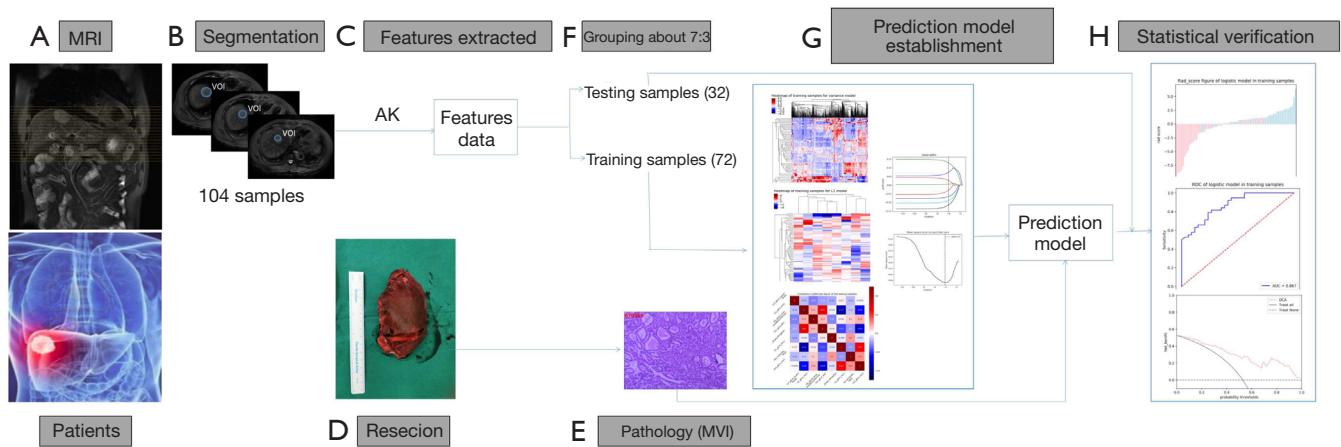

Figure 1 The flowchart of the study. (A) Data of patients with HCC who met the inclusion and exclusion criteria were collected; (B) segmentation: the volume of interest was delineated by experienced radiologists, and 3-dimensional images were formed; (C) extraction of radiomics features from AK software; (D) tumor resection; (E) pathologic diagnosis; (F) patients were grouped in about a 7:3 ratio; (G) the model was established to predict microvascular invasion using machine learning. Features based on dimension reduction were used to establish the model using machine learning and to obtain quantitative radiomics scores for predicting microvascular invasion; (H) statistical verification. Statistical evaluation of model diagnostic performance was conducted by testing samples. MRI, magnetic resonance imaging; VOI, volume of interest; AK, Artificial Intelligence Kit Version; HCC, hepatocellular carcinoma.

a prediction model to predict the MVI results using statistical feature de-redundancy. First, a univariate logistic regression analysis was used for feature selection, and features with $P < 0.05$ were retained. Then, the least absolute shrinkage and selection operator (LASSO) regression model was applied, and the minimum λ was selected using 5-fold cross-validation. Heatmap analysis was used to show the correlation between the radiomics features and MVI results. Each patient's radiomic score was displayed using different colors. Finally, we established a predictive model with several selected features using logistic regression.

Statistical analysis

The Mann-Whitney test was used for continuous variables with an abnormal distribution. Fisher exact test or the chi-squared test was used for nominal variables. All statistical analyses in this study were performed using R version 3.5.1 (The R Foundation for Statistical Computing; <https://www.freewarefiles.com/math/r-for-windows-3-5-1-free-download/>) and Python version 3.5.6 (Python Software Foundation; <https://www.python.org/downloads/release/python-356/>). Statistical significance was defined as a 2-tailed P value < 0.05 .

Continuous variables are presented as the median with interquartile ranges. Categorical variables are presented as

numbers and percentages. Hepatitis B DNA was classified as follows: 0, normal; 1, low level [$\leq 10^5$ copies (cps)/mL]; and 2, middle-high level ($> 10^5$ cps/mL).

The area under the curve (AUC) was obtained from the receiver operating characteristic (ROC) curve analysis. The specificity, sensitivity, and positive and negative predictive values were calculated and verified in the test cohort. The consistency between the model's prediction and actual results confirmed with pathological diagnosis was evaluated using calibration curve analysis. Decision curve analysis was used to assess the clinical applicability of the model.

Results

Study population

A total of 104 patients were enrolled, including 89 males and 15 females, with a median age of 55 years (range, 25–77 years). Among the 104 patients with HCC included in the study, 40 had histologic evidence of MVI (the MVI-negative group, 49.03%), and 55 did not (the MVI-positive group, 50.97%). There were 34 patients with MVI and 38 without in the training cohort. In the test cohort, 15 patients had MVI and 17 did not. The clinical characteristics are listed in *Table 2*. Age, carbohydrate antigen199, and carcinoembryonic antigen levels were not significantly

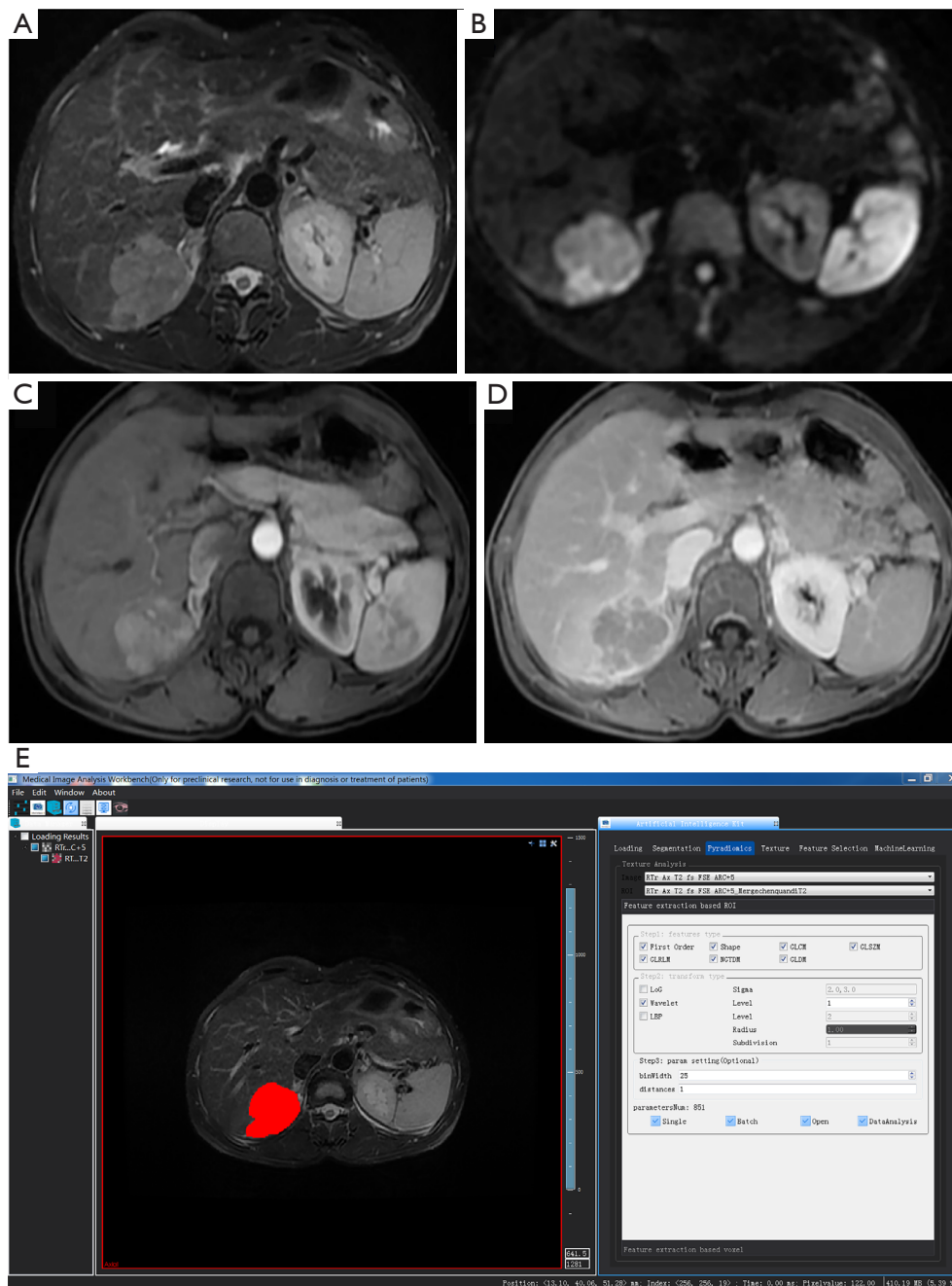

Figure 2 The parameter settings for feature extraction using AK software (Artificial Intelligence Kit Version; V. 3.2.0R, GE Healthcare). A 33-year-old male patient. The physical examination revealed a huge space-occupying mass in the right posterior lobe of the liver. (A) Fat-suppressed-T2WI and (B) DWI showed a high-intensity space-occupying mass in the right posterior lobe of the liver; (C) the arterial phase of DCE-MRI showed obvious and inhomogeneous enhancement; (D) the portal-venous phase of DCE-MRI showed markedly decreased enhancement and pseudo-capsule enhancement using fast wash-in and wash-out; (E) the ROI is outlined in the lesion areas and parameter setting. T2WI, T2-weighted image; DWI, diffusion-weighted image; DCE-MRI, dynamic enhancement magnetic resonance imaging; ROI, region of interest.

Table 2 Baseline clinical characteristics of the sample

Variable	Sample	MVI-negative (n=51, 49.03%)	MVI-positive (n=53, 50.97%)	Statistics	P value
Age (years), mean ± SD	104	54.20±11.23	53.49±10.42	0.332	0.74
Gender				9.931	0.002
Male	89	38 (74.51%)	51 (96.23%)		
Female	15	13 (25.49%)	2 (3.77%)		
Hepatitis B DNA (cps/mL)				-2.094	0.036
0	50	31 (60.78%)	19 (35.85%)		
1	15	5 (9.80%)	10 (18.87%)		
2	39	15 (29.41%)	24 (45.28%)		
AFP (ng/mL)	104	18.60 (4.27, 273.92)	139.40 (17.06, 1,899.10)	-2.725	0.006
CA199 (U/mL)	104	12.16 (10.62, 30.81)	12.16 (8.98, 32.01)	0.016	0.987
CEA (ng/mL)	104	2.43 (2.08, 3.58)	2.43 (1.69, 4.30)	-0.065	0.948

Continuous variables are expressed as the median and interquartile range. Categorical variables are expressed as numbers and percentages. SD, standard deviation; AFP, alpha-fetoprotein; CA199, carbohydrate antigen199; CEA, carcinoembryonic antigen; MVI, microvascular invasion. Hepatitis B DNA classification: 0, normal; 1, low level [$\leq 10^5$ copies (cps)/mL]; 2, middle-high level ($>10^5$ cps/mL).

different between the MVI-positive and MVI-negative groups. MVI was more likely to be detected in males than in females in our samples. Serum alpha-fetoprotein levels in patients who were MVI-positive were higher than those in patients who were MVI-negative. Lower serum hepatitis B DNA levels were found in patients who were MVI-negative. The incidence of MVI was significantly higher in the cohort with DNA that was positive for hepatitis B, especially in the middle-high level hepatitis B DNA group. The absence of MVI was more likely to be observed in the cohort with DNA that was negative for hepatitis B.

Radiomics model establishment

The heatmaps of the model for selecting features in the training samples are shown in *Figure 3*. After univariate logistic regression, 24 features ($P < 0.05$) were retained. The remaining 8 features were selected to establish a predictive model using LASSO regression (*Figure 4*). The 8 features were as follows: original_shape_elongation, wavelet-HLH_firstorder_Mean, wavelet-LLH_glcm_ClusterShade, wavelet-LLL_glcm_Imc2, wavelet-LHL_glszm_GrayLevelNonUniformity, wavelet-HLH_glcm_MCC, wavelet-LLL_glcm_Imc1, and wavelet-HLH_glcm_Imc1 [Feature naming rules: image type (original image/transformed image)_feature type (shape/texture)_

feature name. For the explanation of various radiological features, please refer to the website: <https://pyradiomics.readthedocs.io/en/latest/features.html#>. The box map of the distribution of each feature contained in the MVI-negative and MVI-positive population is shown in *Figure 5*.

Test of the radiomics model

The AUC, accuracy, specificity, sensitivity, and positive and negative predictive values of the model for predicting MVI in training and test cohorts are presented in *Table 3*; in the training cohort, these values were 0.867, 72.7%, 84.2%, 64.7%, 72.7%, and 78.6%, respectively, while in the test cohort, they were 0.820, 75%, 70.6%, 73.3%, 75%, and 68.8%, respectively. The AUC in our model (*Figure 6*) was more than 0.8, which was close to or higher than that in many complex radiomics studies of MVI (17,18)

The calibration curves displayed good consistency in both the training and test cohorts for MVI prediction using the model (*Figure 7*). The radiomics scores of the logistic model in the training and test cohorts are shown in the bar chart in *Figure 8*. These findings indicated that the MVI-positive group scored higher than did the MVI-negative group.

After extracting the features of the lesion image using AK software, we selected 8 key features as mentioned

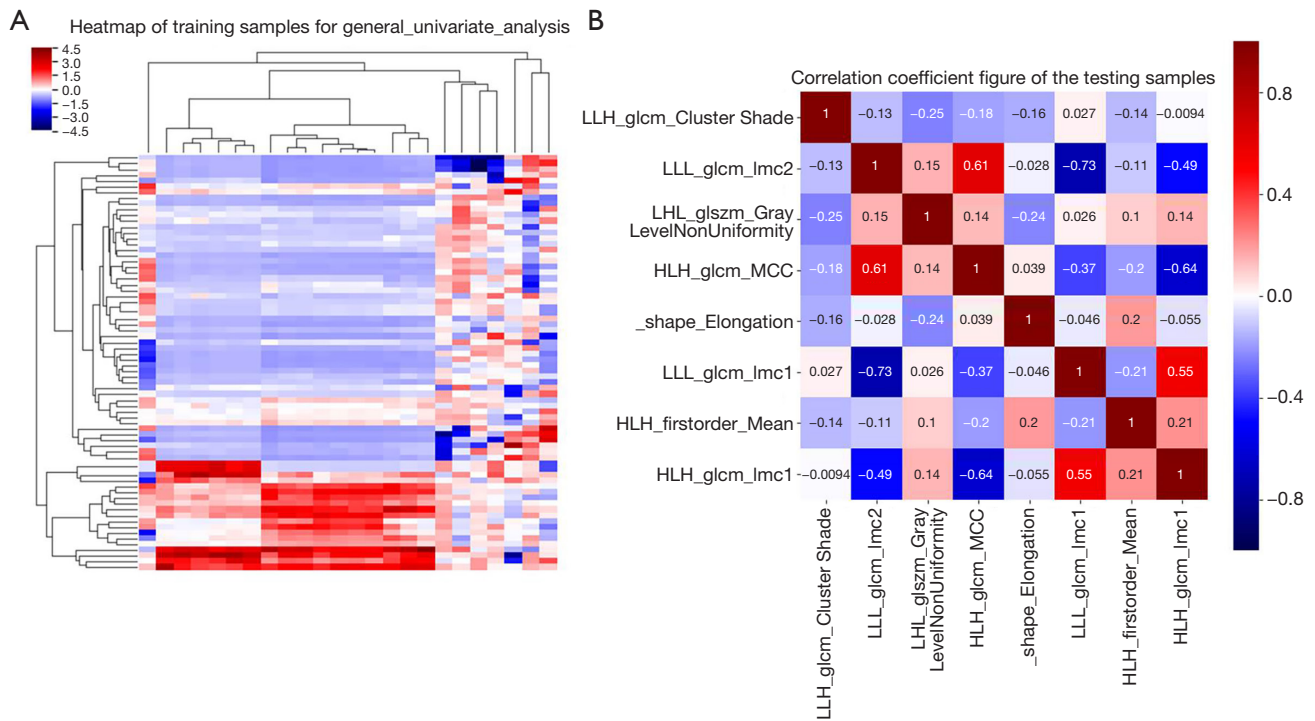

Figure 3 Heatmaps. (A) A heatmap depicting the correlation coefficients matrix of 24 features in the training cohort. Unsupervised clustering analysis was used. Red represents a positive correlation, and blue represents a negative correlation. (B) A heatmap depicting the correlation coefficients matrix of 10 selected features in the test cohort. Red represents a positive correlation, and blue represents a negative correlation. LLH, low low high; LLL, low low low; LHL, low high low; HLH, high low high.

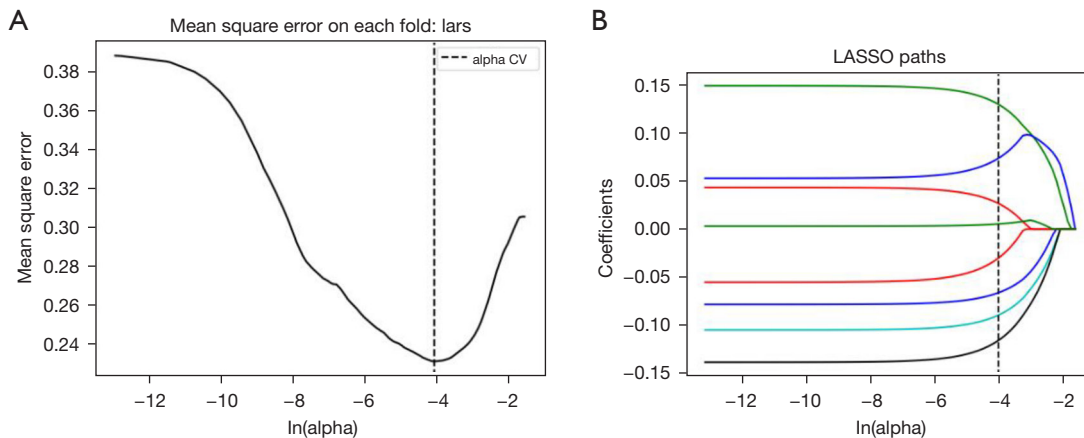

Figure 4 Dimensionality reduction of features using LASSO regression. (A) MSE was estimated using a 10-fold cross-test. The vertical axis represents the MSE of the model, and the horizontal axis represents the logarithmic value of parameter α of the model. LASSO regression determines the optimal parameter α according to the minimum MSE. The vertical dashed line represents the optimal value of α . (B) By compressing the regression coefficients of the insignificant variables to zero, the LASSO regression constructs a penalty function using the optimal parameters. The number of intersections between the vertical dashed line and the curve represents the number of features in the LASSO regression, and the corresponding ordinate represents the magnitude of the coefficient for each variable. CV, cross variation; LASSO, least absolute shrinkage and selection operator; MSE, mean squared error.

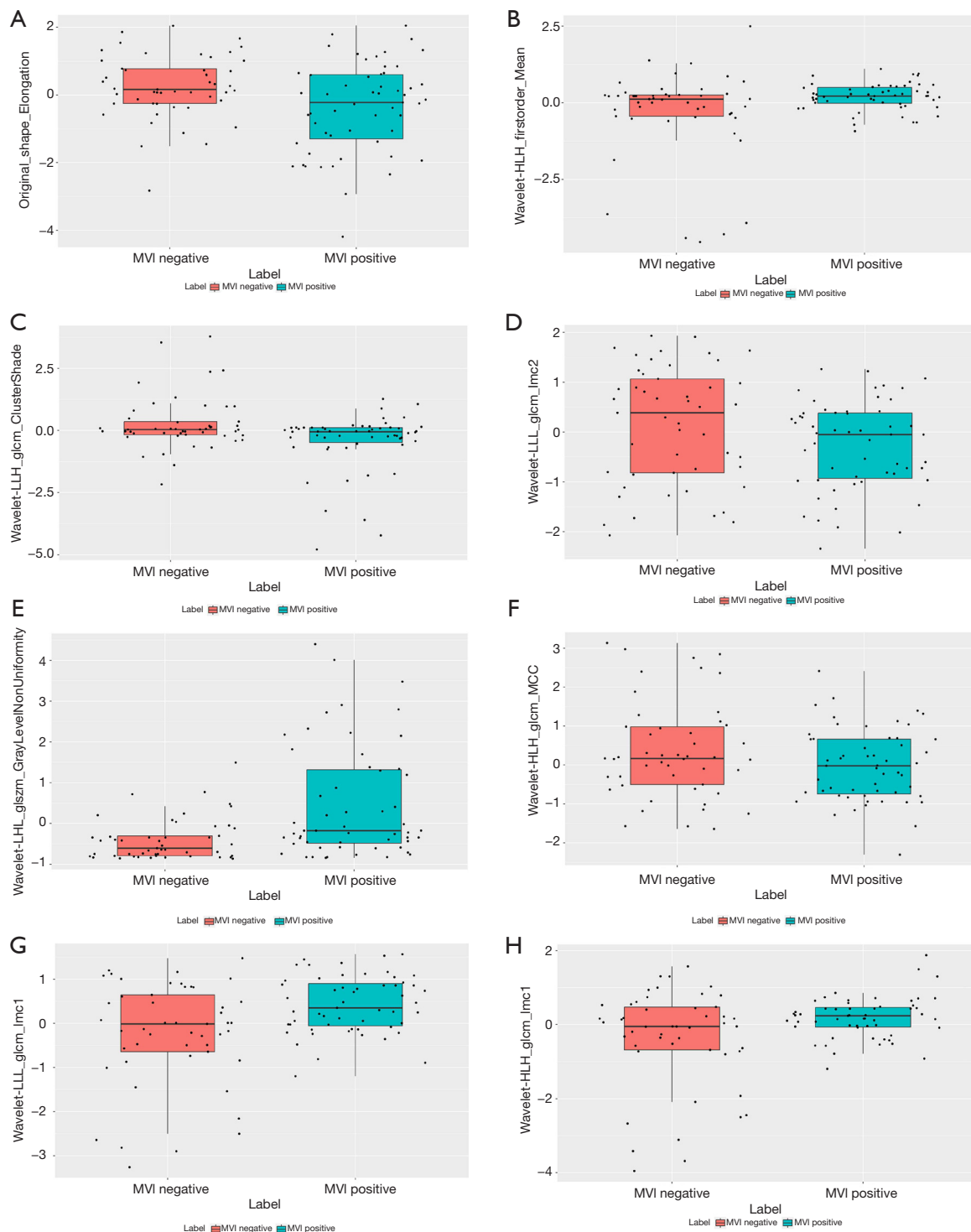

Figure 5 The box map of the distribution of 8 features contained in the MVI-negative and MVI-positive population. (A) Original_shape_ elongation; (B) wavelet-HLH_firstorder_Mean; (C) wavelet-LLH_glcm_ClusterShade; (D) wavelet-LLL_glcm_Imc2; (E) wavelet-LHL_ glszm_GrayLevelNonUniformity; (F) wavelet-HLH_glcm_MCC; (G) wavelet-LLL_glcm_Imc1; (H) wavelet-HLH_glcm_Imc1 [Feature naming rules: image type (original image/transformed image)_feature type (shape/texture)_feature name. For the explanation of various radiological features, please refer to the website: <https://pyradiomics.readthedocs.io/en/latest/features.html#>]. HLH, high low high; LLH, low low high; LLL, low low low; LHL, low high low; MVI, microvascular invasion.

Table 3 AUC, accuracy, sensitivity, specificity, positive predictive value, and negative predictive value of the training and test cohort

Group	AUC (95% CI)	Accuracy (%)	Sensitivity (%)	Specificity (%)	Positive predictive value (%)	Negative predictive value (%)
Training cohort	0.867 (0.789–0.946)	72.7	84.2	64.7	72.7	78.6
Test cohort	0.820 (0.670–0.969)	75	70.6	73.3	75	68.8

AUC, area under the curve; CI, confidence interval.

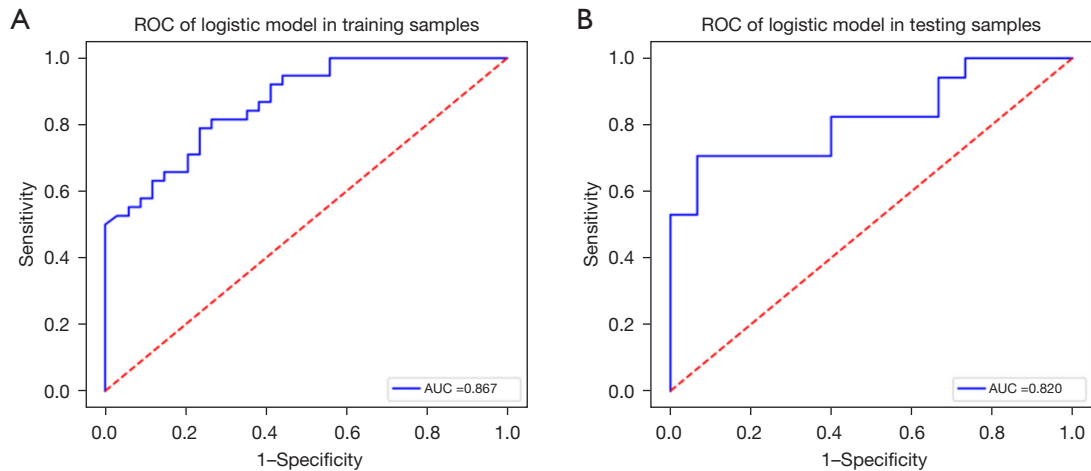

Figure 6 The ROC curves of the radiomic signature model to predict MVI in the training and test cohorts. (A) The ROC curve of the radiomic signature model in the training cohort. (B) The ROC curve of the radiomic signature model in the test cohort. AUC, area under the curve; ROC, receiver operating characteristic; MVI, microvascular invasion.

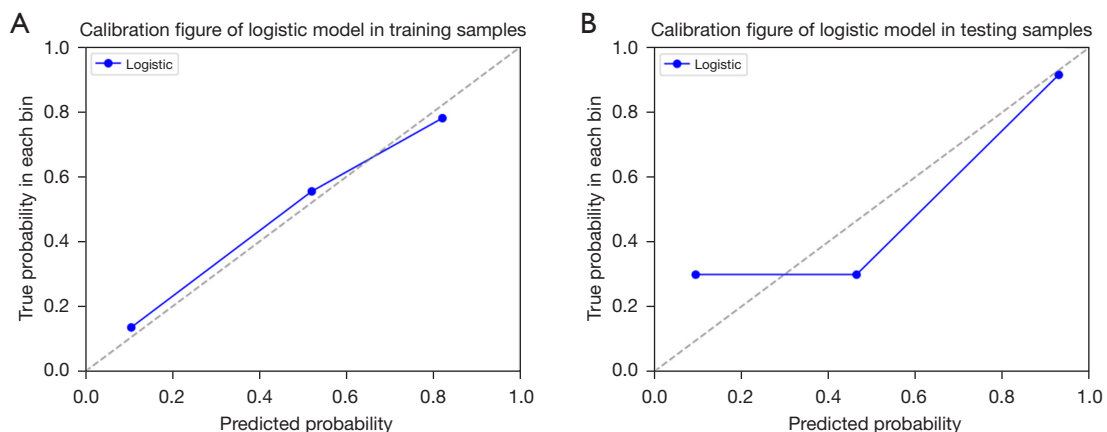

Figure 7 Calibration curves of the radiomic signature model in the training and test cohorts. (A) The calibration curve of the radiomic signature model in the training cohort; (B) the calibration curve of the radiomic signature model in the test cohort. The gray dotted line represents a perfect prediction using an ideal model with a deviation of 0, and the blue dot line represents the model's predictive performance. The closer the blue dot line is to the gray dotted line the closer the prediction probability of the model is to the actual probability.

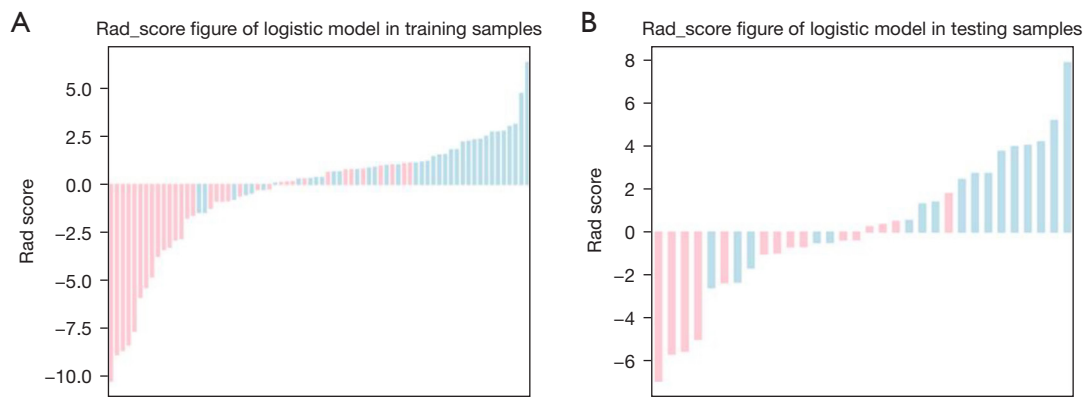

Figure 8 Radiomics scores for each patient in the training and test cohorts. (A) The radiomics score for each patient in the training cohort; (B) the radiomics score for each patient in the test cohort. Light blue bars indicate scores for patients who were MVI-positive. Pink bars indicate scores for patients who were MVI-negative. Rad, radiomics; MVI, microvascular invasion.

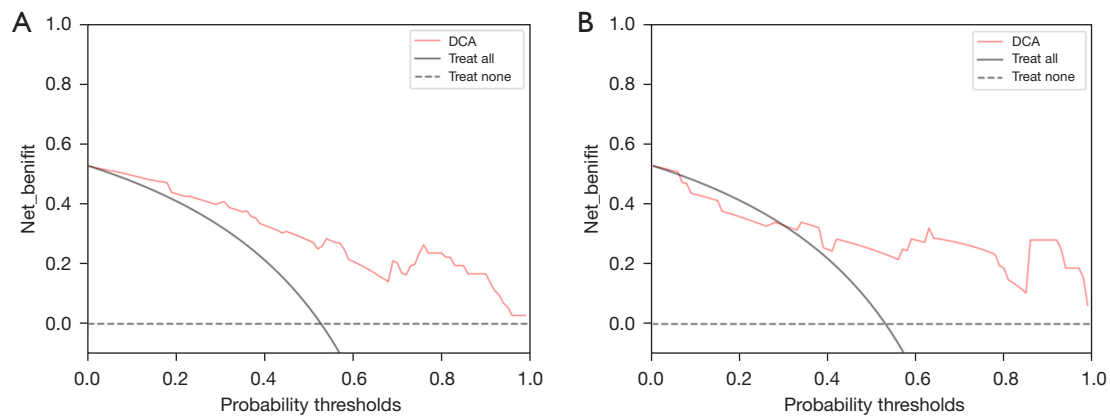

Figure 9 DCA for the radiomics model in the training and test cohorts. (A) Decision curve analysis for the radiomics model in the training cohort; (B) decision curve analysis for the radiomics model in the test cohort. The y-axis measures the net benefit. The pink line represents the radiomics nomogram. The x-axis measures p_t (threshold probability), where the expected benefit of treatment is equal to the expected benefit of avoiding treatment. The broken line represents the assumption that all patients have MVI. The black line represents the assumption that no patient has MVI. The decision curve shows that if the threshold probability of a patient in the training cohort is 4%, the prediction of MVI using the radiomics nomogram in our study adds more advantages than the treatment of all patient regimens or non-treatment regimens, and the threshold probability of patients in the verification cohort is more than 30%. DCA, decision curve analysis; MVI, microvascular invasion.

above, and running this model, we established a predictive model which could predict the presence of MVI in the lesions. The decision curve showed that if the threshold probability of a patient in the training cohort was 4%, the prediction of MVI using the radiomics nomogram in our study added more advantages than did the treatment of all patient regimens or non-treatment regimens. The threshold probability of patients in the verification cohort was more

than 30% (Figure 9).

Discussion

In this study, we established a radiomics model to predict preoperative MVI using radiomic features from T2WI. In contrast to the existing complex multi-sequence and multifactor model studies, the single-sequence radiomics

model in our study obtained good performance in MVI prediction. The AUC was more than 0.80, and the correction curve showed that the MVI predicted using the model was in good agreement with the pathological results in the training and test cohorts. The main reason that the AUC in our model was higher than 80%, which was close to or higher than that in many complex radiomics studies on MVI (17,18), might be due to the model stability and data repeatability. This finding may be attributable to two main factors. First, it was difficult to guarantee consistency in each patient when checked, and the VOI was manually delineated for each layer in the tumor region. Manual extraction of imaging features has the disadvantage of large deviation, low sensitivity, and poor generalization ability. Deep learning-based techniques for automatic segmentation and radiomic analysis, such as rigorous workflow, manual/semiautomatic lesion annotation, inadequate feature criteria, and multicenter validation, are being analyzed to address limitations, (19). Massive and high-quality medical image data is the basis of deep learning technology that can achieve accurate image diagnosis. However, due to the limitations of imaging equipment and acquisition time, these techniques will inevitably be affected by noise, artifacts, and other factors in the process of medical imaging (19,20). The more sequences that are included, the more unstable the data (14,15,18), which leads to poorer model repeatability. Simple radiomic studies may yield better and more stable results. Second, the accurate discrimination of lesion boundaries is more conducive to radiomics research. T2WI sequence images show very high resolution, and the signal difference between the surrounding normal liver parenchyma and tumor tissue in T2WI was more obvious than in other plain scan sequences. Other sequences, such as DCE-MRI and DWI, show poorer resolution. The objectivity, accuracy, and repeatability of DCE-MRI radiomics are also questionable due to individual differences in circulation. The stability of the diffusion-weighted sequences is relatively poor, with a lack of repeatability. The VOI in our study included all tumor slices on T2WI, which made the features more representative and stable than those on 2-dimensional VOI (17). Furthermore, radiomics studies have the advantages of high repeatability, stable calculation, indefatigability, and freedom from subjective interference (21-23). Our study was based on single-sequence radiomics, and the model is expected to be more stable and repeatable.

In our study, 8 quantitative radiological features associated with MVI in HCC were extracted. Among these

8 features, 6 were matrix-based features (wavelet-LLH_glcm_ClusterShade, wavelet-LLL_glcm_Imc2, wavelet-LHL_glszm_GrayLevelNonUniformity, wavelet-HLH_glcm_MCC, wavelet-LLL_glcm_Imc1, and wavelet-HLH_glcm_Imc1), and 2 were histogram-based features (original_shape_Elongation and wavelet-HLH_firstorder_Mean). The first-order feature describes the characteristics of the voxel intensity distribution in the region of interest (ROI) (24). It is interesting to note that the feature original_shape_Elongation may be associated with the MVI in HCC. The larger the elongation of the tumor, the more apparent the MVI is, which may be associated with the growth pattern of the tumor (25). Matrix-based features or texture features are second-order statistics used to describe tumor heterogeneity. Highly malignant tumors may exhibit greater heterogeneity and obvious intercellular differences, manifesting as diverse gray scales and mixed signals within the tumor.

High-grade HCC tends to be associated with MVI, which is more prone to necrosis, resulting in a more uneven signal. Therefore, we speculate that the radiological features of MVI-negative HCC are more uniform than those of MVI-positive HCC. Biological functional similarity may affect the similarities of micropathological and subsequent radiological features, which was suggested in our study as a valuable predictor of MVI.

This study did not include tumor margin tissue and intratumoral necrosis, cystic degeneration, or hemorrhage in the radiomics analysis because inclusion of non-tumor parenchyma information would interfere with the model's effect on tumor parenchyma.

The prediction model in this study was well validated in the test group. It is reasonable to believe that the single-sequence T2WI radiological features of the tumor area are sufficient for predicting MVI before surgery.

Limitations

This was a preliminary study, and there were some limitations. First, we adopted a retrospective design with potential bias, and we excluded some specific cases from the study through the exclusion criteria. Second, the sample size of this study was limited, and our test and training cohorts came from the same center, which may restrict the generalizability of our research results to other centers. Therefore, multicenter research with a larger sample size is needed. Third, the correlation analysis between VOI

on MRI and the actual location of MVI in histological specimens was not carried out. Furthermore, there were limitations in pathological sampling and diagnosis, and it is possible that cases that were MVI-positive were not identified. Fourth, it was difficult to avoid differences in the image signal uniformity caused by patient factors. Finally, manual segmentation was used to extract features in our study, which might have affected the accuracy of some features. 3D manual segmentation of tumors is time-consuming, so it is necessary to develop a reliable and repeatable automatic segmentation method.

Conclusions

The radiomic model developed in this study showed high sensitivity, specificity, and accuracy in predicting MVI in both the training and test cohorts. Our results demonstrate that using a single-sequence T2WI-based radiomic model, as an alternative to a complex multi-sequence radiomic model, can also predict MVI without increasing the scanning time or complicating the machine configuration. Moreover, the nomogram developed in this study may be helpful for predicting the individualization of MVI before surgery and assisting clinicians in making preoperative decisions. It is worth exploring its scientific value in tumor lesion grading and prognosis.

Acknowledgments

We would like to thank Editage (www.editage.cn) for English language editing.

Funding: The study was supported by the Foshan 14th Five-Year Plan Key Discipline Foundation (No. FSGSP145036) and the 2021 Medical Science and Technology Research Fund of Guangdong Province (No. B2021393).

Footnote

Reporting Checklist: The authors have completed the TRIPOD reporting checklist. Available at <https://qims.amegroups.com/article/view/10.21037/qims-22-1011/rc>

Conflicts of Interest: All authors have completed the ICMJE uniform disclosure form (available at <https://qims.amegroups.com/article/view/10.21037/qims-22-1011/coif>). A GE Healthcare machine was used to complete the patient examination, and the AK software from the same

company was used to complete the data extraction. The radiomics model was built by YL, who reports being full-time employee of GE Healthcare during the completion of the study. The other authors have no conflicts of interest to declare.

Ethical Statement: The authors are accountable for all aspects of the work in ensuring that questions related to the accuracy or integrity of any part of the work are appropriately investigated and resolved. The study was conducted in accordance with the Declaration of Helsinki (as revised in 2013) and was approved by the institutional ethics committee of West China Hospital. Individual consent for this retrospective analysis was waived.

Open Access Statement: This is an Open Access article distributed in accordance with the Creative Commons Attribution-NonCommercial-NoDerivs 4.0 International License (CC BY-NC-ND 4.0), which permits the non-commercial replication and distribution of the article with the strict proviso that no changes or edits are made and the original work is properly cited (including links to both the formal publication through the relevant DOI and the license). See: <https://creativecommons.org/licenses/by-nc-nd/4.0/>.

References

1. Flores YN, Datta GD, Yang L, Corona E, Devineni D, Glenn BA, Bastani R, May FP. Disparities in Hepatocellular Carcinoma Incidence, Stage, and Survival: A Large Population-Based Study. *Cancer Epidemiol Biomarkers Prev* 2021;30:1193-9.
2. Wang S, Sun H, Xie Z, Li J, Hong G, Li D, Mallampati S, Zhou X, Zhou C, Zhang H, Cheng Z, Shan H, Ma H. Improved survival of patients with hepatocellular carcinoma and disparities by age, race, and socioeconomic status by decade, 1983-2012. *Oncotarget* 2016;7:59820-33.
3. Guarino M, Cucchetti A, Pontillo G, Farinati F, Benevento F, Rapaccini GL, et al. Pattern of macrovascular invasion in hepatocellular carcinoma. *Eur J Clin Invest* 2021;51:e13542.
4. Costentin CE, Ferrone CR, Arellano RS, Ganguli S, Hong TS, Zhu AX. Hepatocellular Carcinoma with Macrovascular Invasion: Defining the Optimal Treatment Strategy. *Liver Cancer* 2017;6:360-74.

5. Peng Z, Chen S, Xiao H, Wang Y, Li J, Mei J, Chen Z, Zhou Q, Feng S, Chen M, Qian G, Peng S, Kuang M. Microvascular Invasion as a Predictor of Response to Treatment with Sorafenib and Transarterial Chemoembolization for Recurrent Intermediate-Stage Hepatocellular Carcinoma. *Radiology* 2019;292:237-47.
6. Yang J, Liang H, Hu K, Xiong Z, Cao M, Zhong Z, Yao Z, Deng M. The effects of several postoperative adjuvant therapies for hepatocellular carcinoma patients with microvascular invasion after curative resection: a systematic review and meta-analysis. *Cancer Cell Int* 2021;21:92.
7. Lafaro K, Grandhi MS, Herman JM, Pawlik TM. The importance of surgical margins in primary malignancies of the liver. *J Surg Oncol* 2016;113:296-303.
8. Avanzo M, Wei L, Stancanello J, Vallières M, Rao A, Morin O, Mattonen SA, El Naqa I. Machine and deep learning methods for radiomics. *Med Phys* 2020;47:e185-202.
9. Sung YS, Park B, Park HJ, Lee SS. Radiomics and deep learning in liver diseases. *J Gastroenterol Hepatol* 2021;36:561-8.
10. Sanduleanu S, Woodruff HC, de Jong EEC, van Timmeren JE, Jochems A, Dubois L, Lambin P. Tracking tumor biology with radiomics: A systematic review utilizing a radiomics quality score. *Radiother Oncol* 2018;127:349-60.
11. Chaudhary K, Poirion OB, Lu L, Garmire LX. Deep Learning-Based Multi-Omics Integration Robustly Predicts Survival in Liver Cancer. *Clin Cancer Res* 2018;24:1248-59.
12. Li L, Wu C, Huang Y, Chen J, Ye D, Su Z. Radiomics for the Preoperative Evaluation of Microvascular Invasion in Hepatocellular Carcinoma: A Meta-Analysis. *Front Oncol* 2022;12:831996.
13. Zhang X, Ruan S, Xiao W, Shao J, Tian W, Liu W, Zhang Z, Wan D, Huang J, Huang Q, Yang Y, Yang H, Ding Y, Liang W, Bai X, Liang T. Contrast-enhanced CT radiomics for preoperative evaluation of microvascular invasion in hepatocellular carcinoma: A two-center study. *Clin Transl Med* 2020;10:e111.
14. Wakabayashi T, Ouhmich F, Gonzalez-Cabrera C, Felli E, Saviano A, Agnus V, Savadjiev P, Baumert TF, Pessaux P, Marescaux J, Gallix B. Radiomics in hepatocellular carcinoma: a quantitative review. *Hepatol Int* 2019;13:546-59.
15. Xue C, Yuan J, Lo GG, Chang ATY, Poon DMC, Wong OL, Zhou Y, Chu WCW. Radiomics feature reliability assessed by intraclass correlation coefficient: a systematic review. *Quant Imaging Med Surg* 2021;11:4431-60.
16. Bureau of Medical Administration, National Health Commission of the People's Republic of China. Standardization for diagnosis and treatment of hepatocellular carcinoma (2022 edition). *Zhonghua Gan Zang Bing Za Zhi* 2022;30:367-88.
17. Zhang R, Xu L, Wen X, Zhang J, Yang P, Zhang L, Xue X, Wang X, Huang Q, Guo C, Shi Y, Niu T, Chen F. A nomogram based on bi-regional radiomics features from multimodal magnetic resonance imaging for preoperative prediction of microvascular invasion in hepatocellular carcinoma. *Quant Imaging Med Surg* 2019;9:1503-15.
18. Dai H, Lu M, Huang B, Tang M, Pang T, Liao B, Cai H, Huang M, Zhou Y, Chen X, Ding H, Feng ST. Considerable effects of imaging sequences, feature extraction, feature selection, and classifiers on radiomics-based prediction of microvascular invasion in hepatocellular carcinoma using magnetic resonance imaging. *Quant Imaging Med Surg* 2021;11:1836-53.
19. Zhang X, Zhang Y, Zhang G, Qiu X, Tan W, Yin X, Liao L. Deep Learning With Radiomics for Disease Diagnosis and Treatment: Challenges and Potential. *Front Oncol* 2022;12:773840.
20. Cao C, Liu F, Tan H, Song D, Shu W, Li W, Zhou Y, Bo X, Xie Z. Deep Learning and Its Applications in Biomedicine. *Genomics Proteomics Bioinformatics* 2018;16:17-32.
21. Lundsgaard Hansen M, Fallentin E, Axelsen T, Lauridsen C, Norling R, Svendsen LB, Nielsen MB. Interobserver and Intraobserver Reproducibility with Volume Dynamic Contrast Enhanced Computed Tomography (DCE-CT) in Gastroesophageal Junction Cancer. *Diagnostics (Basel)* 2016.
22. Gillies RJ, Kinahan PE, Hricak H. Radiomics: Images Are More than Pictures, They Are Data. *Radiology* 2016;278:563-77.
23. Aerts HJ, Velazquez ER, Leijenaar RT, Parmar C, Grossmann P, Carvalho S, Bussink J, Monshouwer R, Haibe-Kains B, Rietveld D, Hoebers F, Rietbergen MM, Leemans CR, Dekker A, Quackenbush J, Gillies RJ, Lambin P. Decoding tumour phenotype by noninvasive imaging using a quantitative radiomics approach. *Nat Commun* 2014;5:4006.
24. Feng ST, Jia Y, Liao B, Huang B, Zhou Q, Li X, Wei K, Chen L, Li B, Wang W, Chen S, He X, Wang H, Peng

S, Chen ZB, Tang M, Chen Z, Hou Y, Peng Z, Kuang M. Preoperative prediction of microvascular invasion in hepatocellular cancer: a radiomics model using Gd-EOB-DTPA-enhanced MRI. *Eur Radiol* 2019;29:4648-59.

25. Renzulli M, Brocchi S, Cucchetti A, Mazzotti F, Mosconi C, Sportoletti C, Brandi G, Pinna AD, Golfieri R. Can Current Preoperative Imaging Be Used to Detect Microvascular Invasion of Hepatocellular Carcinoma? *Radiology* 2016;279:432-42.

Cite this article as: Liu J, Cheng D, Liao Y, Luo C, Lei Q, Zhang X, Wang L, Wen Z, Gao M. Development of a magnetic resonance imaging-derived radiomics model to predict microvascular invasion in patients with hepatocellular carcinoma. *Quant Imaging Med Surg* 2023;13(6):3948-3961. doi: 10.21037/qims-22-1011