

# Treatment of advanced intrahepatic cholangiocarcinoma with sintilimab combined with tegafur-gimeracil-oteracil potassium capsules (S-1): a case report

Jin Liu<sup>1</sup>, Chunying Wang<sup>2</sup>, Lei Cao<sup>1</sup>, Shimeng Li<sup>1</sup>

<sup>1</sup>Department of Oncology, Suqian First People's Hospital, Suqian 223800, China; <sup>2</sup>Department of Radiotherapy, Jingjiang People's Hospital, Jingjiang 214500, China

Correspondence to: Shimeng Li. Suqian First People's Hospital, Suqian 223800, China. Email: lsmlds932153260@163.com.

**Abstract:** Advanced intrahepatic cholangiocarcinoma (ICC) is a highly challenging malignancy characterized by rapid progression and poor prognosis. Although programmed cell death-1/programmed cell death-1 (PD-1/PD-L1) inhibitors licensed abroad have achieved certain effectiveness in treating various tumors, few studies have investigated the efficacies of these drugs on advanced ICC. Here, we describe a 63-year-old female patient with stage IV ICC involving the porta hepatis, retroperitoneal lymph nodes, and left adrenal gland, along with right femur metastasis. She suffered from lower back pain that had affected her sleep. A pathological fracture of her right femur was detected. Multiple lymph node metastases were found in the left adrenal glands, porta hepatis, and retroperitoneum. She failed the first- and second-line chemotherapies. After 6 cycles of combined therapy with sintilimab injection (PD-1) and tegafur-gimeracil-oteracil potassium capsules (S-1), the patient's condition gradually improved and finally achieved partial remission (PR). The patient's pain score decreased, and her quality of life was significantly improved. The third-line treatment was efficacious and significantly improved survival. We can therefore speculate that PD-1 plays an important role in the treatment of advanced ICC and can benefit patients with similar conditions.

**Keywords:** Intrahepatic cholangiocarcinoma (ICC); sintilimab; tegafur-gimeracil-oteracil potassium capsules; chemotherapy

Submitted Dec 05, 2019. Accepted for publication Mar 02, 2020. doi: 10.21037/apm.2020.03.14 View this article at: http://dx.doi.org/10.21037/apm.2020.03.14

# Introduction

Intrahepatic cholangiocarcinoma (ICC) is a highly malignant disease characterized by insidious onset, rapid progression, no opportunity for radical resection, and poor prognosis (1,2). For inoperable advanced ICC, sintilimab injection [programmed cell death-1 (PD-1)] combined with chemotherapy may have significant treatment potential. In this article we describe the application of PD-1 in treating a patient with advanced ICC. The efficacy and toxicities were similar to those reported in the Opdivo and Keytruda studies. Partial remission (PR) was achieved, along with a decreased pain score and significantly improved quality of life. It is hoped that such drugs can bring new hope to patients with similar tumors.

## **Case presentation**

The patient was a 63-year-old woman with a body mass index (BMI) of 18.36. Her main symptom was lower back pain that affected sleep, and this discomfort had lasted for about 1 month. The patient had a history of hypertension for 6 months, which was treated with nifedipine extendedrelease tablets 30 mg td. She denied any history of coronary heart disease or diabetes. Also, she had no history of infectious disease such as hepatitis or tuberculosis, no history of blood transfusion or food/drug allergy, and no

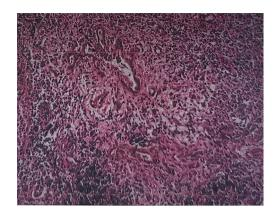

**Figure 1** Pathology of lymph node metastatic adenocarcinoma on July 23, 2018 (H & E staining, ×400).

history of smoking or alcoholism. There was also no family history of genetic disease.

In February 2018, the patient began to experience abdominal cramps after eating, and the condition gradually worsened. On July 15, 2018, magnetic resonance imaging (MRI) of the upper abdomen showed that the intrahepatic bile ducts (especially the left intrahepatic bile duct) were dilated and the bile duct wall at the porta hepatis was thickened; multiple enlarged lymph nodes were seen in the hilar region and retroperitoneum. On July 16, 2018, laparoscopic lymph node biopsy was performed in our center. On July 23, 2018, pathology revealed metastatic adenocarcinoma in the lymph nodes, and the primary lesion was searched through the biliary system (Figure 1). After 2 consultations in the Department of Pathology of Jiangsu Cancer Hospital and the Bayi Hospital of the People's Liberation Army, a diagnosis of ICC was confirmed. On July 28, 2018, immunohistochemical pathology showed the following tumor cell composition: (No. 12P lymph nodes) KI-67 (60% +), TTF-1 (-), CEA (3+), CDX2 (+), CK20 (-), CK7 (3+), NapsinA (-), Villin (3+), CK8/18 (3+), CK19 (3+), ER (-), PR (-), CA125 (+), PAX8 (-), CK-pan (3+), and WT-1 (-). She received gemcitabine + oxaliplatin (GEMOX) chemotherapy for 4 cycles from August 30, 2018 to October 31, 2018, and then her condition was evaluated by computed tomography (CT) on November 11, 2018. She received paclitaxel (with albumin) injection for 4 cycles from November 24, 2018 to January 10, 2019; on January 23, 2019, a second CT scan was performed, during which THE right femoral metastasis was found. However, since the patient had poor physical status, she could not endure the radiotherapy for metastases in the retroperitoneal lymph

### Liu et al. Sintilimab is effective for intrahepatic cholangiocarcinoma

nodes and left adrenal glands; instead, she only received low-dose oral chemotherapy with tegafur-gimeraciloteracil potassium capsules (S-1) 20 mg qd. On February 5, 2019, the patient fell while walking and suffered from a pathological fracture of the right femur. On February 11, 2019, she underwent open reduction and internal fixation (ORIF) of the right femoral shaft fracture; as a result, the monotherapy with S-1 was terminated.

The patient was transferred from the Department of Orthopedics to our department on March 12, 2019, during which she had an Eastern Cooperative Oncology Group (ECOG) score of 3 points and a Numeric Rating Scale (NRS) pain score of 5 points. Physical examination showed that there was an 8-cm surgical scar on the skin of the right lower extremity, which healed well. Her abdomen was soft, with mild tenderness in the left upper abdomen. On March 13, 2019, the serum level of CA19-9 was up to 2,262.00 U/mL (the reference range is less than 39 U/mL). CT on March 13, 2019, revealed the presence of ICC, which was accompanied by metastases in the small omentum and retroperitoneal lymph nodes. The intrahepatic bile ducts were dilated, while the intrahepatic bile duct walls at the porta hepatis were thickened; multiple masses were found in the hilar region and retroperitoneum and involved the head of the pancreas; the tumors were surrounded by adjacent blood vessels, with the largest area 6.5 cm × 9.7 cm in size. A hypodense shadow about 1.5 cm  $\times$  2.5 cm in size was found in the right posterior hepatic lobe. The tumor also invaded the left adrenal gland. The right femur changed after surgery (Figure 2A).

The diagnoses included the following: (I) stage IV ICC (involving the porta hepatis, retroperitoneal lymph nodes, and left adrenal gland, with right femur metastasis); (II) tumor-associated pathological fracture (after internal fixation of the right femur); and (III) hypertension (grade 2, highly dangerous).

The patient had previously received 2 different chemotherapy regimens, gemcitabine + platinum and paclitaxel, but these failed. According to the version 1.2019 of the National Comprehensive Cancer Network (NCCN) for cholangiocarcinoma, a fluorouracil-based treatment protocol was proposed. The patient had multiple metastatic lesions and high tumor mutational burden (TMB); however, she could not tolerate high-intensity chemoradiotherapy due to her poor physical status. Therefore, a tailored treatment plan with fewer side effects was needed. Comprehensive examinations revealed that the patient had no contraindications to chemotherapy or immunotherapy.

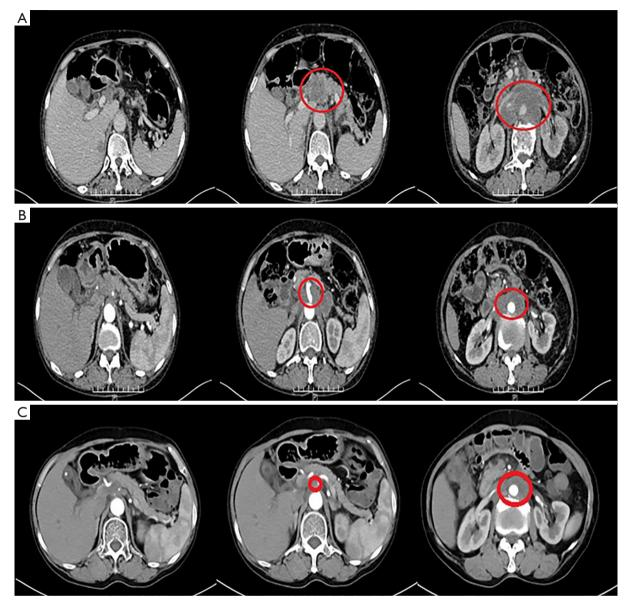

**Figure 2** CT at the first visit showed the intrahepatic bile ducts were dilated; multiple masses were seen in the hilar region and retroperitoneum that had also affected the head of pancreas, where the tumor was surrounded by adjacent vessels, with the largest being about 6.5 cm  $\times$  9.7 cm in size. A hypodense shadow about 1.5 cm  $\times$  2.5 cm in size was found in the right posterior hepatic lobe (A); after 3 cycles of treatment (9 weeks), the intrahepatic bile duct dilatation was significantly relieved, and the largest area with multiple mass shadows in the porta hepatis and retroperitoneum decreased to approximately 3.7 cm  $\times$  5.9 cm. The hypodense shadow in the right posterior hepatic lobe decreased to about 1.3 cm  $\times$  2.2 cm (B); PR was achieved. After another 3 cycles of treatment (9 weeks), the intrahepatic bile duct was no longer dilatated, and the largest area with multiple mass shadows in the porta hepatis and retroperitoneum decreased to about 1.3 cm  $\times$  2.2 cm (B); PR was achieved. After another 3 cycles of treatment (9 weeks), the intrahepatic bile duct was no longer dilatated, and the largest area with multiple mass shadows in the porta hepatis and retroperitoneum decreased to about 1.3 cm  $\times$  2.2 cm was found in the right posterior hepatic lobe.

On March 13, April 8, and April 28 of 2019, the patient was administered with S-1 50 mg po bid x d1-14 q3w plus PD-1 200 mg d1 q3w for 3 cycles. CT on May 16, 2019 showed that the intrahepatic bile ducts were dilated and the

bile duct wall at the porta hepatis was thickened; multiple masses were seen in the hilar region and retroperitoneum that had also affected the head of pancreas, where the tumor was surrounded by adjacent vessels, with the largest area

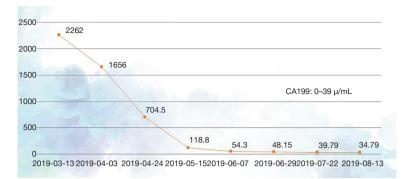

Figure 3 Serum CA19-9 in the patient decreased from 2,262 U/mL on March 13, 2019 to 34.79 U/mL on August 13, 2019 (normal range of CA19-9: 0-39 U/mL).

being about 3.7 cm × 5.9 cm in size. A hypodense shadow sized about 1.3 cm  $\times$  2.2 cm was found in the right posterior hepatic lobe, which was smaller than the primary lesion and the lymph node metastases. It was assessed that the disease had reached PR (Figure 2B). The patient had an ECOG score of 2 points on May 15, 2019, and she still had dull pain in the upper abdomen and lower back, which did not affect sleep. Her NRS pain score decreased to 2 points. The dose of oral analgesic drug oxycodone extended-release tablets was reduced to 20 mg po q12h. The 4th, 5th, and 6th cycles of the treatment plan were implemented on May 18, June 6, and July 1 in 2019, and a CT scan performed on July 23, 2019 revealed that the intrahepatic bile ducts were dilated and the bile duct wall at the porta hepatis was thickened; multiple masses were seen in the hilar region and retroperitoneum that had affected the head of pancreas, where the tumor was surrounded by adjacent vessels, with the largest ones being about  $3.0 \text{ cm} \times 4.7 \text{ cm}$  in size. A hypodense shadow 1.3 cm  $\times$  2.2 cm in size was found in the right posterior hepatic lobe, which was smaller than the primary lesion and the lymph node metastases. Again, it was assessed that the disease had reached PR (Figure 2C). On August 17, 2019, both the ECOG score and the NRS pain score were 0 for the patient, and the supply of painkiller was discontinued. During the 1st, 2nd, and 3rd treatment cycles on March 1, April 4, and April 28 of 2019, the serum level of tumor marker CA19-9 gradually decreased (2,262.00 U/mL on March 13, 1,656.00 U/mL on April 3, 704.5 U/mL on April 24, and 118.8 U/mL on May 15, 2019) (Figure 3). The 4th, 5th, and 6th cycles of the treatment plan were implemented on May 18, June 8, and July 1 in 2019, respectively, during which the serum level of CA19-9 continued to decrease (54.3 U/mL on June 7, 48.15 U/mL on June 29, 39.79 U/mL on July 22, 39.79 U/mL on July

22, and 34.79 U/mL on August 13, 2019) (*Figure 3*). After a total of 6 cycles of the combined treatment with TS-1 and PD-1, the imaging-assessable lesions continued to shrink, reaching the level of PR, and both the ECOG score and the NRS score dropped to 0 points. The patient's quality of life was significantly improved and remained stable.

The treatments were well tolerated, and no obvious adverse reactions occurred. The patient is still following the current treatment protocol and has the opportunity to receive radiotherapy for the hilar area, retroperitoneal mass, and left adrenal gland.

## Concomitant therapies and antecedent

On March 12, 2019, the patient had dull pain in the upper abdomen and lower back, with an NRS pain score of 5 points, which was treated by oral oxycodone extendedrelease tablets 30 mg po q12h and celecoxib 100 mg po q12h. The pain was alleviated after the treatment. On May 15, 2019, the NRS score decreased to 2 points, and the oral pain medication was changed to oxycodone extendedrelease tablets 20 mg po q12h. On August 17, 2019, the patient has no pain (the NRS score was 0), and the analgesic treatment was discontinued. The patient had a right femur metastasis, which was treated with zoledronic acid 5 mg ivgtt q3w to inhibit bone destruction. The hypertension was managed with nifedipine extended-release tablets 30 mg pd.

#### Discussion

ICC is a malignant tumor arising from the peripheral biliary system (including the second-order bile ducts). It accounts for 5% to 30% of primary liver cancer and 5% of the biliary epithelial malignancies, with poorly identified

etiologies (3,4). As a rare malignancy, ICC has no specific clinical manifestations and responds poorly to radiotherapy and chemotherapy. Its prognosis is extremely poor (5). The median survival of non-surgical patients is only 9 months, which may be explained by the presence of intrahepatic or extrahepatic metastasis in most patients when the disease is confirmed. Systemic chemotherapy is only used as a palliative treatment for patients with advanced ICC. Currently, the commonly used chemotherapy drugs for ICC include gemcitabine, 5-fluorouracil, capecitabine, cisplatin, oxaliplatin, and pirarubicin (6-8). In our current case, the patient had poor physical status and refused to receive radiotherapy, and thus chemotherapy was the only option. However, the value of chemotherapy in inoperable ICC is still unclear. Since ICC is poorly differentiated and has poor response to chemotherapy, the effectiveness of chemotherapy is typically low for ICC (9). Studies have shown that gemcitabine was effective in treating malignant biliary tract tumors (10), and the median survival of bile duct cancer treated with gemcitabine + cisplatin reached 11.7 months (11). TS-1 contains tegafur, a prodrug of 5-fluorouracil (5-FU). At the Cancer Radiotherapy Center of the University of Tsukuba, Japan, a 78-year-old male ICC patient with stage IIIC  $(T_3N1M_0)$  ICC received proton beam therapy + oral TS-1 chemotherapy, and his tumor gradually disappeared and reached complete remission (12). In our current case, the patient had previously failed a GEMOX regimen and albumin/taxane chemotherapy. The only chemotherapeutic drug available for her was fluorouracil. Therefore, local treatment and multiple forms of combined treatment are important strategies for improving quality of life and prolonging survival in patients with inoperable advanced ICC. PD-1/programmed cell death1 ligand-1 (PD-L1) inhibitors have gradually been used to treat a variety of malignant tumors.

PD-1/PD-L1 are immune checkpoints that downregulate T cell immune activity and participate in the immune escape of malignant tumor cells (13). In the tumor microenvironment, the PD-1/PD-L1 signaling pathway is abnormally expressed and the immune balance tends to be immunosuppressed, leading to tumor immune escape; as a result, the massive proliferation and differentiate of malignant cells eventually leads to oncogenesis (14). PD-1/ PD-L1 inhibitors marketed abroad have achieved certain effectiveness in the treatment of various tumors. The PD-1/ PD-L1 inhibitor atezolizumab has been licensed in the United States for non-small cell lung cancer (NSCLC) patients who have failed chemotherapy and targeted therapies. According to the ongoing KEYNOTE-028 trial, the long-term survival rate of SCLC patients treated with PD-1/PD-L1 inhibitor pemnrolizumab (Keytruda) alone reached 33.3% (15). In a study performed by Doi et al., 23 patients with advanced esophageal squamous cell carcinoma and lower esophageal adenocarcinoma received treatment with pembrolizumab, a highly selective humanized monoclonal antibody acting against PD-1, and the overall response rate (ORR) was 23% (n=5); the best response was stable disease in 18% (n=4) of cases and progressive disease in 59% (n=13) of cases (16). Nivolumab (Opdivo) can be used for the treatment of liver cancer (17), gastric cancer (18), metastatic NSCLC (19), and other indications such as unresectable or metastatic melanomas, melanoma requiring adjuvant therapy, renal cell carcinoma, head and neck squamous cell carcinoma, urothelial carcinoma, and metastatic DNA mismatch repair-deficient/ microsatellite instability-high (dMMR/MSI-H) colorectal cancer. Sintilimab is a fully human anti-PD-1 antibody used for the immunotherapy of tumors. Similar to the PD-1 inhibitors (e.g., nivolumab and pembrolizumab) that have been marketed abroad, sintilimab is also an immunoglobulin G4 monoclonal antibody. The main adverse reactions of sintilimab include fatigue, diarrhea, pneumonia, dyspnea, and infusion reactions, which can be tolerated by most patients.

CA19-9 is a mucin-type glycoprotein that is mainly used in the diagnosis and monitoring of malignant GI tumors such as pancreatic cancer, bile duct carcinoma, and liver cancer (20). Liao *et al.* (21) found that AFP and CA19-9 were effective serum markers for ICC; CA19-9, in particular, demonstrated a high diagnostic value in patients with low AFP expression. A recent study revealed that a change of CA19-9 level was closely associated with lymph node metastasis and the recurrence of tumors, and was an independent predictor of prognosis for ICC patients (22). CA19-9 monitoring is helpful for learning the control of tumors and predicting the prognosis in ICC patients.

In our current case, the patient had a large tumor burden and poor physical status before the initiation of treatment, along with an ECOG score of 3 points and an NRS cancer pain score of 5 points. The patient refused to receive radiotherapy and high-intensity multi-drug chemotherapy and insisted that she could only tolerate single-drug chemotherapy. She also requested tumor immunotherapy. After 6 consecutive cycles of treatment with PD-1 combined with S-1, the patient's physical status was improved, with an alleviation of pain and a significantly improved quality of life. Thus, she received the opportunity for subsequent radiotherapy, and the treatment during this period was successful. Although this is a single case, despite its rarity, the possibility that PD-1 may effectively fight against advanced ICC cannot be discounted. Therefore, the efficacy of PD-1 combined with chemotherapy in treating similar patients warrants further investigation. It is believed that tumor immunotherapy will benefit more tumor patients as more knowledge is gained from new clinical trials and more progress in new technologies is made.

# Acknowledgements

We thank Professor Xinyu Xu from Jiangsu Cancer Hospital for helping confirm the patient's histological diagnosis. Also, we would like to thank Dr. Feng Xu from the Department of Radiology, the First People's Hospital of Suqian City, for evaluating the imaging results. *Funding*: None.

# Footnote

*Conflicts of Interest:* All authors have completed the ICMJE uniform disclosure form and declare: The authors have no conflicts of interest to declare.

*Ethical Statement*: The authors are accountable for all aspects of the work in ensuring that questions related to the accuracy or integrity of any part of the work are appropriately investigated and resolved. Written informed consent was obtained from the patient for publication of this manuscript and any accompanying images.

*Open Access Statement:* This is an Open Access article distributed in accordance with the Creative Commons Attribution-NonCommercial-NoDerivs 4.0 International License (CC BY-NC-ND 4.0), which permits the non-commercial replication and distribution of the article with the strict proviso that no changes or edits are made and the original work is properly cited (including links to both the formal publication through the relevant DOI and the license). See: https://creativecommons.org/licenses/by-nc-nd/4.0/.

# References

- Razumilava N, Gores GJ. Cholangiocarcinoma. Lancet 2014;383:2168-79.
- 2. Esnaola NF, Meyer JE, Karachristos A, et al. Evaluation

and management of intrahepatic and extrahepatic cholangiocarcinoma. Cancer 2016;122:1349-69.

- Wang Z, Tang H, Yuan J, et al. The expression and clinicopathological significance of CD56, CDX2, and LRP16 in intrahepatic cholangiocarcinoma. Transl Cancer Res 2018;7:1036-43.
- Welzel TM, Mellemkjaer L, Gloria G, et al. Risk factors for intrahepatic cholangiocarcinoma in a low-risk population: a nationwide case-control study. Int J Cancer 2007;120:638-41.
- Ding Y, Sun Z, You W, et al. Lymphoepithelioma-like intrahepatic cholangiocarcinoma with Epstein-Barr virus infection: report of a rare case. Ann Transl Med 2019;7:497.
- Lassen U, Jensen LH, Sorensen M, et al. A Phase I-II dose escalation study of fixed-dose rate gemcitabine, oxaliplatin and capecitabine every two weeks in advanced cholangiocarcinomas. Acta Oncol 2011;50:448-54.
- Leong E, Chen WW, Ng E, et al. Outcomes from combined chemoradiotherapy in unresectable and locally advanced resected cholangiocarcinoma. J Gastrointest Cancer 2012;43:50-5.
- Valle J, Wasan H, Palmer DH, et al. Cisplatin plus gemcitabine versus gemcitabine for biliary tract cancer. N Engl J Med 2010;362:1273-81.
- Kajanti M. Pyrhonen S. Epirubicin-sequential methotrexate-5 fluorouracil.1eucovorin treatment in advanced cancer of the extrahepatic biliary system. A phase II study. Am J Clin Oncol 1994;17:223-6.
- Kim YI, Park JW, Kim BH, et al. Outcomes of concurrent chemoradiotherapy versus chemotherapy alone for advanced-stage unresectable intrahepatic cholangiocarcinoma. Radiat Oncol 2013;8:292.
- Valle J, Wasan H, Palmer DH, et al. Cisplatin plus gemcitabine versus gemcitabine for biliary tract cancer. N Engl J Med 2010;362:1273-81.
- Ohkawa A, Mizumoto M, Ishikawa H, et al. Proton beam therapy for unresectable intrahepatic cholangiocarcinoma. J Gastroenterol Hepatol 2015;30:957-63.
- Berger KN. PU JJ. PD-1 pathway and its clinical application: A 20 year journey after discovery of the complete human PD-1 gene. Gene 2018;638:20-5.
- 14. Murphy K, Travers P, Walport M. Janeway's immunobiology. 8th. Beijing: Garland Science, 2011:685.
- Ott PA, Elez E, Hiret S, et al. Pembrolizumab in patients with extensive-stage small-cell lung cancer:results from the phase Ib KEYNOTE-028 study. J Clin Oncol 2017;35:3823-9.

#### Annals of Palliative Medicine, Vol 9, No 2 March 2020

- Doi T, Piha-Paul SA, Jalal SI, et al. Pembrolizumab (MK-3475) for patients with advanced esophageal carcinoma: preliminary results from KEYNOTE-028. J Clin Oncol 2015;33:abstr 4010.
- Ishida Y, Agata Y, Shibahara K, et al. Induced expression of PD-1, a novel member of the immunolobin gene superfamily, upon programmed cell-death. EMBO J 1992;11:3887-95.
- Trojan J, Sarrazin C. Complete response of hepatocellular carcinoma in a patient with end-stage liver disease treated with nivolumab: wishful thinking or possible? Am J Gastroenterol 2016;111:1208.
- Gao BB, Li DQ. Research progress and prospect of PD-1/ PD-L1 in non-small cell lung cancer. J Clin Pathol Res

**Cite this article as:** Liu J, Wang C, Cao L, Li S. Treatment of advanced intrahepatic cholangiocarcinoma with sintilimab combined with tegafur-gimeracil-oteracil potassium capsules (S-1): a case report. Ann Palliat Med 2020;9(2):497-503. doi: 10.21037/apm.2020.03.14

2015,35:1189.

- Wang SX, Guo H, Guo JB. Diagnostic value of multislice CT combined with the detection of tumor markers to intrahepatic mass-forming type cholangiocarcinoma. Journal of Chinese Practical Diagnosis and Therapy 2017;32:43-7.
- Liao DM. Analysis of clinical value of CRP, AFP combined CEA and CA19-9 detection for diagnosis of liver disease. Modern Preventive Medicine 2012;39:741-2;744.
- 22. Wang CZ, Sima H, Yang N, et al. Predictive factors for lymph node metastasis in patients with intrahepatic cholangiocellular carcinoma. Shanghai Medical Journal 2014;37:511-5;547.