Gastric metastasis of bilateral breast cancer

Omar Jmour¹, Asma Belaïd¹, Fahmi Mghirbi², Khalil Béhi², Raoudha Doghri³, Farouk Benna¹

¹Department of Radiation Oncology, ²Department of Medical Oncology, ³Department of Pathology, Salah Azaiez Institute, Faculty of Medicine of Tunis, Tunis El Manar University, Tunis, Tunisia

Correspondence to: Omar Jmour. Department of Radiation Oncology, Salah Azaiez Institute, Boulevard 9 Avril, 1006 Tunis, Tunisia. Email: jmour.omar@gmail.com.

Abstract: Breast cancer is the most common malignancy in women. The most frequent metastatic sites are lung, bone, liver and brain. On the other hand, gastric metastases are rare. Synchronous bilateral breast cancer (SBBC) occurs rarely. Lobular carcinoma is the histological type most often associated with bilateral breast carcinomas and gastric metastases. We made a retrospective study including four patients followed in the Salah Azaiez Institute, for a bilateral breast cancer with gastric metastases. We analyzed the epidemiological, anatomoclinical and therapeutic particularities of this rare entity. Symptoms were unspecific. The diagnosis of gastric metastasis of the SBBC was confirmed by a histopathological examination of an endoscopic biopsy. The median age was 46.2 years (range, 36–51 years) and the median time until the gastric involvement was 19 months (range, 0–41 months). None of patients had a surgical treatment for the gastric location. All Patients received at least one line of chemotherapy and radiotherapy. Median survival following the detection of gastric involvement was 22 months (range, 1–56 months). Gastric metastases from breast cancer are rare and frequently associated with other distant metastasis. Symptoms are unspecific and endoscopy may not be contributive. Therefore, gastric involvement is underestimated. Lobular infiltrating carcinoma (LIC) is the most histological type incriminated in its occurrence. The supply of immunohistochemistry is crucial to distinguish between primary or metastatic gastric cancer.

Keywords: Breast cancer; gastric metastasis; therapy

Submitted Jun 14, 2016. Accepted for publication Aug 24, 2016. doi: 10.21037/jgo.2016.10.03

View this article at: http://dx.doi.org/ 10.21037/jgo.2016.10.03

Introduction

Breast cancer is the most common malignancy in women. Its most frequent metastatic sites are lung, bone, liver and brain. Metastasis to gastrointestinal tract is rare but when it happens, the stomach is one of the most frequent sites. The synchronous bilateral breast cancer (SBBC) occurs rarely. Its incidence is estimated to 1% to 3% of all cases of breast cancer. Lobular breast cancer, which represents 4% to 10% of all breast cancer, is more often associated with SBBC and with gastric metastases than other histological types (1-4). To distinguish between primary gastric cancer and gastric metastasis of breast cancer is crucial since the differences in further management.

This study aims to analyze the epidemiological, anatomoclinical and therapeutic particularities of this rare entity.

Patients and methods

In this retrospective study, we reviewed the medical records of four patients diagnosed as having gastric metastases from bilateral synchronous breast cancer, treated in the Salah Azaiez Institute from 2000 to 2010. It was considered as SBBC, the occurrence of carcinoma in the two breasts at diagnosis with no time lag. The diagnosis of gastric metastasis of the SBBC was confirmed by a histopathological examination of an endoscopic biopsy. The following information were recorded: age, stage, histological type, grade, hormone receptor status, HER-2/neu status, Ki-67 expression by immunohistochemistry, previous therapies, presenting symptoms, presence of other metastatic sites, endoscopic findings and time lag between the diagnosis of the primary cancer and the gastric metastasis. Treatment and outcome were also analyzed.

Table 1 Characteristics of primary bilateral synchronous breast cancer

Case	Age (years)	Right breast					Left breast				
		Stage T	Histology	SBR	RH	HER-2	Stage T	Histology	SBR	RH	HER-2
1	51	Т3	Mixed*	II	Positive	_	T3	Mixed*	II	Positive	_
2	47	T4d	LIC	_	Positive	-	T4d	LIC	_	Positive	0
3	51	T1	DIC	II	Positive	_	T4b	DIC	II	Positive	_
4	36	Tx	LIC	I	Positive	0	Tx	LIC	1	Positive	0

^{*,} DIC + LIC. LIC, lobular infiltrating carcinoma; DIC, ductal infiltrating carcinoma.

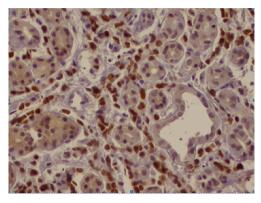

Figure 1 Gastric mucosae infiltrated by lobular invasive carcinoma: hormone receptor-positive (40x). The staining method was by immunohistochemistry.

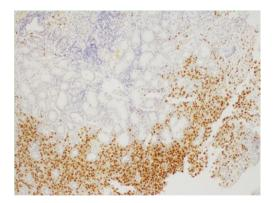

Figure 2 Gastric mucosae infiltrated by ductal infiltrant carcinoma: hormone receptor-positive (20×). The staining method was by immunohistochemistry.

Overall survival (OS) was defined as the time from the date of diagnosis of gastric metastasis until the date of death from any cause. Surviving patients were censored at the date of last follow up. Kaplan-Meier curves were used to calculate the median OS.

Results

The patient characteristics are shown in Table 1. In one patient, gastric metastasis has been discovered in the initial evaluation, whereas in three patients, it appeared during the course of the disease. Gastric involvement was the only metastatic site in one case. The median age was 46.2 years (range, 36-51 years) and the median time until the gastric involvement was 19 months (range, 0-41 months). Treatment of primary breast cancer consisted on radical mastectomy with lymph node dissection for three patients. Two patients had lobular infiltrant carcinoma (Figure 1), another patient had mixed histology with either intraductular or lobular carcinomas and the last case had a ductal infiltrant carcinoma (Figure 2). Lymph nodes invasion was found in all cases. All patients had positive hormone receptors (hormone receptors to estrogen and/or progesteron expressed in at least 10% of tumoral cells). HER-2/neu was performed in only two cases with a negative status (score =0). All patients with gastric metastases presented nonspecific gastrointestinal symptoms such as nausea, vomiting and abdominal pain. For all cases, a gastric endoscopy was undergone at clinical presumption. Endoscopic macroscopic findings were linitis gastric in two cases and gastric ulceration in the other ones. All gastric metastases had been confirmed by a histopathological examination of an endoscopic biopsy. Immunohistochemistry on gastric samples concluded on the positivity of hormonal receptors on all cases. HER-2/neu status was explored in only two cases and it was negative. Cytokeratin 7 and 20 were assessed in two cases: CK-7 was positive in the two patients and CK-20 in only one (Table 2). None patient had a surgical treatment for the gastric location. All patients received at least one line of chemotherapy and radiotherapy.

Table 2 Characteristics of the gastric metastasis

Case	Interval* (months)	CK-7	CK-20	RH	Her-2
1	41	_	_	Positive	_
2	0	_	_	Positive	Negative
3	2	Positive	Positive	Positive	-
4	1	Positive	Negative	Positive	-

^{*,} time lag between the diagnosis of the primary cancer and the gastric metastases.

The median survival following the detection of gastric involvement was 22 months (range, 1–56 months).

Discussion

The number of women developing bilateral breast cancer is increasing due to the improvement in diagnosis and treatment modalities. However, the incidence doesn't exceed 10.2% in most series reported in the literature (5,6).

Bilateral breast cancers occurring simultaneously are called synchronous. In opposition, cancers involving each breast at different times are known as metachronous. The border between synchronous and metachronous bilateral breast cancer is still equivocal. While some clinicians consider a maximum interval of 6 months between the two cancers to classify them as synchronous, others go to a time lag of 1 year (7,8).

In our study, we defined SBBC as breast cancer occurring in both breasts simultaneously or as a second breast cancer developed within 6 months of the diagnosis of the first tumour. Actually, the four cases we reported previously had a simultaneous bilateral breast cancer. Implications of synchronous bilaterality on prognosis of breast cancer are not clear. Holm *et al.* meta-analysis (9), which included 17 retrospective series of SBBC concluded that simultaneous bilaterality is an independant negative prognostic factor. However, this meta-analysis lacked of power because of small sample size and limited statistical evaluation.

Lobular infiltrating carcinoma (LIC) represents up to 17% of bilateral breast cancers while it doesn't exceed 10% for all breast cancers. Several studies suggest that the risk to develop SBBC is more increased with LIC than with invasive ductal carcinoma (10,11).

Lobular infiltrating breast cancer is also known to specifically give rise to gastric metastasis (12,13). Indeed,

Borst and Ingold compared metastatic patterns of invasive lobular versus invasive ductal carcinoma of the breast (2). Among 2,605 cases of invasive lobular and invasive ductal breast carcinoma, only 359 (14%) had lobular carcinoma responsible on much higher metastatic rates notably on gastrointestinal tract than other histological subtypes. Besides, this study showed lobular carcinoma metastasizing more frequently to gynecologic organ and peritoneum-retroperitoneum (2). Also, Almubarak *et al.* series (14), which included 35 patients with gastric metastases of breast cancer, reported a LIC in 97% of patients. In our study, a lobular infiltrating compound was found in three cases.

Stomach is one of the most frequent gastrointestinal metastatic sites. In McLemore *et al.* study (1), including 12,001 patients with metastatic breast cancer, followed during 15 years, gastric involvement accounted for 28% of gastrointestinal tract's metastases.

Gastric metastasis is often a part of a disseminated disease. In fact, other metachronous or synchronous metastatic localisations can be found. Mubarak *et al.* (14) reported 65% of bone metastases, 57% of peritoneal carcinomatosis and 5% of hepatic localisation. In Taal *et al.* (4), metastases had been previously encountered in bone (48%), skin (7%), lung (3.7%), and other tissues (18%). In our study, metastasis to peritoneum was found in two cases, bone was involved in three cases and one patient had hepatic metastasis.

An endoscopic evaluation has to be done at any gastric symptom with a history of breast cancer. Endoscopic and radiological aspects are nonspecific. Linitis plastica is the most common finding on endoscopy. Nodules, ulceration or external compression can also be found (15), which joins the results of our study. Since endoscopy may not find abnormalities on half of the cases, gastric metastases may be underestimated. The distinction between primary gastric carcinoma and metastatic event must rely on detailed immunohistochemical analysis. CK7, GCDFP-15, carcinoembryonic (CEA), estrogen and progesterone receptors are usually positive on gastric metastases of breast cancer. CK20 is often expressed in gastrointestinal tract primary cancers while it's usually negative in breast cancers (16). CK7 in contrast is extensively expressed in 90% of breast carcinomas and its expression was also observed in 50-64% of primary gastric adenocarcinoma (17). In our study, hormone receptors were positive in all cases. Cytokeratin was evaluated in two cases, CK7 was constantly positive while CK20 was positive in only one. Breast cancer with gastric metastasis is a systemic disease associated with a poor prognosis. Treatment is based on chemotherapy and/or

hormonal therapy. Surgical gastric resection is reserved to patients with obstruction or bleeding or in case of a unique metastatic site.

In McLemore *et al.* series (1), surgical intervention haven't been found to improve significantly the survival (28 vs. 26 months). However, patients with exclusive metastases to the gastrointestinal tract who underwent palliative surgical resection tended to have a more prolonged median survival (44 vs. 9 months) but not statistically significant. In our observation, none of patients had a gastric surgery.

Hormone receptors status, prior treatment, presence of visceral crisis, age and performance status are choice criteria for systemic treatment. Three of the present cases received palliative anthracycline based regimens and one patient received hormonal therapy (tamoxifen). In our study, the median survival from the time of diagnosis of gastric metastases was 22 months, similar to those reported by McLemore *et al.* (1) (28 months) and Ayantunde *et al.* (18) (20 months). Moreover, in the series of Taal *et al.* (4), 22% of the patients survived more than 2 years, in ours survival exceeded 2 years in two patients.

Conclusions

Gastric metastases from breast cancer are rare and frequently associated with other distant metastasis. Symptoms are unspecific and endoscopy may not be contributive. Therefore, gastric involvement is underestimated. LIC is the most histological type incriminated in its occurrence. The supply of immunohistochemistry is crucial to distinguish between primary or metastatic gastric cancer.

Acknowledgements

None.

Footnote

Conflicts of Interest: The authors have no conflicts of interest to declare.

Informed Consent: According to Tunisian law, patient consent is not mandatory for retrospective studies.

References

 McLemore EC, Pockaj BA, Reynolds C, et al. Breast cancer: presentation and intervention in women with

- gastrointestinal metastasis and carcinomatosis. Ann Surg Oncol 2005;12:886-94.
- 2. Borst MJ, Ingold JA. Metastatic patterns of invasive lobular versus invasive ductal carcinoma of the breast. Surgery 1993;114:637-41; discussion 641-2.
- 3. Harris M, Howell A, Chrissohou M, et al. A comparison of the metastatic pattern of infiltrating lobular carcinoma and infiltrating duct carcinoma of the breast. Br J Cancer 1984;50:23-30.
- Taal BG, den Hartog Jager FC, Steinmetz R, et al. The spectrum of gastrointestinal metastases of breast carcinoma: I. Stomach. Gastrointest Endosc 1992;38:130-5.
- Chen Y, Thompson W, Semenciw R, et al. Epidemiology of contralateral breast cancer. Cancer Epidemiol Biomarkers Prev 1999;8:855-61.
- 6. Bernstein JL, Lapinski RH, Thakore SS, et al. The descriptive epidemiology of second primary breast cancer. Epidemiology 2003;14:552-8.
- 7. Hartman M, Czene K, Reilly M, et al. Incidence and prognosis of synchronous and metachronous bilateral breast cancer. J Clin Oncol 2007;25:4210-6.
- 8. Quan G, Pommier SJ, Pommier RF. Incidence and outcomes of contralateral breast cancers. Am J Surg 2008;195:645-50; discussion 650.
- 9. Holm M, Tjønneland A, Balslev E, et al. Prognosis of synchronous bilateral breast cancer: a review and meta-analysis of observational studies. Breast Cancer Res Treat 2014;146:461-75.
- Intra M, Rotmensz N, Viale G, et al. Clinicopathologic characteristics of 143 patients with synchronous bilateral invasive breast carcinomas treated in a single institution. Cancer 2004;101:905-12.
- 11. Arpino G, Bardou VJ, Clark GM, et al. Infiltrating lobular carcinoma of the breast: tumor characteristics and clinical outcome. Breast Cancer Res 2004;6:R149-56.
- Schwarz RE, Klimstra DS, Turnbull AD. Metastatic breast cancer masquerading as gastrointestinal primary. Am J Gastroenterol 1998;93:111-4.
- 13. Cormier WJ, Gaffey TA, Welch JM, et al. Linitis plastica caused by metastatic lobular carcinoma of the breast. Mayo Clin Proc 1980;55:747-53.
- Almubarak MM, Laé M, Cacheux W, et al. Gastric metastasis of breast cancer: a single centre retrospective study. Dig Liver Dis 2011;43:823-7.
- 15. Taal BG, Boot H, van Heerde P, et al. Primary non-Hodgkin lymphoma of the stomach: endoscopic pattern and prognosis in low versus high grade malignancy in relation to the MALT concept. Gut 1996;39:556-61.

E20

- 16. Tot T. The role of cytokeratins 20 and 7 and estrogen receptor analysis in separation of metastatic lobular carcinoma of the breast and metastatic signet ring cell carcinoma of the gastrointestinal tract. APMIS 2000;108:467-72.
- 17. O'Connell FP, Wang HH, Odze RD. Utility of immunohistochemistry in distinguishing primary

Cite this article as: Jmour O, Belaïd A, Mghirbi F, Béhi K, Doghri R, Benna F. Gastric metastasis of bilateral breast cancer. J Gastrointest Oncol 2017;8(1):E16-E20. doi: 10.21037/jgo.2016.10.03

Jmour et al. Gastric metastasis of bilateral breast cancer

- adenocarcinomas from metastatic breast carcinomas in the gastrointestinal tract. Arch Pathol Lab Med 2005;129:338-47.
- 18. Ayantunde AA, Agrawal A, Parsons SL, et al. Esophagogastric cancers secondary to a breast primary tumor do not require resection. World J Surg 2007;31:1597-601.