



# Standard and extended sleeve resections of the tracheobronchial tree

Servet Bölükbas<sup>1</sup>, Natalie Baldes<sup>1</sup>, Thomas Bergmann<sup>1</sup>, Michael Eberlein<sup>2</sup>, Safet Beqiri<sup>3</sup>

<sup>1</sup>Department of Thoracic Surgery, Kliniken Essen-Mitte, Essen, Germany; <sup>2</sup>Division of Pulmonary, Critical Care and Occupational Medicine, University of Iowa Hospitals and Clinics, Iowa City, USA; <sup>3</sup>Department of Thoracic Surgery, Kerckhoff-Klinik, Bad Nauheim, Germany

**Contributions:** (I) Conception and design: S Bölükbas; (II) Administrative support: S Bölükbas, N Baldes, T Bergmann; (III) Provision of study materials or patients: All authors; (IV) Collection and assembly of data: S Bölükbas, N Baldes; (V) Data analysis and interpretation: S Bölükbas, N Baldes; (VI) Manuscript writing: All authors; (VII) Final approval of manuscript: All authors.

**Correspondence to:** Servet Bölükbas, MD, PhD, FETCS, FCCP. Department of Thoracic Surgery, Kliniken Essen-Mitte, Henricistrasse 92, 45136 Essen, Germany. Email: dr.bolukbas@gmx.de.

**Abstract:** Anatomic resections with bronchial and/or vascular resections and reconstruction, so called sleeve resections were originally performed in patients with impaired cardio-pulmonary reserves. Nowadays, sleeve resections are established surgical procedures of first choice for tracheobronchial pathologies, whenever anatomically and oncologically feasible. Experienced thoracic surgeons have a broad surgical armamentarium to avoid a pneumonectomy and the morbidity and mortality associated with it. Sleeve resections are associated with better outcomes in all aspects. Thus, sleeve resection is not an alternative for pneumonectomy and vice versa. In this review article we set out to provide a contemporary overview on this topic.

**Keywords:** Sleeve lobectomy; pulmonary artery reconstruction (PA reconstruction); extended sleeve resection; tracheobronchial surgery

Submitted Feb 20, 2020. Accepted for publication Mar 21, 2020.

doi: 10.21037/jtd.2020.02.65

**View this article at:** <http://dx.doi.org/10.21037/jtd.2020.02.65>

## Introduction

Anatomic resections with bronchial and/or vascular resections and reconstruction, so called sleeve resections were originally performed in patients with impaired cardio-pulmonary reserves. This technique enabled the avoidance of pneumonectomy. Later on, it was realized that pneumonectomy represents a disease itself (1). Nowadays, lung-sparing procedures are the treatment of choice also in patients without impaired cardiopulmonary reserves and advanced nodal disease whenever technically possible (2). In this review article we set out to provide a contemporary overview on this topic.

## Definitions and types of sleeve resection

Standard sleeve resection is defined as a surgery to remove one lobe and a part of the main airway/bronchus. Afterwards, anastomosis is performed between the both

ends of the bronchi (*Figures 1,2A*). Sleeve resection can be defined as autotransplantation for salvage of the remaining healthy lung parenchyma. The same procedure can be also done at the level of the pulmonary artery (PA), defined as broncho-vascular sleeve resection or double sleeve resection. Common sleeve resections are shown in *Figure 2A,B,C,D,E,F,G,H*.

On this basis, extended sleeve resection is defined as a bronchoplastic procedure with resection more than a lobe in terms of additional wedge resections or segmentectomies at the remaining lobe(s) (3,4). According to Okada and Barthet, extended sleeve resections can be classified into four groups (5,6).

### Type A

Resection of the upper and middle lobes (with or without segment 6) and anastomosis between the right main and the



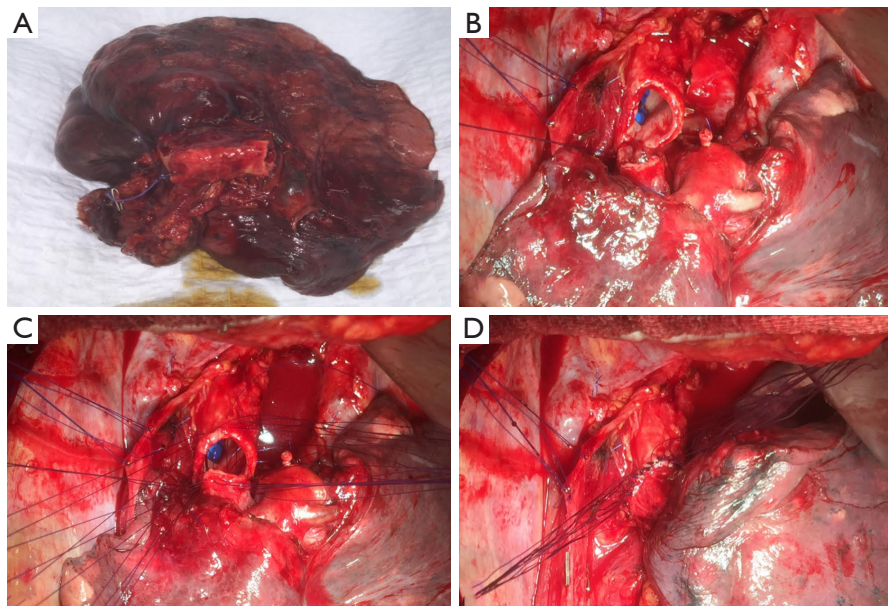

**Figure 1** Standard sleeve resection of the right upper lobe. (A) Specimen after right sleeve lobectomy of the upper lobe en-bloc resection of the V. azygos and complete lymph node package of the upper zone (positions 2 and 4). (B) Initial two stitches of the bronchial anastomosis between the proximal main bronchus and distant bronchus intermedius. (C) Further sutures are placed from posteriorly to anteriorly and the knots are placed extra luminary. The sutures are left untied until all sutures are placed correctly. (D) Completed edge-to-edge bronchial anastomosis between the proximal main bronchus and distant bronchus intermedius.

lower lobe bronchus (or basal segmental bronchus) (*Figure 2C*).

### *Type B*

Resection of the upper lobe and superior segment of the lower lobe and anastomosis between the left main and basal segmental bronchi (*Figures 2F,3*).

### *Type C*

Resection of the lingular segment and lower lobe as well as anastomosis between the left main and upper division bronchi.

### *Type D*

Resection of the middle and the lower lobe and anastomosis between the right main and superior bronchi (*Figure 2B*).

The authors propose another extended sleeve resection.

### *Type E*

En-bloc resection of the middle lobe and segment 6 as well

as anastomosis between the Bronchus intermedius and the basal segmental bronchus (*Figure 4*).

Vogt-Moykopf *et al.* described further possibilities for the salvage of lung parenchyma (7):

- ❖ Lobar transposition in terms of double sleeve upper bilobectomy with additional anastomosis of the inferior pulmonary vein to the place of the superior pulmonary vein.
- ❖ Pneumonectomy followed by ex situ sleeve resection and autotransplantation of lobe(s) or segment(s).

In some cases, isolated bronchial sleeve resections without the loss of lung parenchyma are indicated and feasible. The most common indication is a carcinoid tumor, but other malignant or benign tumors as well as trauma were also conceivable (8). The most common resections are as follows:

- ❖ Resection of the right main bronchus and end-to-end anastomosis between the distal trachea and the distal right main bronchus.
- ❖ Resection of the intermediate bronchus and end-to-end anastomosis.
- ❖ Resection of the left main bronchus and end-to-end anastomosis between the distal trachea and the distal



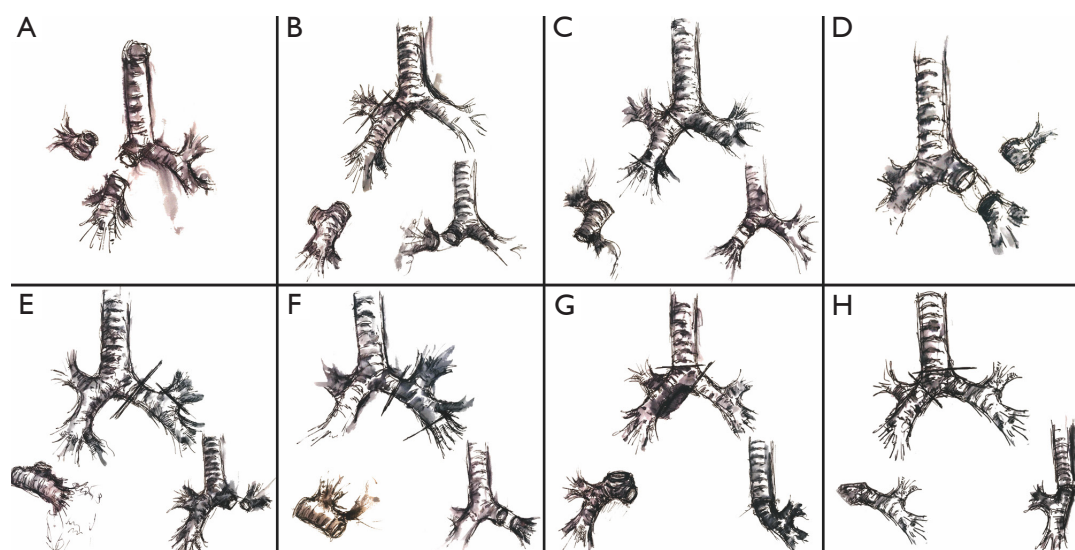

**Figure 2** Schematic representation of selected sleeve resections of the bronchus. (A) Right sleeve lobectomy of the upper lobe: Bronchial anastomosis between the proximal main bronchus and distant bronchus intermedius. (B) Right lower bilobectomy with Y-sleeve (extended sleeve resection type D): Bronchial anastomosis between the proximal main bronchus and upper lobe bronchus. (C,E) Extended sleeve type A: resection of the upper and middle lobes with segment 6 and anastomosis between the right main and the basal segmental bronchus. (D) Left sleeve lobectomy of the upper lobe: bronchial anastomosis between the proximal main bronchus and lower lobe bronchus. (E,C) Left Y-sleeve lobectomy of the lower lobe: bronchial anastomosis between the proximal main bronchus and upper lobe bronchus. (F) Extended sleeve type B: resection of the upper lobe and superior segment of the lower lobe and anastomosis between the left main bronchus and basal segmental bronchus. (G) Right sleeve pneumonectomy: anastomosis between the trachea and left main bronchus. (H) Left sleeve pneumonectomy: anastomosis between the trachea and right main bronchus.

left main bronchus.

However, there are many other possibilities for totally parenchyma-sparing bronchial sleeve resection (8).

Patients with centrally located limited disease lung cancer or other entities involving the carina can still be candidates for surgery. In these cases, the dissection of the distal trachea including the carina and reconstruction of the trachea and the main bronchus is necessary for a complete resection, so called sleeve pneumonectomy (*Figures 2G,H,5*). To avoid anastomotic tension, the limit of resection between the distal trachea and the main bronchus is considered to be 4 cm (9).

## Indications

Lung cancer or metastatic hilar lymph node involvement of the origin of the lobar bronchus and/or the PA are the most common indications for sleeve resections. It can also be necessary to perform a sleeve resection in case of pulmonary

metastases, benign tumors as well as traumatic ruptures or posttraumatic or inflammatory strictures (10,11).

## Preoperative assessment

All patients should undergo preoperative cardiopulmonary evaluation (12). Inhalative preoperative treatment might enhance pulmonary function and reduce postoperative pulmonary complications in patients with newly diagnosed COPD during the preoperative assessment (13). After pulmonary rehabilitation, more patients might be considered fit for surgery and thus being able to receive optimal oncological therapy for lung cancer. An oncological staging is also important for patients undergoing oncological resection (11).

A bronchoscopy should be performed by the surgeon to evaluate the precise location of the tumor. In the setting of multimodality treatment including surgery, the bronchoscopy should be performed before and

after neoadjuvant therapy, since a complete resection is important even if the tumor is no longer visible after neoadjuvant therapy. Special attention should be paid to patients with chronic use of steroids, patients with excessive dynamic airway collapse as well as neoadjuvant radiochemotherapy, since it might lead to impairment of anastomotic healing (14-16).

During the operation, maintaining adequate gas exchange is often quite demanding and close and effective cooperation between the anesthesiologist and the surgeon is necessary. Cross-field ventilation of the remaining bronchus as well as high-frequency jet ventilation can be used for oxygenation during the resection and reconstruction period (17). Extracorporeal membrane oxygenation (ECMO) has gained popularity in oncological airway surgery in recent years (18). However, the anesthetic considerations are reviewed elsewhere (19).

### Techniques of tracheo-bronchial resection and anastomosis

No irreversible steps should be taken before resectability is confirmed. Thus, full intraoperative evaluation of intra- and extraluminal growth of the tumor, full mobilization and dissection of the involved bronchi and the branches of the PA, as well as intraoperative bronchoscopy are an essential condition sine qua non. For any type of sleeve resection, complete lymphadenectomy and hilar dissection should be performed before the phases of resection and reconstruction in order to avoid any traction and damage on the anastomosis in the late period of the surgical procedure. A semicircular pericardiotomy and the mobilization of the hilum allows easy creation of tension-free anastomosis. Nonetheless, skeletalizing the bronchus and possible impairment of the bronchial blood supply should be avoided. Importantly, possible thermal damage to the vascularization should be avoided by not using electrocautery near the bronchus.

The authors prefer a knife for the inter-cartilaginous bronchial resection to obtain straight and well vascularized margins. However, other experts prefer an incision of the bronchus with a scalpel and completion of the bronchial resection with a scissor, especially in videothoracoscopic and robotic-assisted sleeve resections, respectively. Any rough edges or projecting cartilage should be trimmed. Intraoperative frozen section examination should be carried out to ensure tumor free margins.

The anastomosis is performed edge-to-edge and end-

to-end, respectively. The authors prefer interrupted 4-0 sutures (PDS, Ethicon Inc., Norderstedt, Germany) for the complete bronchial anastomoses. Other suture size and material might be used depending on the anastomoses to be performed and surgeons' preference. The sutures are placed around the cartilages at each side of the anastomosis, passing through the full thickness of the bronchial wall. At the beginning, two sutures are placed at the dorsal wall of the anastomosis and knotted (*Figure 1B*). Further sutures are placed from posteriorly to anteriorly and the knots are placed extra luminary. The sutures are left untied until all sutures are placed correctly (*Figure 1C*). At the end, the sutures are tied beginning from anterior to posterior where the first knots were done (*Figure 1D*) (11). Continuous suture is another possibility for the bronchial anastomosis, especially in minimally-invasive approach (20). On the other hand, some experts prefer continuous suture for the pars membranacea and interrupted sutures for the pars cartilaginea.

If there is great discrepancy between the sizes of the bronchi, various surgical techniques might help to resolve the problem of high-caliber mismatch, especially in extended sleeve resections (5,21,22):

- ❖ Telescope anastomosis (smaller distal bronchus is inserted into the larger proximal bronchus).
- ❖ Bronchial stump adaption (larger proximal bronchus is narrowed at the level of the pars membranacea).
- ❖ Oblique resection of the distal bronchus (in order to increase the circumference of the smaller distal bronchus).

### Techniques of protection of anastomosis

Bronchial anastomotic dehiscence has an incidence of 5-8.7% after sleeve lobectomy (6). Dehiscence represents one of the major and often lethal complications after bronchial sleeve resection due to possible erosion of the adjacent PA and massive hemorrhage. Therefore, some authors recommend the protection of the bronchial anastomosis site. Various tissue has been used for the protection (23):

- ❖ Intercostal pedicle flap;
- ❖ Pericardial pedicle flap;
- ❖ Pleural flap;
- ❖ Pericardial fat pad graft;
- ❖ Omentum;
- ❖ Thymic flap;
- ❖ Pedicled pericardiophrenic graft.



For all cases, the blood circulation of the used tissue has to be maintained and the thickness of the tissue has to be adequate not to compromise the adjacent PA. Contrary, there are advocates of unprotected bronchial anastomosis, even after induction treatment (2,24).

### Techniques of resection and reconstruction of the PA

Resection and reconstruction of the PA might be indicated whenever the tumor itself or lymph node metastases do not allow sufficient access to ligate the lobar and/or segmental arteries separately. Not rarely, bronchovascular sleeve resection of the upper lobe including a sleeve resection of the PA may become necessary because of the close anatomical relationship between the left PA and the left upper lobe bronchus (*Figure 1D*). The sleeve resection of the PA may also be required to prevent a kinking of the artery caused by the longitudinal length difference between the shortened bronchus and the artery (10,25). Isolated resection and reconstruction of the PA might be reliable technique to apply parenchyma-saving lung surgery.

Full control over the PA (intra- or extra-pericardially) should be obtained whenever resection and reconstruction of the PA seem to be necessary. The PA should be mobilized to its origin to accommodate an atraumatic clamp. The authors' preference is administration of Heparin i.v. (5,000 IU) prior to clamping the main PA. Other experts prefer lower dosage of heparin (1,500–2,000 IU) (26). The second clamp is placed distally to the planned resection of the PA to control back bleeding. We prefer the clamping of the pulmonary vein to have enough place for the planned procedure.

An overview of different techniques of resection and reconstruction of the PA are presented in *Table 1*. The simplest way for angioplasty is the tangential resection of the PA with direct suture (27). Occasionally, transversal suturing might be necessary to avoid stenosis and/or kinking of the PA. However, some authors consider direct suturing of the PA not as vascular reconstruction (28).

If the involved percentage of the vessel circumference is  $\geq 30\%$  and  $< 50\%$ , tangential resection and patch plasty represents the surgical techniques of choice. Circumferential sleeve resection and end-to-end anastomosis is carried out whenever the involved percentage of the vessel circumference is  $\geq 50\%$  and the resected longitudinal segment is short ( $< 2.5$  cm). Any size mismatch of the vessels can be accommodated by

oblique division of the smaller vessel or by incising along the lumen of the distal vessel. In case of longer distances, there are different possibilities to achieve tension-free vascular anastomosis: release of the pulmonary ligament, mobilization of the hilum, pericardiotomy and intrapericardial dissection, respectively (11). The authors prefer the division of the Botalli ligament to bridge the necessary distance. Whenever the distance can't be bridge with release maneuvers, prosthetic replacement of the PA with conduit might solve the problem (*Figure 3*). Different autologous and heterogenous as well as synthetic materials can be used for plasty and conduit as shown in *Table 1* (29–34).

Arterial reconstructions and anastomoses are usually performed using running sutures (5-0 Prolene, Ethicon Inc., Norderstedt, Germany). In Case of conduit reconstruction, proximal anastomosis should be completed first. Second anastomosis should be finished after size adjustment of the conduit. Of note, arterial anastomosis is performed upon completion of the bronchial anastomosis in event of required bronchovascular sleeve resection. The special role of postoperative anticoagulation after reconstruction of the PA is unclear. On one hand, there is a risk of bleeding. On the other hand, there is the risk of clotting and lung infarction at the PA reconstruction site. Therefore, some authors recommend low-dose heparinization during the hospitalization. Anyway, postoperative anticoagulation prophylaxis is required for the prevention of venous thromboembolism after lung cancer surgery for 4 weeks according to guidelines, irrespective of reconstruction of the PA (35).

### Postoperative management and complications

Due to interruption of parasympathic nerves and lymphatic vessels, sleeve resection is associated with hypersecretion of mucus and impaired mucociliary clearance (36). Before extubation, a bronchoscopy should be performed for endobronchial clearance as well as anastomosis inspection. However, the patients should be extubated following the operation. Depending on the extend of the resection, residual pleural space management might be important.

During the postoperative course, bronchoscopy should be performed in case of retention of secretions and to monitor the healing of the anastomosis (37). Anastomotic complications like necrosis, micro-fistula or dehiscence can be detected during bronchoscopy. After sleeve lobectomy, anastomotic dehiscence usually leads to a

**Table 1** Techniques of resection and reconstruction of the pulmonary artery

Involved percentage of the vessel circumference	Surgical technique
<30%	Tangential resection and reconstruction <ul style="list-style-type: none"> <li>Longitudinal direct suture of the PA (short longitudinal distance)</li> <li>Transversal direct suture of the PA (long longitudinal distance)</li> </ul>
≥30% and <50%	Tangential resection and patch plasty <ul style="list-style-type: none"> <li>Autologous material <ul style="list-style-type: none"> <li>Pulmonary vein</li> <li>Azygos vein</li> <li>Pericardium</li> </ul> </li> <li>Heterologous material <ul style="list-style-type: none"> <li>Porcine pericardium</li> <li>Bovine pericardium</li> <li>Cryo-preserved allograft (PA, aorta)</li> </ul> </li> <li>Synthetic material</li> </ul>
≥50% and short longitudinal segment (<2.5 cm)	Circumferential sleeve resection and end-to-end anastomosis
≥50% and long longitudinal segment (≥2.5 cm)	Circumferential sleeve resection and prosthetic replacement with conduit <ul style="list-style-type: none"> <li>Autologous material <ul style="list-style-type: none"> <li>Pulmonary vein</li> <li>Azygos vein</li> <li>Pericardium</li> </ul> </li> <li>Heterologous material <ul style="list-style-type: none"> <li>Porcine pericardium</li> <li>Bovine pericardium</li> <li>Cryo-preserved allograft (PA, aorta)</li> </ul> </li> <li>Synthetic material</li> </ul>

PA, pulmonary artery.

secondary pneumonectomy. Completion pneumonectomy is a high-risk procedure and is characterized by high mortality rates (11). Bölükbas *et al.* reported the first case of a secondary sleeve resection of the lingula and anastomosis between the left main bronchus and the apical trisegment group (B1-3) following bronchial anastomotic dehiscence after left lower lobe sleeve resection to avoid a secondary pneumonectomy (38). However, prophylaxis, further postoperative complications,

classifications and management of the complications are reviewed by Ludwig *et al.* (39).

### Outcomes of sleeve resections

In a meta-analysis of almost 3,000 patients, sleeve lobectomy was associated with better outcomes compared to pneumonectomy in terms of operative mortality (3% *vs.* 6%), locoregional recurrence (17% *vs.* 30%) and five-year



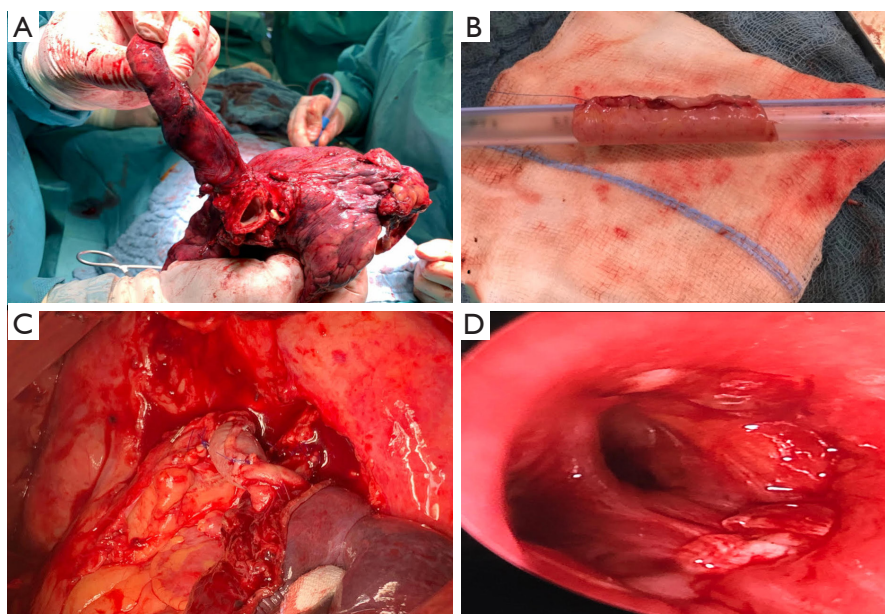

**Figure 3** Extended double-sleeve resection type B. (A) Specimen after sleeve resection of the upper lobe and superior segment of the lower lobe. (B) Autologous pericardium can be wrapped around a chest tube and sutured longitudinally to prepare a conduit of autologous pericardium for reconstruction of PA. (C) Bronchial anastomosis between the left main and basal segmental bronchi as well as prosthetic replacement of the PA with conduit of autologous pericardium between main PA and basilar segmental arteries. (D) Bronchoscopic view before discharge on the telescope anastomosis between the left main and basal segmental bronchi. PA, pulmonary artery.

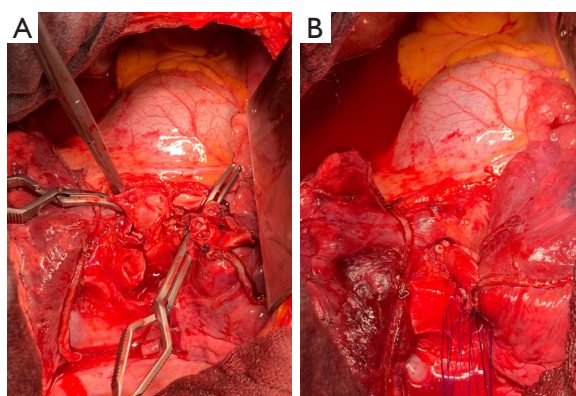

**Figure 4** Extended double-sleeve resection type E according to Bölükbas *et al.* (A) Intraoperative view after en-bloc resection of the middle lobe and segment 6 of the lower lobe. (B) Bronchial anastomosis between Bronchus intermedius and the basal segmental bronchus as well as vascular anastomosis between main PA and basilar segmental arteries. PA, pulmonary artery.

survival (50% *vs.* 30%), respectively (40). Quality of life and functional outcomes play an important role for the patients faced to various treatment options in case of lung cancer. Analyses of quality of life are in favor of sleeve resections compared to pneumonectomy (41,42). Furthermore, sleeve lobectomy was favored with regard to quality-adjusted life years in a meta-analysis with 99 investigated studies comparing pneumonectomy to sleeve resections (43). In this context, many studies have proven that sleeve lobectomy is associated with less loss of pulmonary function after sleeve lobectomy (44,45).

## Conclusions

In conclusion, sleeve resection is an established surgical procedure of first choice for tracheobronchial pathologies, whenever anatomically and oncologically



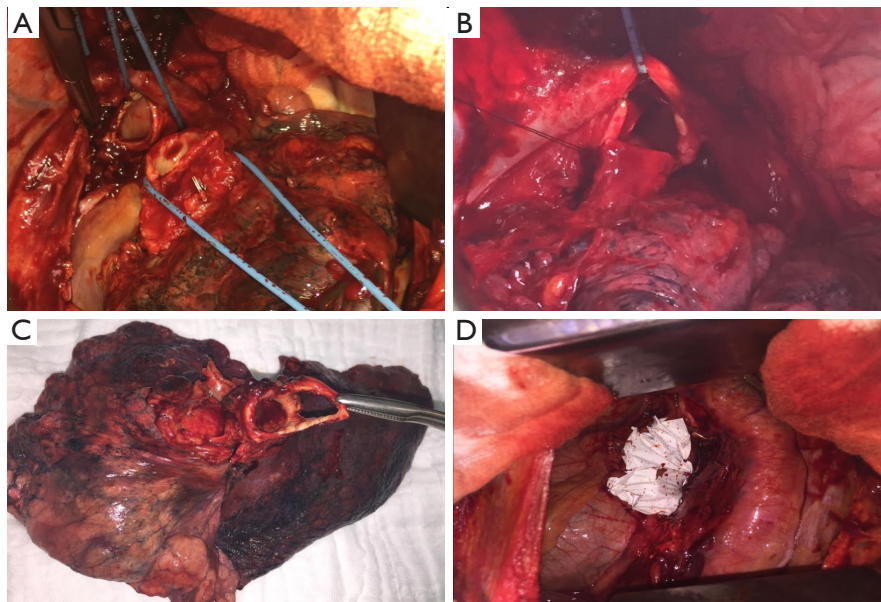

**Figure 5** Left-sided sleeve pneumonectomy under veno-venous extracorporeal membrane oxygenation (ECMO). (A) Transsection of the right main bronchus via right thoracotomy. (B) Tracheo-bronchial anastomosis between the right main bronchus and distal trachea. (C) Specimen after completion of the sleeve pneumonectomy via left thoracotomy with view on the bifurcation and tumor in the left main bronchus. (D) Intraoperative view left-sided after prosthetic replacement of the pericardium.

feasible. Experienced thoracic surgeons have a broad surgical armentarium to avoid the “iatrogenic disease” of pneumonectomy. Sleeve resections are associated with better outcomes in all aspects. Thus, sleeve resection is not an alternative for pneumonectomy and vice versa.

### Acknowledgments

We thank Dr. Uwe Bauer for drawing the schematic representation of selected sleeve resections of the bronchus.

*Funding:* None.

### Footnote

*Provenance and Peer review:* This article was commissioned by the Guest Editor (Servet Bölükbas) for the series “Airway Surgery”, published in *Journal of Thoracic Disease*. This article has undergone external peer review.

*Conflicts of Interest:* All authors have completed the ICMJE uniform disclosure form (available at <http://dx.doi.org/10.21037/jtd.2020.02.65>). The series “Airway Surgery” was commissioned by the editorial office without any funding or sponsorship. SB served as the unpaid Guest

Editor for the series and serves as the unpaid editorial board of *Journal of Thoracic Disease* from Nov 2018 to Oct 2020. The other authors have no other conflicts of interest to declare.

*Ethical Statement:* The authors are accountable for all aspects of the work in ensuring that questions related to the accuracy or integrity of any part of the work are appropriately investigated and resolved.

*Open Access Statement:* This is an Open Access article distributed in accordance with the Creative Commons Attribution-NonCommercial-NoDerivs 4.0 International License (CC BY-NC-ND 4.0), which permits the non-commercial replication and distribution of the article with the strict proviso that no changes or edits are made and the original work is properly cited (including links to both the formal publication through the relevant DOI and the license). See: <https://creativecommons.org/licenses/by-nc-nd/4.0/>.

### References

1. Bölükbas S, Eberlein M, Schirren J. Pneumonectomy vs. Sleeve Resection for Non-Small Cell Lung Carcinoma



- in the Elderly: Analysis of Short-term and Long-term Results. *Thorac Cardiovasc Surg* 2011;59:142-7.
2. Schirren J, Kudelin N, Fischer A, et al. The Role of Sleeve Resections in Advanced Nodal Disease. *Eur J Cardiothorac Surg* 2011;40:1157-63.
  3. Johnston JB, Jones PH. The treatment of bronchial carcinoma by lobectomy and sleeve resection of the main bronchus. *Thorax* 1959;14:48-54.
  4. Sagawa M, Aikawa H, Usuda K, et al. Extended sleeve pulmonary resection in a patient with synchronous triple bronchogenic squamous cell carcinoma. *Lung Cancer* 2008;59:262-5.
  5. Okada M, Tsubota N, Yoshimura M, et al. Extended sleeve lobectomy for lung cancer: the avoidance of pneumonectomy. *J Thorac Cardiovasc Surg* 1999;118:710-3.
  6. Berthet JP, Paradela M, Jimenez MJ, et al. Extended sleeve lobectomy: one more step toward avoiding pneumonectomy in centrally located lung cancer. *Ann Thorac Surg* 2013;96:1988-97.
  7. Vogt-Moykopf I, Trainer S, Schirren J. Sleeve lobectomy. In: Shields TW (ed): *General Thoracic Surgery* Vol 1. 4th edition. Philadelphia: Williams & Wilkins, 1994:452-60.
  8. Bölükbas S, Schirren J. Parenchyma-Sparing Bronchial Sleeve Resections in Trauma, Benign and Malign Diseases. *Thorac Cardiovasc Surg* 2010;58:32-7.
  9. De Perrot M. Tracheal Sleeve Pneumonectomy. In: Shields TH, LoCicero J, Reed CE, et al. editors. *General Thoracic Surgery*. 7th Edition. Ambler: Lippincott Williams & Wilkins, 2009:471-8.
  10. Vogt-Moykopf I, Toomes H, Heinrich S. Sleeve Resection of the Bronchus and Pulmonary Artery for Pulmonary Lesions. *Thorac Cardiovasc Surg* 1983;31:193-8.
  11. Bölükbas S, Ghezel-Ahmedi D, Kudelin N, et al. Sleeve resections for the treatment of non-small cell lung cancer. *Minerva Chir* 2011;66:329-39.
  12. Brunelli A, Charloux A, Bolliger CT, et al. ERS/ESTS clinical guidelines on fitness for radical therapy in lung cancer patients (surgery and chemo-radiotherapy). *Eur Respir J* 2009;34:17-41.
  13. Bölükbas S, Eberlein M, Eckhoff J, et al. Short-term effects of inhalative tiotropium/formoterol vs. tiotropium/formoterol/budesonide in surgery patients with newly diagnosed COPD: a prospective randomized trial. *Eur J Cardiothorac Surg* 2011;39:995-1000.
  14. Bölükbas S, Bergmann T, Fisseler-Eckhoff A, et al. Short- and Long-term Outcome of Sleeve Resections in the Elderly. *Eur J Cardiothorac Surg* 2010;37:30-5.
  15. Tápías LF, Ott HC, Mathisen DJ. Complications Following Carinal Resections and Sleeve Resections. *Thorac Surg Clin* 2015;25:435-47.
  16. Koryllos A, Lopez-Pastorini A, Zalepugas D, et al. Bronchus anastomosis healing depending on type of neoadjuvant therapy. *Ann Thorac Surg* 2020;109:879-86.
  17. Weder W, Inci I. Carinal resection and sleeve pneumonectomy. *J Thorac Dis* 2016;8:S882-8.
  18. Akil A, Bölükbas S, Wiebe K. Extracorporeal Membrane Oxygenation in Thoracic Surgery: Establishing Functional and Technical Operability. *Zentralbl Chir* 2019;144:78-85.
  19. Schleicher A, Groeben H. Anesthetic considerations for tracheobronchial surgery. *J Thorac Dis* 2020;6138-42.
  20. Kutlu CA, Goldstraw P. Tracheobronchial sleeve resection with the use of a continuous anastomosis: results of one hundred consecutive cases. *J Thorac Cardiovasc Surg* 1999;117:1112.
  21. Hollaus PH, Janakiev D, Pridun NS. Telescope anastomosis in bronchial sleeve resections with high-caliber mismatch. *Ann Thorac Surg* 2001;72:357-61.
  22. Hong TH, Cho JH, Shin S, et al. Extended sleeve lobectomy for centrally located non-small-cell lung cancer: a 20-year single-centre experience. *Eur J Cardiothorac Surg* 2018;54:142-8.
  23. Venuta F, Diso D, Anile M, et al. Techniques of protection and revascularization of the bronchial anastomosis. *J Thorac Dis* 2016;8: S181-5.
  24. Storelli E, Tutic M, Kestenholz P, et al. Sleeve resections with unprotected bronchial anastomoses are safe even after neoadjuvant therapy. *Eur J Cardiothorac Surg* 2012;42:77-81.
  25. Nakajima D, Oda H, Chen-Yoshikawa TF, et al. Emergent surgical treatment for acute thrombosis caused by pulmonary artery kinking after left upper sleeve lobectomy. *Interact Cardiovasc Thorac Surg* 2019;29:481-3.
  26. D'Andrilli A, Maurizi G, Ciccone AM, et al. Long-segment pulmonary artery resection to avoid pneumonectomy: long-term results after prosthetic replacement. *Eur J Cardiothorac Surg* 2018;53:331-5.
  27. Vannucci J, Matricardi A, Potenza R, et al. Lobectomy with angioplasty: which is the best technique for pulmonary artery reconstruction? *J Thorac Dis* 2018;10:S1892-8.
  28. Shrager JB, Lambright ES, McGrath CM, et al. Lobectomy with tangential pulmonary artery resection without regard to pulmonary function. *Ann Thorac Surg* 2000;70:234-9.
  29. Rendina EA, Venuta F. Reconstruction of the pulmonary artery. In: Patterson GA (ed). *Thoracic Surgery*, 3rd edn. Philadelphia: Churchill Livingstone, 2009:909-22.

30. Rendina EA, Venuta F, De Giacomo T, et al. Reconstruction of the pulmonary artery by a conduit of autologous pericardium. *J Thorac Cardiovasc Surg* 1995;110:867-8.
31. Rendina EA, Venuta F, De Giacomo T, et al. Sleeve resection and prosthetic reconstruction of the pulmonary artery for lung cancer. *Ann Thorac Surg* 1999;68:995-1001.
32. D'Andrilli A, Venuta F, Maurizi G, et al. Bronchial and arterial sleeve resection for lung cancer after induction therapy. *Thorac Surg Clin* 2014;24:411-21.
33. D'Andrilli A, Ibrahim M, Venuta F, et al. Glutaraldehyde preserved autologous pericardium for patch reconstruction of the pulmonary artery and superior vena cava. *Ann Thorac Surg* 2005;80:357-8.
34. Berthet JP, Boada M, Paradela M, et al. Pulmonary sleeve resection in locally advanced cancer using cryo- preserved allograft for pulmonary artery replacement. *J Thorac Cardiovasc Surg* 2013;146:1191-7.
35. Li H, Jiang G, Bölükbas S, Chen C, et al. The Society for Translational Medicine: the assessment and prevention of venous thromboembolism after lung cancer surgery. *J Thorac Dis* 2018;10:3039-53.
36. Wood PB, Gilday D, Ilves R, et al. A comparison of gas exchange after simple lobectomy and lobectomy with sleeve resection in dogs. *J Thorac Cardiovasc Surg* 1974;68:646-53.
37. Ludwig C, Stoelben E. A new classification of bronchial anastomosis after sleeve lobectomy. *J Thorac Cardiovasc Surg* 2012;144:808-12.
38. Bölükbas S, Eberlein M, Zanner R, et al. Secondary lingular sleeve resection to avoid pneumonectomy following bronchial anastomotic dehiscence after left lower lobe sleeve resection for destroyed lung syndrome. *Surg J (N Y)* 2018;4:e14-7.
39. Ludwig C. Prophylaxis and management of postoperative complications after tracheobronchial surgery. *J Thorac Dis* 2020. doi: 10.21037/jtd.2020.03.63.
40. Stallard J, Loberg A, Dunning J, et al. Is a sleeve lobectomy significantly better than a pneumonectomy? *Interact Cardiovasc Thorac Surg* 2010;11:660-6.
41. Balduyck B, Hendriks J, Lauwers P, et al. Quality of life after lung cancer surgery: a prospective pilot study comparing bronchial sleeve lobectomy with pneumonectomy. *J Thorac Oncol* 2008;3:604-8.
42. Andersson SE, Rauma VH, Sihvo EI, et al. Bronchial sleeve resection or pneumonectomy for non-small cell lung cancer: a propensity-matched analysis of long-term results, survival and quality of life. *J Thorac Dis* 2015;7:1742-8.
43. Ferguson MK, Lehman AG. Sleeve lobectomy or pneumonectomy: optimal management strategy using decision analysis techniques. *Ann Thorac Surg* 2003;76:1782-8.
44. Schirren J, Bölükbas S, Bergmann T, et al. Prospective Study on Perioperative Risks and Functional Results in bronchial and bronchovascular sleeve resections. *Thorac Cardiovasc Surg* 2009;57:35-41.
45. Bölükbas S, Eberlein M, Schirren J. Pneumonectomy vs. Sleeve Resection for Non-Small Cell Lung Carcinoma in the Elderly: Analysis of Short-term and Long-term Results. *Thorac Cardiovasc Surg* 2011;59:142-7.

**Cite this article as:** Bölükbas S, Baldes N, Bergmann T, Eberlein M, Beqiri S. Standard and extended sleeve resections of the tracheobronchial tree. *J Thorac Dis* 2020;12(10):6163-6172. doi: 10.21037/jtd.2020.02.65