

Radiological imaging and pathological findings of small lung adenocarcinoma: a narrative review

Yukinori Sakao¹, Hiroaki Kuroda², Yuichi Saito¹, Yoshikane Yamauchi¹, Fumi Yokote¹, Masufumi Kawamura¹, Yasushi Yatabe³

¹Department of Surgery, Teikyo University School of Medicine, Tokyo, Japan; ²Department of Thoracic Surgery, Aichi Cancer Center Hospital, Nagoya, Japan; ³Department of Pathology, National Cancer Center Hospital, Tokyo, Japan

Contributions: (I) Conception and design: Y Sakao; (II) Administrative support: None; (III) Provision of study materials or patients: Y Sakao, Y Yatabe; (IV) Collection and assembly of data: H Kuroda, Y Saito, Y Yamauchi; (V) Data analysis and interpretation: F Yokote, M Kawamura; (VI) Manuscript writing: All authors; (VII) Final approval of manuscript: All authors.

Correspondence to: Yukinori Sakao, MD, PhD. Department of Surgery, Teikyo University School of Medicine, 2-11-1, Kaga, Itabashi-ku, Tokyo 173-8605, Japan. Email: ysakao070@gmail.com.

Abstract: The eighth edition of the Lung Cancer Handling Regulations defines the pathological findings of "invasion" in the pathological diagnosis of lung adenocarcinoma and terms it as adenocarcinoma in situ/minimally invasive carcinoma. In addition, the invasion diameter (tumor diameter excluding the lepidic growth region) was adopted as the pT factor, and the classification further reflected prognosis (degree of invasion/progression). Meanwhile, computed tomography imaging-based classification, where the consolidation (nodule) diameter excluding the ground glass shadow area was defined as cT, and the classification reflected the pathological invasion diameter. It is clear that the revision of the eighth edition has reduced discrepancies in the pathological findings of lung adenocarcinoma in CT imaging and assessment of the degree of invasion and progression. At the same time, the 8th edition is not yet accurate enough. Therefore, we will discuss imaging techniques to better predict the extent of adenocarcinoma invasion and progression, based on our own findings and the literature.

Keywords: Small adenocarcinoma; radiological imaging; pathological classification; mediastinal window setting

Submitted Feb 12, 2020. Accepted for publication Jul 08, 2020. doi: 10.21037/jtd-20-844 View this article at: http://dx.doi.org/10.21037/jtd-20-844

Introduction

The eighth edition of the tumor, node, metastasis (TNM) classification of lung cancer, revised in 2017, defines the pathological findings of "invasion" in the pathological diagnosis of lung adenocarcinoma and terms adenocarcinoma in situ (AIS) as minimally invasive adenocarcinoma (MIA) (1). In addition, the invasion diameter (tumor diameter excluding the lepidic growth region) was adopted as the pT factor, and the classification based on pT reflected the prognosis (degree of invasion/ progression). Meanwhile, in computed tomography imaging-based diagnosis, the consolidation (nodule)

diameter, excluding the regions showing ground glass opacity (GGO), was defined as cT, and the classification based on cT reflected the pathological invasion diameter. Thus, the revised classification more accurately reflects the degree of progression and prognosis of lung adenocarcinoma both diagnostically and pathologically than the previous one. In this paper, we review the circumstances leading up to this revision and discuss further issues.

We present the following article in accordance with the narrative Review Reporting Checklist (available at http://dx.doi.org/10.21037/jtd-20-844).

Tumor category based on tumor diameter

In general, the progression of a solid tumor is considered to be correlated to its size, and size is of utmost importance in local progress, irrespective of tumor type. In cases of lung adenocarcinoma, the tumor (T) factor was defined using overall tumor diameter until the revision in 2017. Compared to squamous cell lung carcinoma, a type of nonsmall cell lung cancer, the T factor is diversified from early clinical stage to advanced cancer, and terminal stage cancer shows mixed findings, i.e., even for the same tumor sizes, the prognosis and degree of progression are heterogeneous, which is a problem with T factor-based classification.

Prognostic factors other than tumor size

Lung adenocarcinoma is characterized by scars (fibrotic foci) at its center, so in the past, the cancer was thought to originate from the scars and was also called "scar cancer". On the other hand, in 1980, Shimosato et al. (2) conducted a detailed examination of small cell lung adenocarcinoma and found that fibrous scars in the center of the adenocarcinoma were changes resulting from tumor invasion, and were strongly related to the degree of invasion and prognosis. It was the first time when the fibrous scar at the center of the adenocarcinoma was considered a finding of tumor invasion. At the same time, a new concept was proposed: the size of fibrous scars and nature of fibrosis (the extent of collagen fibrosis/degree of fibrosis) are more strongly related to the degree of invasion (lymph node metastasis) and prognosis than tumor diameter. Later, the accuracy of this concept was confirmed, leading to the pathological definition of "invasion" today. Next, in 1995, Noguchi (from the same group as Shimosato et al.) reported a new surgical pathological (morphological) prognostic factor for small adenocarcinoma (3). There are two types of lung adenocarcinomas: In one type, the tumor cells proliferate to replace the normal epithelium along the alveolar septum, and in the other, existing alveolar structures proliferate in a depressing and destructive manner. We reported the findings of a group with very good prognosis that could indicate in situ cancer (3). The results also show that the type that progresses to alveolar epithelial replacement has a better prognosis than the non-replacement type of small cell adenocarcinoma (2 cm or less).

Therefore, the pathological (morphological) findings of lung adenocarcinoma leading to this revision mainly began with these two reports. Currently, the degree of invasion and progression of adenocarcinoma can be summarized as follows from the surgical-pathological findings:

- (I) There is a stage of fibrosis-free intraepithelial neoplasia showing only replacement growth (3).
- (II) In adenocarcinoma showing replacement growth, the degree of progress is determined by the size (invasive size) excluding the replacement growth part. In other words, the presence and degree of fibrosis (size, collagenation, and hyarinization) reflect the degree of infiltration and progression (4-7).
- (III) Adenocarcinoma other than replacement growth is basically considered invasive cancer (invasive diameter). Non-replacement type lung adenocarcinoma (less than 2 cm) has a poor prognosis even in the early stages (5-7).

Delay in application to surgical practice

Limited surgery is usually indicated for lung peripheral cancers that are adenocarcinomas. The results of limited surgery (segmental resection) and lobectomy carried out in the last 20 years for clinical early lung cancer vary considerably, and it remains unclear whether reduced surgery is inferior to standard surgery (8). The possible causes of the variation in the results are as follows: (I) Technical problems in surgery (e.g., dissection accuracy, surgical procedure) and (II) problems of indication for limited surgery. Until recently, limited surgery was indicated on the basis of preoperative imaging findings in cases with no lymphadenopathy and with tumor diameter (2–3 cm or less); the pathological findings such as scars and growth forms were not taken into account.

When adenocarcinoma is classified based on tumor size alone, there is a heterogeneous group of patients with significantly different degrees of progression and biological grade, even if the tumor size is less than a few centimeters. The degree of heterogeneity existing there strongly influences the prognosis after resection.

Consistency between pathological findings and radiological image findings

The cT category reflecting the abovementioned pathological features was finally proposed in the eighth edition (9). In the cT category, the pathological invasive diameter is recognized as the consolidation diameter based on lung field conditions in CT imaging, and it is a classification that reflects tumor progression and malignancy more than the previous classification based on simple lung field conditions. However, there are many issues that need to be resolved. We have been studying the relationship between pathological invasiveness, malignancy, and diagnostic imaging independently for some time (5,7,10-14).

In clinical early lung adenocarcinoma (cIA), the presence of lepidic proliferation is an important prognostic factor when using pathological classification (5,7,10-12). This can be distinguished by whether or not GGO (ground glass shading) is included at a certain rate in the lung field conditions of CT (5,7,10-12). Poor prognosis is observed for adenocarcinomas with a tumor diameter of 3 cm or less and no lymph node enlargement (cIA or adenocarcinoma of 2 cm or less), with high carcinoembryonic antigen (CEA) values and nodule type tumor (a type that contains negligible GGO) (5,7,10-12).

In the CT image, the pathologically diagnosed area as a scar/invasive area is reflected as a nodular shadow other than GGO. It is not yet known under what conditions (window level/window width) the area that is imaged best reflects the grade or degree of invasion of the tumor (7,10-12). The eighth edition only defines consolidation under lung field conditions (a certain range of conditions) (1,9). We have been investigating effective methods for measuring nodule diameter in CT imaging, considering the relationship between pathological infiltration diameter, prognosis, lymph node metastasis, and vascular and pleural infiltration (13-16). According to the definition of the eighth edition, in the case of a shadow containing GGO, the nodule diameter in the lung field conditions excluding GGO is regarded as the tumor diameter (16). However, in the measurement of tumor diameter by this method, the boundary between GGO and consolidation (CD) is often unclear, and there is a concern that the variability due to differences between subjects (subjectivity) may increase. On the other hand, we have reported that the tumor diameter in the mediastinum condition (MD) has a clear border from the surroundings, has little variation in size measurement, and is useful for measuring the prognosis and progression of adenocarcinomas (13-16).

Our study shows that MD has a stronger correlation with pathological invasion diameter than CD (correlation coefficient 0.743 vs. 0.710, respectively) (16). In addition, MD was a more useful index than CD in predicting vascular/pleural infiltration and lymph node metastasis. Regarding the types containing GGO in the periphery, the possibility of lymph node metastasis is extremely low if the mediastinal tumor diameter is less than 10 mm (0/52), and if vascular infiltration is 5 mm or less. Pleural infiltration was also unlikely (0/25) (15). We further reported that MD is less susceptible than CD to background elements other than tumors, such as respiratory function, emphysema, fibrosis, and smoking (Japanese Lung Cancer Society General Assembly, 2018). Representative CT images and pathological images were presented (*Figure 1*) (16).

Application of CT number for detection of early adenocarcinoma

A group of patients diagnosed with pathological AIS/ MIA has been referred for aggressive limited surgery. It is important to determine how to extract AIS/MIA using preoperative imaging findings. We evaluated the consistency between cT based on the TNM eighth edition and pT in 368 cases of lung adenocarcinoma (tumor diameter 3 cm or less) resected at the Aichi Cancer Center from 2013 to March 2016. The frequency of invasive cancer was 14.3% in cTis (20cases) and 50.1% in cT1mi (79 cases). Thus, it is considered that it is difficult to accurately exclude invasive cancer preoperatively only by cT classification (eighth edition classification).

Receiver Operating Characteristic (ROC) analysis of the detectability of MIA/AIS with an infiltration diameter of 5 mm or less for CD and MD in this group showed AUC values of 0.62 and 0.64, respectively, which are insufficient values for detection markers. On using SYNAPSE VINCENT (FUJIFILM Co., JAPAN) to calculate the average CT number per unit volume of tumor, the AUC increased to 0.77. In addition, it was suggested that invasive cancer could be extracted more efficiently by using a specific CT number (cutoff). For more accurate detection of very early stage cancer (AIS/MIA), not only MD and CD but also CT values are useful (17).

Use of fluorodeoxyglucose positron emission tomography (FDG-PET) for detection of early adenocarcinoma

FDG-PET findings have been used as indicators of tumor growth potential and malignancy (18). We believe that a combination of PET, MD, CD, mediastinal tumor volume (MV), and consolidation tumor volume (CV) can improve the accuracy of predictions of the degree of invasion (vascular invasion/pleural invasion) and lymph node

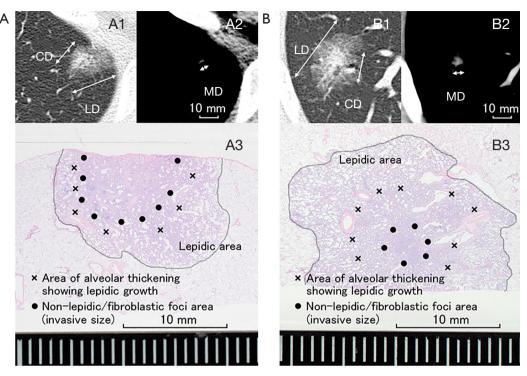

16) Lung Cancer 2016;95:51-56.

Figure 1 Comparison of HRCT images in lung (A1, B1) and mediastinal (A2, B2) window settings and the corresponding histopathological findings (A3, B3) of two independent lesions. In case A, pathological invasive size was close to CD (LD =23.0 mm, CD =11.0 mm, MD =2.7 mm, cT1bN0M0; pathological whole tumor size =18 mm, invasive size =10 mm, lepidic-predominant invasive adenocarcinoma, pT1aN0M0). In case B, pathological invasive size was close to MD (LD =32.8 mm, CD =13.6 mm, MD =4.2 mm, cT2aN0M0; pathological whole tumor size =25 mm, invasive size =4 mm, minimally invasive adenocarcinoma, pT1aN0M0). CD = consolidation dimension in the lung window setting; LD = whole-tumor dimension in the lung window setting; MD = tumor dimension in the mediastinal window setting. This figure cites from Lung Cancer 2016;95:51-56.

metastasis. Especially for FDG-PET standardized uptake value (SUV), we examined the maximum tumor diameter in two dimensions and the SUV per unit tumor volume under various conditions (19).

The average FDG-PET SUV per unit tumor volume under mediastinal window setting (mean/MV) is the most effective indicator of vascular/pleural invasion and lymph node metastasis, and was more useful than pathological invasion diameter. On using FDG-PET SUV, high AUC values were obtained. This means that imaging diagnostics (CT, etc.) can be performed with slice thicknesses of 1 mm or less, as opposed to pathological studies that require samples of 5 mm thickness due to sample preparation limitations.

Diagnostic imaging indicated that the average SUV value per unit tumor volume under MD was the most useful value. However, in the comparison of AUC, mean/MWV was 0.82, 0.84 for vascular invasion/pleural infiltration and lymph node metastasis, 0.80, 0.82 for MV, and 0.78, 0.81 for CV, respectively. There was only a small increase in accuracy using FDG-PET. The improvement in diagnostic accuracy of tumor invasion using FDG-PET was modest. On comparing between the maximal cleavage plane and tumor volume, the AUC values of MD/MV and CD/ CV was found to be 0.1 and 0.2 for vascular invasion/ pleural invasion and lymph node metastasis, respectively. Considering the simplicity of the measurement, it was suggested that two-dimensional analysis (maximum splitface tumor diameter) is sufficient.

Issues and prospects for classification of lung cancer progression by diagnostic imaging

Predicting the degree of "true pathological invasion/

progression" by preoperative diagnosis is an important issue when selecting a treatment method and surgical procedure. With the revision of the eighth edition, it is certain that the difference between cT and pT has been reduced in lung adenocarcinoma cases. However, in early-stage lung cancer, the divergence between the two is still a major issue. We propose that the use of tumor size in the MD condition can more accurately reflect postoperative pathological findings (for factors related to progression) in preoperative diagnosis.

However, this method is inadequate for preoperative diagnosis of MIA and AIS. In such cases, the use of CT imaging values may improve the accuracy. PET findings can also predict the risk of lymph node metastasis more accurately than CT findings. In the future, more accurate data analysis will be possible with the uses of artificial intelligence. Further research in this area is challenging yet necessary, as data cues are key to improved patient outcomes.

Acknowledgments

Special thanks to Dr. Hitoshi Dejima and Dr. Katsutoshi Seto for their cooperation. *Funding:* None.

Footnote

Reporting Checklist: The authors have completed the narrative review reporting checklist. Available at http://dx.doi.org/10.21037/jtd-20-844

Conflicts of Interest: All authors have completed the ICMJE uniform disclosure form (available at http://dx.doi. org/10.21037/jtd-20-844). The authors have no conflicts of interest to declare.

Ethical Statement: The authors are accountable for all aspects of the work in ensuring that questions related to the accuracy or integrity of any part of the work are appropriately investigated and resolved.

Open Access Statement: This is an Open Access article distributed in accordance with the Creative Commons Attribution-NonCommercial-NoDerivs 4.0 International License (CC BY-NC-ND 4.0), which permits the non-commercial replication and distribution of the article with the strict proviso that no changes or edits are made and the original work is properly cited (including links to both the

formal publication through the relevant DOI and the license). See: https://creativecommons.org/licenses/by-nc-nd/4.0/.

References

- Travis WD, Asamura H, Bankier AA, et al. International Association for the Study of Lung Cancer Staging and Prognostic Factors Committee and Advisory Board Members. The IASLC Lung Cancer Staging Project: proposals for coding T categories for subsolid nodules and assessment of tumor size in part-solid tumors in the forthcoming eighth edition of the TNM classification of lung cancer. J Thorac Oncol 2016;11:1204-23.
- Shimosato Y, Suzuki A, Hashimoto T, et al. Prognostic implications of fibrotic focus (scar) in small peripheral lung cancers. Am J Surg Pathol 1980;4:365-73.
- Noguchi M, Morikawa A, Kawasaki M, et al. Small adenocarcinoma of the lung. Histologic characteristics and prognosis. Cancer 1995;75:2844-52.
- Travis WD, Brambilla E, Noguchi M, et al. International association for the study of lung cancer/American thoracic society/European respiratory society international multidisciplinary classification of lung adenocarcinoma. J Thorac Oncol 2011;6:244-85.
- Sakao Y, Sakuragi T, Natsuaki M, et al. Clinicopathological analysis of prognostic factors in clinical IA peripheral adenocarcinoma of the lung. Ann Thorac Surg 2003;75:1113-7.
- Terasaki H, Niki T, Matsuno Y, et al. Lung adenocarcinoma with mixed bronchioloalveolar and invasive components: clinicopathological features, subclassification by extent of invasive foci, and immunohistochemical characterization. Am J Surg Pathol 2003;27:937-51.
- Sakao Y, Miyamoto H, Sakuraba M, et al. Prognostic significance of a histologic subtype in small adenocarcinoma of the lung: the impact of nonbronchioloalveolar carcinoma components. Ann Thorac Surg 2007;83:209-14.
- Zhang L, Li M, Yin R, et al. Comparison of the oncologic outcomes of anatomic segmentectomy and lobectomy for early-stage non-small cell lung cancer. Ann Thorac Surg 2015;99:728-37.
- 9. Travis WD, Asamura H, Bankier A, et al. International Association for the Study of Lung Cancer Staging and Prognostic Factors Committee and Advisory Board Members. IASLC Lung Cancer Staging Project: Proposals for Coding T Categories for Subsolid Nodules and Assessment of Tumor Size in Part-Solid Tumors in the

Journal of Thoracic Disease, Vol 13, No 1 January 2021

Forthcoming Eighth Edition of the TNM Classification of Lung Cancer. J Thorac Oncol 2011;11:1204-23.

- Sakao Y, Nakazono T, Sakuragi T, et al. Predictive factors for survival in surgically resected clinical IA peripheral adenocarcinoma of the lung. Ann Thorac Surg 2004;77:1157-61.
- Nakazono T, Sakao Y, Yamaguchi K, et al. Subtypes of peripheral adenocarcinoma of the lung: differentiation by thin-section CT. European radiology 2005;15:1563-8.
- Sakao Y, Tomimitsu S, Takeda Y, et al. Carcinoembryonic antigen as a predictive factor for postoperative tumor relapse in early-stage lung adenocarcinoma. Eur J Cardiothorac Surg 2004;25:520-2.
- Sakao Y, Nakazono T, Tomimitsu S, et al. Lung adenocarcinoma can be subtyped according to tumor dimension by computed tomography mediastinalwindow setting. Additional size criteria for clinical T1 adenocarcinoma. European Journal of Cardio-thoracic Surgery 2004;26:1211-5.
- 14. Sakao Y, Miyamoto H, Oh S, et al. The impact of cigarette smoking on prognosis in small adenocarcinomas of the

Cite this article as: Sakao Y, Kuroda H, Saito Y, Yamauchi Y, Yokote F, Kawamura M, Yatabe Y. Radiological imaging and pathological findings of small lung adenocarcinoma: a narrative review. J Thorac Dis 2021;13(1):366-371. doi: 10.21037/jtd-20-844

lung: the association between histologic subtype and smoking status. J Thorac Oncol 2008;3:958-62.

- Sakao Y, Kuroda H, Mun M, et al. Prognostic significance of tumor size of small lung adenocarcinomas evaluated with mediastinal window settings on computed tomography. PLoS One 2014;9:e110305.
- 16. Sakakura N, Sakao Y, Kuroda H, et al. Estimation of the pathological invasive size of pulmonary adenocarcinoma using high-resolution computed tomography of the chest: A consideration based on lung and mediastinal window settings. Lung Cancer 2016;95:51-56.
- Yanagawa M, Johkoh T, Noguchi M, et al. Radiological prediction of tumor invasiveness of lung adenocarcinoma on thin-section CT. Medicine 2017;96:e6331.
- Higashi K, Ueda Y, Yagishita M, et al. FDG PET measurement of the proliferative potential of non–small cell lung cancer. J Nucl Med 2000;41:85-92.
- Kuroda H, Mori S, Sakao Y, et al. Prognostic significance of combined radiologic imaging modalities for prognosis of clinical IA adenocarcinomas. Oncotarget 2017;9:10745-53.