

Simultaneous thoracoscopic resection for coexisting pulmonary and thymic lesions

Feng Lin, Zhilan Xiao, Jiandong Mei, Chengwu Liu, Qiang Pu, Lin Ma, Hu Liao, Chenglin Guo, Yunke Zhu, Yongsheng Zhao, Chuan Li, Jian Li, Lunxu Liu

Department of Thoracic Surgery, West China Hospital, Sichuan University, Chengdu 610041, China

Contributions: (I) Conception and design: L Liu; (II) Administrative support: Z Xiao, J Mei; (III) Provision of study materials or patients: C Liu, Q Pu; (IV) Collection and assembly of data: L Ma, H Liao; (V) Data analysis and interpretation: C Guo, Y Zhu, Y Zhao, C Li, J Li; (VI) Manuscript writing: F Lin; (VII) Final approval of manuscript: All authors.

Correspondence to: Lunxu Liu. Department of Thoracic Surgery, West China Hospital, Sichuan University, No. 37, Guoxue Alley, Chengdu 610041, China. Email: lunxu_liu@aliyun.com.

Background: The management of synchronous thymic and pulmonary lesions remains a challenge due to the lack of case series and surgical guidelines. This study aims to retrospectively review our preliminary experience and results of performing simultaneous thoracoscopic resection of coexisting diseases of the lung and thymus.

Methods: Simultaneous thoracoscopic resection was performed to remove coexisting thymic and pulmonary lesions in nine patients from August 2008 to November 2013. Patient demographics, preoperative assessment, surgical procedures and postoperative course of these patients were reviewed.

Results: There were four female and five male patients between 43 and 70 years old (median age, 64 years). Each patient had thymic neoplasm and solitary pulmonary lesion on chest computed tomography (CT) scan. Four patients underwent thoracoscopic lobectomy and thymectomy. One patient had thoracoscopic bronchovascular sleeve lobectomy combined with thymic cyst resection (TCR). The other four patients received pulmonary wedge resection and thymectomy (n=3)/TCR (n=1). The operation lasted from 35–480 min (median, 110 min). Intra-operative blood loss was 20–380 mL (median, 120 mL). Two patients developed post-operative pneumonia without mortality. All the patients were discharged home within 9 days after surgery. Two patients died from metastatic lung cancer 14 months after surgery.

Conclusions: Simultaneous thoracoscopic resection of coexisting pulmonary and thymic lesions is safe and feasible in selected patients.

Keywords: Simultaneous operation; video-assisted thoracic surgery (VATS); coexisting disease; lung; thymus

Submitted Jun 23, 2015. Accepted for publication Aug 21, 2015.

doi: 10.3978/j.issn.2072-1439.2015.09.09

View this article at: <http://dx.doi.org/10.3978/j.issn.2072-1439.2015.09.09>

Background

Thymic tumors are potentially associated with synchronous or asynchronous second malignancies, such as primary lung cancer (1,2). Although rarely reported, it is feasible to remove both of synchronous thymoma and lung cancer by simultaneous thoracoscopic operation (3–5). Between August 2008 and November 2013, nine patients underwent simultaneous removal of thymic and pulmonary lesions

through single-staged thoracoscopic approach at West China Hospital, Sichuan University. We reviewed the records of these patients to summarize the results of this procedure, as well as its clinical feasibility and patient outcomes. To the best of our knowledge, this is the largest case series of patients who underwent simultaneous thoracoscopic resection of thymic and pulmonary lesions until now. This study aims to retrospectively review

Table 1 Patients' characteristics in this study

No.	Gender	Age (years)	Smoking history (pack/years)	Symptoms	Pulmonary lesion			Thymic lesion		FEV ₁ (L)/Pre(%)
					Location	Size (cm ³)	Preoperative stage	Location	Size (cm ³)	
1	F	54	No	None	LUL	1×0.5×0.5	T1aN0M0	SM	2×2×2	1.85/81
2	M	68	45	None	RUL	6×7×7	T3N1M0	SM	3×2×2	2.10/85
3	M	68	No	Cough	RUL	4×2×2	T2aN1M0	RAM	4×3×2	1.97/78
4	M	64	30	Cough	LUL	3.5×2×2	T2aN0M0	AM	10×6×5	2.14/85
5	F	43	No	None	RLL	3×3×2	T1aN0M0	SM	3×2×2	2.78/90
6	M	70	No	Chest pain	LLL	4×3×3	T2aN2M0	SM	3×2×1	1.57/73
7	F	61	No	Cough	RUL	2×2×1	T1aN1M0	SM	4×3×2	2.04/81
8	M	68	40	Cough	LUL	1×1×1	T1aN0M0	SM	3×2×2	2.32/85
9	F	57	No	Cough	RUL	1×0.5×0.5	T1aN1M0	SM	2×1.5×1	2.34/95

F, female; M, male; LUL, left upper lobe; RUL, right upper lobe; RLL, right lower lobe; LLL, left lower lobe; SM, superior mediastinum; RAM, right anterior mediastinum; AM, anterior mediastinum; FEV₁, forced expiratory volume in 1 second.

our preliminary experience and results of performing simultaneous thoracoscopic resection of coexisting diseases of the lung and thymus.

Materials and methods

Patients

The demographic and clinical characteristics of these patients are listed in *Table 1*. There were four female and five male patients between 43 and 70 years old (median age, 64 years). Among them, three male patients were current smokers, and the rest were non-smokers. The most common symptom was cough (five patients). One patient had chest pain, and the other three patients were referred to our hospital for accidentally detected pulmonary nodules. None of the patients suffered from myasthenia gravis.

Preoperative assessment

All the patients had chest contrast computed tomography (CT) scan after admission. Each patient had thymic neoplasm combined with solitary pulmonary lesion on chest CT scan (*Figure 1*). Both of the pulmonary and thymic neoplasms were carefully evaluated by the multidisciplinary group including thoracic surgeons, radiologists and oncologists. On chest CT scan, the pulmonary lesions were 1-7 cm (median, 3 cm) in maximum diameter, including one case of ground-glass opacity, three cases of pulmonary mass and five cases of solitary pulmonary solid nodule. Thymic lesions were 2-5 cm (median, 3 cm) in maximum diameter.

Two patients with hilum neoplasm were diagnosed as non-small cell lung cancer (NSCLC) via bronchoscopic biopsy, including one case of lung cancer involving the both the bronchus and main pulmonary artery. The other patients were failed to confirm the diagnosis of pulmonary lesions before surgery. All the patients received abdominal CT scan, brain CT/magnetic resonance imaging scan, and single photon emission CT scan of the bone, to exclude distant metastasis. Preoperative assessment also included electrocardiogram, pulmonary function tests, blood cell count and biochemical tests to evaluate the patients' status to tolerate the operation. The eligibility to carry out simultaneous thoracoscopic resection of both the lesions was decided according to: (I) general condition to tolerate the operation; (II) technically feasible to remove both neoplasms via the same incision. Patients were excluded from the operation if they had a history of ipsilateral thoracotomy or pleuritis. Informed consent of the operation was obtained from all the patients before surgery. Retrospective review of the medical records was approved by the Institutional Review Board (IRB) of West China Hospital.

Surgical procedures

The operations were carried out under general anesthesia with single lung ventilation. In patients with confirmed lung cancer or other lesions requiring lobectomy, lateral decubitus position was applied. The surgeon stood in the ventral side of the patient to perform lobectomy first. Three ports were made, including a 1-cm thoracoscopic port in the

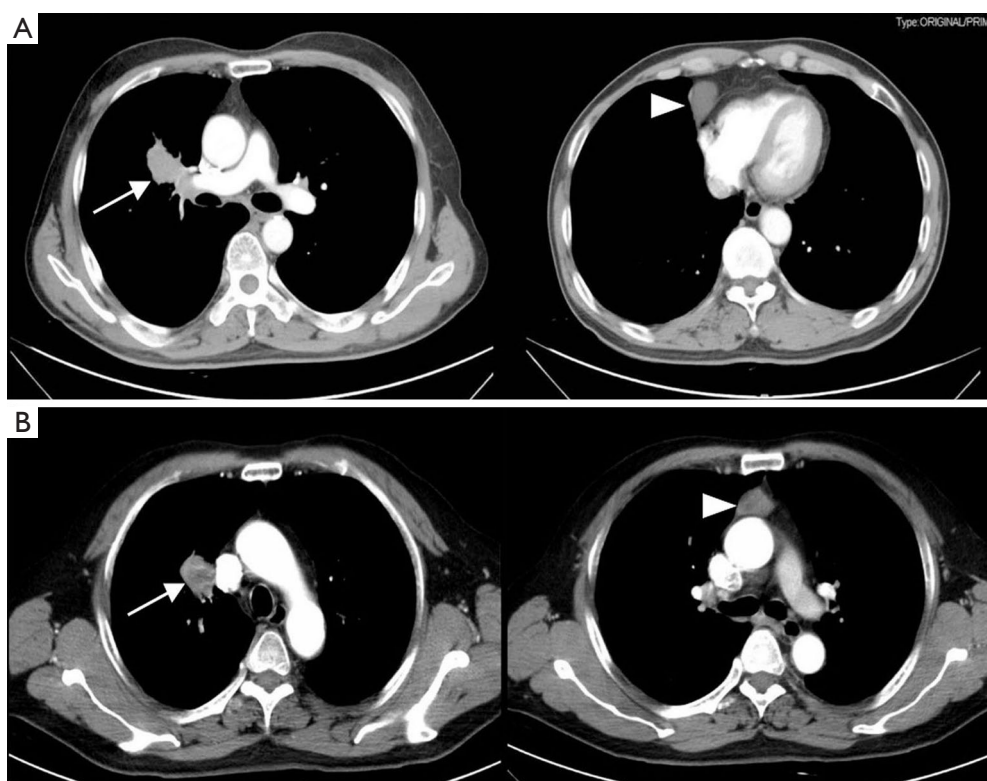

Figure 1 The chest CT images of two patients. (A) The enhanced chest CT images revealed a $4 \times 2 \times 2$ cm³ pulmonary tumor involving both the right main bronchus and pulmonary artery accompanied with a $4 \times 3 \times 2$ cm³ cyst in the right anterior mediastinum; (B) the enhanced chest CT images revealed a $3 \times 3 \times 2$ cm³ pulmonary tumor adjoined the superior vena cava in the right upper lobe accompanied with a $3 \times 2 \times 2$ cm³ thymic tumor in the superior mediastinum. (Arrows indicate the pulmonary tumor; arrowheads indicate the thymic tumor). CT, computed tomography.

7th intercostal space (ICS) on the mid-axillary line, a 3-cm incision on the anterior axillary line in the 3rd ICS for upper lobectomy and in the 4th ICS for lower lobectomy, a 2-cm incision in the 9th ICS between the posterior axillary line and scapular line. We usually perform the single-direction thoracoscopic lobectomy that started at the most superficial structures in the root of the hilus after raising the lung, and proceeded gradually without the necessity for repeated turnover of the pulmonary lobes. In the meantime, it can overcome the difficulty in manipulation of the hypoplastic lung fissure (6). Then the surgical table was adjusted to change the patient into the 30° semi-lateral decubitus position. The surgeon moved to the dorsal side to perform thoracoscopic thymectomy/thymic cyst resection (TCR).

For these patients with solitary peripheral pulmonary nodules, when wedge resection was indicated according to preoperative assessment, semi-lateral decubitus position was applied directly. Routine thoracoscopic thymectomy approach was applied, including a 1-cm thoracoscopic port on middle

axillary line in the 6th ICS, two 2-cm incisions on the anterior axillary line in the 3rd and 6th ICS, respectively. The surgeon stood on the dorsal side of the patient when performing the operation. Pulmonary wedge resection was carried out first, followed by thoracoscopic thymectomy/TCR. The diagnosis of all the lesions was confirmed by intraoperative frozen section.

Results

Four patients underwent thoracoscopic lobectomy and thymectomy. One of the patients with central NSCLC involving both the bronchus and main pulmonary artery underwent thoracoscopic bronchovascular sleeve lobectomy combined with TCR. The other four patients received wedge resection of the pulmonary nodules and thymectomy (n=3)/TCR (n=1). The operation lasted from 35-480 min (median, 110 min). Intra-operative blood loss ranged from 20-380 mL (median, 120 mL). No blood transfusion was

Table 2 Detailed information of the operation, post-operative course and follow-up

No.	Surgical type	Time of Op (min)	Blood lose (mL)	Complication	Drainage (days)	PLOS (days)	Diagnosis		Subsequent treatment	Follow-up (months)	Current status
							Pulmonary	Thymus			
1	WR + T	60	20	No	2	3	ADC (T1aN0M0)	Thymoma, type A	No	28	Alive
2	L + T	85	380	Pneumonia	4	6	SCC (T3N2M0)	Thymic cyst	Chemotherapy	29	Alive
3	L + TCR	480	300	No	5	7	SCC (T2aN2M0)	Thymic cyst	Chemotherapy	14	Dead
4	L + T	125	120	Pneumonia	8	9	SCC (T2aN0M0)	Thymic cyst	Chemotherapy	18	Alive
5	L + T	110	50	No	4	6	ADC (T1aN0M0)	Thymoma, type AB	No	25	Alive
6	L + T	150	150	No	4	5	ADC (T2aN2M0)	Thymic hyperplasia	Chemotherapy	14	Dead
7	WR + TCR	35	50	No	1	3	IPT	Thymoma, type B1	No	41	Alive
8	WR + T	50	200	No	3	4	IL	Thymoma, type A	No	13	Alive
9	WR + T	120	30	No	2	3	IPT	Thymic hyperplasia	No	6	Alive

WR, wedge resection; T thymectomy; L, lobectomy; TCR, thymic cyst resection; Op, operation; PLOS, post-operative length of stay; ADC, adenocarcinoma; SCC, squamous cell carcinoma; IPT, inflammatory pseudotumor; IL, indolent lymphoma.

needed. There was no conversion to thoracotomy.

The patients stayed in the intensive care unit (ICU) for the first 12 h after surgery and were transferred to the general ward then. Two patients developed post-operative pneumonia without mortality. These patients were discharged home within 9 days (median, 5 days) after the operation. All the patients were followed up regularly during a period of 6 to 41 months (median, 18 months). Two of them died from metastatic lung cancer 14 months after surgery. The other patients are alive without recurrence or metastasis currently. Detailed information of the operation and follow-up are listed in *Table 2*.

Discussion

A few patients may suffer from synchronous thymic and pulmonary lesions. However, the management of this problem remains a challenge due to the lack of case series and surgical guidelines. Both the thymus and the lungs lie in anatomically adjacent compartments, and this makes a simultaneous resection of the lesions arising from these two sites technically feasible (3,4,6). The operation can be successfully carried out through thoracotomy or the thoracoscopic approach. In the past decade, video-assisted thoracoscopic surgery (VATS) has become a mature technique for the resection of both thymic and pulmonary diseases. There is mounting evidence suggesting that this new technique is superior to open thoracotomy in many aspects, like shorter hospital stay and duration of pleural drainage with similar or even improved oncological results (7-11). In light of these advantages, we

prefer to choose the mini-invasive approach for patients with thymic or pulmonary lesions when surgical intervention is required, even for patients with synchronous diseases. Herein, we try to summarize our preliminary experience and results of the simultaneous thoracoscopic operation for this group of patients.

Thymoma has been found to be associated with an increased risk of synchronous or asynchronous malignancy, including lung cancer (1,2). The histologic diagnosis of the pulmonary lesions in our case series finally identified three cases of adenocarcinoma, three cases of squamous cell carcinoma and one case of indolent lymphoma. Only two cases were confirmed as benign pulmonary lesions. Among the seven patients with lung malignancies, four had thymic cyst, two had thymoma, and the other patient was diagnosed as thymic hyperplasia. Whether thymic cyst is associated with lung cancer is unknown. However, these results prompt us pay attention to this group of patients. In patients with pulmonary nodules and thymic abnormalities, no matter thymoma, thymic cyst or hyperplasia, the presence of synchronous lung cancer should be taken into account when making treatment decisions.

Surgery is the most preferred and effective treatment option for patients with thymic tumor (12). All the patients with thymic tumors should undergo en bloc resection of the tumor if there were no surgical or oncological contraindications. Surgical resection also provides the best chance to cure patients with NSCLC. Based on this, we considered surgery as a reasonable choice for patients with synchronous thymic and pulmonary neoplasm. The decision

to perform simultaneous thoroscopic resection of the two lesions was made after carefully assessing chest CT scan and patient's general status. In most cases, thoroscopic thymectomy can be accomplished through both the left and the right thoracic approach. As such, the location of the pulmonary lesion became a decisive factor for the choice of surgical approach. The operations were carried out on the ipsilateral side of the pulmonary lesions.

Another problem should be considered is the setup of surgical ports. The same as many centers, we apply different incisions for thoroscopic lobectomy and thymectomy. Thymectomy is usually carried out with the patient placed in the semi-decubitus position to ease the operation while a lateral decubitus position is better for lung surgery. In addition, when performing VATS lung surgery, the distance between each port is longer than that for thymectomy. The ports of thoroscopic thymectomy are all placed on the anterolateral chest wall. Therefore, a careful consideration upon the surgical approach is required for patients with concomitant pulmonary and thymic diseases before surgery. For this group of patients, the incisions were mainly decided according to the complexity of the surgical procedure. If a lobectomy was planned before surgery, we applied the ports of routine pulmonary resection. When pulmonary wedge resection was foreseen upon preoperative assessment, thymic incision was adopted. Pulmonary resection was carried out first in every patient, followed by intraoperative frozen section to confirm the diagnosis. The position of the patient was changed when performing different operations to get better exposure, so did the position of the surgeons.

The safety of the operation is always the primary concern. However, for the lack of clinical data, the application of simultaneous thoroscopic operation for patients with synchronous pulmonary and thymic diseases remains undetermined. None of our patients suffered from severe operative complications, and no conversion to thoracotomy was required. Two patients had postoperative pneumonia without mortality. Both of the reported cases in the literature also had uneventful recovery after a simultaneous thoroscopic operation (3,4). Additionally, this procedure may save the medical costs for these patients for both of the lesions were removed during a single-staged surgical procedure. However, a further comparative study is needed to confirm the advantages of this procedure.

Conclusions

In summary, although the management of coexisting

thymic and pulmonary lesions occurring in a patient remains a challenge due to the lack surgical guidelines, our preliminary data show that simultaneous thoroscopic resection of pulmonary and thymic lesions is safe and feasible for carefully selected patients. The decision of choosing an ideal surgical approach based on preoperative assessment is essential to ensure the safety of the operation.

Acknowledgements

The authors greatly appreciate the assistance of the staff of the Department of Thoracic Surgery, West China Hospital, Sichuan University, China, and thank them for their efforts.

Footnote

Conflicts of Interest: The authors have no conflicts of interest to declare.

References

1. Pan CC, Chen PC, Wang LS, et al. Thymoma is associated with an increased risk of second malignancy. *Cancer* 2001;92:2406-11.
2. Welsh JS, Wilkins KB, Green R, et al. Association between thymoma and second neoplasms. *JAMA* 2000;283:1142-3.
3. Xie D, Xie H, Zhu Y, et al. Simultaneous video-assisted thoroscopic surgery sleeve lobectomy and thymectomy. *Interact Cardiovasc Thorac Surg* 2014;19:313-4.
4. Dolci G, Dell'Amore A, Asadi N, et al. Synchronous thymoma and lung adenocarcinoma treated with a single mini-invasive approach. *Heart Lung Circ* 2015;24:e11-3.
5. Patella M, Anile M, Vitolo D, et al. Synchronous B3 thymoma and lung bronchoalveolar carcinoma. *Interact Cardiovasc Thorac Surg* 2011;12:75-6.
6. Liu L, Che G, Pu Q, et al. A new concept of endoscopic lung cancer resection: Single-direction thoroscopic lobectomy. *Surg Oncol* 2010;19:e71-7.
7. Cao C, Manganas C, Ang SC, et al. Video-assisted thoracic surgery versus open thoracotomy for non-small cell lung cancer: a meta-analysis of propensity score-matched patients. *Interact Cardiovasc Thorac Surg* 2013;16:244-9.
8. Yan TD, Black D, Bannon PG, et al. Systematic review and meta-analysis of randomized and nonrandomized trials on safety and efficacy of video-assisted thoracic surgery lobectomy for early-stage non-small-cell lung cancer. *J Clin Oncol* 2009;27:2553-62.
9. Lee PC, Nasar A, Port JL, et al. Long-term survival after

- lobectomy for non-small cell lung cancer by video-assisted thoracic surgery versus thoracotomy. *Ann Thorac Surg* 2013;96:951-60; discussion 960-1.
10. Maniscalco P, Tamburini N, Quarantotto F, et al. Long-term outcome for early stage thymoma: comparison between thoracoscopic and open approaches. *Thorac Cardiovasc Surg* 2015;63:201-5.
 11. Liu TJ, Lin MW, Hsieh MS, et al. Video-assisted thoracoscopic surgical thymectomy to treat early thymoma: a comparison with the conventional transsternal approach. *Ann Surg Oncol* 2014;21:322-8.
 12. Benveniste MF, Korst RJ, Rajan A, et al. A practical guide from the International Thymic Malignancy Interest Group (ITMIG) regarding the radiographic assessment of treatment response of thymic epithelial tumors using modified RECIST criteria. *J Thorac Oncol* 2014;9:S119-24.

Cite this article as: Lin F, Xiao Z, Mei J, Liu C, Pu Q, Ma L, Liao H, Guo C, Zhu Y, Zhao Y, Li C, Li J, Liu L. Simultaneous thoracoscopic resection for coexisting pulmonary and thymic lesions. *J Thorac Dis* 2015;7(9):1637-1642. doi: 10.3978/j.issn.2072-1439.2015.09.09