



# Chest wall reconstruction after the Clagett procedure and other types of open-window thoracostomy: a narrative review

Alieske Kleeven<sup>1^</sup>, Seth Rianna P. van der Hel<sup>1</sup>, Yasmine M. J. Jonis<sup>1^</sup>, Jairo J. A. Profar<sup>1</sup>, Jean H. T. Daemen<sup>2^</sup>, Erik R. de Loos<sup>2^</sup>, René R. W. J. van der Hulst<sup>1^</sup>, Shan Shan Qiu<sup>1^</sup>

<sup>1</sup>Department of Plastic, Reconstructive and Hand Surgery, Maastricht University Medical Center, Maastricht, the Netherlands; <sup>2</sup>Division of General Thoracic Surgery, Department of Surgery, Zuyderland Medical Center, Heerlen, the Netherlands

**Contributions:** (I) Conception and design: SS Qiu, ER de Loos, JHT Daemen, A Kleeven; (II) Administrative support: SRP van der Hel, YMJ Jonis, JJA Profar; (III) Provision of study materials or patients: None; (IV) Collection and assembly of data: A Kleeven, SS Qiu; (V) Data analysis and interpretation: A Kleeven; (VI) Manuscript writing: All authors; (VII) Final approval of manuscript: All authors.

**Correspondence to:** Shan Shan Qiu, MD, PhD. Department of Plastic, Reconstructive and Hand Surgery, Maastricht University Medical Center, P. Debyelaan 25, 6229 HX Maastricht, the Netherlands. Email: shanshan.qiushao@mumc.nl.

**Background and Objective:** The Clagett procedure is one of the last treatment options for chronic stage pleural empyema. It involves the formation of an open-window in the thoracic wall to allow for continuous drainage and irrigation of the pleural cavity. Once the empyema has been resolved, reconstruction of the chest wall is sometimes challenging. This review aims to identify and summarize the options for reconstructing soft tissue defects of the chest wall following the Clagett procedure and other types of open-window thoracostomy.

**Methods:** A narrative review was performed of the literature on PubMed, Cochrane Library, ClinicalTrials.gov, and Google Scholar, including all relevant studies published until January 2023.

**Key Content and Findings:** This review contains an overview of the reconstruction methods and the outcomes of the included studies on reconstructive options after the Clagett procedure and other types of open-window thoracostomy. A subdivision was made based on reconstruction type: pedicled flaps, free flaps, and the use of a vacuum-assisted closure (VAC) device. The advantages of pedicled flaps are reliable vascularization, better tissue match, reduced scarring, and shorter operation time compared to free flaps. However, when pedicled flaps are not available due to damage during previous surgeries or offer insufficient volume to obliterate the cavity, free flaps might be a solution.

**Conclusions:** In cases where an open-window thoracostomy necessitates chest wall reconstruction, a pedicled flap is the preferred choice, followed by free flaps. Additionally, vacuum-assisted negative pressure wound therapy (VANPWT) techniques have shown potentially promising results (as an adjunct to surgical treatment).

**Keywords:** Empyema; Clagett; open-window thoracostomy; reconstruction

Submitted Apr 24, 2023. Accepted for publication Nov 07, 2023. Published online Dec 04, 2023.

doi: 10.21037/jtd-23-684

View this article at: <https://dx.doi.org/10.21037/jtd-23-684>

<sup>^</sup> ORCID: Alieske Kleeven, 0000-0002-2905-653X; Yasmine M. J. Jonis, 0009-0002-7508-8986; Jean H. T. Daemen, 0000-0002-4878-3951; Erik R. de Loos, 0000-0001-6313-2658; René R. W. J. van der Hulst, 0000-0002-3904-118X; Shan Shan Qiu, 0000-0002-0616-9566.

## Introduction

### *Background*

Pleural empyema refers to pus-filled pockets in the pleural cavity, with clinical features of dyspnea, fever, and chest discomfort (1). The American Thoracic Society recognizes three stages of pleural empyema based on the duration and severity of infection, namely: the exudative, fibrinopurulent, and organizational stage (2,3). The acute exudative stage describes parapneumonic effusion, while the intermediate fibrinopurulent stage describes complicated parapneumonic effusion where the pleural fluid becomes purulent. Here, pleural cavity inflammation may result in compromised lung expansion (1). Clinical studies have reported mortality rates of 20% to 30% for patients with pleural empyema (4). When empyema lasts longer than 4 weeks or is recurrent, it is classified as chronic empyema (5). To prevent chronic empyema, the primary treatment of early-stage pleural empyema may involve the administration of antibiotics and tube thoracostomy. Non-surgical therapeutic options include chest cavity irrigation, postural drainage, and administration of intrapleural fibrinolytics, such as tissue plasminogen activator (tPA) (6,7). Nonetheless, surgical evacuation remains the first choice of treatment. Chronic empyema is characterized by the organization and thickening of the pleural fluid. The migration of fibroblasts into the pleural cavity forms a pleural peel, which may result in an entrapped lung (1,5). Empyema may also occur in association with bronchopleural fistula. The morbidity associated with bronchopleural fistula varies between 25% and 71%. Treatment often involves primary closure with the use of flaps. Additionally, the use of airway stents, coils and fibrin glue have been described (8-10).

### *Rationale*

Chronic empyema generally requires surgical intervention (5). Classically, an open approach via thoracotomy was used for adequate drainage and debridement of the pleural cavity. During the last two decades, minimally invasive thoracic surgery made its entrance and is currently widely used for empyema treatment as well. Nowadays, most surgeons use a multiportal video-assisted thoracoscopic surgery (VATS) approach, but even a less invasive technique as uniportal VATS safely allows for adequate treatment via one small incision of just a few centimeters (6,11). Despite these advanced treatment options, which are successful in the

vast majority of cases, there are still circumstances where chronic or recurrent empyema necessitates an open-window thoracostomy. For the latter, there are several techniques, such as the Eloesser or Clagett method, that essentially amount to the same principle: a pleural window is created allowing for open drainage and packing of the cavity (5,12).

The Clagett procedure, named after inventor Dr. Oscar Theron 'Jim' Clagett, presents two stages. In the first stage, an open chest wall window is made to drain and irrigate the empyema cavity, followed by a period of daily dressing changes, irrigation, and sometimes the use of a vacuum-assisted closure (VAC)-device (13,14). It is expected that the cavity will subsequently become smaller (15). Once the empyema is resolved, the wound may close spontaneously. This is mainly dependent on the surgical technique that was used and the degree of the chest wall defect (15). If spontaneous closure does not occur after several months and there is no recurrent disease, efforts can be made to close the defect, if the patient's condition allows. This constitutes the second procedure (16).

When primary wound closure is not possible or insufficient to obliterate the pleural cavity, reconstruction of the chest wall is indicated (16). This is typically performed by a reconstructive plastic surgeon, and aims to restore the anatomical integrity, stability, and appearance of the chest wall. Defects greater than five centimeters in diameter or encompassing more than four ribs should be reconstructed. This should be done to avoid lung herniation, paradoxical breathing, and respiratory failure (17,18). Skin, muscle, and bone autografts, homografts, and allografts may be used in addition to metal plates and prostheses to accomplish reconstruction (17). The muscles used are chosen by considering the damage caused by previous operations (16).

### *Objective*

The purpose of this narrative review is to present an overview of the options to reconstruct soft tissue defects of the chest wall after the Clagett procedure and other types of open-window thoracostomy. Since the techniques for open-window thoracostomy are quite similar (12), the presented reconstructive options can be generally applied. This review also includes four articles in which reconstruction was performed after tube thoracostomy, where no open-window was created (19-22). However, these involved complex cases where a large residual pleural space was present, requiring a pedicled or free flap reconstruction to completely obliterate the dead space. Although these cases did not involve a large

**Table 1** The search strategy summary

Items	Specification
Date of search	30/01/2023
Databases and other sources searched	PubMed, Cochrane Library, ClinicalTrials.gov, and Google Scholar
Search terms used	“Empyema” [MeSH], “Thoracic wall” [MeSH], “Thoracostomy” [MeSH], “Clagett”, “Clagett procedure”, “Clagett thoracostomy”, “Modified Clagett procedure”, “Clagett open-window thoracostomy”, “Thoracostomy”, “Fenestration of pleura”, “Pleural fenestration”, “Clagett fenestration”, “Clagett fenestration of pleural window”, “Intrathoracic defect”, “Omentum” [MeSH], “Myocutaneous flap” [MeSH], “Chest wall reconstruction”, “Chest-wall reconstruction”, “Thoracic wall reconstruction”, “Loco-regional flaps”, “Pectoralis major flap”, “Thoracoacromial artery muscle perforator flap”, “Rectus abdominis flap”, “Omentum flap”, “Superior epigastric artery perforator flap”, “SEAP flap”, “SEAP”, “Latissimus dorsi flap”, “Latissimus dorsi musculocutaneous flap”, “Deep inferior epigastric perforator flap”, “DIEP flap”, “DIEP”, “Anterolateral thigh flap”, and “ALT flap”. Filters: English, Dutch, humans
Timeframe	1986–2023
Inclusion and exclusion criteria	Inclusion: all available studies, written in English or Dutch, where patient cases were presented, i.e., randomized controlled trials, prospective, retrospective, and comparative studies, case series, and case reports were considered  Exclusion: papers that were not in English or Dutch. Papers of which no full text was available
Selection process	The literature review was performed by two researchers. Differences were discussed and conferred to obtain consensus. When no consensus could be obtained, a third reviewer was consulted

MeSH, Medical Subject Headings; SEAP, superior epigastric artery perforator; DIEP, deep inferior epigastric perforator; ALT, anterolateral thigh.

thoracic wall defect, these cases were nevertheless included, since the reconstruction methods may be applicable to fill large cavities after open-window thoracostomy, possibly in combination with another flap. We present this article in accordance with the Narrative Review reporting checklist (available at <https://jtd.amegroups.com/article/view/10.21037/jtd-23-684/rc>).

## Methods

A literature review was performed on articles in PubMed, Cochrane Library, ClinicalTrials.gov, and Google Scholar in January 2023 to identify published papers on reconstructive options after the Clagett procedure, using the terms stated in *Table 1*.

Articles on open-window thoracostomy in general were also reviewed, since most articles were written by plastic surgeons and the technique used for open-window thoracostomy was not always specified.

The search resulted in 412 papers that after applying the filters (English, Dutch, humans) resulted in 335 papers. All articles were screened on title and abstract by one author (A.K.), which resulted in 72 articles. An additional

27 articles were added for review, based on expert opinion, following hand-searching on Google Scholar by one author (S.S.Q.). The articles considered relevant were then selected by two authors (A.K. and S.S.Q.) based on the full text. Two articles were excluded because the full text was not available. Finally, after review and selection consensus, 21 papers were included in this narrative review. The search and selection resulted mainly in case reports and case series. We excluded papers that were not in English or Dutch. A single article in French and one in Spanish were included since these were also (partly) available in English, which made understanding the articles possible.

## Results: reconstructive options after the Clagett procedure and other types of open-window thoracostomy

Since the first chest wall reconstruction surgery in 1906 was described, a variety of reconstructive techniques has arisen (17). An overview of the patient characteristics, reconstruction methods, and the outcomes of the studies considered in this review are presented. A subdivision was made based on reconstruction type: pedicled flaps, free

flaps, and the use of a VAC-device.

The following literature is quite dated, which may be due to the fact that the use of an open-window thoracostomy is required less often nowadays. This may be because of the decline in the number of patients contracting pneumonia, which is the main cause of empyema, as well as an improvement in treatment options (23,24).

### *Pedicled flaps (Table 2)*

The results of the articles in this review on pedicled flaps are as follow: ten studies with a total of 161 patients used pedicled flaps to reconstruct the chest wall. Most patients (n=72) suffered from post-tuberculosis empyema, followed by post-pneumonectomy (n=35) and post-lobectomy (n=17) empyema.

The studies reported that pedicled flaps can be a reliable option due to their excellent blood supply and are therefore often the first choice of reconstruction (20,21,25-27,31).

In the included articles, 134 patients recovered without notable complications. The most common complication was abdominal donor-site related (n=13), followed by (partial) recurrence of empyema (n=8), requiring a second Clagett procedure in one patient. Then significant air-leakage (n=2), requiring re-thoracotomy in one patient, followed by death by sepsis (n=2), and partial flap necrosis (n=1) (Table 2). The omental flap was applied in most patients (n= 82) in the selection of studies in this review (19-21,25-31).

In a long-term follow-up study by Okumura *et al.* [2005] clinical success was achieved in 82.6% (n=23), using a pedicled omental flap. Clinical success was defined as an empyema space that was cured without dead space or infection 6 months postoperatively (29). One of the larger studies in this review was by Duan *et al.* [1999]. In this study, 50 patients underwent one-stage pedicled omentum transplantation to treat chronic empyema after initial tube thoracostomy. The intervention was successful in 93.1% and the closure rate of the bronchopleural fistula was 89.5%. These high percentages may be attributed to the fact that the patients had previously undergone tube thoracostomy and not an open-window thoracostomy. According to Duan *et al.*, the high success rate was due to the formation of highly vascularized adhesions when using the omentum, providing a rich blood supply, which aids in clearing the infection. In general, it also offers sufficient volume to obliterate the dead space (21). However, the volume of the omentum may be insufficient in completely obliterating the cavity in malnourished patients and in patients who

underwent previous abdominal surgery (29). Furthermore, a risk of herniation and the formation of larger hematomas of the abdominal organs must be considered before choosing for this procedure (31).

Other reconstructive options using pedicled flaps based on the muscles present in the thoracic wall such as the latissimus dorsi flap (n=23), the serratus anterior flap (n=17), and in two other cases, a combination of the two, were described. According to Belmahi *et al.* [2008], these flaps can be utilized to close bronchopleural fistulae due to their anatomical proximity. A prerequisite for using the ipsilateral latissimus dorsi and serratus anterior muscles is that the muscles and their pedicles are intact and not damaged. When damaged, the contralateral latissimus dorsi muscle can be harvested as a free flap (27). In a study by Seify *et al.* [2007] the serratus and latissimus dorsi muscle flaps were the most frequently used flaps, among other things because of their ability to reach any place in the pleural cavity. The rectus abdominis muscle (RAM) flap was used in three cases. In one of these three cases, partial flap necrosis occurred, requiring local flap closure. This was the only flap loss reported in this series (n=55) (20).

Another case series by Serletti *et al.* [1996] described the use of the de-epithelialized transverse rectus abdominis myocutaneous (TRAM) flap based on the superior epigastric vessels in four cases. This reconstruction method was appropriate in patients with inadequate local musculocutaneous flaps for reconstruction due to previous surgeries. The advantages of this flap were its volume and long vascular pedicle that reached to the thoracic wall. Furthermore, obliteration of the dead space in their patients could not have been achieved using only a single local flap. However, it should be considered that this operation requires maintaining a flexed position of the waist several days postoperatively, with high risk of atelectasis and pneumonia development. Due to the severity of such a procedure, the prognosis of the patient should be carefully considered (30).

Other local flaps that have been used to a lesser extent were the paraspinous (n=4), pectoralis (n=3), and intercostal muscle flaps (n=3), the latter two were mainly used in addition to other flaps. Kamiyoshihara *et al.* [2017] described three cases using a pedicled paraspinous muscle flap. They reported volume maintenance even in malnourished patients. This flap could be used bilaterally whenever a larger volume was needed and it was particularly indicated to fill posterior pleural cavities, though also limited in its ability to solely fill this region due to its arc

Table 2 Pedicled flaps: characteristics of the included literature

Reference	Country/ region	Type of study	Population			Etiology of empyema	BPF (n=1)	Type of fenestration	Type of reconstruction	Follow-up time (months)	Outcomes	Complications
			Numbers	Age (years), median [range]	Sex ratio, n (male/ female)							
Kamiyoshihara, 2017, (25)	Japan	Case series	3	72 [63–78]	1/2	1 (n=3)	1	Open window thoracostomy (n=1)	Paraspinous muscle flap	NR	NR	NR
Celik, 2016, (19)	Turkey	Case report	1	50	1/0	2	NR	Tube thoracostomy (n=1)	Omental flap with serratus muscle flap	NR	NR	None
Takeuchi, 2012, (26)	Japan	Case report	1	64	1/0	1	1	Open window thoracostomy NOS (n=1)	Paraspinous muscle flap (including erector spinae muscles)	12	No reduction in muscle strength (n=1) No spinal deformation (n=1)	None
Belmahi, 2008, (27)	Maroc	Case series	12	NR [25–45]	12/0	2 (n=12), 3 (n=8)	NR	Open window thoracostomy NOS (n=12)	Ipsilateral latissimus dorsi muscle flap (n=6) Ipsilateral latissimus dorsi muscle flap combined with serratus anterior muscle flap (n=2) Free contralateral latissimus dorsi muscle flap (n=3) Free contralateral latissimus dorsi muscle flap combined with serratus anterior muscle flap (n=1)	36 (mean)	Recurrence of empyema or BPF (none)	None
Seify, 2007, (20)	USA	Retrospective study	55	62 [39–77]	42/13	1 (n=13), 2 (n=16), 4 (n=9), 5 (n=17)	20	Eloesser window thoracostomy (n=27) Tube thoracostomy with decortication (n=2)	Serratus anterior muscle flap (n=16, 23 flaps) Latissimus dorsi muscle flap (n=16, 18 flaps) Pectoralis muscle flap (n=3) Intercostal muscle flap (n=3) RAM flap (n=3) Omental flap (n=1)	NR	Recurrence of empyema (n=2)	Death by sepsis POD10 (n=1) Partial flap necrosis (rectus abdominis flap) (n=1)
Pichler, 2006, (28)	Germany	Case report	1	75	1/0	3	1	Open window thoracostomy NOS with decortication (n=1)	Ipsilateral latissimus dorsi muscle flap with skin transplant (n=1)	NR	Patient recovered well and the septic process diminished rapidly	NR
Okumura, 2005, (29)	Japan	Retrospective study	23	58 [21–72]	20/3	3 (n=23)	16	Open window thoracostomy NOS (n=6)	Omental flap with/without muscle flap (n=11) Omental flap with partial thoracoplasty (n=12)	6	Clinical success (n=19) Deaths in remote period by respiratory failure (n=5) No significant change in vital capacity and FEV1	Death (muscle flap infection and sepsis) (n=1) Ileus (n=3) Gastrointestinal bleeding (n=1) Minor abdominal complications (n=6)

Table 2 (continued)

Table 2 (continued)

Reference	Country/ region	Type of study	Population			Etiology of empyema	BPF (n=1)	Type of fenestration	Type of reconstruction	Follow-up time (months)	Outcomes	Complications
			Numbers	Age (years), median [range]	Sex ratio, n (male/ female)							
Duan, 1999, (21)	China	Comparative study	50	38 [15–58]	35/15	2 (n=2), 3 (n=35), 6 (n=13)	32	Tube thoracostomy (n=50) with modified decortication (n=38)	One-stage omental flap (n=50)	102 (mean)	Recurrence of empyema (n=2)  Good control of septic focus (n=47)  Operation successful in 93.1% Closure rate of BPF 89.5%	Air leak POD1 (n=2) requiring re-thoracotomy (n=1)  Coma (7 days) due to accidental diazepam overdose (n=1)  Abdominal wound dehiscence (n=1)
Serletti, 1996, (30)	USA	Case series	4	68 [58–72]	2/2	2 (n=4)	NR	Clagett window thoracostomy (n=1)  Eloesser window thoracostomy (n=1)  Open-window thoracostomy NOS (n=1)  No open window thoracostomy before reconstruction, Clagett window thoracostomy after reconstruction (n=1)	De-epithelialized TRAM flap (n=4)	35 (median)	Recurrence of empyema (n=1)  Healing of abdominal donor site without significant functional deficits (n=4) Obliteration of previous tract (n=4)	Recurrent loculation requiring a second Clagett procedure (n=1)  Incarcerated hernia requiring a small bowel resection (n=1)
Shirakusa, 1990, (31)	Japan	Case series	11	65 [32–76]	9/3	7 (n=6), 8 (n=5)	7	Open window thoracostomy NOS (n=6)	One-stage omental flap (n=1)  Two-stage omental flap (n=6)	NR	Recurrence of empyema (n=1)  Partial recurrence of empyema (n=2)	Subacute ileus (n=1)

Etiology of empyema: 1, post-lobectomy; 2, post-pneumonectomy; 3, post-tuberculosis/tuberculous; 4, prophylactic post-pneumonectomy or post-lobectomy; 5, no surgical resection; 6, bacterial/abscess; 7, aspergillus; 8, post-operative acute empyema. BPF, bronchopleural fistula; NR, not reported; NOS, not otherwise specified; POD, postoperative day; RAM, rectus abdominis muscle; FEV1, forced expiratory volume in 1 second; TRAM, transverse rectus abdominis myocutaneus.



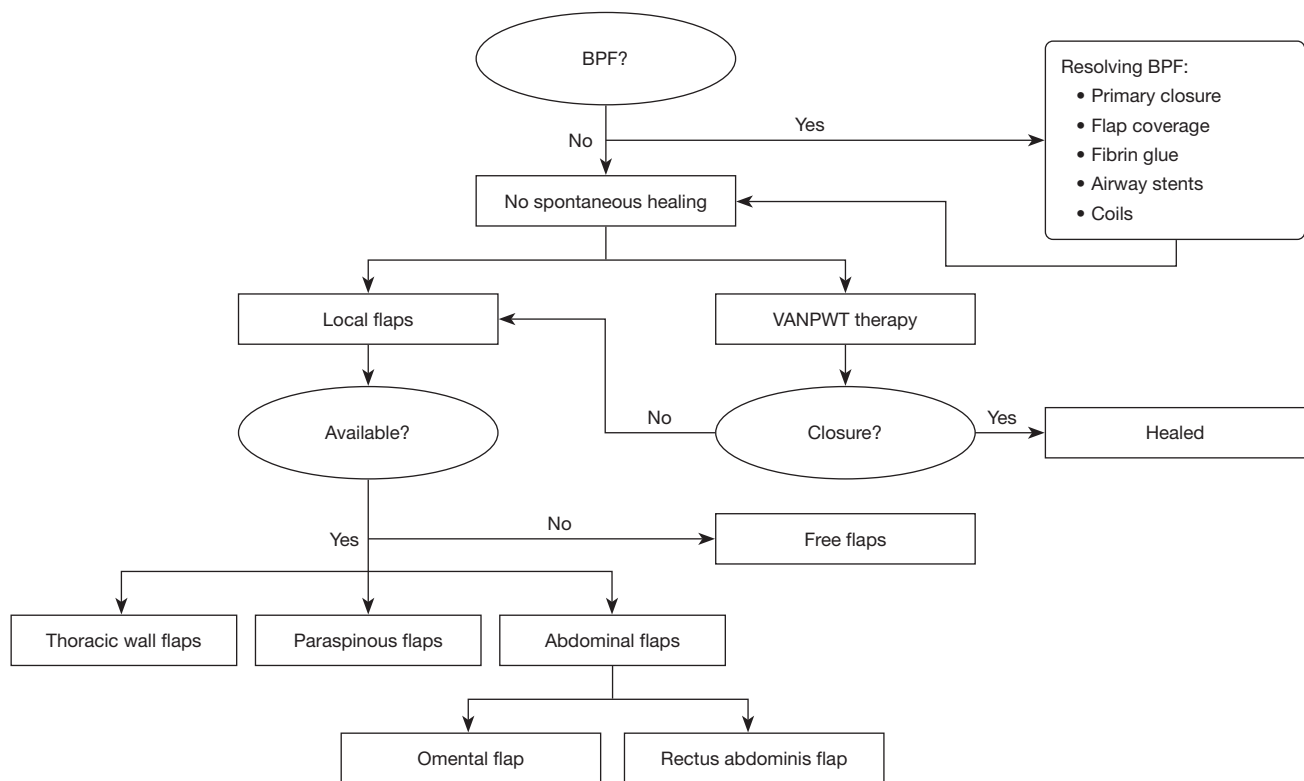

**Figure 1** Flowchart: systematic approach for choosing a method for reconstructing the thoracic wall after open-window thoracostomy. BPF, bronchopleural fistula; VANPWT, vacuum-assisted negative pressure wound therapy.

of rotation. Moreover, little is known about the long-term effects on posture, especially with unilateral cases. They concluded that this muscle flap was best regarded as a supportive factor as a plombage material (25). Takeuchi *et al.* [2012] also presented a case report in which a paraspinous muscle flap including erector spinae muscles was utilized. They reported that flap elevation was easy and less invasive, but that the arc of rotation was limited and that there was a risk of spinal deformation when too much of the erector spinae muscles was harvested (26).

In summary, the primary advantage of pedicled flaps is their reliable vascularization (20,21,25-27,31). Additional advantages include superior tissue match, reduced scarring, and shorter operation time in comparison to free-flap reconstruction (32). In general, a pedicled flap should be preferred whenever possible, this is also shown in the flowchart (Figure 1) that was made based on the reviewed literature. To maintain the possibility of using a pedicled flap, preservation of the vascular pedicle and knowledge of the anatomy is mandatory (27). An overview of the vascularization of each flap is shown in Table 3.

#### Free flaps (Table 4)

Eight studies described using free flaps for the reconstruction of the chest wall in 27 patients. The patients had post-pneumonectomy (n=17), post-lobectomy (n=3), or post-pneumonic (n=3) empyema. The advantage of using free flaps over pedicled flaps was that they provided a larger amount of donor tissue with sufficient bulk and without pedicle length constraint. However, compared to pedicled flaps, free flap surgeries were longer and more complex procedures, potentially bearing a greater risk of postoperative complications. The reported complications were donor site infection (n=3), hospital-acquired pneumonia (n=2), donor site muscle weakness (n=2), recurrence of empyema (n=1), respiratory failure (n=1), and hematoma (n=1) (Table 4) (13,22,27,33-37).

Most studies described a reconstruction using a contralateral free latissimus dorsi flap (n=13). In a recent retrospective observational cohort study by Allen *et al.* [2022], eight consecutive patients underwent chest wall reconstruction using a single contralateral latissimus dorsi

**Table 3** Vascularization of flaps

Flap	Main vascularization	Location of the source vessels
Paraspinal muscle	Dorsal branches of the intercostal arteries	Lie deep to the thoracic and lumbar fascia
Trapezius muscle	Transverse cervical artery	Posterior inferior neck and superior anterior margin of the muscle
LD muscle	Thoracodorsal artery	Enters the deep surface of the muscle in the posterior axilla 10 cm inferior to the muscle insertion into the humerus
Serratus anterior muscle	Lateral thoracic artery	Direct branch of the axillary artery that runs along the anterolateral surface of the muscle and descends to the level of the fifth intercostal space
Intercostal muscle	(I) Posterior intercostal arteries (T3–T11)	(I) Superior aspect of intercostal space
	(II) Anterior intercostal arteries	(II) Inferior aspect of intercostal space and anterior abdominal wall
Pectoralis major muscle	Thoraco-acromial artery	Emerges below the clavicle and enters the deep surface of the upper border of the muscle at its midpoint
RAM	(I) Superior epigastric artery	(I) Lies beneath the muscle insertion at the costal margin. The pedicle enters the medial to mid-posterior third of the muscle
	(II) Inferior epigastric artery	(II) Lies beneath the muscle origin at the groin. The pedicle enters the lateral muscle 4 cm superior to the fibers of origin
Vastus lateralis	Descending branch of the lateral circumflex femoral artery	Superior one-third of the muscle extending inferiorly along the medial border of the muscle belly
ALT	Perforators of the descending branch of the lateral circumflex femoral artery	The perforators of the pedicle enter the deep fascia between the rectus femoris muscle and the vastus lateralis muscle
DIEP	Perforators of the deep inferior epigastric artery	The perforators enter the deep fascia of the RAM

LD, latissimus dorsi; RAM, rectus abdominis muscle; ALT, anterolateral thigh; DIEP, deep inferior epigastric perforator.

flap that was divided in half. The surgeons preferred the use of free flaps instead of pedicled flaps as it contributed to optimal dead space obliteration and closure of bronchopleural fistulae.

They reported that reconstruction with a free flap was cost-effective compared to lifelong nonsurgical management of residual recalcitrant empyema (13). Tan *et al.* [2016] performed a combined contralateral latissimus dorsi-serratus anterior free flap, when pedicled flaps were unavailable, had insufficient pedicle length, or the omentum was not deemed voluminous enough. The use of a TRAM or deep inferior epigastric perforator (DIEP) flap was unfavorable because of the potential risk of further diminishing respiratory function. The flap combination provides a pedicle with sufficient length to allow for a deep intrathoracic flap inset. Drawbacks of this approach are the need for intraoperative repositioning of the patient and the risk of scapula alata. The latter, however, can be prevented by sparing the upper digitations of the serratus anterior muscle (33).

Walsh *et al.* [2011] performed four free RAM flaps and two free gracilis muscle flaps, with satisfactory results. They proposed to use free flaps for large defects, beyond reach for local pedicled flaps, or when previous pedicled flaps have failed (35).

Takanari *et al.* [2010] reported that single-free flap reconstructions may not be suitable for patients with cachexia. Therefore, the combination of a RAM flap with a pedicled pectoralis major flap was used in four patients with favorable results. The RAM flap can include a large skin paddle of which the excess skin surrounding the paddle can be de-epithelialized and used to fill the dead space (36). Another case report by Rand *et al.* [2000] combined a free TRAM flap with a pedicled omental flap. The choice for this type of reconstruction was made based on the fact that the patient had redundant abdominal tissue, while local muscles were unavailable or provided insufficient volume (37).

Tsai *et al.* [2010] utilized the anterolateral thigh combined flap, consisting of vastus lateralis and rectus femoris muscles, in two patients after a tube thoracostomy.



**Table 4** Free flaps: characteristics of the included literature

Reference	Country/ region	Type of study	Population		Etiology of empyema	BPF (n=1)	Type of fenestration	Type of reconstruction	Follow-up time (months), median [range]	Outcomes	Complications	
			Numbers	Age (years), median [range]								Sex ratio, n (male/female)
Allen, 2022, (13)	UK	Retrospective observational cohort study	8	56 [22–76]	6/2	1 (n=3), 2 (n=1), 3 (n=2), 4 (n=2)	4	Open window thoracostomy NOS (n=8)	Free contralateral latissimus dorsi muscle flap with skin paddle divided into two (n=8)	12	Recurrence of empyema (none)  QoL improvement (n=7)	Donor site infection requiring drainage (n=2)  HAP (n=2)  Hematoma (n=1)
Tan, 2016, (33)	UK	Case report	1	60	1/0	2	NR	Clagett window thoracostomy (n=1)	Free contralateral latissimus dorsi muscle flap combined with serratus anterior muscle flap	NR	Respiratory problems solved (n=1)	NR
Manley, 2013, (34)	UK	Case report	1	65	1/0	2	1	Open window thoracostomy NOS (n=1)	Free ipsilateral DIEP flap	20	Recurrence of BPF or empyema (none)  Functional capacity: 1–2 L/min ambulatory oxygen	Respiratory failure requiring non-invasive ventilation (n=1)  Cellulitis surrounding the flap POD27 requiring AB (n=1)
Walsh, 2011, (35)	USA	Case series	6	63 [34–69]	NR	2 (n=3), 3 (n=1), 5 (n=1), 6 (n=2)	6	Eloesser window thoracostomy (n=NR)	Free RAM flap (n=4)  Free gracilis muscle flap (n=2)	84 [24–168]	Recurrence of empyema or BPF (none)	Donor site seroma (n=1)
Takanari, 2010, (36)	Japan	Case series	4	NR	NR	2 (n=4)	3	Open window thoracostomy NOS (n=4)	Free RAM flap combined with pedicled pectoralis major muscle flap (n=4)	17 [11–24]	Recurrence of empyema (none)  Flap survival (n=4)  Closure of BPF (n=3)	NR
Tsai, 2010, (22)	Taiwan	Case report	2	66, 70	2/0	2 (n=2), 7 (n=1)	1	Resection of the third rib and evacuation of the empyema (n=1)  Tube thoracostomy with decortication (n=1)	Free anterolateral thigh combined flap: vastus lateralis and rectus femoris muscles	6	Recurrence of empyema (n=1)  Obliteration of pleural space defect (n=1)	Mild extension weakness of the left donor thigh (n=2)
Rand, 2000, (37)	USA	Case report	1	55	0/1	2	NR	Clagett window thoracostomy (n=1)	Free omental flap combined with free TRAM flap	18	Recurrence of empyema (none)	None

Etiology of empyema: 1, post-lobectomy; 2, post-pneumonectomy; 3, post-pneumonic; 4, spontaneous pleural effusion; 5, after chest wall resection and radiation; 6, stab wound; 7, post-tuberculosis-tuberculous. BPF, bronchopleural fistula; NOS, not otherwise specified; QoL, quality of life; HAP, hospital-acquired pneumonia; NR, not reported; DIEP, deep inferior epigastric perforator; POD, postoperative day; AB, antibiotics; RAM, rectus abdominis muscle; TRAM, transverse rectus abdominis myocutaneus.

It provided sufficient volume for large cavities. No major complications were reported. However, both patients experienced mild knee extension weakness (22). Lastly, in a case report by Manley *et al.* [2013] a free ipsilateral DIEP flap was used to fill the space and close the pleural window. To prevent further impairment of ventilatory mechanics, a DIEP flap was preferred over the contralateral chest, abdominal muscle, and omental flaps. The TRAM flap was avoided, as it could further diminish ventilatory function, as abdominal muscles would have to be sacrificed. The DIEP flap provided sufficient bulk, had a large skin paddle, and did not cause further functional impairment (34).

### *Pedicled flaps vs. free flaps*

Based on this review, it is difficult to give overall success rates. According to a review by Chen *et al.* [2011] the overall success rates are similar, with pedicled flaps reported at 73% and free flaps at 83–100% (38). However, the success of the reconstruction is heavily contingent on the local status and the patient's general condition. The studies reviewed in this paper collectively suggest that it is essential to evaluate each patient individually to determine the optimal approach based on a multitude of factors. Pedicled and free flaps can be applied if the necessary resources are available, provided that the (reconstructive) surgeon is familiar with the surgical techniques.

### *Vacuum-assisted treatment options (Table 5)*

Vacuum-assisted negative pressure wound therapy (VANPWT), also known as VAC therapy, is a technique to facilitate wound healing and reduce the need for extensive reconstruction. The foam dressings are generally changed every 3 to 4 days (43).

One retrospective cohort study and three case reports presented VANPWT as a method for chest reconstruction. Nishii *et al.* [2021] documented the use of VANPWT in ten patients with thoracic empyema. After an average VANPWT duration of 71.1 days, the cavity could be reconstructed by only using the surrounding muscles, without the necessity for free flaps. Successful closure of the open-window thoracostomy was achieved in nine out of ten patients (39).

Morodomi *et al.* [2014] described continuous negative pressure irrigation and negative pressure fixation to restore thoracic integrity in a 70-year-old patient who underwent fenestration surgery due to thoracic empyema, after a

lobectomy due to tuberculosis (40). Similarly, Munguía-Canales *et al.* [2013] reported the use of VAC therapy in a 21-year-old female patient who underwent an open-window thoracostomy because of post-pneumonic empyema (42). Badreldin *et al.* [2013] reported the use of VAC therapy in addition to a free flap reconstruction to reconstruct the chest wall after multiple failed attempts of open-window thoracostomy (41).

Compared to pedicled or free flaps, VANPWT is a novel technique that might yield promising results. However, validation through large, prospective studies is required. Potential advantages of VANPWT, based on the aforementioned studies, include reduced need for invasive surgery, reduced mortality, and less post-operative complications. In addition, when materials are available, VANPWT might be easier to apply than surgical reconstruction or when surgical reconstruction is not possible. However, the time to recovery might be longer and it is questionable which option is more cost-effective. On the other hand, using VANPWT as an adjunct therapy might shorten the overall treatment duration. Nonetheless, the use of VANPWT is contraindicated in patients with prolonged and/or severe infection (39–42). However, severe infection could be mediated via irrigation treatment as proposed by Morodomi *et al.* (40).

Possible disadvantages of VANPWT include pain syndrome and sponge adherence to the cavity. The risk of hemodynamic complications, bleeding and injury of mediastinal structures can be minimized by applying low negative pressure (up to 125 mmHg) and ensuring viable lung parenchyma serves as a buffer, as is often the case in post-lobectomy empyema (44). The suitability of VANPWT should be evaluated on a case-by-case basis.

### *Limitations*

The included studies are mainly case series and reports based on surgeons' preferences, leading to potential bias. No large-scale prospective or retrospective data was available. Other outcomes such as complication rates, time to discharge, and follow-up were not consistently reported.

### **Conclusions**

To date, the primary method used for surgical chest wall reconstruction after open-window thoracostomy, such as the Clagett procedure, is a pedicled flap. Pedicled flaps provide reliable vascularization and a lower risk of complications.

**Table 5** Vacuum-assisted treatment options: characteristics of the included literature

Reference	Country/region	Type of study	Population			Etiology of empyema	BPF (n=1)	Type of fenestration	Type of reconstruction	Follow-up time (months)	Outcomes	Complications
			Numbers	Age (years), median [range]	Sex ratio, n (male/female)							
Nishii, 2021, (39)	Japan	Retrospective study	10	71 [53–77]	7/3	1 (n=5), 2 (n=1), 3 (n=1), 4 (n=1), 5 (n=1), 6 (n=1)	8	Open window thoracostomy NOS	Negative pressure wound therapy {mean duration 71.1 [4–190] days, change of materials every 3–4 days}	NR	Successful closure of open window thoracostomy with surrounding muscles alone (n=9)	Sepsis (n=2), respiratory failure (n=1), increase of air leakage (n=2)
Morodomi, 2014, (40)	Japan	Case report	1	70	1/0	7, 8	1	Open window thoracostomy NOS	Continuous negative pressure irrigation and negative pressure fixation with intercostal muscle flap	2.5	BPF completely closed	None
Badreldin, 2013, (41)	Germany	Case report	1	75	1/0	9	0	Open window thoracostomy NOS	Vacuum-assisted instillation therapy (5 weeks) with free contralateral latissimus dorsi flap	6	Good wound closure 3D CT-imaging showing satisfactory obliteration of residual space	None
Munguía-Canales, 2013, (42)	México	Case report	1	21	0/1	10	1	Open window thoracostomy NOS	Portable VAC device (92 days in total, change of materials every 4 days)	8	Obliteration of cavity in 92 days	None

Etiology of empyema: 1, post-pneumonic; 2, postoperative bronchial stump fistula; 3, postoperative prolonged air leakage; 4, chest-tube related infection; 5, secondary pneumothorax; 6, liver abscess; 7, post-lobectomy; 8, post-tuberculosis/tuberculous; 9, post-pneumectomy; 10, post-pneumonic in patient with cryptogenic cirrhosis. BPF, bronchopleural fistula; NOS, not otherwise specified; NR, not reported; 3D, three-dimensional; CT, computed tomography; VAC, vacuum-assisted closure.

When pedicled flaps are no longer possible due to damage due to previous surgeries or when a larger volume is needed to obliterate the cavity, free flaps may be a solution. Lastly, though VANPWT techniques are novel, they may offer similar results to pedicled or free flaps, possibly adjunct to surgical reconstruction.

### Acknowledgments

*Funding:* None.

### Footnote

*Provenance and Peer Review:* This article was commissioned by the editorial office, *Journal of Thoracic Disease* for the series “Chest Wall Resections and Reconstructions”. The article has undergone external peer review.

*Reporting Checklist:* The authors have completed the Narrative Review reporting checklist. Available at <https://jtd.amegroups.com/article/view/10.21037/jtd-23-684/rc>

*Peer Review File:* Available at <https://jtd.amegroups.com/article/view/10.21037/jtd-23-684/prf>

*Conflicts of Interest:* All authors have completed the ICMJE uniform disclosure form (available at <https://jtd.amegroups.com/article/view/10.21037/jtd-23-684/coif>). The series “Chest Wall Resections and Reconstructions” was commissioned by the editorial office without any funding or sponsorship. E.R.d.L. and J.H.T.D. served as the unpaid Guest Editors of the series. E.R.d.L. gets consulting fees from Johnson & Johnson for training in uniportal VATS lobectomy. The authors have no other conflicts of interest to declare.

*Ethical Statement:* The authors are accountable for all aspects of the work in ensuring that questions related to the accuracy or integrity of any part of the work are appropriately investigated and resolved.

*Open Access Statement:* This is an Open Access article distributed in accordance with the Creative Commons Attribution-NonCommercial-NoDerivs 4.0 International License (CC BY-NC-ND 4.0), which permits the non-commercial replication and distribution of the article with the strict proviso that no changes or edits are made and the original work is properly cited (including links to both the

formal publication through the relevant DOI and the license). See: <https://creativecommons.org/licenses/by-nc-nd/4.0/>.

### References

1. Iguina MM, Danckers M. Thoracic Empyema. In: StatPearls. Treasure Island: StatPearls Publishing; 2023.
2. Andrews NC. Management of nontuberculous empyema: a statement of the subcommittee on surgery. *Am Rev Respir Dis* 1962;83:935-6.
3. Ricciardi S, Giovanniello D, Carleo F, et al. Which Surgery for Stage II-III Empyema Patients? Observational Single-Center Cohort Study of 719 Consecutive Patients. *J Clin Med* 2022;12:136.
4. Markatis E, Perlepe G, Afthinos A, et al. Mortality Among Hospitalized Patients With Pleural Effusions. A Multicenter, Observational, Prospective Study. *Front Med (Lausanne)* 2022;9:828783.
5. Biswas A, Jantz MA, Penley AM, et al. Management of chronic empyema with unexpandable lung in poor surgical risk patients using an empyema tube. *Lung India* 2016;33:267-71.
6. Redden MD, Chin TY, van Driel ML. Surgical versus non-surgical management for pleural empyema. *Cochrane Database Syst Rev* 2017;3:CD010651.
7. Cameron R, Davies HR. Intra-pleural fibrinolytic therapy versus conservative management in the treatment of adult parapneumonic effusions and empyema. *Cochrane Database Syst Rev* 2008;(2):CD002312.
8. Salik I, Vashisht R, Abramowicz AE. Bronchopleural Fistula. In: StatPearls. Treasure Island: StatPearls Publishing; 2023.
9. Kang B, Myung Y. Treatment of chronic bronchopleural fistula and recurrent empyema using a latissimus dorsi myocutaneous flap: a case report and literature review. *Arch Plast Surg* 2021;48:494-7.
10. Shrestha P, Safdar SA, Jawad SA, et al. Successful closure of a bronchopleural fistula by intrapleural administration of fibrin sealant: a case report with review of literature. *N Am J Med Sci* 2014;6:487-90.
11. van Middendorp LB, Franssen S, Gillissen S, et al. Uniportal video-assisted thoracoscopy is a safe approach in patients with empyema requiring surgery. *J Thorac Dis* 2020;12:1460-6.
12. Reyes KG, Mason DP, Murthy SC, et al. Open window thoracostomy: modern update of an ancient operation. *Thorac Cardiovasc Surg* 2010;58:220-4.
13. Allen LC, Milton R, Bourke G. Multidisciplinary

- reconstructive management of residual recalcitrant empyema cavity: A retrospective observational cohort study. *J Plast Reconstr Aesthet Surg* 2022;75:1057-63.
14. Clagett OT, Geraci JE. A procedure for the management of postpneumonectomy empyema. *J Thorac Cardiovasc Surg* 1963;45:141-5.
  15. Nasreen S, Ali N, Ahmad T, et al. Effect of Circumference of Open Window Thoracostomy on Chest Wall Closure, Pleural Cavity Clearance, and Lung Expansion. *Cureus* 2021;13:e18781.
  16. Massera F, Robustellini M, Pona CD, et al. Predictors of successful closure of open window thoracostomy for postpneumonectomy empyema. *Ann Thorac Surg* 2006;82:288-92.
  17. Sanna S, Brandolini J, Pardolesi A, et al. Materials and techniques in chest wall reconstruction: a review. *J Vis Surg* 2017;3:95.
  18. Ferraro P, Cugno S, Liberman M, et al. Principles of chest wall resection and reconstruction. *Thorac Surg Clin* 2010;20:465-73.
  19. Celik A, Sayan M, Tastepe AI. Omento-myoplasty for postpneumonectomy empyema. *Asian Cardiovasc Thorac Ann* 2016;24:222.
  20. Seify H, Mansour K, Miller J, et al. Single-stage muscle flap reconstruction of the postpneumonectomy empyema space: the Emory experience. *Plast Reconstr Surg* 2007;120:1886-91.
  21. Duan M, Chen G, Wang T, et al. One-stage pedicled omentum majus transplantation into thoracic cavity for treatment of chronic persistent empyema with or without bronchopleural fistula. *Eur J Cardiothorac Surg* 1999;16:636-8.
  22. Tsai YT, Chen CC, Lu HI, et al. Free anterolateral thigh combined flap for chronic postpneumonectomy empyema. *Ann Thorac Surg* 2010;90:651-4.
  23. Garvia V, Paul M. Empyema. In: *StatPearls*. Treasure Island: StatPearls Publishing; 2023.
  24. Dadonaite B, Roser M. Pneumonia. Pneumonia is the leading cause of death for children younger than 5 years. 2019. Available online: <https://ourworldindata.org/pneumonia>
  25. Kamiyoshihara M, Ibe T, Igai H, et al. Paraspinous muscle flap for the treatment of an empyema cavity: three case reports. *Gen Thorac Cardiovasc Surg* 2017;65:297-301.
  26. Takeuchi M, Sakurai H. Paraspinous muscle flap for the treatment of an empyema cavity. *J Plast Reconstr Aesthet Surg* 2012;65:824-6.
  27. Belmahi A, Ouezzani S, El Aziz S. Muscular flaps and reconstructive surgery of empyema: about 12 cases. *Ann Chir Plast Esthet* 2008;53:1-8.
  28. Pichler M, Albrecht J, Padberg W. Chest wall defect and chronic pleural infection: surgical treatment with thoracomyoplasty and open window thoracostomy. *Jpn J Thorac Cardiovasc Surg* 2006;54:402-4.
  29. Okumura Y, Takeda S, Asada H, et al. Surgical results for chronic empyema using omental pedicled flap: long-term follow-up study. *Ann Thorac Surg* 2005;79:1857-61.
  30. Serletti JM, Feins RH, Carras AJ, et al. Obliteration of empyema tract with deepithelialized unipedicle transverse rectus abdominis myocutaneous flap. *J Thorac Cardiovasc Surg* 1996;112:631-6.
  31. Shirakusa T, Ueda H, Takata S, et al. Use of pedicled omental flap in treatment of empyema. *Ann Thorac Surg* 1990;50:420-4.
  32. Saber AY, Hohman MH, Dreyer MA. *Basic Flap Design*. In: *StatPearls*. Treasure Island: StatPearls Publishing; 2022.
  33. Tan HB, Mohan AT, Coonar AS, et al. Creative Use of Contralateral Combined Myocutaneous Free Flap for Empyema Cavity. *Ann Thorac Surg* 2016;101:e1-3.
  34. Manley K, Gelvez S, Meldon CJ, et al. Free deep inferior epigastric perforator flap used for management of post-pneumonectomy space empyema. *Ann Thorac Surg* 2013;95:e83-5.
  35. Walsh MD, Bruno AD, Onaitis MW, et al. The role of intrathoracic free flaps for chronic empyema. *Ann Thorac Surg* 2011;91:865-8.
  36. Takanari K, Kamei Y, Toriyama K, et al. Management of postpneumonectomy empyema using free flap and pedicled flap. *Ann Thorac Surg* 2010;89:321-3.
  37. Rand RP, Maser B, Dry G, et al. Reconstruction of irradiated postpneumonectomy empyema cavity with chain-link coupled microsurgical omental and TRAM flaps. *Plast Reconstr Surg* 2000;105:183-6; discussion 187.
  38. Chen HC, Lo SJ, Kim JH. Management of intrathoracic defects. *Semin Plast Surg* 2011;25:70-7.
  39. Nishii K, Nakajima T, Yamamoto T, et al. Management of thoracic empyema with broncho-pulmonary fistula in combination with negative-pressure wound therapy. *Gen Thorac Cardiovasc Surg* 2021;69:843-9.
  40. Morodomi Y, Takenoyama M, Yamaguchi M, et al. Application of continuous negative pressure irrigation and negative pressure fixation to treat a bronchopleural fistula with thoracic empyema. *J Am Coll Surg* 2014;218:e87-90.

41. Badreldin AM, Bader RD, Hekmat K. Successful management of a massive residual space empyema using intrathoracic vacuum-assisted instillation. *Thorac Cardiovasc Surg* 2013;61:642-5.
42. Munguía-Canales DA, Vargas-Mendoza GK, Alvarez-Bestoff G, et al. Management of pleural empyema with a vacuum-assisted closure device and reconstruction of open thoracic window in a patient with liver cirrhosis. *Arch Bronconeumol* 2013;49:447-9.
43. Agarwal P, Kukrele R, Sharma D. Vacuum assisted closure (VAC)/negative pressure wound therapy (NPWT) for difficult wounds: A review. *J Clin Orthop Trauma* 2019;10:845-8.
44. Gritsiuta AY, Eguchi T, Jones DR, et al. A Stepwise Approach for Postlobectomy Bronchopleural Fistula. *Oper Tech Thorac Cardiovasc Surg* 2020;25:85-104.

**Cite this article as:** Kleeven A, van der Hel SRP, Jonis YMJ, Profar JJA, Daemen JHT, de Loos ER, van der Hulst RRWJ, Qiu SS. Chest wall reconstruction after the Clagett procedure and other types of open-window thoracostomy: a narrative review. *J Thorac Dis* 2023;15(12):7063-7076. doi: 10.21037/jtd-23-684