



# Imaging features and deep learning for prediction of pulmonary epithelioid hemangioendothelioma in CT images

Junfeng Huang<sup>1#</sup>, Shuojia Xie<sup>1,2#</sup>, Junjie Huang<sup>3,4#</sup>, Ziwen Zheng<sup>1</sup>, Zikai Lin<sup>1,2</sup>, Jinsheng Lin<sup>1</sup>, Kailun Tang<sup>1,5</sup>, Mingqiang Meng<sup>6,7</sup>, Yulin Zhao<sup>2</sup>, Wanzhe Liao<sup>2</sup>, Chunping Liu<sup>1</sup>, Yingying Gu<sup>1</sup>, Shiyue Li<sup>1</sup>, Huai Chen<sup>8</sup>, Ruchong Chen<sup>1</sup>

<sup>1</sup>Department of Allergy and Clinical Immunology, National Center for Respiratory Medicine, National Clinical Research Center for Respiratory Disease, State Key Laboratory of Respiratory Disease, Guangzhou Institute of Respiratory Health, The First Affiliated Hospital of Guangzhou Medical University, Guangzhou, China; <sup>2</sup>Nanshan School of Medicine, Guangzhou Medical University, Guangzhou, China; <sup>3</sup>Department of Radiology, The First Affiliated Hospital of Guangzhou Medical University, Guangzhou, China; <sup>4</sup>Department of Medical Imaging, Foshan Hospital of Traditional Chinese Medicine, Foshan, China; <sup>5</sup>Clinical Medical College of Henan University, Kaifeng, China; <sup>6</sup>The School of Biomedical Engineering, Southern Medical University, Guangzhou, China; <sup>7</sup>Guangdong Artificial Intelligence and Digital Economy Laboratory (Guangzhou), Guangzhou, China; <sup>8</sup>Department of Radiology, The Second Affiliated Hospital of Guangzhou Medical University, Guangzhou, China

**Contributions:** (I) Conception and design: S Li, H Chen, R Chen; (II) Administrative support: S Li, H Chen, R Chen; (III) Provision of study materials or patients: S Li, H Chen, R Chen; (IV) Collection and assembly of data: Junfeng Huang, S Xie, Junjie Huang, Z Zheng, K Tang, Z Lin; (V) Data analysis and interpretation: Junfeng Huang, S Xie, Junjie Huang; (VI) Manuscript writing: All authors; (VII) Final approval of manuscript: All authors.

<sup>#</sup>These authors contributed equally to this work.

**Correspondence to:** Ruchong Chen, MD. Department of Allergy and Clinical Immunology, National Center for Respiratory Medicine, National Clinical Research Center for Respiratory Disease, State Key Laboratory of Respiratory Disease, Guangzhou Institute of Respiratory Health, the First Affiliated Hospital of Guangzhou Medical University, 28 Qiaozhong Middle Road, Liwan District, Guangzhou 510120, China. Email: chen\_rch@163.com; Huai Chen, MD. Department of Radiology, The Second Affiliated Hospital of Guangzhou Medical University, 250 Changgang East Road, Guangzhou 510120, China. Email: chenhuai1977@163.com; Shiyue Li, MD. Department of Allergy and Clinical Immunology, National Center for Respiratory Medicine, National Clinical Research Center for Respiratory Disease, State Key Laboratory of Respiratory Disease, Guangzhou Institute of Respiratory Health, the First Affiliated Hospital of Guangzhou Medical University, 28 Qiaozhong Middle Road, Liwan District, Guangzhou 510120, China. Email: lishiyue@188.com.

**Background:** Pulmonary epithelioid hemangioendothelioma (PEH) is a rare vascular tumour, and its early diagnosis remains challenging. This study aims to comprehensively analyse the imaging features of PEH and develop a model for predicting PEH.

**Methods:** Retrospective and pooled analyses of imaging findings were performed in PEH patients at our center (n=25) and in published cases (n=71), respectively. Relevant computed tomography (CT) images were extracted and used to build a deep learning model for PEH identification and differentiation from other diseases.

**Results:** In this study, bilateral multiple nodules/masses (n=19) appeared to be more common with most nodules less than 2 cm. In addition to the common types and features, the pattern of mixed type (n=4) and isolated nodules (n=4), punctate calcifications (5/25) and lymph node enlargement were also observed (10/25). The presence of pleural effusion is associated with a poor prognosis in PEH. The deep learning model, with an area under the receiver operating characteristic curve (AUC) of 0.71 [95% confidence interval (CI): 0.69–0.72], has a differentiation accuracy of 100% and 74% for the training and test sets respectively.

**Conclusions:** This study confirmed the heterogeneity of the imaging findings in PEH and showed several previously undescribed types and features. The current deep learning model based on CT has potential for clinical application and needs to be further explored in the future.

**Keywords:** Pulmonary epithelioid hemangioendothelioma (PEH); imaging features; computed tomography (CT); deep learning

Submitted Mar 21, 2023. Accepted for publication Sep 08, 2023. Published online Feb 23, 2024.

doi: 10.21037/jtd-23-455

View this article at: <https://dx.doi.org/10.21037/jtd-23-455>

## Introduction

Epithelioid hemangioendothelioma (EHE) is a rare vasogenic tumour with an estimated incidence of less than 1 per million people (1). EHE is characterized by the presence of epithelioid or histiocytoid endothelial cells and mainly occurs in the liver, lung and bone (2,3). Pulmonary epithelioid hemangioendothelioma (PEH) was originally named intravascular bronchiolar alveolar tumour (IVBAT), representing 19% of all EHE cases (4). The clinical and imaging features associated with PEH have been reported in a small number of previous studies with small sample sizes (5). The most common manifestation of PEH is bilateral multiple nodules (6), which may appear in many lung diseases and may be easily misdiagnosed as metastatic cancer (7), but the imaging presentation of PEH is diverse and remains unclear (8-10). In the meantime, the clinical diagnosis and management of PEH are difficult due to the lack of typical clinical presentation. The diagnosis of PEH is based on the histopathological diagnosis after a lung biopsy and a positive immunohistochemical staining for vascular endothelial markers such as CD31 (7). Histopathological examination can not only be used to diagnose PEH, but also help to

determine its adverse effects (6). Nevertheless, lung biopsy may increase the risk of tumor-related bleeding in patients with PEH, especially for peripheral lesions (7). These may contribute to delayed diagnosis. Thus, there is an urgent need to gain insight into the imaging features and imaging classification of PEH, as well as to try to establish a new complementary diagnostic tool that can accurately identify PEH from imaging data to enable early cancer diagnosis.

Deep learning, a representative technique of artificial intelligence (AI), has shown great promise for detecting some common diseases based on clinical images, especially in medical image-related disease diagnosis and outcome prediction (11). Deep learning techniques have been utilized in image recognition of thoracic tumors (12). Deep learning models based on computed tomography (CT) to identify lung cancer have been demonstrated with certain advantages (13) and high accuracy at 80–90% (14,15). Therefore, AI-assisted systems may provide support for clinical decision-making on images of suspected PEH, improving diagnostic rates.

The objective of this study is to describe the imaging features of PEH in depth via a retrospective cohort and published cases. On this basis, we further explore the imaging findings that have not clearly been defined and analyze the correlation between imaging features and prognosis. Meanwhile, we attempted to explore the potential value of deep learning models based on CT findings for identifying PEH. We present this article in accordance with the STROBE reporting checklist (available at <https://jtd.amegroups.com/article/view/10.21037/jtd-23-455/rc>).

## Methods

### Patients

We retrospectively evaluated patients who with were diagnosed PEH and underwent CT at Guangzhou Institute of Respiratory Health from September 2011 to December 2021. The inclusion criteria were as follows: (I) each patient was examined by histopathology and diagnosed according to the EHE consensus (16); (II) the site of primary lesions was limited to lung, with or without extrathoracic metastases; (III) patients with complete clinical and imaging data [CT and/or positron emission tomography (PET)/CT]. Moreover, the exclusion criteria were as follows: (I) subjects

### Highlight box

#### Key findings

- Our study confirmed the heterogeneity of the imaging findings of pulmonary epithelioid hemangioendothelioma (PEH) and revealed some previously undescribed types and features. The deep learning model based on computed tomography (CT) to distinguish PEH has clinical application potential.

#### What is known and what is new?

- The imaging findings of PEH are varied and lack typical clinical findings.
- This study confirmed heterogeneity in the imaging findings of PEH and showed some previously undescribed types and features. This study is the first attempt to use deep learning to predict PEH, which indicates its potential value for clinical application and needs further optimization.

#### What is the implication, and what should change now?

- The deep learning model based on CT to distinguish PEH needs further exploration in the future.

with a history of other thoracic tumors (lung cancer, pleural mesothelioma, etc.); (II) poor-quality or postoperative chest CT images to observe and assess PEH lesions. In addition, several pulmonary diseases with similar imaging findings to PEH were also included for differentiation, such as central lung cancer, diffuse alveolar hemorrhage, multiple ground-glass nodules, lung metastases, viral and hypersensitivity pneumonitis, and disseminated tuberculosis. Those diseases were diagnosed according to current clinical practice guidelines (17-19) and were defined as the control groups (Figure S1). The study was conducted in accordance with the Declaration of Helsinki (as revised in 2013). The study was approved by the Ethics Board of The First Affiliated Hospital of Guangzhou Medical University (No. ES-2023-028-01) and individual consent for this retrospective analysis was waived.

### *CT image acquisition*

All the patients underwent unenhanced chest CT with a multidetector CT scanner (TOSHIBA Aquilion, Tokyo, Japan; SIEMENS Definition AS+, Munich, Germany; GE Revolution 256, GE HealthCare, Chicago, IL, USA; NMS NEuViz 128, Shenyang, China; GE Discovery ST). The CT protocol included the following parameters: tube voltage of 120 kVp, the field of view (FOV) of 320 mm by a matrix of 512×512 and the tube-current with automated modulation. Lung images were reconstructed with a slice thickness of 1.0 mm and were observed at both the lung window (level, -600 HU; width, 1,500 HU) and mediastinal window (level, 40 HU; width, 350 HU).

PET/CT imaging was performed using a GE Discovery ST-8 PET/CT scanner. 18F-FDG was produced and synthesized by the GE Mini Trace cyclotron via an automatic synthesis module, with a radiochemical purity of 95% or greater. Patients were fasted for a minimum of 6 hours before being injected 18F-FDG, at a dose of 3.70–5.55 MBq/kg. The whole body PET scans were acquired in 2-D mode and ranged from the head down to the root of the thigh. The obtained PET data were reconstructed using an ordered subset expectation maximization algorithm (6-bed positions; 3.5 minutes/bed; 128×128 matrix). All images were exported in DICOM format for feature extraction and further analysis.

### *Imaging features extraction and algorithm training*

Two experienced radiologists independently analyzed

the chest CT images, and discrepancies were resolved by consensus. The following imaging features of the PEH were evaluated: lesions size (largest diameter), distribution (single or multiple; uni- or bilaterality), presence of necrosis and calcification, pleural effusion and regional lymph nodes involvement (hilar and mediastinal). Furthermore, the imaging findings in patients with PEH were classified according to the previous expert consensus (16).

Deep learning algorithms were also attempted to identify PEH based on CT images, and distinguish PEH from other pulmonary diseases as described above. Moreover, the images of PEH and other pulmonary diseases were classified using an 18-layer deep residual neural network (ResNet 18), including four residual modules and a fully connected layer. The loss function for the model training was the cross entropy as previously described (20). Prior to training the network, the data were displayed in lung window images with a maximum value of 0 and a minimum of -1,024. Finally, the intensity value of the images was normalized between 0 and 255 (Figure 1). Dropout and L2 regularization were adopted to achieve model optimization and avoid overfitting. The ResNet is implemented with PyTorch, and the model is optimized with Stochastic Gradient Descent (SGD) algorithm. The batch size of the training data is 5. The learning rate is 1e-4. Model discrimination was assessed using machine learning evaluation metrics, including accuracy, precision, recall, and F1 score.

### *Systematic review of published cases*

A systematic literature search was conducted in PubMed between 2010 and 2022, using the following keywords: “pulmonary epithelioid hemangioendothelioma” and “intravascular bronchioloalveolar tumor” or both alone to identify articles. This search was restricted to human studies in the English language. Eligible studies were included for a pooled analysis if they met the following inclusion criteria: (I) studies that included patients with a pathologically confirmed diagnosis of PEH; (II) studies that reported relevant clinical and/or radiological data of patients with PEH. Specifically, the following data from individual case reports or series were extracted and analyzed: demographic and clinical features (age, sex, symptom, etc.), imaging characteristics, pathological findings and prognosis (Figure S2). For cases with CT images, their imaging features were summarized based on the evaluation by our radiologists and the results reported in the literature. If not, summary analysis is mainly conducted according to the description of imaging features provided in the literature.



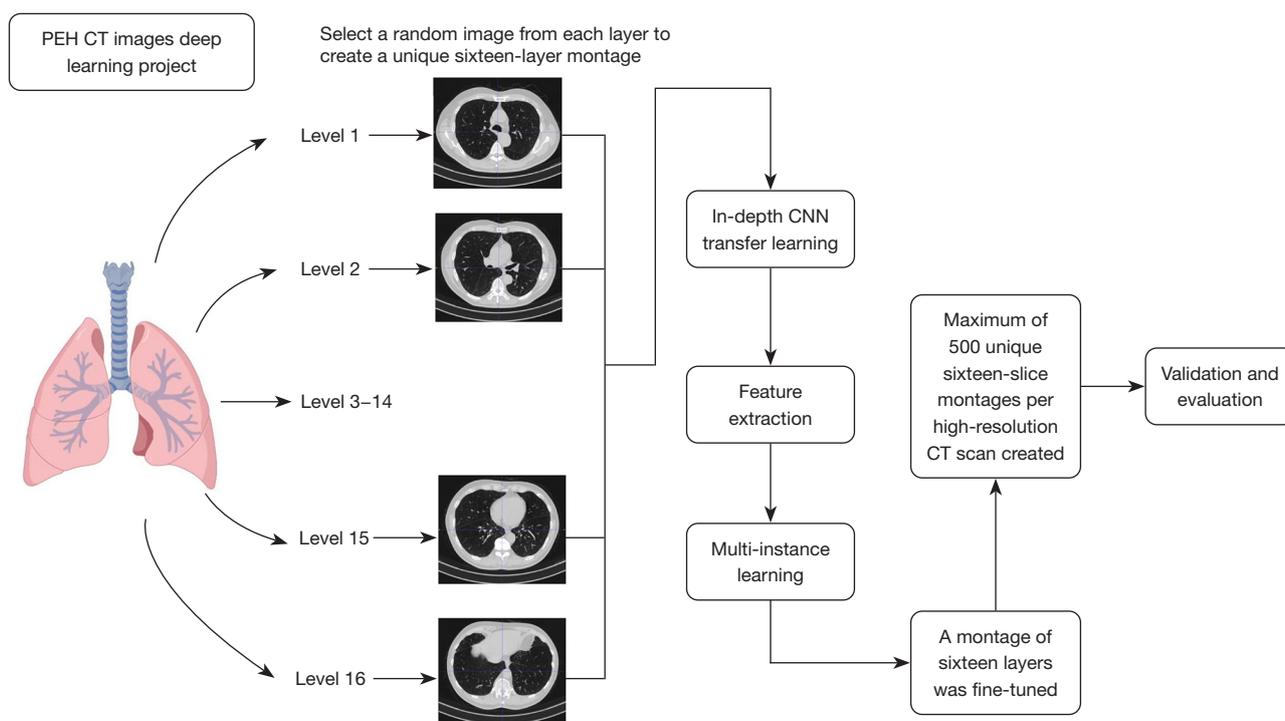

**Figure 1** Flowchart demonstrates the study design. PEH, pulmonary epithelioid hemangioendothelioma; CNN, convolutional neural network; CT, computed tomography.

### Statistical analysis

The quantitative data were presented as mean  $\pm$  standard deviation (SD) or median (interquartile range, 25–75%) according to distribution. The clinical characteristics, imaging features and laboratory parameters were compared using Mann-Whitney or *t*-test for continuous variables and Continuous variables for categorical variables. The overall diagnostic accuracy was estimated by calculating the area under the receiver operating characteristic curve (AUC) with 95% confidence interval (CI). Overall survival of patients with different imaging findings was compared via the Kaplan-Meier analysis with the Log-rank test. Differences with a  $P \leq 0.05$  were considered statistically significant. All statistical analyses were performed in R (version 4.2.0).

## Results

### Clinical characteristics of patients with PEH

Twenty-five patients with PEH ultimately met our inclusion criteria. Fourteen patients (56%) underwent surgical lung biopsy, 7 (28%) underwent percutaneous lung biopsy and 4 (16%) underwent transbronchial lung biopsy. The mean

age of these patients was  $41.9 \pm 14.6$  years, 15 of them were male and the mean duration was  $4.8 \pm 7.6$  years. Of the 25 patients, 23 (92%) had one or more of the following symptoms: 15 patients (60%) presented with cough, 13 (52%) with expectoration and 11 (44%) with dyspnea. A few patients also presented with hemoptysis (4, 16%) and weight loss (6, 24%). In terms of tumor markers, the correlation analysis showed mediastinal and hilar lymph node enlargement was associated with elevated carcinoembryonic antigen ( $P < 0.05$ ). The detailed characteristics of these patients are shown in *Table 1*.

### Imaging findings on CT

The imaging findings based on different classification criteria were summarized in *Table 2*. Radiologically, a majority of patients had multiple lesions ( $n=24$ ), the distribution of which appeared bilateral ( $n=19$ ), unilateral ( $n=5$ ) or unilateral single ( $n=1$ ). According to the location of lesions, 7 cases were classified as central type and 16 cases presented with peripheral type. In terms of its composition, the lesions were divided into consolidations ( $n=21$ ) and ground-glass opacities ( $n=4$ ). Three types identified by the

**Table 1** Baseline clinical characteristics of 25 patients with PEH in our center

Characteristics	N/(mean ± SD)
Number of patients	25
Age (year)	41.9±14.6
Course of disease (year)	4.8±7.6
Sex	
Male	15
Female	10
Smoking history	
Smoker	6
Non-smoker	14
Ex-smoker	3
Unknown	2
Main symptom	
Cough	15
Expectoration	13
Dyspnea	11
Weight loss	6
Hemoptysis	4
Laboratory examination of tumor marker	
Neuron specific enolase (ng/mL)	37.9±27.2
Carcinoembryonic antigen (ng/mL)	1.2±0.6
CA125 (U/mL)	28.1±23.0
CA153 (U/mL)	11.0±6.0
Neuron-specific enolase	2.1±0.8
Immunological detection (CD31/CD34)	25
Both positive	18
Single CD31 positive	6
Single CD34 positive	1

PEH, pulmonary epithelioid hemangioendothelioma; SD, standard deviation.

size of the lesions included nodules ( $\leq 3$  cm, n=8), masses ( $>3$  cm, n=2) and mixed types with both nodules and masses (n=11). Most of the largest lesions (n=17) in the 25 patients had clear boundaries, and the mean diameter of the largest lesions was 18.36±23.39 mm. Moreover, imaging signs of PEH were also measured and shown in *Table 2*.

In accordance with the imaging classification of the

**Table 2** Imaging features of 25 patients with PEH in our center

Characteristics	N/(mean ± SD)/ median (IQR)
Classification based on distribution	
Single nodule in one lobe	1
Multiple nodules in one lobe	5
Multiple nodules in the whole lung	19
Classification of the site of tumor	
Central	7
Peripheral	16
Unknown	2
Classification based on lesions components	
Consolidations	21
Mass type	2
Nodular type	8
Mixed	11
Ground glass opacities	4
The largest lesion	
Clear boundaries	17
Unclear boundaries	8
Mean diameter (mm)	18.36±23.39
Classification based on consensus	
Multiple pulmonary nodules	5
Reticular nodular shadow	2
Diffuse pleural thickening	4
Nodules or masses invade the pleura	4
Mixed type	4
Other	6
Imaging signs	
Calcification	5
Pleural thickening	8
Pleural effusion	15
Mediastinal lymph node enlargement	8
Hilar lymph nodes enlargement	10
PET/CT examination	
Negative	2
Positive	8
SUVmax	10.1 (6.4–11.2)

Mixed, mass and nodular type. The other types of classification included solitary pulmonary nodules and endobronchial lesions. PEH, pulmonary epithelioid hemangioendothelioma; SD, standard deviation; IQR, interquartile range; PET, positron emission tomography/computed tomography; SUVmax, maximum standardized uptake value.



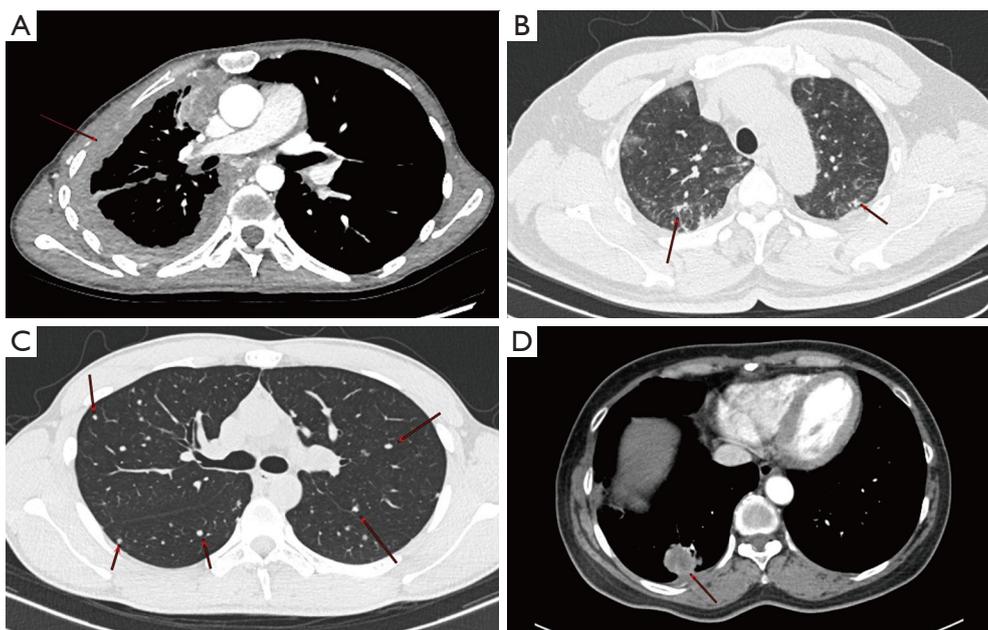

**Figure 2** Four imaging classifications of PEH according to the consensus. (A) Female, 28 years old, chest enhancement CT scan, mediastinal window cross-section shows diffuse uneven thickening of the right pleura (arrow). (B) Male, 52 years old, chest CT scan, lung window cross-section shows a multifocal fine reticular and nodular faint shadow in both lungs (arrow). (C) Male, 21 years old, chest CT scan, lung window cross-section shows multiple solid nodular shadows in both lungs (arrow). (D) Female, 55 years old, chest enhancement CT scan, mediastinal window cross-section shows a mass shadow in the posterior basal segment of the right lower lung, involving the right lower pleura (arrow). PEH, pulmonary epithelioid hemangioendothelioma; CT, computed tomography.

consensus, four imaging patterns of PEH were found in our center (*Figure 2*), including diffuse pleural thickening (n=4), reticular nodular shadow (n=2), multiple pulmonary nodules (n=5) and mass invasion of the pleura (n=4). Mixed types containing two or more of those types were also observed in the other four patients. In addition to the above, solitary pulmonary nodules and endobronchial nodule were presented in 3 and 1 cases, respectively. Nevertheless, two patients with undefined imaging findings were unable to adequately observe the distribution of their lesions due to atelectasis.

#### *Imaging findings on PET/CT*

Ten patients underwent F18-FDG PET/CT examinations, and the standardized uptake value (SUV) of tumor was measured. A positive lesion was defined as a lesion with a radiological uptake above the mediastinal blood pool. Positive lesions were found in 8 of the 10 patients in our study. The median SUV<sub>max</sub> value was 10.1 (interquartile range, 6.4–11.2). In addition, extrapulmonary involvement was observed in 1 case presenting with metastases to the

sternum, clavicle and spine.

#### *Deep learning-based analysis of CT images*

We proceeded to build a deep learning model to distinguish PEH from pulmonary diseases with similar CT presentation (control group). The demographic characteristics of the control group are shown in [Table S1](#). After screening and eligibility assessment, 61 CT images of 25 PEH patients and 243 CT images of control groups were included in the model (*Figure S1*). The data set was divided into training and testing sets. For the differentiation of PEH and controls, the algorithm converged to a stable result within 50–200 iterations. The differentiation accuracies of training and testing sets were 100% and 74%, respectively (*Figure 3A, 3B*). The deep learning model achieved an AUC value of 0.71 (95% CI: 0.69–0.72) (*Figure 3C*). However, the training loss and accuracy reached convergence at an early stage (less than 50 iterations) due to the limited sample size. Meanwhile, the significant deviation in performance between the training group and testing group indicated that the model



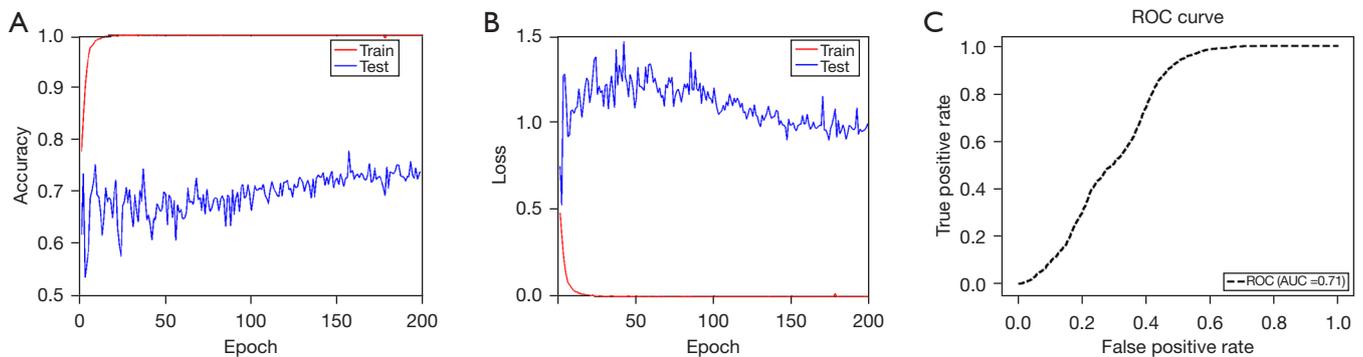

**Figure 3** Deep learning results of distinguishing between PEH and other pulmonary diseases with similar imaging findings. (A) Accuracy of learning curve for differentiation of PEH from other lung diseases with similar imaging findings; (B) loss of learning curve for differentiation of PEH from other lung diseases with similar imaging findings; (C) ROC curve for identifying PEH on the testing dataset. PEH, pulmonary epithelioid hemangioendothelioma; accuracy, accuracy of training and validation, extract the first 500 epochs, result = train (1:500, 1); loss, loss of training and validation, extract the first 500 epochs, result = train (1:500, 1); ROC, receiver operating characteristic; AUC, area under the curve.

**Table 3** Imaging features of 71 published cases with PEH from literature

Characteristics	N
Number of patients	71
Distribution	
Single nodule in one lobe	12
Multiple nodules in one lobe	10
Multiple nodules in the whole lung	49
Classification based on lesions components	
Consolidations*	
Mass type	10
Nodular type	36
Mixed	16
Ground glass opacities	8
Imaging signs	
Calcification	13
Pleural effusion	14
Mediastinal lymph node enlargement	8
Hilar lymph nodes enlargement	8

\*, the imaging features of 1 patient were not available. Mixed type contained both mass and nodular types. PEH, pulmonary epithelioid hemangioendothelioma.

was overfitting. In subgroup analysis, several radiographic subtypes of PEH were further distinguished from the other diseases with the most similar imaging findings. Nevertheless, valid and robust models were not successfully established since the sample size was small (Figure S3). The models discrimination performance including accuracy, precision, recall, F1 score were also been evaluated. The accuracy is 73.4%, the precision is 18.7%, the recall is 18.4%, and the F1 score is 18.5%, respectively.

### Review and pooled analysis of published cases

A total of 54 case reports or series encompassing 71 patients with PEH met all the criteria and were included in pooled analysis (Table S2). Baseline clinical characteristics are shown in Table S3. Most patients had multiple solid lesions of both lungs (n=49), and only a few patients showed ground glass opacities (n=8). In patients with solid lesions, the majority was the nodular (n=36), followed by the mixed type (n=16) and the mass type (n=10). Concerning lesion characteristics, most of the lesions showed an irregular morphology, unclear boundary and heterogeneous density. In terms of imaging signs, 13 patients showed lesion calcification, and pleural effusion was observed in 14 patients, hilar and mediastinal lymph node involvement was present in 8 patients, respectively (Table 3).

Moreover, we further explored the differences in survival outcomes between different imaging findings. During the mean follow-up period of  $28.4 \pm 35.2$  months, 21 patients died



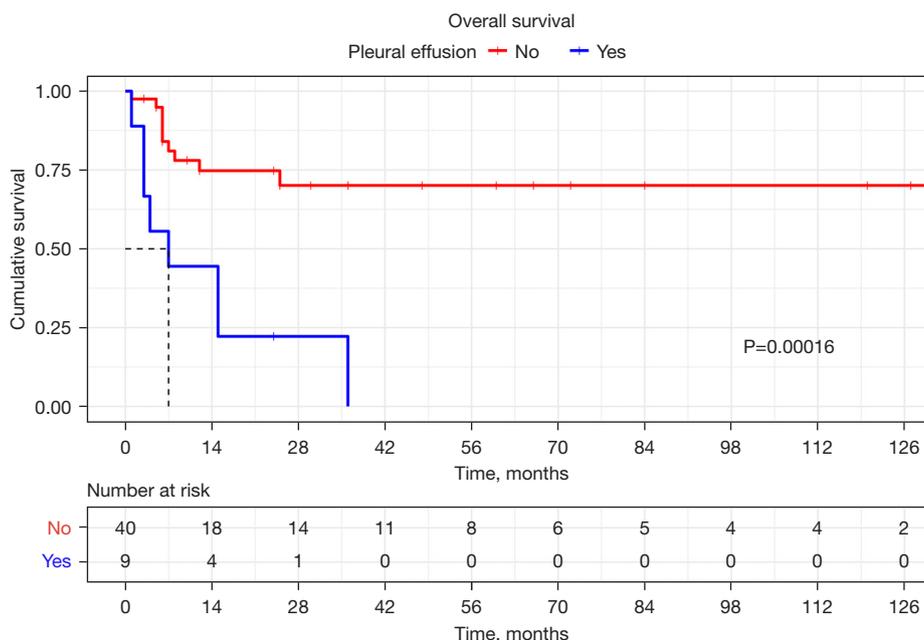

**Figure 4** Overall survival of patients with PEH according to pleural effusion. PEH, pulmonary epithelioid hemangioendothelioma.

and the causes of death were summarized in Table S3. The Kaplan-Meier curves with Cox regression analysis revealed that pleural effusion was significantly associated with poor overall survival in patients with PEH ( $P < 0.001$ , hazard ratio: 5.13, 95% CI: 2.2–13.14) (Figure 4). On the contrary, none of the other imaging features were prognostic factors for survival.

## Discussion

The present study confirmed the significant heterogeneity in the imaging findings of PEH through a retrospective analysis of 25 patients and a pooled analysis of 71 published cases. In addition to the four typical patterns, the mixture of patterns and types of solitary pulmonary nodules were also observed in our center. The pooled analysis suggested that some features (e.g., pleural effusion) may have potential prognostic value. Furthermore, this study was the first to apply the deep learning method to the identification of PEH and differentiation from other diseases with similar imaging manifestations. The current model shows potential for clinical application, though the issue of overfitting needs further improvement. This study may provide preliminary evidence for imaging assessment and development of AI model for PEH.

In general, PEH occurs mainly in the young and middle-

aged populations and presents with asymptomatic or non-specific respiratory symptoms (i.e., cough, dyspnoea), as seen in our results (21,22). However, the proportion of male patients in this study was 60% (15/25), in contrast to the findings of previous reports in which PEH is four times more common in women (23). Radiologically, our results showed that PEH mainly presented as multiple bilateral nodules/masses, and the largest nodules were less than 2 cm in diameter in most patients. These findings are consistent with previous reports that the most common CT presentation of PEH is multiple perivascular lesions in both lungs (7,24). Meanwhile, most of the lesions showed a solid component and clear borders with regular morphology, which is in line with previous studies (25,26). A small number of lesions, however, are characterized by ground-glass opacities and irregular margins, which may be attributed to tumour infiltration of bronchioles and small vessels (26,27).

In our study, punctate calcification was observed in nodules in 20% (5/25) of cases, a feature also reported by other studies (23,28). Interestingly, two studies reported an increase in calcification during follow-up, suggesting that this feature appears to be related to the long-term evolution of the tumour (28). Moreover, enlargement of the hilar or mediastinal lymph nodes was found in 10 cases, which has rarely been described in previous case studies.

It has been suggested that enlargement of adjacent lymph nodes may indicate the presence of metastatic spread and was considered to be a poor prognostic factor (2). Overall, the imaging features of PEH demonstrated in this study were generally consistent with previous reports, while some features that are not widely recognized have also been identified. These results increased the awareness of imaging findings of PEH and the clinical significance and revolution of the findings need to be further explored.

In our study, all four types of imaging findings based on consensus were observed in a majority of patients, presenting with one or more of these types (16). Moreover, solitary pulmonary nodules and endobronchial lesions were found in 4 cases and 1 case, respectively, which are rarely reported. Unfortunately, the pattern of bilateral multifocal areas of reticulonodular was initially misdiagnosed as diffuse alveolar hemorrhage in 2 cases of our study, as reported in previous studies (29,30). Similarly, the pattern of bilateral multiple pulmonary nodules was misdiagnosed with lung metastases or lung cancer, which is consistent with previous studies (31-33). In addition, previous studies have suggested that both diffuse pleural thickening and pleural infiltration types could easily be mistaken for malignant mesothelioma (24,34). This evidence demonstrated that misdiagnosis of PEH remains common. Overall, the current imaging patterns of PEH are nonspecific, and more subtypes may be classified in the future. Meanwhile, several pulmonary diseases (i.e., pneumonia, metastases and tuberculosis) were also provided as potential differential diagnoses and were further incorporated into the deep-learning model for classification. Hence, both adequate consideration of existing types and comprehensive comparison with similar diseases are both necessary for assessing CT images of suspected PEH.

Currently, the prognosis of PEH remains unclear due to the lack of definitive predictors and available staging systems. Our pooled analysis found that pleural effusion was a significant prognostic factor for poor survival in patients with PEH. In our center, of the nine patients who presented with diffuse pleural thickening or pleural infiltration, eight had pleural effusion. There was considerable evidence confirmed that patients with pleural thickening and effusion have a poor prognosis, which was similar to our results (34,35). Similarly, several studies showed that fibrinous pleuritis and extrapleural proliferation of tumor cells and pleural invasion were indicators of poor outcomes (6,36,37). These indicated that pleural involvement might correlate with more aggressive behaviour of tumor, suggesting a

later stage of disease progression (38). Hence, the dynamic assessment on severity of pleural involvement might be helpful in predicting the prognosis and disease progression of patients with PEH. In addition, the pattern of multiple pulmonary nodules was found to be associated with favorable survival (21). Furthermore, it has been revealed that an increased uptake value of FDG PET/CT was an effective marker of malignant PEH lesions which worsen the prognosis (39). But more research with larger samples is still needed to verify these findings. Overall, continuous imaging monitoring could be considered for clinical decision-making and personalized management for patients with PEH. The prognostic value of more imaging features may be worthy of further studies.

Our study also attempted to use CT-based AI algorithms for the identification and discrimination of PEH, referring to previous applications of deep learning in the field of thoracic oncology (40,41). Despite the occurrence of overfitting, the current model showed potential for clinical application. Specifically, there was a tendency for the accuracy and loss to improve in the later stage of test sets, suggesting that the model was still possible to obtain useful information from these data. These preliminary results suggested that the development and validation of an AI model for image recognition of PEH remains a viable and promising proposal.

Previous studies have successfully constructed deep learning models for rare diseases, such as idiopathic pulmonary fibrosis, pleural mesothelioma, and interstitial lung disease (42-44). These studies demonstrated robust and efficient performance of models with AUC ranging from 0.75-0.92 (41-44). It is well known that commonly used metrics for evaluating machine learning algorithms are accuracy, precision, and recall (45). In large-sample machine learning in general recall and precision show a significant negative correlation (46). However, the challenges brought by the limited sample size of rare diseases for neural network training could not be ignored. In our study, probably due to the insufficient sample size, our metrics such as precision, recall, and F1 score are lower compared to other studies (47,48). Notably, the significant heterogeneity in the radiological presentation of PEH may increase the difficulty of the training and the risk of overfitting. Overall, the most fundamental approach to improving the problem of overfitting is still to expand the sample capacity. Thus, it is worthy to conduct clinical registries for the continuous collection of cases with PEH, in preparation for large-scale studies in the future (49).

In recent years, groundbreaking advances in model training methods for small sample size images have been developed. The following methods might be attempted to address the limitations of the data volume for adequate learning of image features in PEH. Firstly, the transfer learning strategy makes it possible to implement deep learning on relatively small datasets (50). Specifically, transfer learning allows the model to transfer some of the knowledge learned on large datasets (e.g., normal CT images) to similar tasks, making it easier to learn the characteristics of the target disease (51). Secondly, data augmentation can also be used to extend the training dataset by resizing, rotating and reflecting the images of the dataset (52). Furthermore, it is promising that transformer methods with their adaptive feature have been increasingly accepted, specifically for diseases with heterogeneous imaging finding (49,52). Despite their advantages, one of the biggest obstacles to the development of highly accurate PEH recognition and classification algorithms is the lack of large imaging datasets for algorithm training. Therefore, if imaging biomarkers are to be successfully developed using these technologies, regional as well as international collaboration is needed to develop a centralised imaging repository for PEH.

This study has several limitations. First, this study was retrospectively performed in a single institution, which may result in unavoidable selection bias. Second, the longitudinal observation of long-term changes in imaging features of PEH was not performed due to the lack of follow-up CT images. Another limitation of the present study is the relatively small sample size since PEH is a rare disease, especially for building a machine-learning model. Despite these limitations, to our knowledge, this study is the first to explore the possibility of using CT-based deep learning to identify PEH.

## Conclusions

Overall, the imaging of PEH is heterogeneous. Multiple pulmonary nodules are predominant, and the presence of a mixture of types is equally noteworthy. Some features may be associated with a poor prognosis, such as pleural effusion. This study is the first attempt to use deep learning in predicting PEH and indicates its potential value for clinical application, which needs to be further optimised in the future. Increased understanding of the imaging presentation of PEH and the development of AI-assisted systems may be of value in improving the accuracy of early diagnosis of PEH.

## Acknowledgments

*Funding:* This work was financially supported by the Natural Science Foundation of Guangdong Province, China (No. 2019A1515011382), and the Incubation Program of National Science Foundation for Distinguished Young Scholars (No. GMU2020-207).

## Footnote

*Reporting Checklist:* The authors have completed the STROBE reporting checklist. Available at <https://jtd.amegroups.com/article/view/10.21037/jtd-23-455/rc>

*Data Sharing Statement:* Available at <https://jtd.amegroups.com/article/view/10.21037/jtd-23-455/dss>

*Peer Review File:* Available at <https://jtd.amegroups.com/article/view/10.21037/jtd-23-455/prf>

*Conflicts of Interest:* All authors have completed the ICMJE uniform disclosure form (available at <https://jtd.amegroups.com/article/view/10.21037/jtd-23-455/coif>). The authors have no conflicts of interest to declare.

*Ethical Statement:* The authors are accountable for all aspects of the work in ensuring that questions related to the accuracy or integrity of any part of the work are appropriately investigated and resolved. The study was conducted in accordance with the Declaration of Helsinki (as revised in 2013). The study was approved by the Ethics Board of The First Affiliated Hospital of Guangzhou Medical University (No. ES-2023-028-01) and individual consent for this retrospective analysis was waived.

*Open Access Statement:* This is an Open Access article distributed in accordance with the Creative Commons Attribution-NonCommercial-NoDerivs 4.0 International License (CC BY-NC-ND 4.0), which permits the non-commercial replication and distribution of the article with the strict proviso that no changes or edits are made and the original work is properly cited (including links to both the formal publication through the relevant DOI and the license). See: <https://creativecommons.org/licenses/by-nc-nd/4.0/>.

## References

1. Lavacchi D, Voltolini L, Comin CE, et al. Primary pleural

- epithelioid hemangioendothelioma: case report and review of the literature. *Anticancer Drugs* 2021;32:1131-7.
2. Lau K, Massad M, Pollak C, et al. Clinical patterns and outcome in epithelioid hemangioendothelioma with or without pulmonary involvement: insights from an internet registry in the study of a rare cancer. *Chest* 2011;140:1312-8.
  3. Guo Q, Xue J, Xu L, et al. The clinical features of epithelioid hemangioendothelioma in a Han Chinese population: A retrospective analysis. *Medicine (Baltimore)* 2017;96:e7345.
  4. Ye B, Li W, Feng J, et al. Treatment of pulmonary epithelioid hemangioendothelioma with combination chemotherapy: Report of three cases and review of the literature. *Oncol Lett* 2013;5:1491-6.
  5. Mao X, Liang Z, Chibhabha F, et al. Clinico-radiological features and next generation sequencing of pulmonary epithelioid hemangioendothelioma: A case report and review of literature. *Thorac Cancer* 2017;8:687-92.
  6. Kitaichi M, Nagai S, Nishimura K, et al. Pulmonary epithelioid haemangioendothelioma in 21 patients, including three with partial spontaneous regression. *Eur Respir J* 1998;12:89-96.
  7. Mesquita RD, Sousa M, Trinidad C, et al. New Insights about Pulmonary Epithelioid Hemangioendothelioma: Review of the Literature and Two Case Reports. *Case Rep Radiol* 2017;2017:5972940.
  8. Oda N, Maeda Y, Kiura K, et al. Pulmonary epithelioid haemangioendothelioma mimicking lung cancer. *BMJ Case Rep* 2021;14:e240152.
  9. Aung TT, Chu A, Kondapi D, et al. A Case of Pulmonary Epithelioid Hemangioendothelioma with Literature Review. *Case Rep Oncol Med* 2020;2020:8048056.
  10. Abramian O, Singhal S, Stephen MJ. A 49-Year-Old Man With Cough and Hand, Wrist, and Knee Pain. *Chest* 2020;157:e47-51.
  11. Mishra S. Deep Transfer Learning-Based Framework for COVID-19 Diagnosis Using Chest CT Scans and Clinical Information. *SN Comput Sci* 2021;2:390.
  12. Lu MT, Raghu VK, Mayrhofer T, et al. Deep Learning Using Chest Radiographs to Identify High-Risk Smokers for Lung Cancer Screening Computed Tomography: Development and Validation of a Prediction Model. *Ann Intern Med* 2020;173:704-13.
  13. Trajanovski S, Mavroeidis D, Swisher CL, et al. Towards radiologist-level cancer risk assessment in CT lung screening using deep learning. *Comput Med Imaging Graph* 2021;90:101883.
  14. Huang P, Lin CT, Li Y, et al. Prediction of lung cancer risk at follow-up screening with low-dose CT: a training and validation study of a deep learning method. *Lancet Digit Health* 2019;1:e353-62.
  15. Jacobs C, Setio AAA, Scholten ET, et al. Deep Learning for Lung Cancer Detection on Screening CT Scans: Results of a Large-Scale Public Competition and an Observer Study with 11 Radiologists. *Radiol Artif Intell* 2021;3:e210027.
  16. Stacchiotti S, Miah AB, Frezza AM, et al. Epithelioid hemangioendothelioma, an ultra-rare cancer: a consensus paper from the community of experts. *ESMO Open* 2021;6:100170.
  17. Ettinger DS, Wood DE, Aisner DL, et al. Non-Small Cell Lung Cancer, Version 3.2022, NCCN Clinical Practice Guidelines in Oncology. *J Natl Compr Canc Netw* 2022;20:497-530.
  18. Fernández Pérez ER, Travis WD, Lynch DA, et al. Diagnosis and Evaluation of Hypersensitivity Pneumonitis: CHEST Guideline and Expert Panel Report. *Chest* 2021;160:e97-e156.
  19. WHO Guidelines Approved by the Guidelines Review Committee. WHO consolidated guidelines on drug-resistant tuberculosis treatment. Geneva: World Health Organization; 2019.
  20. Wu N, Phang J, Park J, et al. Deep Neural Networks Improve Radiologists' Performance in Breast Cancer Screening. *IEEE Trans Med Imaging* 2020;39:1184-94.
  21. Woo JH, Kim TJ, Lee KS, et al. Epithelioid hemangioendothelioma in the thorax: Clinicopathologic, CT, PET, and prognostic features. *Medicine (Baltimore)* 2016;95:e4348.
  22. Nguyen T, Chagani F, Khasawneh M, et al. Epithelioid Hemangioendothelioma Presenting as Necrotizing Pneumonia. *Cureus* 2023;15:e39328.
  23. Cronin P, Arenberg D. Pulmonary epithelioid hemangioendothelioma: an unusual case and a review of the literature. *Chest* 2004;125:789-93.
  24. Kim EY, Kim TS, Han J, et al. Thoracic epithelioid hemangioendothelioma: imaging and pathologic features. *Acta Radiol* 2011;52:161-6.
  25. Epelboym Y, Engelkemier DR, Thomas-Chausse F, et al. Imaging findings in epithelioid hemangioendothelioma. *Clin Imaging* 2019;58:59-65.
  26. Liu H, Wang J, Lang J, et al. Pulmonary Epithelioid Hemangioendothelioma: Imaging and Clinical Features. *J Comput Assist Tomogr* 2021;45:788-94.
  27. Dail DH, Liebow AA, Gmelich JT, et al. Intravascular,

- bronchiolar, and alveolar tumor of the lung (IVBAT). An analysis of twenty cases of a peculiar sclerosing endothelial tumor. *Cancer* 1983;51:452-64.
28. Jinghong X, Lirong C. Pulmonary epithelioid hemangioendothelioma accompanied by bilateral multiple calcified nodules in lung. *Diagn Pathol* 2011;6:21.
  29. Briens E, Caulet-Maugendre S, Desrues B, et al. Alveolar haemorrhage revealing epithelioid haemangioendothelioma. *Respir Med* 1997;91:111-4.
  30. Struhar D, Sorkin P, Greif J, et al. Alveolar haemorrhage with pleural effusion as a manifestation of epithelioid haemangioendothelioma. *Eur Respir J* 1992;5:592-3.
  31. Sasaki A, Egashira H, Sugimoto H, et al. CT-guided Biopsy for the Diagnosis of Pulmonary Epithelioid Hemangioendothelioma Mimicking Metastatic Lung Cancer. *Intern Med* 2018;57:3631-5.
  32. Haro A, Saitoh G, Tamiya S, et al. Four-year natural clinical course of pulmonary epithelioid hemangioendothelioma without therapy. *Thorac Cancer* 2015;6:544-7.
  33. Xiong W, Wang Y, Ma X, et al. Multiple bilateral pulmonary epithelioid hemangioendothelioma mimicking metastatic lung cancer: case report and literature review. *J Int Med Res* 2020;48:300060520913148.
  34. Bahrami A, Allen TC, Cagle PT. Pulmonary epithelioid hemangioendothelioma mimicking mesothelioma. *Pathol Int* 2008;58:730-4.
  35. Stacchiotti S, Simeone N, Lo Vullo S, et al. Activity of sirolimus in patients with progressive epithelioid hemangioendothelioma: A case-series analysis within the Italian Rare Cancer Network. *Cancer* 2021;127:569-76.
  36. Bagan P, Hassan M, Le Pimpec Barthes F, et al. Prognostic factors and surgical indications of pulmonary epithelioid hemangioendothelioma: a review of the literature. *Ann Thorac Surg* 2006;82:2010-3.
  37. Anderson T, Zhang L, Hameed M, et al. Thoracic epithelioid malignant vascular tumors: a clinicopathologic study of 52 cases with emphasis on pathologic grading and molecular studies of WWTR1-CAMTA1 fusions. *Am J Surg Pathol* 2015;39:132-9.
  38. Shibayama T, Makise N, Motoi T, et al. Clinicopathologic Characterization of Epithelioid Hemangioendothelioma in a Series of 62 Cases: A Proposal of Risk Stratification and Identification of a Synaptophysin-positive Aggressive Subset. *Am J Surg Pathol* 2021;45:616-26.
  39. Nizami I, Mohammed S, Abouziad Mel D. Pulmonary epithelioid hemangioendothelioma PET CT findings and review of literature. *Ann Saudi Med* 2014;34:447-9.
  40. Jiang B, Li N, Shi X, et al. Deep Learning Reconstruction Shows Better Lung Nodule Detection for Ultra-Low-Dose Chest CT. *Radiology* 2022;303:202-12.
  41. Park YJ, Choi D, Choi JY, et al. Performance Evaluation of a Deep Learning System for Differential Diagnosis of Lung Cancer With Conventional CT and FDG PET/CT Using Transfer Learning and Metadata. *Clin Nucl Med* 2021;46:635-40.
  42. Walsh SLF, Calandriello L, Silva M, et al. Deep learning for classifying fibrotic lung disease on high-resolution computed tomography: a case-cohort study. *Lancet Respir Med* 2018;6:837-45.
  43. Galateau Salle F, Le Stang N, Tirode F, et al. Comprehensive Molecular and Pathologic Evaluation of Transitional Mesothelioma Assisted by Deep Learning Approach: A Multi-Institutional Study of the International Mesothelioma Panel from the MESOPATH Reference Center. *J Thorac Oncol* 2020;15:1037-53.
  44. Choe J, Hwang HJ, Seo JB, et al. Content-based Image Retrieval by Using Deep Learning for Interstitial Lung Disease Diagnosis with Chest CT. *Radiology* 2022;302:187-97.
  45. Park SY, Kim YW, Song YR, et al. Compound-level identification of sasang constitution type-specific personalized herbal medicine using data science approach. *Heliyon* 2023;9:e13692.
  46. Liang Y, Wang H, Yang J, et al. A Deep Learning Framework to Predict Tumor Tissue-of-Origin Based on Copy Number Alteration. *Front Bioeng Biotechnol* 2020;8:701.
  47. Tian G, Wang Z, Wang C, et al. A deep ensemble learning-based automated detection of COVID-19 using lung CT images and Vision Transformer and ConvNeXt. *Front Microbiol* 2022;13:1024104.
  48. Wang SH, Nayak DR, Guttery DS, et al. COVID-19 classification by CCSHNet with deep fusion using transfer learning and discriminant correlation analysis. *Inf Fusion* 2021;68:131-48.
  49. Kpodonu J, Tshibaka C, Massad MG. The importance of clinical registries for pulmonary epithelioid hemangioendothelioma. *Chest* 2005;127:1870-1; author reply 1871.
  50. Shi F, Chen B, Cao Q, et al. Semi-Supervised Deep Transfer Learning for Benign-Malignant Diagnosis of Pulmonary Nodules in Chest CT Images. *IEEE Trans Med Imaging* 2022;41:771-81.
  51. Son JW, Hong JY, Kim Y, et al. How Many Private Data Are Needed for Deep Learning in Lung Nodule Detection

- on CT Scans? A Retrospective Multicenter Study. *Cancers (Basel)* 2022;14:3174.
52. Gao R, Zhao S, Aishanjiang K, et al. Deep learning for

differential diagnosis of malignant hepatic tumors based on multi-phase contrast-enhanced CT and clinical data. *J Hematol Oncol* 2021;14:154.

**Cite this article as:** Huang J, Xie S, Huang J, Zheng Z, Lin Z, Lin J, Tang K, Meng M, Zhao Y, Liao W, Liu C, Gu Y, Li S, Chen H, Chen R. Imaging features and deep learning for prediction of pulmonary epithelioid hemangioendothelioma in CT images. *J Thorac Dis* 2024;16(2):935-947. doi: 10.21037/jtd-23-455

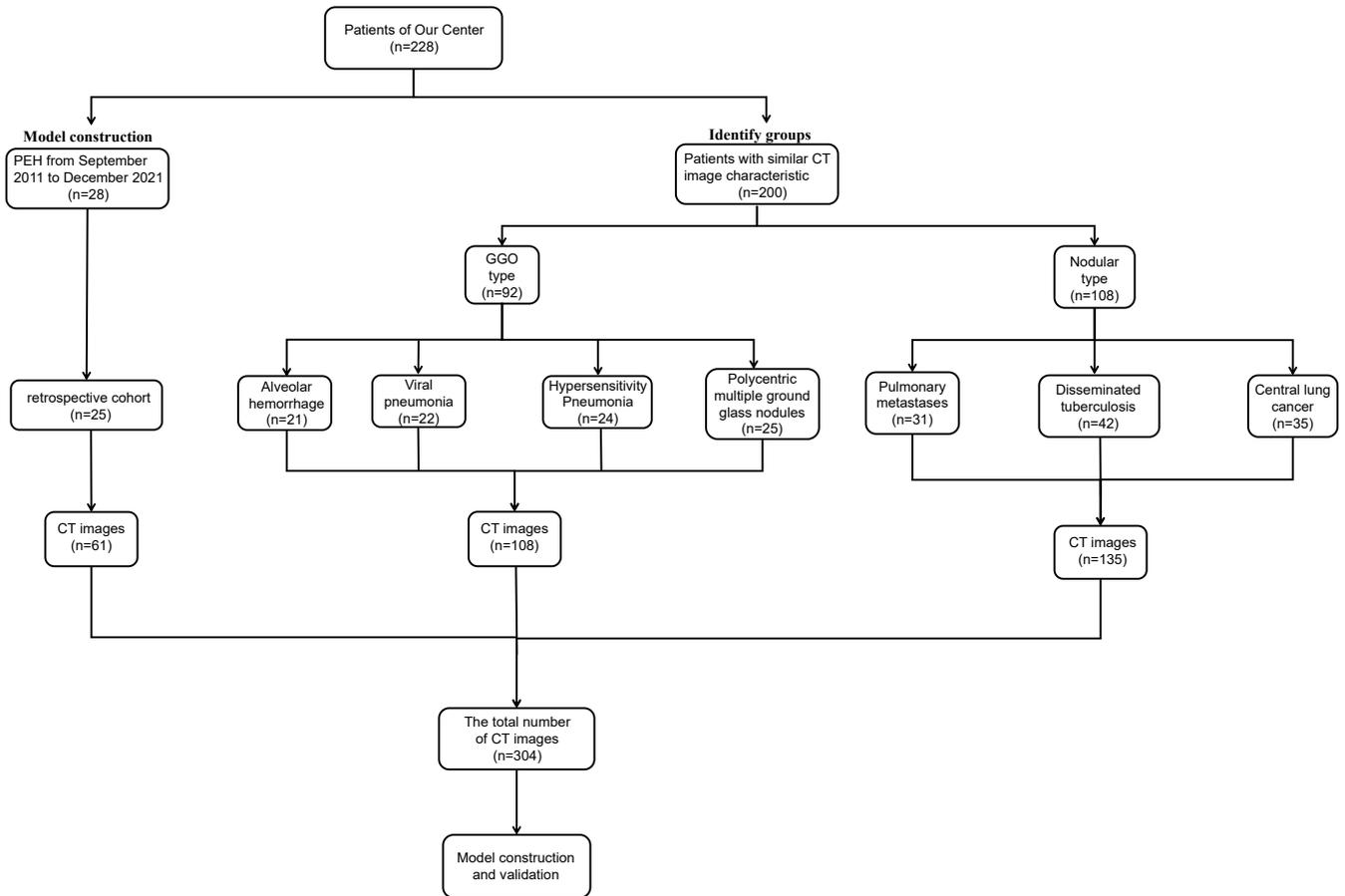

Figure S1 The flowchart of patient selection. GGO, ground glass composition.

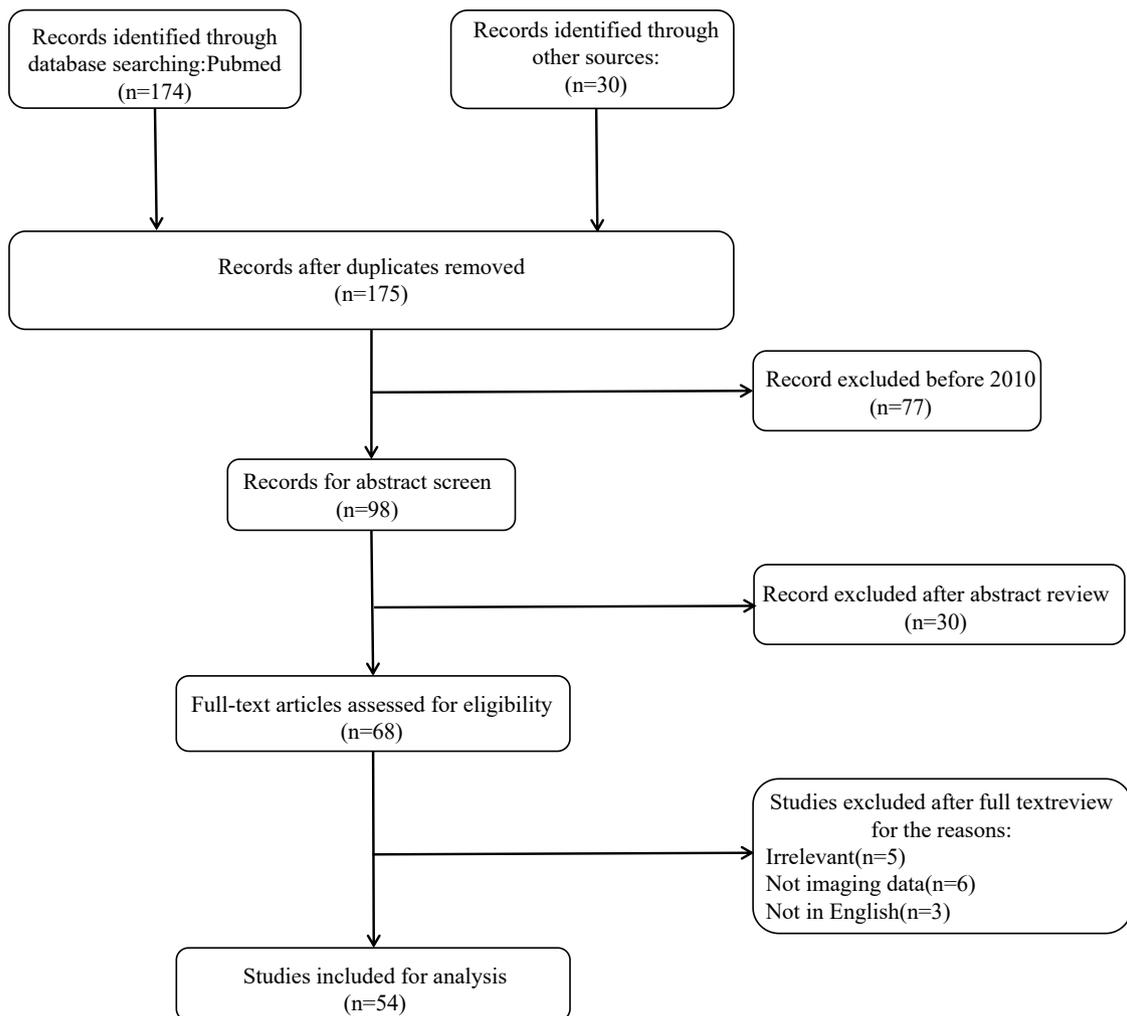

Figure S2 The flowchart of the literature search and study selection.

**Table S1** Characteristics of patients with other pulmonary diseases similar to PEH

Identify groups	N	M/F	Age (years), mean $\pm$ SD	N (CT images)
Ground glass opacity type				
Alveolar hemorrhage	21	13/8	48.3 $\pm$ 17.7	26
Viral pneumonia	22	11/11	49.0 $\pm$ 15.0	27
Hypersensitivity pneumonia	24	15/9	47.3 $\pm$ 13.4	25
Polycentric multiple ground glass nodules	25	6/19	55.1 $\pm$ 10.0	30
Nodular type				
Pulmonary metastasis	31	18/13	59.1 $\pm$ 12.0	50
Disseminated tuberculosis	42	31/11	51.9 $\pm$ 17.1	50
Central lung cancer	35	30/5	63.8 $\pm$ 8.1	35

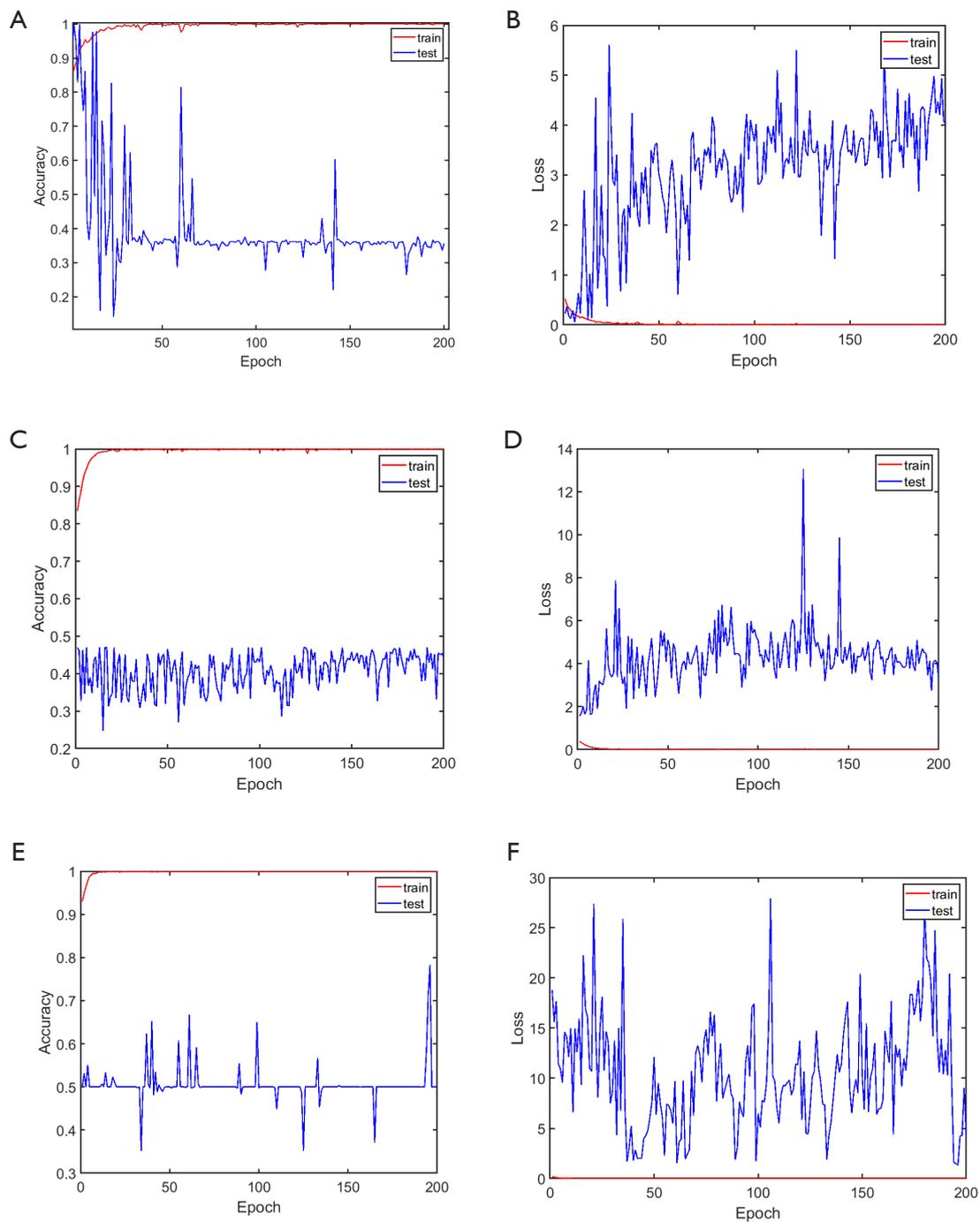

**Figure S3** Learning curve of deep learning models for distinguishing between subtypes of PEH and other pulmonary diseases with similar imaging findings. (A,B) Learning curve for differentiation of PEH from central lung cancer. (C,D) Learning curve for differentiation of PEH from alveolar hemorrhage, viral pneumonia and hypersensitivity pneumonia. (E,F) Learning curve for differentiation of PEH from pulmonary metastases.

**Table S2** Characteristics of the included studies and published cases

Author	Year	Patients	Age	Sex
Oda (8)	2021	1	63	Female
Moale (53)	2021	2	48	Female
Ido (54)	2021	3	38	Female
Zhang (55)	2020	4	64	Female
Xiong (33)	2020	5	54	Female
Onishi (56)	2020	6	40	Female
		7	43	Female
		8	51	Female
		9	44	Female
		10	51	Male
Aung (9)	2020	11	58	Female
Abramian (10)	2020	12	49	Male
Lytle (57)	2019	13	46	Female
Sasaki (31)	2018	14	69	Male
Zheng (58)	2017	15	44	Male
Mesquita (7)	2017	16	35	Male
		17	67	Female
Mao (5)	2017	18	43	Male
Łochowski (59)	2017	19	62	Male
Soo (60)	2016	20	59	Male
		21	67	Male
Sakata (61)	2016	22	46	Male
Ro (62)	2016	23	76	Male
Calabrese (63)	2016	24	20	Female
Adamane (64)	2016	25	20	Male
Abdalla (65)	2016	26	42	Female
Yang (66)	2015	27	46	Male
Semenisty (67)	2015	28	62	Female
Sayah (68)	2015	29	20	Female
Ramchandar (69)	2015	30	14	Male
Lee (70)	2015	31	61	Female
Kundu (71)	2015	32	16	Female
Kim (72)	2015	33	50	Male
Haro (32)	2015	34	42	Female
Eguchi (73)	2015	35	54	Female
Yi (74)	2014	36	38	Female
Wu (75)	2014	37	58	Female
Tan (76)	2014	38	58	Female
Shao (77)	2014	39	54	Male
		40	54	Female
		41	46	Female
		42	30	Female
Nizami (39)	2014	43	13	Female
Mucientes (78)	2014	44	19	Male
Liu (79)	2014	45	54	Female
		46	63	Female
		47	57	Female
		48	55	Female
		49	35	Female
		50	54	Male
Geramizadeh (80)	2014	51	60	Female
Albores (81)	2014	52	40	Female
Ye (4)	2013	53	40	Male
		54	54	Female
		55	44	Female
Mehta (82)	2012	56	65	Male
Dahabreh (83)	2012	57	12	Female
Tochigi (84)	2011	58	50	Female
Ryu (85)	2011	59	41	Male
Mizuno (86)	2011	60	30	Female
		61	67	Female
Mizota (87)	2011	62	59	Female
Jinghong (28)	2011	63	40	Female
Haruki (88)	2011	64	28	Female
Duletić-Nacinović (89)	2011	65	46	Female
Cazzuffi (90)	2011	66	67	Male
Ye (91)	2010	67	55	Female
Marchiori (92)	2010	68	53	Female
Kawachi (93)	2010	69	62	Female
Darbari (94)	2010	70	33	Female
Baba (95)	2010	71	51	Female

**Table S3** Characteristics and prognosis of 71 published cases with PEH

Characteristics	N/(mean ± SD)
Age (year)	47.17±15.0
Sex	
Male	22
Female	49
Smoking history	
Smoker	8
Non-smoker	28
Ex-smoker	2
Unknown	33
Number of patients with follow-up	53
Follow-up time (month)	28.4±35.2
Number of deaths	21
Treatment	
Surgery	22
Chemotherapy	12
Both	5
None	8
Unknown	8
Cause of death	
Respiratory failure	5
Cardiopulmonary failure	1
Pleural effusion	1
Infectious complication	1
Multiple organ failure	1
Acute hypoxemia	1

## References

53. Moale AC, Merck SJ, Minkove SJ, et al. Nodules, Adenopathy, and a Unilateral Opacity Mistaken for Granulomatous Disease. *Am J Med* 2021;134:e333-4.
54. Ido F, Purdy A, Harrison MA, et al. Shortness of Breath in a 38-Year-Old Woman With Pulmonary and Hepatic Nodules. *Chest* 2021;159:e261-6.
55. Zhang XQ, Chen H, Song S, et al. Effective combined therapy for pulmonary epithelioid hemangioendothelioma: A case report. *World J Clin Cases* 2020;8:2009-15.
56. Onishi Y, Kusumoto M, Goto Y, et al. Epithelioid hemangioendothelioma of the lung: CT findings and clinical course of 35 cases. *Jpn J Clin Oncol* 2020;50:1195-200.
57. Lytle M, Bali SD, Galili Y, et al. Epithelioid Hemangioendothelioma: A Rare Case of an Aggressive Vascular Malignancy. *Am J Case Rep* 2019;20:864-7.
58. Zheng Z, Wang H, Jiang H, et al. Apatinib for the treatment of pulmonary epithelioid hemangioendothelioma: A case report and literature review. *Medicine (Baltimore)* 2017;96:e8507.
59. Łochowski M, Rębowski M, Jesionek-Kupnicka D, et al. Pulmonary epithelioid hemangioendothelioma imitating lung cancer. *Kardiochir Torakochirurgia Pol* 2017;14:209-10.
60. Soo CI, Ng BH, Tan EL, et al. Ambiguous presentations of pulmonary epithelioid hemangioendothelioma: Two case reports of a rare pulmonary malignancy. *SAGE Open Med Case Rep* 2016;4:2050313X16650323.
61. Sakata KK, Gotway MB, Smith ML, et al. Pulmonary Epithelioid Hemangioendothelioma Diagnosed With Endobronchial Biopsies: A Case Report and Literature Review. *J Bronchology Interv Pulmonol* 2016;23:168-73.
62. Ro HS, Shin JY, Roh SG, et al. A Rare Case of Pulmonary Epithelioid Hemangioendothelioma Presenting with Skin Metastasis. *Arch Plast Surg* 2016;43:284-7.
63. Calabrese C, Gilli M, De Rosa N, et al. Role of FDG-PET scan in staging of pulmonary epithelioid hemangioendothelioma. *Open Med (Wars)* 2016;11:158-62.
64. Adamane SA, Deodhar KK, Gupta AM, et al. Pulmonary hemangioendothelioma with osteoclast-like giant cells: A rare observation. *Indian J Pathol Microbiol* 2016;59:398-400.
65. Abdalla A, Seedahmed E, Bachuwa G, et al. Lung lobar collapse as the first manifestation of pulmonary epithelioid haemangioendothelioma diagnosed with fiberoptic bronchoscopy. *BMJ Case Rep* 2016;2016:bcr2016216411.
66. Yang M, Nguyen BD, Roarke MC. Pulmonary epithelioid hemangioendothelioma: Nuclear medicine and 18F-FDG PET/CT findings. *Rev Esp Med Nucl Imagen Mol* 2015;34:393-5.
67. Semenisty V, Naroditsky I, Keidar Z, et al. Pazopanib for metastatic pulmonary epithelioid hemangioendothelioma-a suitable treatment option: case report and review of anti-angiogenic treatment options. *BMC Cancer* 2015;15:402.
68. Sayah M, VandenBussche C, Maleki Z. Epithelioid hemangioendothelioma in pleural effusion. *Diagn Cytopathol* 2015;43:751-5.
69. Ramchandrar N, Wojtczak HA. Pulmonary epithelioid hemangioendothelioma in a patient with Crohn's disease. *Case Rep Pediatr* 2015;2015:491960.
70. Lee CU, Zreik RT, Boland JM, et al. Radiologic-Pathologic Correlation: Metastatic Pulmonary Epithelioid Hemangioendothelioma of Bone Primary. *J Clin Imaging Sci* 2015;5:50.
71. Kundu S, Misra S, Biswas D, et al. Common Presentation with Uncommon Diagnosis: Multifocal Epithelioid Hemangioendothelioma. *Oman Med J* 2015;30:477-81.
72. Kim M, Chang J, Choi H, et al. Pulmonary epithelioid hemangioendothelioma misdiagnosed as a benign nodule. *World J Surg Oncol* 2015;13:107.
73. Eguchi K, Sawafuji M. Surgical management of a patient with bilateral multiple pulmonary epithelioid hemangioendothelioma: report of a case. *Surg Today* 2015;45:904-6.
74. Yi L, Cheng D, Shi H, et al. Pulmonary epithelioid hemangioendothelioma coexisting with pulmonary nodular amyloidosis: case discussion and review of the literature. *Int J Clin Exp Med* 2014;7:1891-7.
75. Wu XN, Chen MJ, Li DQ, et al. Pulmonary artery pseudoaneurysm caused by a rare vascular tumor: epithelioid hemangioendothelioma. *Thorac Cardiovasc Surg* 2014;62:92-4.

76. Tan GL, Takano A, Cheah FK, et al. A 58-year-old Woman with Dry Cough and Pulmonary Nodules. *Ann Acad Med Singap* 2014;43:59-61.
77. Shao J, Zhang J. Clinicopathological characteristics of pulmonary epithelioid hemangioendothelioma: A report of four cases and review of the literature. *Oncol Lett* 2014;8:2517-22.
78. Mucientes P, Gomez-Arellano L, Rao N. Malignant pleuropulmonary epithelioid hemangioendothelioma - unusual presentation of an aggressive angiogenic neoplasm. *Pathol Res Pract* 2014;210:613-8.
79. Liu K, Xie P, Peng W, et al. The computed tomographic findings of pulmonary epithelioid hemangioendothelioma. *Radiol Med* 2014;119:705-13.
80. Geramizadeh B, Ziyaian B, Dehghani M, et al. Prolonged hemoptysis caused by primary pulmonary epithelioid hemangioendothelioma; a case report and review of the literature. *Iran J Med Sci* 2014;39:223-7.
81. Albores J, Bando J, Barjaktarevic I. A 40-year-old woman with multilobar nodular densities and massive hemoptysis. *Chest* 2014;146:e134-7.
82. Mehta SR, Das A, Barnard N, et al. Metastatic Pulmonary Epithelioid Hemangioendothelioma: A case report and review of the literature. *Respir Med Case Rep* 2012;7:17-20.
83. Dahabreh MM, Hmeideen NI, Najada AS. Multicentric epithelioid hemangioendothelioma involving the lungs, trachea, liver and skeletal muscles. *Respir Med Case Rep* 2012;5:20-2.
84. Tochigi N, Tsuta K, Maeshima AM, et al. Malignant pulmonary epithelioid hemangioendothelioma with hilar lymph node metastasis. *Ann Diagn Pathol* 2011;15:207-12.
85. Ryu HS, Lee SS, Choi HS, et al. A case of pulmonary malignant epithelioid hemangioendothelioma misdiagnosed as adenocarcinoma by fine needle aspiration cytology. *Diagn Cytopathol* 2011;39:801-7.
86. Mizuno Y, Iwata H, Shirahashi K, et al. Pulmonary epithelioid hemangioendothelioma. *Gen Thorac Cardiovasc Surg* 2011;59:297-300.
87. Mizota A, Shitara K, Fukui T. Bevacizumab chemotherapy for pulmonary epithelioid hemangioendothelioma with severe dyspnea. *J Thorac Oncol* 2011;6:651-2.
88. Haruki T, Arai T, Nakamura H, et al. Pulmonary epithelioid hemangioendothelioma with PIGF expression: report of a case. *Thorac Cardiovasc Surg* 2011;59:128-30.
89. Duletić-Nacinović A, Grohovac D, Dobrila-Dintinjana R, et al. Aggressive multifocal form of epithelioid hemangioendothelioma--case report. *Coll Antropol* 2011;35 Suppl 2:289-93.
90. Cazzuffi R, Calia N, Ravenna F, et al. Primary Pulmonary Epithelioid Hemangioendothelioma: A Rare Cause of PET-Negative Pulmonary Nodules. *Case Rep Med* 2011;2011:262674.
91. Ye B, Li W, Liu XY, et al. Multiple organ metastases of Pulmonary Epithelioid Haemangioendothelioma and a review of the literature. *Med Oncol* 2010;27:49-54.
92. Marchiori E, Hochhegger B, Irion KL. Pulmonary epithelioid hemangioendothelioma presenting as multiple large calcified nodules. *Arch Bronconeumol* 2010;46:103-4.
93. Kawachi R, Asamura H. A case of pulmonary epithelioid hemangioendothelioma. *Jpn J Clin Oncol* 2010;40:709.
94. Darbari A, Singh D, Singh PK, et al. Pulmonary epithelioid hemangioendothelioma: A rare pulmonary tumor in differential diagnosis of bronchogenic carcinoma. *Lung India* 2010;27:37-8.
95. Baba H, Tomiyasu M, Makino H, et al. Surgical resection of a primary pulmonary epithelioid hemangioendothelioma in bilateral lungs. *Gen Thorac Cardiovasc Surg* 2010;58:431-3.