

# Case report: sequential use of almonertinib based on the *EGFR* exon 20 insertion mutation achieves long-term control for advanced non-small cell lung cancer patients

# Ruilin Wang<sup>1#</sup>, Sheng Yu<sup>1#</sup>, Limeng Yu<sup>1</sup>, Jiuzhou Zhao<sup>2</sup>, Shuyue Jiao<sup>1</sup>, Qiming Wang<sup>1</sup>, Yufeng Wu<sup>1</sup>

<sup>1</sup>Department of Internal Medicine, The Affiliated Cancer Hospital of Zhengzhou University & Henan Cancer Hospital, Zhengzhou, China; <sup>2</sup>Department of Molecular Pathology, The Affiliated Cancer Hospital of Zhengzhou University & Henan Cancer Hospital, Zhengzhou, China <sup>#</sup>These authors contributed equally to this work.

*Correspondence to*: Prof. Yufeng Wu; Prof. Qiming Wang. Department of Internal Medicine, The Affiliated Cancer Hospital of Zhengzhou University & Henan Cancer Hospital, Zhengzhou 450008, China. Email: zlyywuyufeng3559@zzu.edu.cn; qimingwang1006@163.com.

**Background:** Epidermal growth factor receptor-tyrosine kinase inhibitors (*EGFR*-TKIs) play a dominant role in the treatment of non-small cell lung cancer (NSCLC); however, to date, targeted treatment options have not been identified for patients with *EGFR* exon 20 insertion (ex20ins) mutations. Almonertinib, as the third generation *EGFR*-TKI, can irreversibly bind to *EGFR* ATP binding region and has a favorable therapeutic effect in *EGFR*<sup>+</sup> multiple targets inhibition. Almonertinib is suitable for the treatment of NSCLC patients with disease progression and T790M drug resistance mutation positive after other *EGFR*-TKI treatment.

**Case Description:** We report the case of a female patient with NSCLC with an *EGFR* ex20ins mutation (p.Ala767\_Val769dup) identified by next-generation sequencing (NGS). The patient received systemic chemotherapy after surgical resection of the lesion. After the progression of first-line chemotherapy, the patient received sequential targeted therapy with afatinib and poziotinib, achieving progression-free survival (PFS) of 3.2 and 10.4 months, respectively. After the progression, we chose almonertinib when the patient refused to re-chemotherapy. Under the treatment of almonertinib, the PFS time of the patient reached 14 months.

**Conclusions:** Almonertinib had the most substantial effect, and its use has not been previously reported for NSCLC patients with *EGFR* ex20ins mutations. The successful application of almonertinib reported here indicates that is a potential new treatment regimen for patients with *EGFR* ex20ins mutations.

**Keywords:** *EGFR* exon 20 insertion (ex20ins) mutation; epidermal growth factor receptor-tyrosine kinase inhibitors (*EGFR*-TKIs); non-small cell lung cancer (NSCLC); almonertinib; case report

Submitted Dec 06, 2021. Accepted for publication Jan 28, 2022. doi: 10.21037/tcr-21-2728 View this article at: https://dx.doi.org/10.21037/tcr-21-2728

# Introduction

With the widespread application of next-generation sequencing (NGS), the incidence of rare epidermal growth factor receptor (*EGFR*) gene mutations, including exon 20 insertion (ex20ins) mutations, has continuously increased (1). *EGFR* ex20ins mutations are present in approximately 0.1% to 4% of all non-small cell lung cancer (NSCLC) and account for 4% to 12% of all *EGFR* 

mutations (2,3). The most common *EGFR* ex20ins mutation is A767\_V769dup (2). No history of smoking, female sex and adenocarcinoma are common features of NSCLC with *EGFR* ex20ins mutations (3). The preferred firstline treatment for NSCLC patients with *EGFR* mutationpositive is *EGFR*-tyrosine kinase inhibitors (TKIs); however, ex20ins mutations are associated with primary resistance to *EGFR*-TKIs therapy (4). Therefore, patients with ex20ins mutations generally respond poorly to first- and secondgeneration EGFR-TKIs (5). Currently, the platinum and pemetrexed chemotherapy regimen remains the most effective first-line treatment for patients with EGFR ex20ins mutations, and there are no identified molecular targeted therapeutic drugs (5,6). Targeted therapy is currently widely applied, and the application of targeted drugs for the treatment of NSCLC patients with EGFR ex20ins mutations is of significant importance.

We report the case of a female patient with lung adenocarcinoma with an EGFR ex20ins mutation whose progression-free survival (PFS) was significantly prolonged with almonertinib treatment. This finding provides evidence in support of a new almonertinib-based regimen for the targeted treatment of patients with this class of rare mutations. We present the following case in accordance with the CARE reporting checklist (available at https://tcr. amegroups.com/article/view/10.21037/tcr-21-2728/rc).

# **Case presentation**

In July 2017, a 54-year-old Chinese woman who had never smoked and had no underlying disease was admitted to the hospital with cough and expectoration. Chest computed tomography (CT) showed a 12 mm × 7 mm mass in the middle lobe of the right lung and multiple minute nodules in the interpleural walking region of the right lobe (Figure 1A). Positron emission tomography-computed tomography (PET-CT) revealed a high level of 18F-fluorodeoxyglucose (FDG) avidity in the mass in the right middle lobe. The patient underwent a CT-guided percutaneous lung biopsy, and a pathological diagnosis of lung adenocarcinoma was determined (Figure 1B). In addition, brain magnetic resonance imaging (MRI) and whole-body bone scanning examinations were performed, and no distant metastasis was found. Video-assisted thoracoscopic wedge resection of the right middle lobe was performed under general anesthesia, and the tumor (15 mm  $\times$  10 mm) was found to be located in the middle lobe of the right lung and had invaded the lung visceral pleura, diaphragm and pleura without pleural effusion. Postoperative pathology suggested invasive adenocarcinoma, pT1bN0M1a stage IVa. Pathological analysis revealed that the tumor was negative for the anaplastic lymphoma kinase (ALK) fusion protein (Figure 1C). Medium-abundance mutations in EGFR ex20ins were detected in surgical specimens by quantitative real-time polymerase chain reaction (gRT-PCR, AccBio) (Figure 1D).

With the complete informed consent of the patient, systemic chemotherapy with the "pemetrexed (500  $mg/m^2$ , day 1) plus cisplatinum (25 mg/m<sup>2</sup>/day, days 1-3) plus bevacizumab (400 mg, day 1)" regimen was applied for 4 cycles, and "pemetrexed (500 mg/m<sup>2</sup>, day 1)" monotherapy was maintained for 1 cycle. One cycle is 21 days. During the treatment period, the patient's condition was stable; however, the patient was not regularly treated and reviewed. Since August 2017, the patient has not undergone regular reexamination of CT after operation (Figure 2A). A CT scan up to August 2018 showed an increase in the level of pleural thickening and the number of small nodules (Figure 2B). The patient received 2 cycles of treatment with "pemetrexed  $(500 \text{ mg/m}^2, \text{day 1}, 21 \text{ days})$  plus bevacizumab (400 mg, day 1, 21 days)". Thereafter, the patient did not undergo regular treatment or re-examination.

In February 2019, a CT scan (Figure 2C) indicated that the level of right pleural thickening (including interlobar fissure) had increased more than the anterior range. To determine whether the expression of new, sensitive target gene mutations had arisen after chemotherapy, the patient underwent a right pleural mass puncture biopsy, and the NGS still indicated lung adenocarcinoma with an EGFR ex20ins mutation (p.Ala767\_Val769dup) (Figure 3A,3B). National Comprehensive Cancer Network (NCCN) guidelines suggest that treatment with the secondgeneration EGFR-TKI afatinib has better efficacy and vields a substantial PFS benefit. In March 2019, the patient regularly received afatinib (40 mg daily, p.o.) targeted therapy and was reviewed regularly. During this period, the patient did not complain of toxic symptoms. Tumor progression was observed after 3.2 months. It has been suggested that tumors with EGFR ex20ins mutations are more sensitive to poziotinib (a second-generation EGFR-TKI). In June 2019, the patient's targeted therapy was changed to poziotinib (14 mg daily, p.o.) and her condition was stable during the regular treatment. During the treatment, the patient developed intermittent diarrhea and dry skin. However, in April 2020 (Figure 3C), a CT scan revealed obvious tumor progression. Compared with that observed on the previous CT scan, the right pleural membrane had thickened, multiple nodules had increased in size and right malignant pleural effusion had emerged, resulting in local atelectasis of the right lung.

The patient refused chemotherapy, and considering the favorable treatment efficacy of the third-generation EGFR-TKI almonertinib in  $EGFR^{+}$  multiple targets inhibition, we initiated almonertinib (110 mg daily, p.o.) therapy in

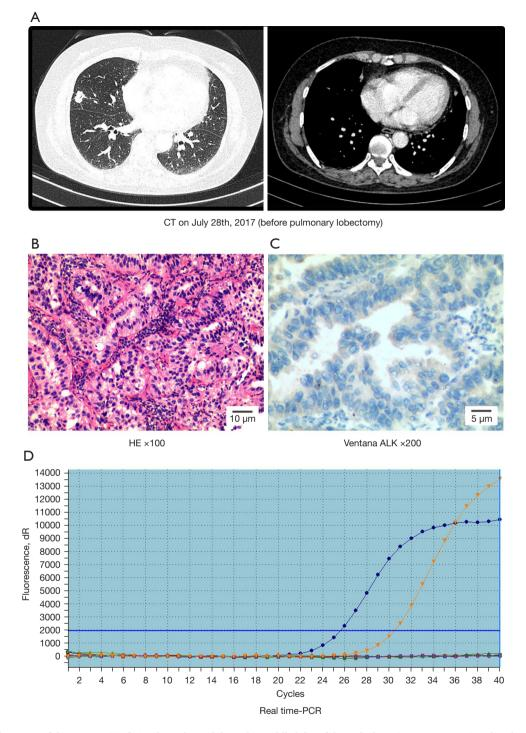

**Figure 1** The diagnosis of the patient. (A) CT indicated a nodule in the middle lobe of the right lung  $(12 \text{ mm} \times 7 \text{ mm})$  and multiple small nodules in the interpleural walking region of the right lobe. (B) The right lung mass puncture biopsy suggested adenocarcinoma (×100). Staining method: Hematoxylin-eosin staining. (C) The postoperative specimen pathology suggested lung adenocarcinoma with ALK fusion protein-negative (×200). Staining method: Ventana ALK IHC. (D) The amplification plots of RT-PCR sequencing suggested the discovery of ex20ins mutations within the exon 20 detection range of the *EGFR* gene and mutations were moderate abundance (17.35%) (orange). CT, computed tomography; ALK, anaplastic lymphoma kinase; RT-PCR, real-time polymerase chain reaction; *EGFR*, epidermal growth factor receptor.

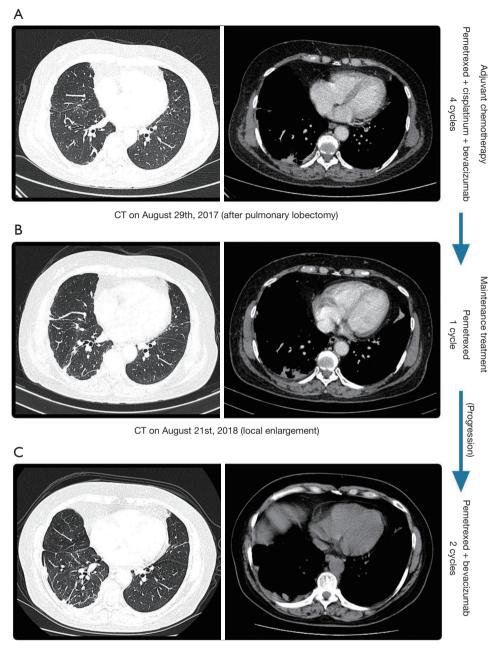

CT on February 28th, 2019 (PD after chemotherapy)

**Figure 2** Chest CT scans of the patient during chemotherapy. (A) Postoperative CT showing the partial resection of the right lung middle lobe and right pleural thickening (pleural metastasis was considered). Systemic chemotherapy was given with "pemetrexed plus cisplatinum plus bevacizumab" for 4 cycles, and "pemetrexed" was maintained for 1 cycle. Regular review was performed until the local tumor was enlarged. (B) CT suggested that the right pleural membrane thickness had increased. After 2 cycles of "pemetrexed plus bevacizumab" chemotherapy, the patient did not receive regular treatment and re-examination. (C) CT indicated progression when the patient returned to the hospital for review. CT, computed tomography.

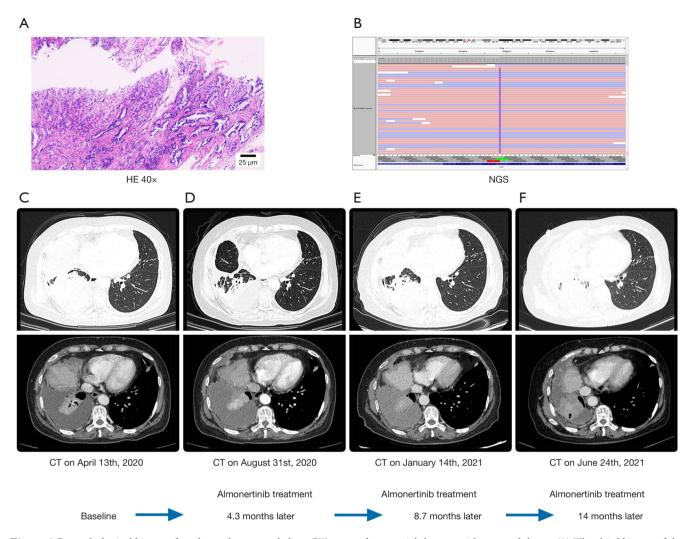

**Figure 3** Re-pathological biopsy after chemotherapy and chest CT scans of sequential therapy with targeted drugs. (A) The third biopsy of the enlarged primary lung lesion after systemic chemotherapy still suggested adenocarcinoma (×40). Staining method: Hematoxylin-eosin staining. (B) IGV showed that the non frame-shift insertion mutations (c.2300-2308dup) were detected in the *EGFR* gene exon 20 by NGS, and amino acid change to p.Ala767\_Val769dup (ex20ins). (C) CT scans before almonertinib treatment. (D) CT scans after 4.3 months of treatment with almonertinib. (E) CT scans after 8.7 months of treatment with almonertinib. (F) CT scans after 14 months of treatment with almonertinib. NGS, next-generation sequencing; CT, computed tomography; IGV, integrative genomics viewer; *EGFR*, epidermal growth factor receptor.

April 2020. After 2 months of treatment, the patient's chest tightness had reduced and no adverse reactions arose. In August 2020 (*Figure 3D*), after 4.3 months of treatment, a CT scan revealed that the pleural effusion had reduced and that the tumor was stable. Subsequently, the patient was regularly reviewed. In January 2021, a CT scan indicated that the patient's condition remained stable (*Figure 3E*). The patient then continued to take the medication regularly and was regularly reviewed. In June 2021, the patient developed chest tightness, shortness of breath and other symptoms,

and a CT scan indicated tumor progression (*Figure 3F*). The overall PFS of almonertinib treatment was 14 months.

All procedures performed in this study were in accordance with the ethical standards of the institutional and/or national research committee(s) and with the Helsinki Declaration (as revised in 2013). Written informed consent was obtained from the patient for publication of this case report and accompanying images. A copy of the written consent is available for review by the editorial office of this journal.

1840

#### Discussion

With the identification of lung cancer-related genes and the development of corresponding targeted therapies, EGFR mutations have become an important predictor of the effectiveness of targeted therapy with EGFR-TKIs (7). NGS is an important detection method that can detect not only common drug-sensitive mutations, such as exon 19 deletion mutations and the exon 21-L858R point mutation, but also rare drug-resistant mutations such as ex20ins mutations (8,9). Rare and common mutations have similar clinicopathological characteristics, but common mutations respond well to EGFR-TKIs and rare mutations are associated with primary TKIs resistance (5,10,11). Thus, EGFR-TKIs has shorter PFS and lower disease control rates (DCRs) in patients with EGFR ex20ins mutations than those in patients with EGFR sensitive mutations (5,7,12). The preferred first-line regimen for NSCLC patients with sensitive EGFR mutations has changed chemotherapy to targeted therapy (13). Targeted therapy significantly improves the quality of life and prognosis of patients with NSCLC with drug-sensitive mutations compared with that of patients without targetable gene mutations who receive conventional chemotherapy (4). The incidence of EGFR ex20ins mutations is extremely low, and sufficient clinical trial evidence for their treatment is still lacking. However, TKIs treatment are critical, and studies have shown that irreversible TKIs can be effective for patients with such rare EGFR mutations (7). Second-generation EGFR-TKIs (afatinib and poziotinib) and third-generation EGFR-TKIs (almonertinib) irreversibly bind to mutant receptors (14). Almonertinib, as the third generation EGFR-TKI, can irreversibly bind to EGFR ATP binding region, and it is suitable for the treatment of NSCLC patients with disease progression and T790M drug resistance mutation positive after other EGFR-TKI treatment. These findings indicate that the application of these drugs is a potentially feasible therapeutic regimen for the targeted therapy of NSCLC with EGFR ex20ins mutations.

EGFR ex20ins is the most common rare mutation and may activate EGFR through rearranging the C-spiral; however, the affinity of this mutation for EGFR-TKIs is significantly inferior to that of other sensitive mutations (15). Thus, tumors with the ex20ins mutations are more invasive and have a worse prognosis than those with EGFR sensitive mutations and wild type EGFR (16). For patients with ex20ins mutations, the preferred treatment is often chemotherapy rather than EGFR-TKIs (3,5). Therefore, this patient was treated with "pemetrexed plus cisplatinum plus bevacizumab", a first-line chemotherapy regimen for lung adenocarcinoma. It has been found that the PFS and OS of patients with ex20ins mutations undergoing chemotherapy were significantly shorter than those of patients with wild type EGFR (17). Due to limited clinical research, no determined molecular targeted drugs have been developed to address disease progression after chemotherapy. Previous studies have shown that the PFS after afatinib (a second-generation EGFR-TKI) treatment is significantly better than that after first-generation EGFR-TKIs treatment (11.3 vs. 3.6 months, P=0.03) (18). However, the PFS of this patient after afatinib treatment was only 3.2 months. Studies have shown that poziotinib has a good inhibitory effect not only on tumors that overexpress HER2 but also on those with EGFR ex20ins mutations (19). Poziotinib, which is small in size and has greater flexibility, can overcome the stereospecific blockade (size and configuration) of the drug binding site caused by the ex20ins mutation and thus can effectively combine with this mutated EGFR (10,20). Thus, tumors with ex20ins mutations are more sensitive to poziotinib than to other similar TKIs (afatinib and osimertinib), and can serve as an effective inhibitor of the EGFR ex20ins mutation (10). Unfortunately, this patient gradually developed drug resistance to poziotinib, with PFS for approximately 10.4 months. Almonertinib, a new third-generation EGFR-TKI, was modified on the basis of osimertinib, and cyclopropyl group was used instead of methyl group in indole ring. It irreversibly binds to the EGFR ATP binding region and produces irreversible inhibition of EGFRmediated resistance and can be used to treat NSCLC patients with EGFR ex20ins mutations (14). We therefore treated the patient with almonertinib with good efficacy. The patient's PFS with almonertinib treatment was 14 months. However, the specific mechanism of the drug's effect needs to be further researched.

# Conclusions

This case report of a patient with a rare *EGFR* ex20ins (p.Ala767\_Val769dup) mutation indicates that almonertinib treatment is a potential new option for patients with such mutations. Sequential therapy with *EGFR*-TKIs leads to longer patient survival times. To date, researchers have proposed many therapeutic regimens for the targeted therapy of tumors with *EGFR* ex20ins mutations, but a

unified and exact approach has not yet been determined. Since different *EGFR* ex20ins mutations lead to different structures and functions, their complex mechanisms have not been clearly defined and distinct individual differences are present. Further studies should be conducted on the effectiveness of different irreversibly binding *EGFR*-TKIs for tumors with ex20ins mutations and the response of different subgroups of ex20ins mutations to the same *EGFR*-TKIs.

## Acknowledgments

Funding: None.

# Footnote

*Reporting Checklist:* The authors have completed the CARE reporting checklist. Available at https://tcr.amegroups.com/article/view/10.21037/tcr-21-2728/rc

Peer Review File: Available at https://tcr.amegroups.com/ article/view/10.21037/tcr-21-2728/prf

*Conflicts of Interest:* All authors have completed the ICMJE uniform disclosure form (available at https://tcr.amegroups.com/article/view/10.21037/tcr-21-2728/coif). The authors have no conflicts of interest to declare.

*Ethical Statement:* The authors are accountable for all aspects of the work in ensuring that questions related to the accuracy or integrity of any part of the work are appropriately investigated and resolved. All procedures performed in this study were in accordance with the ethical standards of the institutional and/or national research committee(s) and with the Helsinki Declaration (as revised in 2013). Written informed consent was obtained from the patient for publication of this case report and accompanying images. A copy of the written consent is available for review by the editorial office of this journal.

*Open Access Statement:* This is an Open Access article distributed in accordance with the Creative Commons Attribution-NonCommercial-NoDerivs 4.0 International License (CC BY-NC-ND 4.0), which permits the non-commercial replication and distribution of the article with the strict proviso that no changes or edits are made and the original work is properly cited (including links to both the

formal publication through the relevant DOI and the license). See: https://creativecommons.org/licenses/by-nc-nd/4.0/.

#### References

- Watanabe M, Kawaguchi T, Isa S, et al. Ultra-Sensitive Detection of the Pretreatment EGFR T790M Mutation in Non-Small Cell Lung Cancer Patients with an EGFR-Activating Mutation Using Droplet Digital PCR. Clin Cancer Res 2015;21:3552-60.
- Fang W, Huang Y, Hong S, et al. EGFR exon 20 insertion mutations and response to osimertinib in non-small-cell lung cancer. BMC Cancer 2019;19:595.
- Yasuda H, Kobayashi S, Costa DB. EGFR exon 20 insertion mutations in non-small-cell lung cancer: preclinical data and clinical implications. Lancet Oncol 2012;13:e23-31.
- Passaro A, Mok T, Peters S, et al. Recent Advances on the Role of EGFR Tyrosine Kinase Inhibitors in the Management of NSCLC With Uncommon, Non Exon 20 Insertions, EGFR Mutations. J Thorac Oncol 2021;16:764-73.
- Xu J, Jin B, Chu T, et al. EGFR tyrosine kinase inhibitor (TKI) in patients with advanced non-small cell lung cancer (NSCLC) harboring uncommon EGFR mutations: A realworld study in China. Lung Cancer 2016;96:87-92.
- Wu JY, Yu CJ, Shih JY. Effectiveness of Treatments for Advanced Non-Small-Cell Lung Cancer With Exon 20 Insertion Epidermal Growth Factor Receptor Mutations. Clin Lung Cancer 2019;20:e620-30.
- Zhang Q, Cui Y, Zhang J, et al. Comparison of the characteristics of uncommon epidermal growth factor receptor (EGFR) mutations and EGFR-tyrosine kinase inhibitor treatment in patients with non-small cell lung cancer from different ethnic groups. Exp Ther Med 2020;19:3513-20.
- Goodwin S, McPherson JD, McCombie WR. Coming of age: ten years of next-generation sequencing technologies. Nat Rev Genet 2016;17:333-51.
- Chang Q, Qiang H, Qian J, et al. Epidermal Growth Factor Receptor Mutation Status and Response to Tyrosine Kinase Inhibitors in Advanced Chinese Female Lung Squamous Cell Carcinoma: A Retrospective Study. Front Oncol 2021;11:652560.
- Robichaux JP, Elamin YY, Tan Z, et al. Mechanisms and clinical activity of an EGFR and HER2 exon 20-selective kinase inhibitor in non-small cell lung cancer. Nat Med

2018;24:638-46.

- Yasuda H, Park E, Yun CH, et al. Structural, biochemical, and clinical characterization of epidermal growth factor receptor (EGFR) exon 20 insertion mutations in lung cancer. Sci Transl Med 2013;5:216ra177.
- Chen D, Song Z, Cheng G. Clinical efficacy of firstgeneration EGFR-TKIs in patients with advanced nonsmall-cell lung cancer harboring EGFR exon 20 mutations. Onco Targets Ther 2016;9:4181-6.
- Lei L, Wang WX, Zhu YC, et al. Potential mechanism of primary resistance to icotinib in patients with advanced non-small cell lung cancer harboring uncommon mutant epidermal growth factor receptor: A multi-center study. Cancer Sci 2020;111:679-86.
- 14. Li M, Zhou CZ, Yang JJ, et al. The in cis compound EGFR mutations in Chinese advanced non-small cell lung cancer patients. Cancer Biol Ther 2019;20:1097-104.
- Vyse S, Huang PH. Targeting EGFR exon 20 insertion mutations in non-small cell lung cancer. Signal Transduct Target Ther 2019;4:5.

**Cite this article as:** Wang R, Yu S, Yu L, Zhao J, Jiao S, Wang Q, Wu Y. Case report: sequential use of almonertinib based on the *EGFR* exon 20 insertion mutation achieves long-term control for advanced non-small cell lung cancer patients. Transl Cancer Res 2022;11(6):1836-1843. doi: 10.21037/tcr-21-2728

- Zappa C, Mousa SA. Non-small cell lung cancer: current treatment and future advances. Transl Lung Cancer Res 2016;5:288-300.
- Guo G, Li G, Liu Y, et al. Next-Generation Sequencing Reveals High Uncommon EGFR Mutations and Tumour Mutation Burden in a Subgroup of Lung Cancer Patients. Front Oncol 2021;11:621422.
- van Veggel B, de Langen AJ, Hashemi SMS, et al. Afatinib and Cetuximab in Four Patients With EGFR Exon 20 Insertion-Positive Advanced NSCLC. J Thorac Oncol 2018;13:1222-6.
- Koga T, Kobayashi Y, Tomizawa K, et al. Activity of a novel HER2 inhibitor, poziotinib, for HER2 exon 20 mutations in lung cancer and mechanism of acquired resistance: An in vitro study. Lung Cancer 2018;126:72-9.
- Riess JW, Gandara DR, Frampton GM, et al. Diverse EGFR Exon 20 Insertions and Co-Occurring Molecular Alterations Identified by Comprehensive Genomic Profiling of NSCLC. J Thorac Oncol 2018;13:1560-8.