

Primary renal lymphoma: a case report and review of the literature

Kai Zhao*, Qijie Zhang*, Rong Cong*, Yamin Wang, Zengjun Wang, Ninghong Song

Department of Urology, The First Affiliated Hospital of Nanjing Medical University, Nanjing 210029, China **These authors contributed equally to this work.

Correspondence to: Ninghong Song. Department of Urology, The First Affiliated Hospital of Nanjing Medical University, Nanjing 210029, China. Email: songninghong_urol@163.com.

Abstract: Although renal involvement is common in non-Hodgkin's lymphoma (NHL), primary renal NHL is a rare disease. Diffuse large B-cell lymphoma (DLBCL) is the most common subtype of NHL and is responsible for 30–40% of adult NHL cases globally. Here, we present a case of a 68-year-old man with right flank pain who underwent retroperitoneal laparoscopic radical nephrectomy for an enlarged right kidney, with evidence of an infiltrating mass. Postoperative histopathological examination revealed primary renal DLBCL. Primary renal lymphoma (PRL) is quite rare, and clinicians should try to ensure early diagnosis and treatment with standardized and systematic chemotherapy.

Keywords: Primary renal lymphoma (PRL); non-Hodgkin's lymphoma (NHL); diffuse large B-cell lymphoma (DLBCL); case report

Received: 05 August 2019; Accepted: 21 November 2019; Published: 30 April 2020. doi: 10.21037/acr.2019.12.03

View this article at: http://dx.doi.org/10.21037/acr.2019.12.03

Introduction

Diffuse large B-cell lymphoma (DLBCL) is the most common subtype of non-Hodgkin's lymphoma (NHL) and is responsible for 30-40% of adult NHL cases globally, according to the World Health Organization's (WHO) classification of neoplastic diseases of the hematological and lymphatic systems (1). This tumor is clinically, morphologically, and genetically heterogeneous. At present, the advent of genomic technologies has allowed molecular subtyping of this heterogeneous disease process in both human and dogs (2-4). Although renal involvement has been reported in 30-60% of all patients diagnosed with NHL (5), primary renal lymphoma (PRL) is a very rare disease and is often mistaken for renal cell carcinoma (RCC). Occasionally, patients with PRL present with nonspecific symptoms and signs, as well as flank pain, weight loss, fever, hematuria, and a palpable mass (6). In addition, the B-cell immunophenotype of PRL is a common pathological type (7), and so far, more than 50 cases have been reported in the literature.

Here, we report a 68-year-old man who presented with right flank pain and an approximately 9 cm solid

mass in the right kidney on computed tomography (CT). After retroperitoneal laparoscopic radical nephrectomy, postoperative histopathological examination revealed a primary renal DLBCL.

Case presentation

A 68-year-old Chinese man visited the local hospital because of persistent pain on the right side of his waist. The pain lasted for half a year and recently worsened. He underwent an enhanced CT examination (*Figure 1*) in the local hospital, and a mass (8.5×6.8 cm in diameter) was noted in the right kidney. He was then transferred to our hospital for surgical treatment. During the course of the disease, he did not lose weight. He had a history of hypertension, and he had undergone cholecystectomy in 2008. He denied any history of familial infective or genetic disease.

His laboratory results were as follows: blood glucose level, 6.2 mmol/L (reference range, 3.9–6.10 mmol/L); lactate dehydrogenase level, 305 U/L (reference range, 140–271 U/L); serum creatinine level, 72.0 μmol/L (reference range, 44.0–133.0 μmol/L); albumin level, 37.7 g/L (reference range, 40.0–55.0 g/L); erythrocyte

Page 2 of 6 AME Case Reports, 2020

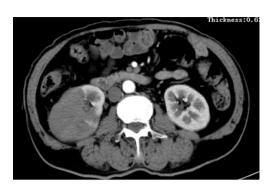

Figure 1 A contrast-enhanced CT finding at the disease onset shows a huge mass (8.5×6.8 cm in diameter) of the right kidney.

sedimentation rate, 32.00 mm/h (reference range, 0–15 mm/h); leukocyte count, 5.07×10^9 /L (reference range, 3.50×10^9 – 9.50×10^9 /L); erythrocyte count, 3.85×10^{12} /L (reference range, 4.30×10^{12} – 5.80×10^{12} /L); hemoglobin level, 112 g/L (reference range, 130–175 g/L). Routine urine and stool tests were normal.

He underwent radical nephrectomy and lymph node dissection. Postoperative immunohistochemical staining (*Figure 2*) showed DLBCL with the following results: CD3(-), CD20(+++), Pax-5(+++), Ki-67(>80%,+), CD10(+), Bcl6(+), MUM1(+), Bcl2(+), CMyc(+), CD30(-), CK(-), CD21(-), CD5(-), EMA(-). He was considered to

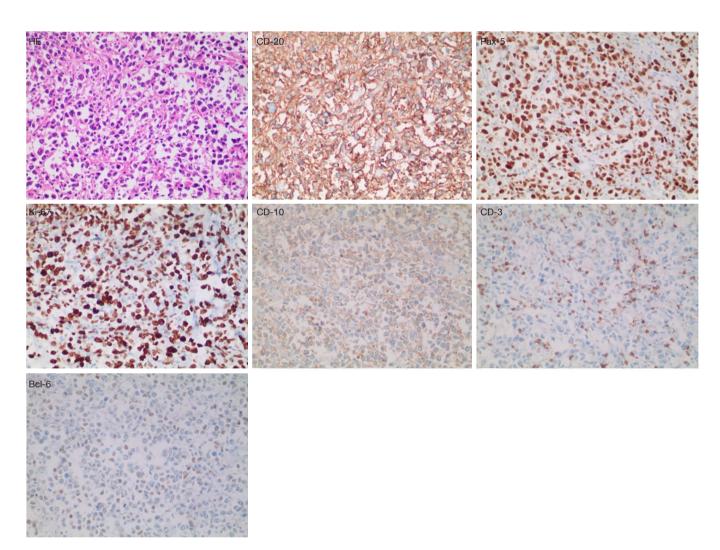

Figure 2 Immunohistochemistry staining of the resected right renal kidney. The antibodies used were as listed in the right below boxes of each representative graph (x200).

AME Case Reports, 2020 Page 3 of 6

have DLBCL (origin at the germinal center). Postoperative pathology and immunohistochemistry indicated DLBCL, which only localized in the kidney. Bone marrow biopsy and CT of the chest region did not show any evidence of lymphoma invasion. According to the findings, he was diagnosed with PRL. After operation the patient received the R-CHOP (rituximab, cyclophosphamide, doxorubicin, vincristine and prednisolone) regimen for eight standard courses, and achieved remission to a large extent. Follow-up results showed no recurrence and metastasis. Usually, PRL patients show improved outcome after the addition of rituximab to the CHOP regimen (8).

Discussion

It is common for NHL to occur in the kidney. However, PRL is an argumentative and rare disease because the renal

parenchyma lacks lymphatic vessels (7). Several cases have been reported in the literature, but consistent diagnostic criteria of PRL have not been established. Stallone *et al.* assessed 29 cases of PRL that satisfied the following three diagnostic criteria: (I) lymphoma renal infiltration; (II) non-obstructive single or bilateral kidney enlargement; (III) no extra renal localization at the time of diagnosis (9).

As shown in *Table 1*, a total of 46 cases of PRL (10-12) have been reported from 1990 until now. Among these cases, nearly 90% involved patients who were aged more than 50 years. The male-to-female ratio was about 2:1, indicating that this disease is more common in men. Additionally, the proportion of patients with unilateral renal involvement was higher than the proportion of patients with bilateral renal involvement. The most common histology type of PRL was DLBCL and the second most common was marginal zone lymphoma (MZL). The most

Table 1 Case reports of primary renal lymphoma since 1990

Gender	Age	Symptoms	Surgical treatment	Pathology	Chemotherapy	Prognosis
М	75	High fever	Nephrectomy	DLBCL	Chemo	Dead
M	22	Edema	No	DLBCL	EPOCH	Remission
M	84	Undefined	No	DLBCL	R-CHOP	Remission-recurrence
M	56	Pain, fever	Nephrectomy	DLBCL	R-chemo	Remission
F	82	Undefined	Nephrectomy	MZL	R-chemo	Remission
М	42	Pain	No	DLBCL	R-chemo	Remission
M	39	Pain	Nephrectomy	NHL	Chemo	Remission
М	77	Hematuria	No	MZL	Radiation	Remission
М	78	Pain	Nephrectomy	DLBCL	Chemo	Remission
М	73	Undefined	No	DLBCL	Undefined	Undefined
М	77	Malaise	Nephrectomy	DLBCL	R-chemo	Remission
F	57	Pain, fever	No	B cell	CHOP	Undefined
F	62	Pain	Nephrectomy	DLBCL	R-chemo	Remission-recurrence
М	58	Headache	Nephrectomy	DLBCL	R-chemo	Undefined
М	83	Undefined	No	MZL	Chemo	Remission
М	66	Undefined	Nephrectomy	MZL	No	Remission
F	75	Undefined	Nephrectomy	MZL	Chemo	Remission
М	54	Undefined	No	MZL	Chemo	Remission
М	65	Undefined	No	MZL	No	Remission
F	77	Undefined	No	MZL	Undefined	Remission

Table 1 (continued)

Page 4 of 6 AME Case Reports, 2020

Table 1 (continued)

Gender	Age	Symptoms	Surgical treatment	Pathology	Chemotherapy	Prognosis
М	21	Pain, fever	No	DLBCL	Chemo	Remission
Undefined	77	Undefined	No	DLBCL	R-chemo	Remission
F	71	Pain	Nephrectomy	DLBCL	CHOP	PD
М	68	Fever	No	DLBCL	No	Dead
М	53	ARF	Nephrectomy	MZL	No	Remission
F	83	Pain, fever	No	MZL	R-chemo	Remission
М	82	Pain	No	DLBCL	Chemo	Undefined
М	45	Pain, fever	Nephrectomy	MZL	Chemo	Remission-recurrence
М	62	Hematuria	No	FL	Chemo	Dead
М	77	Undefined	Nephrectomy	MZL	No	Remission
М	50	Undefined	Nephrectomy	MZL	No	Remission
F	51	Pain	Nephrectomy	SNC	Chemo	PD
F	70	Fever	Nephrectomy	DLBCL	R-chemo	Remission
F	27	Fever	No	DLBCL	R-chemo	Remission
М	61	Undefined	Nephrectomy	DLBCL	Chemo	Undefined
F	63	Pain	No	DLBCL	Chemo	PD
М	60	Pain	Nephrectomy	DLBCL	Chemo	Remission-recurrence
F	60	Pain	Nephrectomy	DLBCL	Chemo	Remission
М	59	Pain	Nephrectomy	SNC	Chemo	Remission
F	52	Pain	Nephrectomy	DLBCL	Chemo	Remission-recurrence
M*	68	Pain	Nephrectomy	DLBCL	R-CHOP	Remission
М	78	Pain	Nephrectomy	DLBCL	No	Dead
М	4	Fatigue	No	DLBCL	CHOP	Remission
М	37	Pain, distention	No	DLBCL	No	Dead
М	51	Pain	Nephrectomy	NHL	Chemo	Remission
М	13	Fatigue, arthralgia	No	T lymphoblastic lymphoma	Chemo	Dead

^{*,} present case. M, male; F, female; DLBCL, diffuse large B cell lymphoma; MZL, marginal zone lymphoma; SNC, small non-cleaved cell lymphoma; NHL, non-Hodgkin lymphoma; R, rituximab; PD, progress of disease; ARF, acute renal failure.

common symptoms of PRL were pain and fever, and the condition of the majority of patients showed remission to some extent after chemotherapy. Compared with other urological tumors, PRL has some unique imaging features. Usually plain CT scan shows that primary renal DLBCL is homogeneous or slightly low-density lump, with unclear border. While enhanced CT shows mild enhancement, and the degree of enhancement is lower than that of normal

renal parenchyma. In addition, PRL often lacks a blood supply and rarely invades the inferior vena cava as shown by CT. Moreover, the center of the PRL tumor is outside the renal collection system. These characteristics can help differentiate from other urologic tumors.

In 2008, Ladha et al. reported that a 62-year-old man who presented with right flank pain and a right renal mass on CT left against medical advice and underwent

AME Case Reports, 2020 Page 5 of 6

nephrectomy elsewhere. Histopathology revealed DLBCL. Although it is a rare disorder, overlooking PRL as one of the causes of a renal mass can lead to disseminated disease and unnecessary nephrectomy (5). In 2016, Fujizuka et al. reported that a 75-year-old man presenting with high fever and swelling of the left kidney was initially treated for severe pyelonephritis and the pathological diagnosis after left kidney nephrectomy was primary renal DLBCL (12). In view of the aggressive nature and poor prognosis of this condition, early diagnosis and timely treatment is essential. Currently, many examinations, including bone marrow biopsy, renal biopsy, immunohistochemistry, thoracoabdominal CT (9), and PET/CT (13), can help in the diagnosis of PRL. Although patients with PRL have poor prognosis, combined and intensive therapy, such as chemotherapy followed by radiation, may increase survival and improve quality of life (14). Patients who do not receive standard courses of chemotherapy or radiation treatment because of severe complications and other special circumstances may have limited disease free survival. In this case, we present a patient with a unilateral renal mass due to massive lymphomatous infiltration of the right kidney, which was diagnosed as primary renal diffuse large B-cell NHL according to postoperative pathological findings. Clinicians should try to ensure preoperative diagnosis and avoid unnecessary radical diagnostic nephrectomy, as patients with PRL can have a positive outcome after standardized and systematic chemotherapy.

Acknowledgments

We acknowledge our patient for providing informed consent for this case report.

Funding: This work is supported by a grant from Class A of Key Medical Talents in Jiangsu Province [ZDRCA2016009 (EO16)].

Footnote

Conflicts of Interest: All authors have completed the ICMJE uniform disclosure form (available at http://dx.doi. org/10.21037/acr.2019.12.03). The authors have no conflicts of interest to declare.

Ethical Statement: The authors are accountable for all aspects of the work in ensuring that questions related to the accuracy or integrity of any part of the work are appropriately investigated and resolved. The study

was approved by the Institutional Review Board of the First Affiliated Hospital of Nanjing Medical University. Written informed consent was obtained from the patient for publication of this case report and any accompanying images. A copy of the written consent is available for review by the Editor-in-Chief of this journal.

Open Access Statement: This is an Open Access article distributed in accordance with the Creative Commons Attribution-NonCommercial-NoDerivs 4.0 International License (CC BY-NC-ND 4.0), which permits the noncommercial replication and distribution of the article with the strict proviso that no changes or edits are made and the original work is properly cited (including links to both the formal publication through the relevant DOI and the license). See: https://creativecommons.org/licenses/by-nc-nd/4.0/.

References

- Menon MP, Pittaluga S, Jaffe ES. The histological and biological spectrum of diffuse large B-cell lymphoma in the World Health Organization classification. Cancer J 2012;18:411-20.
- Harrington BK, Gardner HL, Izumi R, et al. Preclinical Evaluation of the Novel BTK Inhibitor Acalabrutinib in Canine Models of B-Cell Non-Hodgkin Lymphoma. PLoS One 2016;11:e0159607.
- Richards KL, Motsinger-Reif AA, Chen HW, et al. Gene profiling of canine B-cell lymphoma reveals germinal center and postgerminal center subtypes with different survival times, modeling human DLBCL. Cancer Res 2013;73:5029-39.
- 4. Frantz AM, Sarver AL, Ito D, et al. Molecular profiling reveals prognostically significant subtypes of canine lymphoma. Vet Pathol 2013;50:693-703.
- 5. Ladha A, Haider G. Primary renal lymphoma. J Coll Physicians Surg Pak 2008;18:584-5.
- Erdoğmuş Ş, Aktürk S, Kendi Çelebi Z, et al. Diffuse Large B-Cell Lymphoma Presenting with Bilateral Renal Masses and Hematuria: A Case Report. Turk J Haematol 2016;33:159-62.
- 7. Okuno SH, Hoyer JD, Ristow K, et al. Primary renal non-Hodgkin's lymphoma. An unusual extranodal site. Cancer 1995;75:2258-61.
- 8. Jindal B, Sharma SC, Das A, et al. Indolent behaviour of low-grade B cell lymphoma of mucosa-associated lymphoid tissue arising in the kidney. Urol Int 2001;67:91-3.

Page 6 of 6 AME Case Reports, 2020

9. Stallone G, Infante B, Manno C, et al. Primary renal lymphoma does exist: case report and review of the literature. J Nephrol 2000;13:367-72.

- 10. Hagihara M, Hua J, Iwaki Y, et al. Primary renal lymphoma: a case report and literature review. Intern Med 2015;54:2655-9.
- 11. Wang Y, Guo S. Primary renal diffuse large B-cell lymphoma with central nervous system involvement: a rare case report and literature review. Int J Clin Exp Pathol 2015;8:7045-9.
- 12. Fujizuka Y, Suzuki T, Suzuki K, et al. A Case of Primary

doi: 10.21037/acr.2019.12.03

Cite this article as: Zhao K, Zhang Q, Cong R, Wang Y, Wang Z, Song N. Primary renal lymphoma: a case report and review of the literature. AME Case Rep 2020;4:8.

- Renal Malignant Lymphoma Initially Managed as Severe Pyelonephritis in a Patient Undergoing Hemodialysis. Hinyokika Kiyo 2016;62:131-4.
- 13. Ye XH, Chen LH, Wu HB, et al. 18F-FDG PET/ CT evaluation of lymphoma with renal involvement: comparison with renal carcinoma. South Med J 2010;103:642-9.
- 14. Geetha N, Shahid A, Rajan V, et al. Primary renal lymphoma-a case report. Ecancermedical science 2014;8:466.