

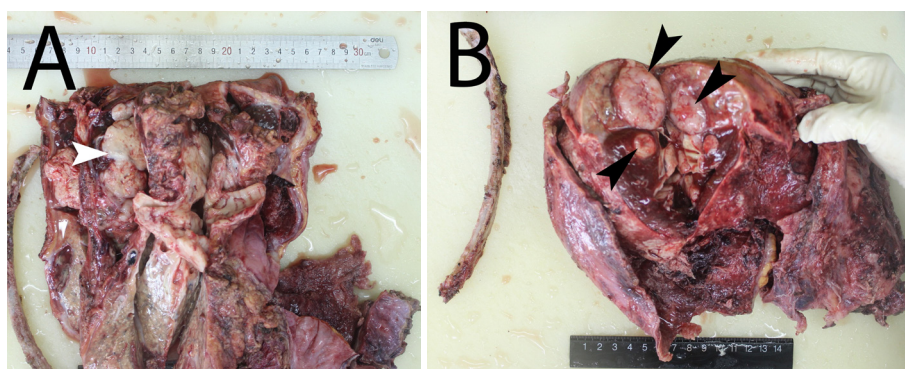


Figure S1 Surgical pathology. The mass (arrowheads) exhibiting a grayish-white coloration (A), with a rough and firm texture (B).

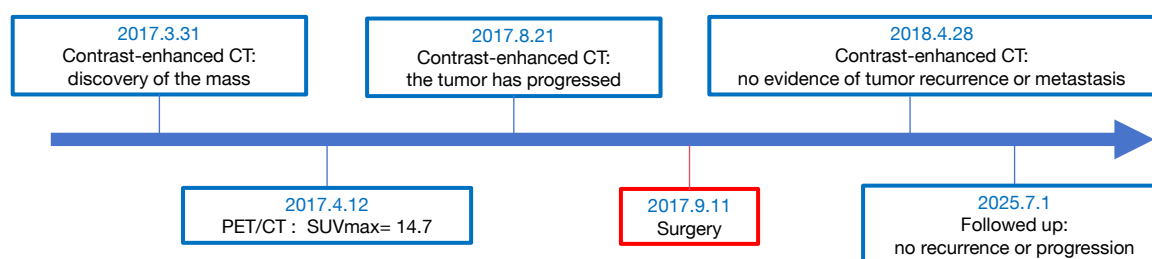

Figure S2 Diagnostic and therapeutic timeline. Key milestones from initial detection to 2025.7.1 being shown. CT, computed tomography; PET/CT, positron emission tomography/computed tomography; SUVmax, maximum standardized uptake value.