## Supplementary

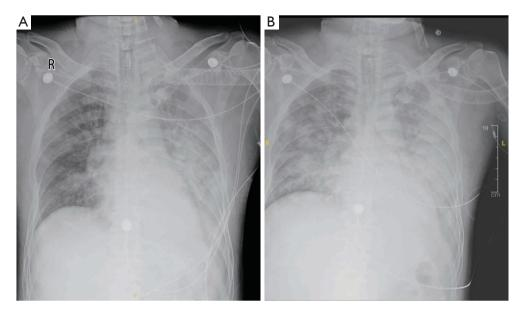

**Figure S1** Chest radiograph at D1 and D3 after ICU admission: (A) Chest radiograph at D1 admission to ICU; (B) the repeated chest radiograph at D3 after ICU admission, showing a progressive multiple patchy shadows on both lungs, especially for the right lung and left upper lobe. ICU, intensive care unit.