Supplementary

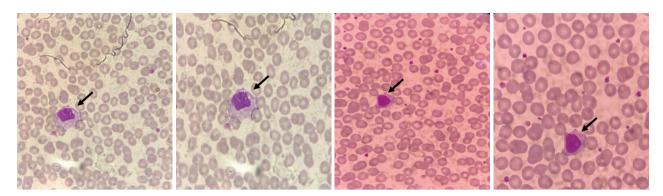

Figure S1 Wright-Giemsa stained peripheral blood smear showing representative forms of atypical lymphocytes observed in 23 patients with COVID-19 (Marked by the arrow).