Supplementary

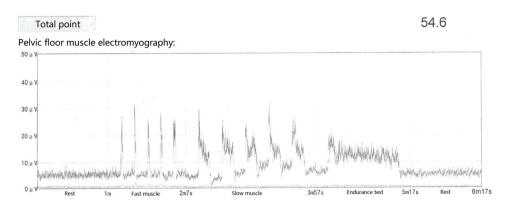

Figure S1 Representative electromyography of pelvic floor dysfunction (PFD). The patient had a score of 54.6 at 42 days postpartum, suggesting PFD.