

Height = 172cm
Upper segment = 67cm
Lower segment = 105cm
Arm span = 170cm



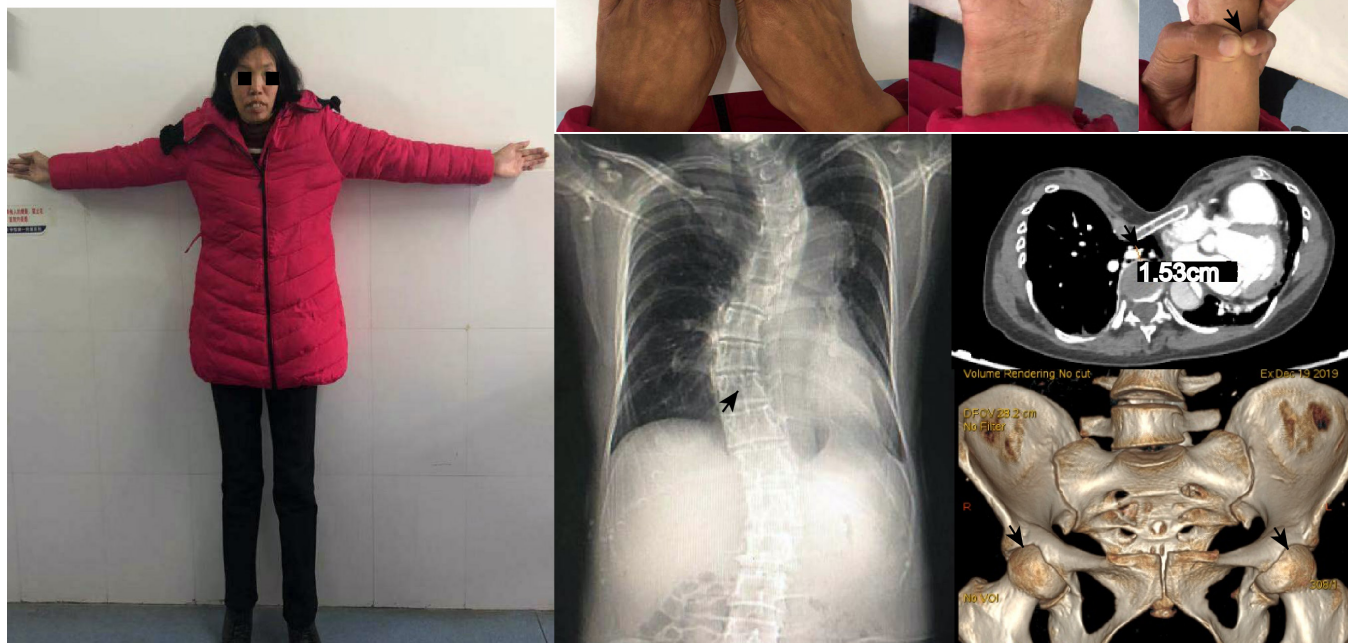

Figure S1 Skeletal features of the proband: note the wrist and thumb sign, pectus carinatum, and mild scoliosis.