Supplementary

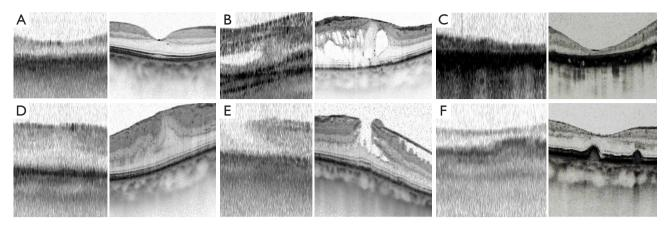

Figure S1 Comparison of the foveal image between SS-OCT (left) and SD-OCT (right). (A) Normal macular; (B) intraretinal fluid; (C) geographic atrophy; (D) epiretinal macular membrane; (E) lamellar macular hole; (F) macular drusen. SS-OCT, swept-source optical coherence tomography; SD-OCT, spectral-domain optical coherence tomography.