Supplementary

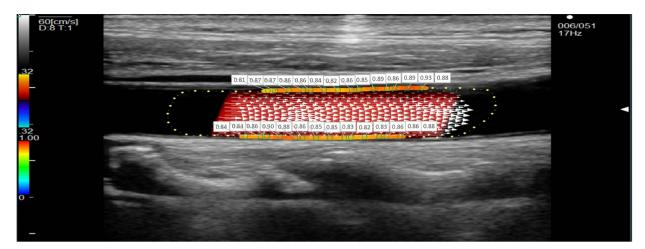

Figure S1 WSS at various points on the anterior and posterior walls of the carotid artery. WSS, wall shear stress.