**Figure S1** The comparison of operation duration between fistula caused by tumor invasion and external compression. CI, confidence interval.



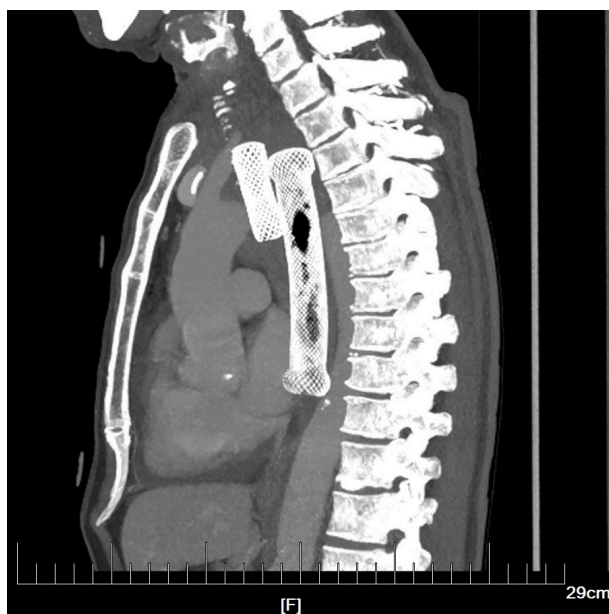

**Figure S2** The sagittal computed tomography image of double stent.