## Supplementary

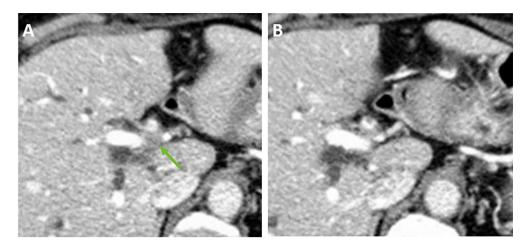

**Figure S1** Portovenous phase of a CT scan prior to the CT scan in *Figure 2*, before stent insertion. Green arrow; regarded as tumor, better lineation of both artery and tumor. This CT scan was not available to readers, as they only assessed the most recent CT scan prior to surgery.