

Figure S1 The calibration of images before the observation of condylar morphology and bony cortication. (A-C) The left condyle was corrected along the long axes of the condylar heads in coronal, sagittal and axial views. A, anterior; P, posterior; R, right; L, left; T, top; B, bottom.

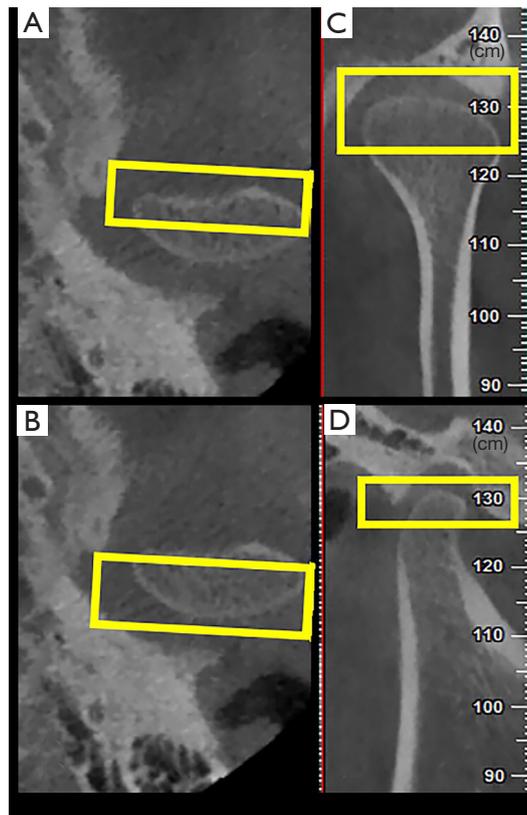

Figure S2 The observation of mandibular condylar morphology. (A) The estimation of the anterior morphology on the maximum cross-section (yellow box) on the axial view. (B) The estimation of the posterior morphology on the maximum cross-section (yellow box) on the axial view. (C) The estimation of the superior morphology on the middle section (yellow box) on the coronal view. (D) The estimation of the superior morphology on the middle section (yellow box) on the sagittal view.