Supplementary

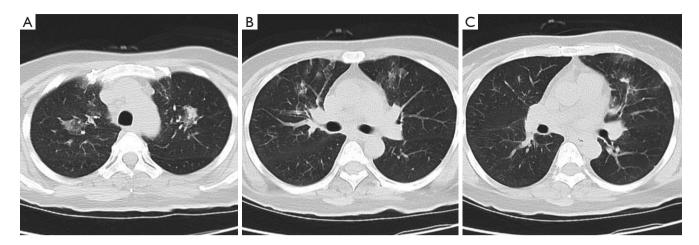

Figure S1 Chest CT of lung shadows. (A-C) CT shows multiple patchy shadows and ground-glass opacity in both lungs, especially in both superior lobes and the middle lobe of right lung. CT, computed tomography.