Supplementary

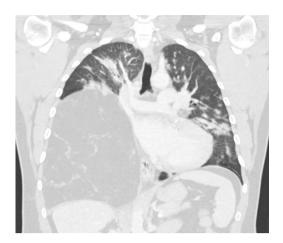

Figure S1 Coronal CT scan of chest showing the large mass occupying most of the right hemithorax with associated bilateral pulmonary infiltrates. CT, computed tomography.