Supplementary

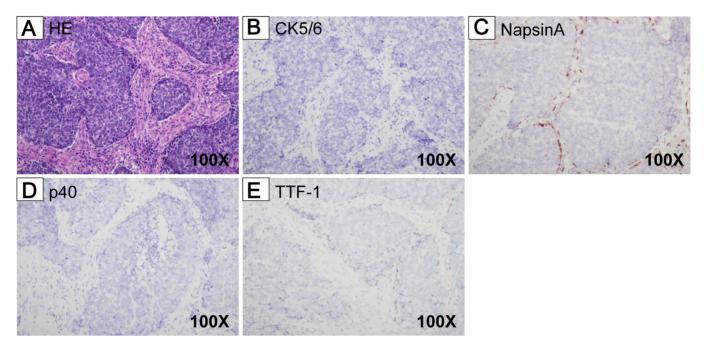

Figure S1 Histological features of *KRAS*-mutated LCC. (A) Morphological features of *KRAS*-mutated LCC in HE-stained tissue sections; (B,C,D,E) IHC staining for TTF-1– napsin A–, p40–, and CK5/6-negative specimens (magnification 100x).