Supplementary

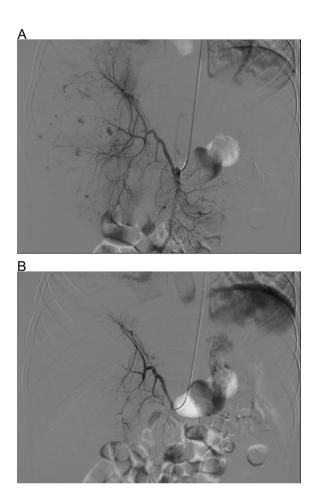

Figure S1 Radiological image before (A) and after (B) the embolization of right hepatic artery.